

Retinal Structure in *RPE65*-Associated Retinal Dystrophy

Neruban Kumaran,^{1,3} Michalis Georgiou,^{1,2} James W. B. Bainbridge,^{1,2} Mette Bertelsen,⁴ Michael Larsen,^{4,5} Fiona Blanco-Kelly,^{6,7} Carmen Ayuso,^{6,7} Hoai Viet Tran,⁸ Francis L. Munier,⁸ Angelos Kalitzeos,^{1,2} and Michel Michaelides^{1,2}

¹UCL Institute of Ophthalmology, University College London, London, United Kingdom

²Moorfields Eye Hospital NHS Foundation Trust, London, United Kingdom

³Guy's and St. Thomas' NHS Foundation Trust, London, United Kingdom

⁴Rigshospitalet, Copenhagen, Denmark

⁵University of Copenhagen, Copenhagen, Denmark

⁶Fundación Jiménez Díaz University Hospital, (IIS-FJD, UAM), Madrid, Spain

⁷Centro de Investigacion Biomedica en Red de Enfermedades Raras (CIBERER), ISCIII, Madrid, Spain

⁸Jules-Gonin Eye Hospital, Fondation Asile des Aveugles, Université de Lausanne, Lausanne, Switzerland

Correspondence: Michel Michaelides, UCL Institute of Ophthalmology, 11-43 Bath Street, London, EC1V 9EL, UK; michel.michaelides@ucl.ac.uk

NK and MG contributed equally to this work.

Received: September 8, 2019

Accepted: February 12, 2020

Published: April 29, 2020

Citation: Kumaran N, Georgiou M, Bainbridge JWB, et al. Retinal structure in *RPE65*-associated retinal dystrophy. *Invest Ophthalmol Vis Sci.* 2020;61(4):47.

<https://doi.org/10.1167/iovs.61.4.47>

PURPOSE. *RPE65*-associated retinal dystrophy (*RPE65*-RD) is an early onset, progressive, severe retinal dystrophy. We sought to characterize the natural history of retinal degeneration in affected individuals.

METHODS. We performed cross-sectional and longitudinal quantitative and qualitative assessments of retinal architecture in *RPE65*-RD using spectral domain optical coherence tomography (SD-OCT) and fundus autofluorescence (FAF) imaging. Twenty-six subjects (mean age, 14.8 years, range, 5–24 years) with *RPE65*-RD underwent SD-OCT and FAF imaging, of whom 14 subjects were followed up over time. Foveal thickness (FT), outer nuclear layer thickness (ONLT), ellipsoid zone width (EZW), and ellipsoid zone area (EZA) were calculated where possible. These were correlated with age, best corrected visual acuity (BCVA), and central 30° retinal sensitivity (V_{30}). Intra-observer agreement, test-retest repeatability, and interocular symmetry were also investigated.

RESULTS. We identified structural interocular symmetry, the presence of autofluorescence in 46% (12/26) of subjects, and the presence of foveal hypoplasia (associated with significantly worse BCVA) in 50% of subjects. EZW and EZA were measurable in 67% (35/52) and 37% (19/52) of eyes, respectively, with both demonstrating good agreement on repeated measurement. The annual rate of progression using EZW was $-300.63 \mu\text{m}/\text{year}$, and $-1.17 \text{ mm}^2/\text{year}$ in EZA. EZW was found to have a statistically significant correlation with BCVA and V_{30} .

CONCLUSIONS. We identified the presence of autofluorescence in half of our subjects, with foveal hypoplasia also noted in half of our cohort. EZW, and to a lesser extent EZA, were robust measures of retinal degeneration and represent valuable metrics to determine the impact of intervention. (ClinicalTrials.gov number NCT02714816.)

Keywords: retinal structure, optical coherence tomography (OCT), autofluorescence, FAF, retina, leber congenital amaurosis, *RPE65*, LCA, LCA2, clinical trials, endpoints, natural history

Leber congenital amaurosis (LCA) is an inherited retinal disease that presents, in the majority, as a progressive rod-cone dystrophy.¹ It affects between 1 in 33,000 and 1 in 81,000 live births and 25 genes to date have been identified as causing approximately 70% to 80% of cases. *RPE65*-associated retinal dystrophy (*RPE65*-RD) is thought to account for approximately 5% to 16% of LCA, and successful gene replacement has been demonstrated in phase I/II and III clinical trials.^{2–10} This has resulted in *RPE65*-RD becoming the first ocular condition for which an approved treatment is now available.

Several studies have investigated multiple aspects of retinal function in *RPE65*-RD, including identifying progressive loss of retinal sensitivity over the first three decades of life,

residual color discrimination in adults, and reduced cone-driven temporal sensitivity.^{11–15} In contrast, retinal structure has only been investigated with optical coherence tomography (OCT). Initial time domain OCT (TD-OCT), has been superseded by spectral domain OCT (SD-OCT), which allows greater resolution, increased scanning speeds, and greater density scans, while minimizing eye motion artifacts.¹⁶ The first retinal lamination scan by means of TD-OCT in a subject with *RPE65*-RD identified an intact foveal contour, with qualitative thinning of the outer retina-choroid complex (albeit with limited resolution).¹⁷ Subsequent quantitative cross-sectional OCT studies have used a mixture of TD-OCT and SD-OCT. Overall, retinal thickness has been shown to be within normal limits, or evidence of central

preservation surrounded by retinal thinning, with no clear relationship between age and retinal thickness.¹⁸ Following this, Jacobson et al. initially investigated outer nuclear layer (ONL) thickness in 11 children with *RPE65*-RD, and suggested that cone photoreceptors are partially lost early in childhood, but residual cones can persist for decades and show a slow age-related decline.¹⁹ Nine children (including seven of the above) were further imaged, and it was suggested that the ONL was, on average, thinner inferiorly, in comparison to relative preservation of ONL in the superior-temporal and temporal pericentral retina.²⁰ Through further expansion of the above 2 cohorts to 20 subjects (adults and children), the same group showed evidence that dark-adapted retinal sensitivity may be associated with ONL thickness.²¹ Most recently, Chung et al. undertook a retrospective analysis of OCT scans in 32 subjects with *RPE65*-RD, investigating only retinal thickness and ONL thickness, demonstrating no effect of age on either measure.²²

Greater consensus and understanding of anatomic landmarks using SD-OCT now exists, with the hyper-reflective zone, previously thought to correlate with the inner and outer photoreceptor segments, now proposed to be the ellipsoid component of the photoreceptors and termed the ellipsoid zone (EZ).²³ Subsequently, many groups have investigated both the EZ width (EZW) and the EZ area (EZA), and characterized its applicability, measurement, and repeatability in conditions such as retinitis pigmentosa, with these metrics now accepted by the US Food and Drug Authority (FDA) and European Medicines Agency (EMA) as valid clinical trial outcome measures.^{24–27} However, to date, EZW and EZA analysis has not been performed on subjects with *RPE65*-RD.

Fundus autofluorescence (FAF) is a noninvasive imaging modality that utilizes the autofluorescent properties of lipofuscin and other fluorophores. Increased lipofuscin levels have been correlated with photoreceptor loss.²⁸ Initially, three subjects with LCA were noted to have a variety of FAF phenotypes, with a normal, increased, and decreased autofluorescence described.²⁹ However, following a dedicated study in 10 subjects with *RPE65*-RD, it was suggested that *RPE65*-RD is associated with reduced or absent autofluorescence.³⁰ In direct contrast, increased autofluorescence at the macula was noted in three of four *RPE65*-RD subjects with a hypomorphic phenotype and significantly better visual function.³¹ Further study of FAF is needed in a larger cohort of *RPE65*-RD to better describe the range and prevalence of the aforementioned FAF phenotypes.

Herein, we present cross-sectional and longitudinal data on retinal structure in a large cohort of patients with *RPE65*-RD using SD-OCT and FAF. We quantify total retinal and outer nuclear layer foveal thickness, EZW, and EZA, and also investigate measures of agreement, repeatability, and correlation with visual acuity and retinal sensitivity. Furthermore, we determine the prevalence of foveal hypoplasia and describe the range of FAF findings.

METHODS

Subjects

A total of 26 subjects with molecularly confirmed *RPE65*-RD were assessed using SD-OCT and FAF imaging as part of a prospective natural history study (ClinicalTrials.gov number: NCT02714816). The study protocol adhered to the Tenets of the Declaration of Helsinki and was approved by the Moor-

fields Eye Hospital Ethics Committee. Informed consent was obtained from all adult subjects, whereas informed consent and assent were obtained from parents and children, respectively, prior to entering the study.

Spectral Domain OCT

Subjects' pupils were dilated using tropicamide 1% and phenylephrine 2.5%. Horizontal, high-resolution volume scans covering a 20° square area with 97 B-scans were acquired by dedicated research ophthalmic technicians, using the Heidelberg Spectralis OCT2 (Heidelberg Engineering, Heidelberg, Germany). Similarly, horizontal, transfoveal, high-resolution line (30°) scans were acquired. Automated real-time tracking (ART) with an average of at least 12 scans was used. For both volume and line scans, where nystagmus prevented acquisition with such settings, first high-resolution mode was replaced with the high-speed setting, and subsequently, if needed, ART was decreased. Both volume and line SD-OCT scans were automatically registered to a near infrared reflectance (NIR-R) fundus image. For the purposes of longitudinal analysis, the follow-up mode was used to ensure imaging of the same retinal region over time. Furthermore, all subjects underwent measurement of axial length using the Zeiss IOL master (Zeiss, Oberkochen, Germany).

Vendor supplied Heidelberg Eye Explorer (Heyex) software version 1.6.1.0 was used for image analysis and quantification of EZW and EZA. The Heyex software caliper tool was used to measure EZW between the two edges of the B-scan where the hyper-reflective EZ converged with the proximal border of the retinal pigment epithelium.³² For EZA, each consecutive B-scan, within the volume of scans, was reviewed and the corresponding areas of EZ loss marked on the NIR-R fundus image. The area of the EZ loss was then calculated using the NIR-R fundus image with the region finder tool of the Heyex software.³³ Figure 1 demonstrates an example of how EZA was measured. Heyex caliper measurements assume an axial length of 24 mm. To adjust for this, EZW measurements were multiplied by the subject's individual axial length (AL) divided by 24. Similarly, EZA measurements were multiplied by the individual AL divided by 24, to the power of 2, to account for quadratic scaling.

Foveal thickness (FT) and foveal ONL thickness (ONLT) were calculated from longitudinal reflectivity profiles (LRPs) generated from a five pixel sampling window, from the SD-OCT line scans, using ImageJ, as previously described.^{34,35} The ONL at the fovea was defined as the hyporeflexive band between the inner limiting membrane (ILM) and external limiting membrane (ELM). Furthermore, at baseline assessment, both volume and line scans were reviewed for the presence or absence of foveal hypoplasia, defined as the persistence of one or more inner retinal layers (outer plexiform layer, inner nuclear layer, inner plexiform layer, or ganglion cell layer)³⁶ through the fovea by one grader (N.K.). In ambiguous cases, consensus grading was established by two independent graders (N.K. and M.M.). In the presence of foveal hypoplasia, the ONL was defined as the hyporeflexive band between the ELM and outer plexiform layer (OPL), as in previous studies.^{37,38}

Fundus Autofluorescence

Fundus autofluorescence (FAF; short-wavelength) images were acquired and reviewed with the hardware and software

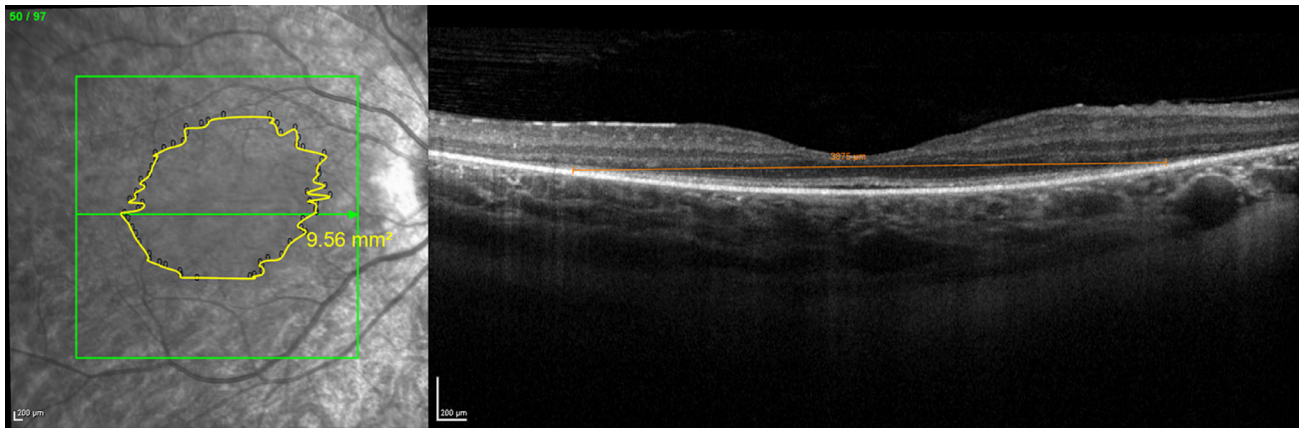

FIGURE 1. Example of SD-OCT en-face analysis. Example of the demarcated boundary on the infrared image of subject MM_0289, used to calculate the ellipsoid zone area (EZA), measured here as 9.56 mm². Edges of the demarcated boundary shown on one B-scan using calipers as an example. The same caliper tool was used for ellipsoid zone width (EZW) measurements, but notably this was done using the 1 µm setting.

described above. Both 30° and 55° square regions centered on the fovea were obtained. Images were taken with the intensity excitation light at 100% laser power, using ART with an average of 15 images. Images were graded qualitatively as having present or absent autofluorescence at baseline and follow-up visits by one grader (N.K.). Grading was performed in a blinded manner, with the grader unaware of the subject or previous grade, when monitored longitudinally.

Visual Acuity

Best corrected LogMAR visual acuity (BCVA) was assessed, monocularly, with an Early Treatment Diabetic Retinopathy Study chart. Subjects were read standardized instructions.³⁹ Precision Vision lightboxes were used (Precision Vision, Woodstock, IL, USA) and were illuminated with 2 cool daylight 20 watt fluorescent tubes, with the room lights turned off, so that no more than 161.4 lux should fall at the center of the chart. LogMAR values were calculated from the number of letters read, where the higher the LogMAR value, the worse the BCVA.

Static Full-Field Perimetry

Static full-field perimetry was performed, monocularly, using the Octopus 900 (Haag Streit AG, Köniz, Switzerland) and EyeSuite software. The test was conducted monocularly in a dark room. Subjects were read standardized instructions³⁹ and instructed to fixate on a cross with a background illuminance of 10 cd/m² (31.4 apostilbs). Static perimetry used the German Adaptive Threshold Estimation (GATE) strategy (Haag Streit AG), stimulus size V, a 200 ms presentation, and a radially designed, centrally condensed grid of 164 test locations that extended radially to 80° temporally, 67° inferiorly, and 55.5° nasally and superiorly. Visual Field Modeling and Analysis software (VFMA, Office of Technology Transfer and Business Development [OHSU], Portland, OR, USA) was used to calculate the volume of the central 30 degrees of retinal sensitivity quantified in decibel-steradian (dB-sr), using previously reported methods.^{13,40,41}

Statistical Analysis

All statistical analysis was performed using the Stata software (StataCorp, College Station, TX, USA). In preparation

for investigating interocular symmetry, baseline and rate of change data for FT, ONLT, EZW, and EZA were investigated for normality from left eyes and right eyes separately. Normality was assessed using the Shapiro-Wilk test, investigating skewness and reviewing the histograms. Subsequently, interocular symmetry of baseline measurements and the rate of change for all four metrics was investigated using a Wilcoxon matched-pairs signed-ranks test.

To minimize the clustering effect of using data from both eyes, for baseline assessments only, results from the left eyes of all subjects were analyzed. To assess agreement of EZW and EZA measurement, all baseline images were measured twice by a single observer (N.K.) a minimum of two weeks apart and in a blinded fashion. Agreement was investigated using the method popularized by Bland and Altman. Baseline FT, ONLT, EZW, and EZA were examined for normality using the Shapiro-Wilk test, calculating skewness and reviewing the associated histograms. All correlation data were investigated using the Pearson's product-moment correlation coefficient (r).

Longitudinal rate of change data for each of the three metrics (ONL, EZW, and EZA) is provided as a difference between the final measurement and baseline measurement, divided by the time between the two. Furthermore, a paired t -test was run to investigate if there was a difference between baseline and final follow-up measurements.

A binomial logistic regression was run to explore the effect of age on the presence (or absence) of increased autofluorescence on FAF imaging. Furthermore, an independent t -test was run to explore any potential relationships between BCVA and the presence or absence of foveal hypoplasia. Finally, the relationship between the presence of increased foveal thickness over time and the presence of foveal hypoplasia were investigated using a χ^2 test of independence.

RESULTS

Patient Demographics

Twenty-six subjects with molecularly confirmed RPE65-RD were enrolled (Table 1). Of the 26 patients, 13 were men. Ages ranged from 5 years to 24 years, with a mean age of 14.8 years (SD: ± 5.1 years).

TABLE 1. Cohort RPE65 Variants

Patient Identifier	Gender	Age	Variant 1	Amino Acid Change 1	Variant 2	Amino Acid Change 2
MM_0349*	M	24	c.130C>T	p.Arg44Ter	c.1543C>T	p.Arg515
MM_0262*	F	21	c.118G>A	p.Gly40Ser	c.955G>A	p.Glu319Lys
MM_0350*	M	21	c.130C>T	p.Arg44Ter	c.1543C>T	p.Arg515
MM_0289*	F	20	c.989G>A	p.Cys330Tyr	c.1443_1445delAGA	p.Glu481del
MM_0313*	M	20	c.1398C>G	p.Tyr466Ter	c.1464T>A	p.Ser488Arg
MM_0304*	F	19	c.11+5G>A	Splice site alteration	c1341_1342dupCT	p.Cys448SerfsTer4
MM_0255*	M	19	c.1451G>A	p.Gly484Asp	c.1451G>A	p.Gly484Asp
MM_0220*	F	18	c.1078C>A	p.Pro363Thr	c.1078C>A	p.Pro363Thr
MM_0229*	M	18	c.11+5G>A	Splice site alteration	c.1102T>C	p.Tyr368His
MM_0309*	M	18	c.859G>T	p.Val287Phe	c.859G>T	p.Val287Phe
MM_0340*	M	17	c.370C>T	p.Arg124Ter	c.952T>A	p.Tyr318Asn
MM_0252*	M	16	c.11+5G>A	Splice site alteration	c.245G>A	p.Arg82Lys
MM_0264*	F	16	c.272G>A	p.Arg91Gln	c.1306G>A	p.Gly436Arg
MM_0278	M	16	c.952T>A	p.Tyr318Asn	c.852delC	p.Met285TrpfsTer40
MM_0277*	F	14	c.271C>T	p.Arg91Trp	c.271C>T	p.Arg91Trp
MM_0231*	M	14	c.1451G>A	p.Gly484Asp	c.1451G>A	p.Gly484Asp
MM_0234*	M	12	c.271C>T	p.Arg91Trp	c.1102T>C	p.Tyr368His
MM_0283*	F	11	c.353G>A	p.Arg118Lys	c.353g>A	p.Arg118Lys
MM_0392*	F	11	c.47T>C	p.Phe16Ser	c.1292A>G	p.Tyr431Cys
MM_0419	M	11	c.292_311del	p.Ile98HisfsTer26	c.1388C>A	p.Pro463His
MM_0423	F	11	c.370C>T	p.Arg124Ter	RPE65 gene deletion encompassing at least exons 1 - 14	
MM_0292*	F	10	c.74C>T	p.Pro25Leu	c.11+5G>A	Splice site alteration
MM_0256	F	9	c.131G>A	p.Arg44Gln	c.1024T>C	p.Tyr342His
MM_0434	F	9	c.95-2A>T	Splice site alteration	c.311G>T	p.Gly104Val
MM_0368	F	5	c.304G>T	p.Glu102Ter	304G>T	p.Glu102Ter
MM_0413	M	5	c.331C>T	p.Pro111Ser	c.1451G>A	p.Gly484Asp

Shown are the age (years), variants, and associated amino acid changes in our cohort ($n = 26$).

* Indicates subjects previously described by authors.¹³

Interocular Symmetry

Interocular symmetry was investigated for both baseline measurements and rates of change for each of the four metrics described. Investigation of normality identified that baseline right eye ONLT ($P = 0.01$, skewness = -1.45), baseline right eye EZW ($P = 0.02$), baseline right eye EZA ($P = 0.02$), and FT rate of change ($P = 0.03$, skewness = -1.17) data deviated from a normal distribution, whereas all others did not. Subsequently, no statistically significant differences ($P < 0.05$) were identified in baseline measurements or rates of change between left and right eyes, suggesting high interocular symmetry both at baseline and in terms of progressive change. Figure 2 demonstrates representative examples of interocular symmetry.

Cross-Sectional Analysis of Retinal Structure. FT and ONLT for both eyes of all 26 subjects were measured. EZW was measured for 35 of 52 eyes (67%; from 18 subjects). For the remaining 17 eyes, the EZW could not be measured as the EZ extended beyond the 30° scan (Figs. 2D, 2E). EZA was calculated for 19 of the 52 eyes (37%; from 10 subjects). The EZA could not be calculated for 24 eyes (46%) as the borders of the EZ extended beyond the 20° square volume scan, and for 9 eyes as the subjects' nystagmus precluded adequate quality OCT volume scans.

SD-OCT Baseline Results and Analysis of Agreement

Figure 3 shows combined stacked scatter plots and box plots for FT, ONLT, EZW, and EZA for the left eyes of all subjects. Mean \pm SD FT and mean \pm SD ONLT were $207 \pm 34 \mu\text{m}$

and $73 \pm 31 \mu\text{m}$, respectively. Mean \pm SD EZW was $3,362 \pm 2,320 \mu\text{m}$ ($n = 17$ eyes) and mean \pm SD EZA was $5.09 \pm 5.9 \text{ mm}^2$ ($n = 9$ eyes). Notably, one subject (MM_0340, 17 years old) had no measurable ONLT, EZW, or EZA; another subject (MM_0278, 16 years old) had no measurable ONLT or EZW on the line scan and a very small EZA (0.05 mm^2), whereas a third subject (MM_0309, 18 years old) had an ONLT of $62 \mu\text{m}$ but no measurable EZW or EZA. This highlighted that subjects can ultimately completely lose OCT derived measures of outer retinal structure even at a relatively young age. Finally, a fourth subject (MM_0255, aged 19 years old) demonstrated very minimal residual outer retinal structure (ONLT, $66 \mu\text{m}$; EZW, $299 \mu\text{m}$; and EZA, 0.11 mm^2).

Analysis of agreement is shown in Figure 4. The relatively small mean differences (EZW, $108.9 \mu\text{m}$ and EZA, -0.17 mm^2), compared to the respective average baseline measurements, demonstrate overall good agreement in intra-observer measurements.

Foveal hypoplasia (Fig. 2: MM_0220 and MM_0350) was noted in 13 subjects (50%) and in all cases was bilateral. An independent t -test identified that subjects with foveal hypoplasia had a statistically significantly lower BCVA ($1.07 \pm 0.12 \text{ LogMAR}$) and, therefore, worse visual acuity compared to subjects without foveal hypoplasia ($0.73 \pm 0.08 \text{ LogMAR}$), $t(24) = -2.474$, $P = 0.039$.

Association of SD-OCT With Retinal Function and Age

Correlation among all four SD-OCT metrics and BCVA, central 30° retinal sensitivity (V_{30}) and age were investigated.

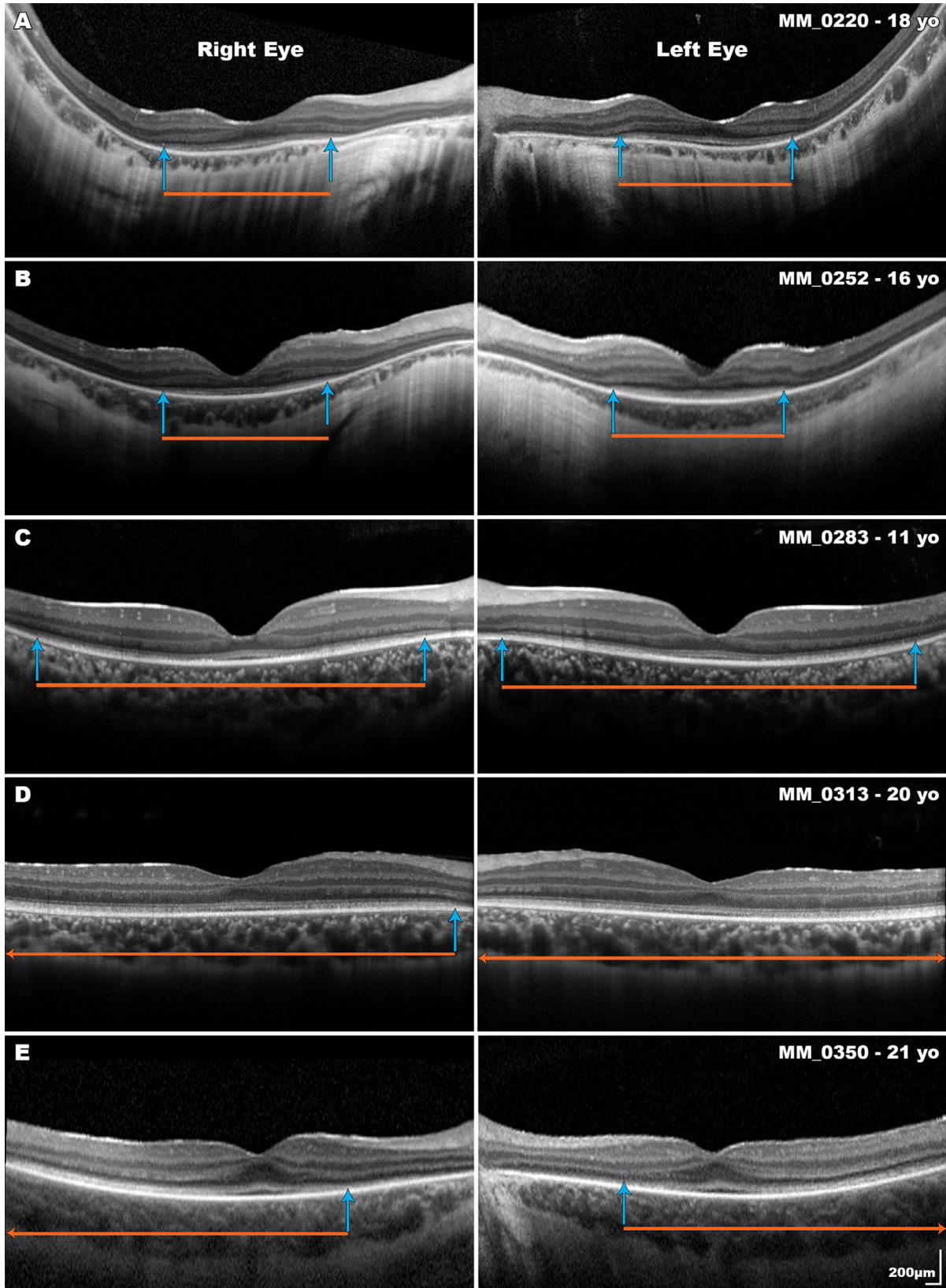

FIGURE 2. Disease symmetry in subjects with *RPE65*-associated RD. Interoctular symmetry was observed in all five subjects. The orange bars mark the width of the ellipsoid zone and the blue arrows indicate the borders of where it is lost. Two of the five subjects have foveal hypoplasia and two subjects have an ellipsoid zone extending beyond the width of the scan (D and E). All scans are to the same scale.

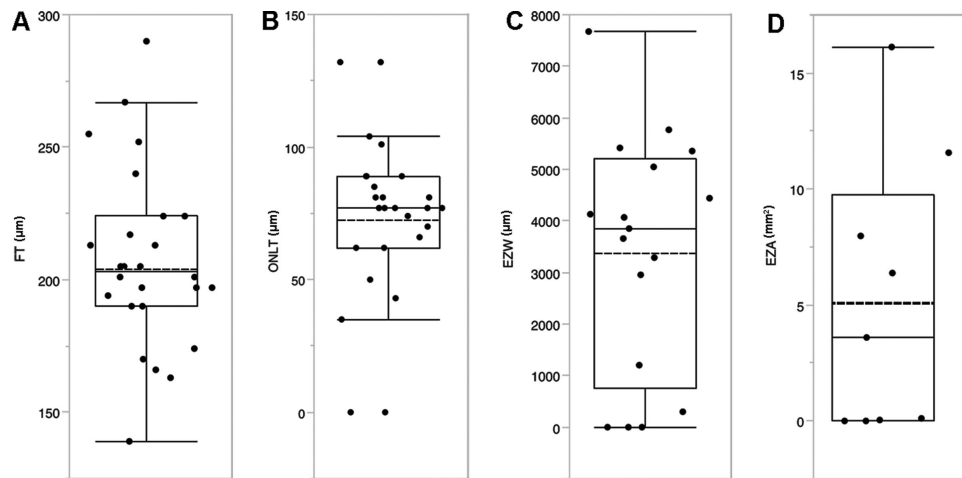

FIGURE 3. Combined stacked scatterplots and box plots for SD-OCT measurements. Shown are stacked scatterplots and box plots for (A) foveal thickness (FT, $n = 26$ eyes), (B) outer nuclear layer thickness (ONLT, $n = 26$ eyes), (C) ellipsoid zone width (EZW, $n = 17$ eyes), and (D) ellipsoid zone area (EZA, $n = 9$ eyes) for the left eyes of all patients, where measurable. Box plots with box spanning interquartile range with maximum and minimum values (excluding outliers) are provided. Solid and dashed lines represent median and mean, respectively.

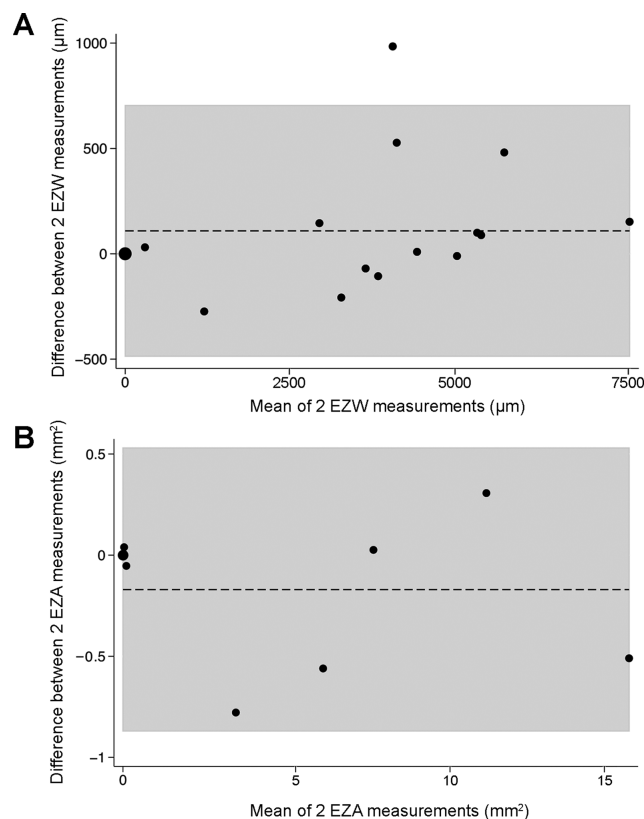

FIGURE 4. Agreement of SD-OCT ellipsoid zone measurements. (A) Bland-Altman plot of ellipsoid zone width (EZW; μm) demonstrating the mean difference (dashed line, $108.9 \mu\text{m}$) and upper and lower limits of agreement (shaded area, $-485.82 \mu\text{m}$ to $703.69 \mu\text{m}$). (B) Bland-Altman plot of ellipsoid zone area (EZA; mm^2) demonstrating the mean difference (dashed line, -0.17mm^2) and upper and lower limits of agreement (shaded area, -0.87mm^2 to 0.53mm^2).

This identified that only EZW had a statistically significant ($P < 0.05$) correlation with BCVA ($r = -0.52$, $P = 0.03$) and V_{30} ($r = 0.57$, $P = 0.02$). This suggests that patients with wider EZW and thereby greater preservation of retinal

structure have better BCVA and larger volumes of retinal sensitivity. There was no correlation between age and any OCT metrics.

Longitudinal Analysis of Retinal Structure.

Longitudinal data was available from 22 eyes of 14 subjects. FT and ONLT were calculated for all eyes, whereas EZW and EZA were calculated for 18 and 9 eyes, respectively.

Table 2 shows the rate of change of FT ($\mu\text{m}/\text{year}$), ONLT ($\mu\text{m}/\text{year}$), EZW ($\mu\text{m}/\text{year}$), and EZA (mm^2/year) for all available eyes ($n = 22$). Follow-up ranged from 8 to 32 months, with a mean follow-up of 18 months ($\text{SD} \pm 6.7$ months). The average FT, ONLT, EZW, and EZA rates of change were $-1.75 \mu\text{m}/\text{year}$, $-1.43 \mu\text{m}/\text{year}$, $-330.63 \mu\text{m}/\text{year}$, and $-1.71 \text{mm}^2/\text{year}$, respectively. These rates of change account for 0.8%/year, 2.0%/year, 9.8%/year, and 23.0%/year of the respective average of FT, ONLT, EZW, and EZA described above.

Baseline values and final follow-up values were compared in the left eyes of subjects with a paired t -test. Interestingly, EZW values seemed smaller at follow-up ($2615 \pm 722 \mu\text{m}$) compared to baseline ($2955 \pm 783 \mu\text{m}$), however this did not quite reach statistical significance, $t(7) = 2.071$, $P = 0.08$. Figure 5 demonstrates progression of EZW in one subject. Similarly, no statistically significant difference was found between baseline and final follow-up measurements in the other three metrics of FT ($P = 0.38$), ONLT ($P = 1.00$), and EZA ($P = 0.41$).

Furthermore, on investigating the correlation of baseline measurements with rate of change, we identified that baseline FT had a strong, statistically significant, negative correlation with rate of change ($r = -0.83$, $P < 0.01$), suggesting that patients with thinner foveae progress slower; and it is these subjects in whom there seems to be some “increase” in FT. There was no correlation among ONLT, EZW, EZA, and baseline values, nor between rate of change in our cohort.

Furthermore, it is notable that seven eyes were identified as having foveal thinning (range, 8–54 μm). In comparison, 11 eyes were identified as having a greater FT at their follow-up visit compared to baseline (range, 4–19 μm). Similarly, eight eyes were identified as having ONL thinning (range, 3–38 μm). In comparison, eight eyes were identified as

TABLE 2. SD-OCT Rate of Change

Patient Identifier	Age at Baseline	Eye	Follow up (Months)	FT	ONLT	EZW	EZA
MM_0262	21	Right	19	4.89	0	-86.44	x
MM_0350	21	Right	16	5.8	5.81	x	x
		Left	9	-10.32	10.32	x	x
MM_0289	20	Right	20	11.61	9.29	-492.67	-1.71
MM_0304	19	Right	22	-4.22	-4.22	-268.83	-0.88
MM_0255	19	Left	28	-14.93	-6.63	-128.14	-0.07
MM_0220	18	Right	32	1.45	2.9	-433.78	-1.08
		Left	12	0	3.87	-11.04	-0.05
MM_0229	18	Right	17	2.73	-27.32	-241.72	-
		Left		-24.59	-2.73	-494.88	-
MM_0340	17	Left	18	10.32	0	0	0
MM_0252	16	Right	29	-22.42	-4.8	-428.61	-1.58
		Left	11	0	0	-368.71	-2.84
MM_0277	14	Right	12	-30.96	0	0	0
		Left		-7.74	-7.74	-140.3	-
MM_0231	14	Right	11	0	-21.11	-325.9	x
MM_0234	12	Right	25	5.57	-1.86	x	x
		Left		0	3.72	x	x
MM_0283	11	Right	20	2.32	2.32	-587.22	x
		Left		4.64	0	-784.31	x
MM_0292	10	Right	8	17.42	0	-85.48	x
		Left	14	9.95	6.63	67.94	x
Average	15.9	N/A	18	-1.75	-1.43	-300.63	-1.17
SD	3.7	N/A	6.7	12.29	8.77	231.21	0.99
Range	10-21	N/A	8-32	-30.96 to 17.42	-27.32 to 10.32	-784.31 to 67.96	-2.84 to -0.05

Shown are the age (years), eye, and number of month's follow-up and the rate of change of the four metrics Measurements which were not possible due to the EZ extending beyond the scan width or nystagmus, have been identified with an "x" and "-", respectively. Furthermore, the right eye of MM_0277 and the left eye of MM_0340 did not have a measurable ellipsoid zone at baseline, nor at follow-up, and so were not included in calculation of average and SD rate of change values for EZW and EZA. (Total change in SD-OCT derived metrics are available in Supplementary Table S1.)

having greater ONLT at their follow-up visit compared to baseline (range, 4–8 μm). Subsequently, a relationship was identified between the presence of increased FT over time and the presence of foveal hypoplasia ($P = 0.04$).

Fundus Autofluorescence

Twelve subjects (46%) demonstrated the presence of autofluorescence (Figs. 6A–6C) at the posterior pole, whereas 14 subjects (54%) demonstrated no autofluorescence. Interestingly, 8 of the 10 subjects demonstrated a ring of increased autofluorescence at the macula with foveal hypoautofluorescence (attributed to macular pigment), on occasion extending beyond the retinal vascular arcades, with the background signal otherwise markedly reduced (Fig. 6). Furthermore, 2 of these 10 subjects showed increased autofluorescence at the fovea and perifovea with associated flecks of increased autofluorescence more peripherally. Furthermore, age did not correlate with presence of increased autofluorescence ($P = 0.632$).

Thirty-one eyes from 16 subjects were monitored using FAF longitudinally, demonstrating no change in qualitative binary FAF grading over time. Follow-up ranged from 3 to 29 months, with a mean follow-up of 15.7 months (SD ± 9.0 months.)

DISCUSSION

In this study, we have investigated retinal structure in the largest prospective cohort to date of subjects with RPE65-

RD, using both SD-OCT and FAF, using novel metrics (EZW and EZA), exploring their agreement, and moreover have undertaken the first prospective assessment of retinal degeneration over time. This is especially relevant given the approved gene therapy, other on-going gene therapy trials (NCT02781480), and also that all previous RPE65-RD gene therapy trials noted retinal thinning following subretinal injection, which suggested continued retinal degeneration despite intervention.^{42–45}

Studies to date have focused on retinal thickness and ONL thickness, with a need for a greater degree of interrogation of retinal integrity in RPE65-RD. Average (\pm SD) foveal thickness in a normative cohort ($n = 50$, age range, 20–69 years old) using the same instrument used in our study was 225.1 (± 17.1) μm ,⁴⁶ which overlaps with the range of values in our cohort, suggesting no measurable change in foveal thickness in our subjects as compared to unaffected individuals. Notably, only 7 of the 22 eyes in our cohort demonstrated any foveal thinning during the follow-up period (18.0 ± 6.7 months).⁴⁷ Similarly, mean (\pm SD) ONLT measurements in our cohort overlapped, to a lesser extent, with results from a normative cohort using a comparable methodology ($n = 97$, mean age \pm SD, 29 ± 8 years), where a mean (\pm SD) ONLT of 105 (± 12.2) μm was described.⁴⁸ Interestingly, other studies have suggested ONL thinning, noted on TD-OCT, more marked in a smaller, older cohort.^{19,20} In a similar aged cohort, more minimal ONL thinning is noted, which is comparable to the findings presented herein, especially when taking into account the poorer (approximately 8 μm) resolution of TD-OCT.^{19,20}

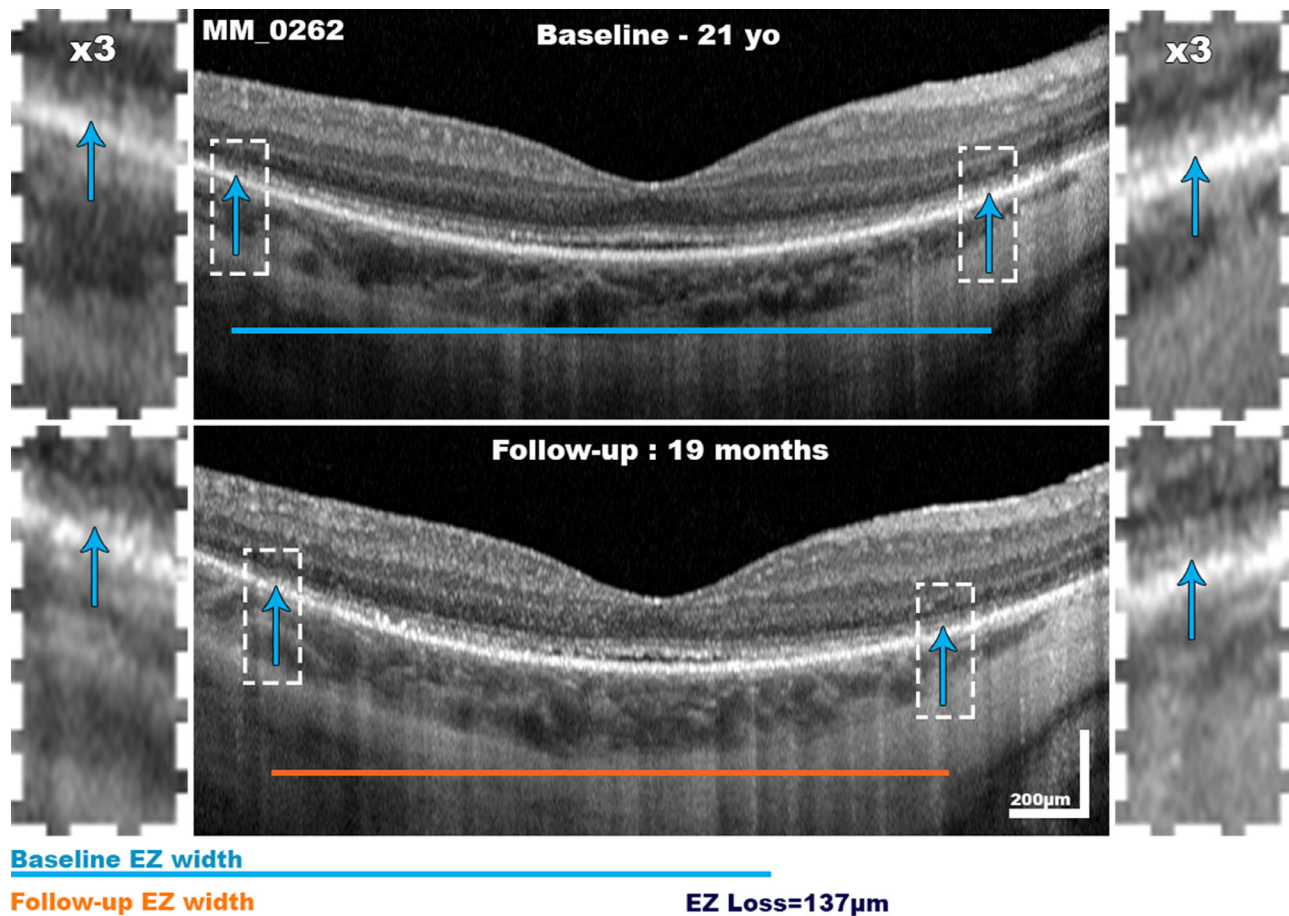

FIGURE 5. Ellipsoid zone width (EZW) progression. Demonstrated is an example of EZW progression in a 21-year-old subject (MM_0262) over 19 months.

Similar to this study, other groups have not identified a progressive loss of retinal structure using FT and ONLT measurements alone.²² In contrast herein, EZW and EZA demonstrated that it is possible to quantifiably monitor photoreceptor loss, as all subjects (except in one eye of one subject; MM_0292) with residual EZ showed a slow progressive loss of EZW and EZA with longitudinal follow-up (Table 2). Furthermore, as shown in Figure 4, EZW and EZA both demonstrated a good level of agreement when measured twice, with small mean differences compared to their mean values, indicating that the measurement process itself is largely robust. Using a paired *t*-test, we demonstrated a trend toward worse EZW in patients at follow-up, but this did not reach statistical significance ($P = 0.08$). We suggest this to be because of the relatively slow rate of progression seen in this condition, coupled with a relatively short follow-up timeframe. Moreover, this also suggests that more sensitive advanced structural measurements, such as cellular imaging with nonconfocal adaptive optics imaging, may be better able to detect retinal degeneration in a more timely fashion.⁴⁹

In investigating the relationship between baseline measurements and rate of change, we identified that subjects with thin FT measurements seemed to progress slower; which was not reflected in the similar ONLT, EZW, and EZA analysis. This, on the one hand, could suggest that residual retinal structure derived from other reti-

nal layers may be more robust in end-stage *RPE65*-RD. However, FT thickening was noted to be more common in subjects with foveal hypoplasia ($P = 0.04$) suggesting more variability in FT measurements in subjects with foveal hypoplasia. As such, we suggest it may be challenging to use FT measurements to monitor retinal degeneration in *RPE65*-RD.

Of note, the 79.26 μm increase in EZW seen in the left eye of MM_0292 with follow-up (Supplementary Table S1) compares favorably to the 108.9 μm mean difference between two measurements (Fig. 4), suggesting this is within test-retest variability of this assessment.

Notably, of all four SD-OCT measures, only EZW demonstrated a statistically significant correlation with BCVA and retinal sensitivity of the central 30 degrees, suggesting greater structure-function correlation in *RPE65*-RD with EZW. Our study also identified a poor correlation of all SD-OCT metrics with age. We suggest this highlights the structural variability across different ages in *RPE65*-RD and the need to be aware that even relatively young children can have substantial loss of retinal structure.

Based on our results, we suggest EZW to be a better metric for quantifying retinal degeneration, compared to the other three investigated herein. First, as both EZW and EZA demonstrated longitudinal loss in outer retinal structure in all but one eye of one subject, in comparison to FT and ONLT, which demonstrated an apparent

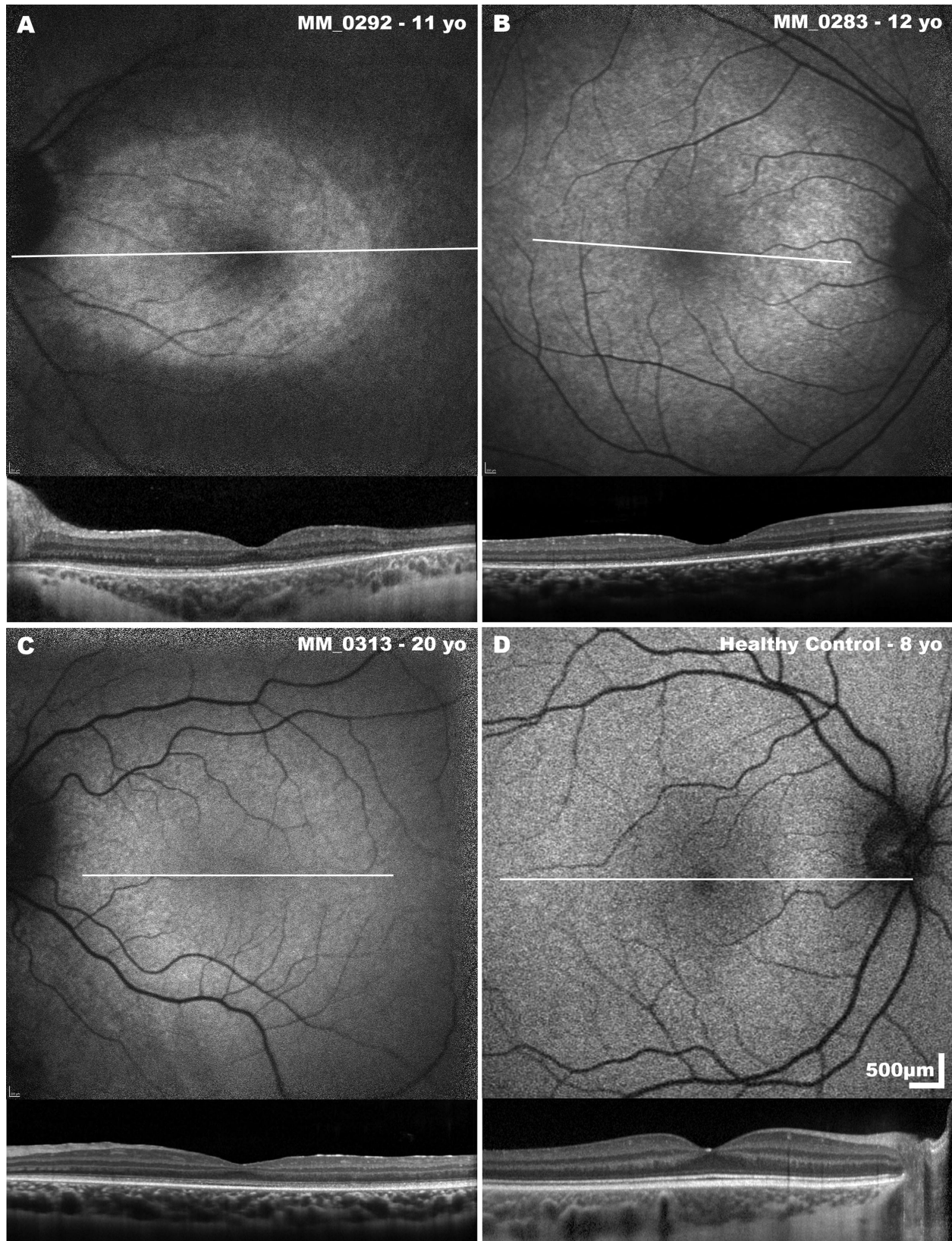

FIGURE 6. Examples of fundus autofluorescence phenotypes and associated SD-OCT scans seen in *RPE65*-RD. (**A–C**) The demonstrated increased central autofluorescence seen in some subjects with *RPE65*-RD, (**D**) demonstrates findings in a healthy control for comparison. White lines indicate the position and extent of the SD-OCT B-scans.

increase in measurement in multiple eyes (FT, $n = 11$ eyes and ONLT, $n = 8$ eyes); bearing in mind a $\pm 1.8 \mu\text{m}$ estimated SD of repeatability of the Heidelberg Spectralis OCT2 (Heidelberg Engineering, Heidelberg, Germany).⁵⁰ Second, in our study, EZW and EZA demonstrated an overall good level of agreement. Finally, because a greater number of subjects had a measurable EZW, compared to EZA, a greater structure-function correlation was also apparent with EZW.

We also demonstrated the presence of foveal hypoplasia in 50% of subjects, suggesting a possible role for RPE65 and/or a functioning visual cycle, for normal macular development. Interestingly, subjects with foveal hypoplasia also had a significantly worse BCVA ($P = 0.039$). This may suggest that these patients may have less potential to benefit from intervention compared to patients without foveal hypoplasia.

In contrast to a previous study,³⁰ 46% of our subjects demonstrated the presence of central autofluorescence, with some demonstrating a ring of increased autofluorescence at the macula with foveal hypo-autofluorescence. This could suggest an abnormal accumulation of lipofuscin in the RPE, as a result of increased outer segment degeneration.⁵¹ Interestingly, a similar pattern of central hyperautofluorescent rings have been identified in subjects with hypomorphic RPE65-RD.³¹ Of note, no change in binary grading (presence or absence) was identified on longitudinal follow-up and there does not seem to be a correlation with the presence of autofluorescence and age, similar to the assessment of retinal structure with SD-OCT.

There are, however, several limitations to our study. First, a longer and more uniform follow-up of both eyes and a larger number of subjects would enable us to better examine longitudinal loss of retinal structure with SD-OCT. Future studies with multiple OCT assessments over a longer time frame will also provide insight into possible nonlinear longitudinal loss of retinal structure. In addition, our SD-OCT protocol did not include directional OCT; whereas the majority of ONLT will be accounted for by the ONL (containing solely photoreceptor nuclei), a small proportion of the thickness will be due to the Henle fiber layer (containing photoreceptor axons and Muller cell processes), which can be accounted for by directional OCT.⁵² Additionally, EZW measurement and, more-so, EZA measurements, are limited by the acquisition width and square area of 30° and 20° , respectively, meaning that only data from 67% and 37% could be quantified by these metrics, respectively. All patients excluded from EZW analysis and 46% of patients excluded from EZA analysis by definition had better retinal structure and, therefore, possibly a milder or less advanced phenotype. Widefield OCT may help to address this imaging limitation. Furthermore, FAF analysis in our study was limited to qualitative assessment alone, which (even when binary, as performed herein) may be challenging. Future longitudinal evaluation with *quantitative* FAF will be valuable. However, quantification of poorly demarcated areas of FAF in other inherited retinal disease can be difficult.⁵³

In conclusion, our detailed investigation of retinal integrity will be important in identifying and monitoring subjects with RPE65-RD in both treatment and clinical trial settings – both in terms of safety, but moreover, in terms of addressing one of the primary clinical objectives of slowing or halting otherwise inexorable retinal degeneration.

Acknowledgments

The authors thank the patients involved in this study. The authors acknowledge the expert help from Vincent Rocco, Emerson Tingco, Mohamed Illiyas, Kanom Bibi, and Dominic Carrington in image acquisition.

Supported by grants from MeiraGTx, the National Institute for Health Research Biomedical Research Centre at Moorfields Eye Hospital NHS Foundation Trust and UCL Institute of Ophthalmology, Wellcome Trust (099173/Z/12/Z), Medical Research Council, Fight for Sight, Moorfields Eye Charity, Retina UK, and the Foundation Fighting Blindness (USA).

Disclosure: **N. Kumaran**, MeiraGTx (C); **M. Georgiou**, MeiraGTx (C); **J.W.B. Bainbridge**, MeiraGTx (C); **M. Bertelsen**, None; **M. Larsen**, None; **F. Blanco-Kelly**, None; **C. Ayuso**, None; **H.V. Tran**, None; **F.L. Munier**, None; **A. Kalitzeos**, None; **M. Michaelides**, MeiraGTx (C)

References

1. Kumaran N, Moore AT, Weleber RG, Michaelides M. Leber congenital amaurosis/early-onset severe retinal dystrophy: clinical features, molecular genetics and therapeutic interventions. *Br J Ophthalmol*. 2017;101:1147–1154.
2. Bainbridge JW, Smith AJ, Barker SS, et al. Effect of gene therapy on visual function in Leber's congenital amaurosis. *N Engl J Med*. 2008;358:2231–2239.
3. Maguire AM, Simonelli F, Pierce EA, et al. Safety and efficacy of gene transfer for Leber's congenital amaurosis. *N Engl J Med*. 2008;358:2240–2248.
4. Hauswirth WW, Aleman TS, Kaushal S, et al. Treatment of leber congenital amaurosis due to RPE65 mutations by ocular subretinal injection of adeno-associated virus gene vector: short-term results of a phase I trial. *Hum Gene Ther*. 2008;19:979–990.
5. Weleber RG, Pennesi ME, Wilson DJ, et al. Results at 2 years after gene therapy for RPE65-deficient Leber congenital amaurosis and severe early-childhood-onset retinal dystrophy. *Ophthalmology*. 2016;123:1606–1620.
6. Le Meur G, Lebranchu P, Billaud F, et al. Safety and long-term efficacy of AAV4 gene therapy in patients with RPE65 Leber congenital amaurosis. *Mol Ther*. 2018;26:256–268.
7. Russell S, Bennett J, Wellman JA, et al. Efficacy and safety of voretigene neparvovec (AAV2-hRPE65v2) in patients with RPE65-mediated inherited retinal dystrophy: a randomised, controlled, open-label, phase 3 trial. *Lancet (London, England)*. 2017;390:849–860.
8. Kumaran N, Michaelides M, Smith AJ, Ali RR, Bainbridge JWB. Retinal gene therapy. *Br Med Bull*. 2018;126:13–25.
9. Kumaran N, Pennesi ME, Yang P, et al. Leber Congenital Amaurosis / Early-Onset Severe Retinal Dystrophy Overview. In: Adam MP, Ardinger HH, Pagon RA, et al. (eds), *GeneReviews(R)*. Seattle, WA: University of Washington, Seattle; 1993.
10. Morimura H, Fishman GA, Grover SA, Fulton AB, Berson EL, Dryja TP. Mutations in the RPE65 gene in patients with autosomal recessive retinitis pigmentosa or Leber congenital amaurosis. *Proc Natl Acad Sci USA*. 1998;95:3088–3093.
11. Kumaran N, Ripamonti C, Kalitzeos A, Rubin GS, Bainbridge JWB, Michaelides M. Severe loss of Tritan color discrimination in RPE65 associated Leber congenital amaurosis. *Invest Ophthalmol Vis Sci*. 2018;59:85–93.
12. Ripamonti C, Henning GB, Ali RR, et al. Nature of the visual loss in observers with Leber's congenital amaurosis caused

- by specific mutations in RPE65. *Invest Ophthalmol Vis Sci.* 2014;55:6817–6828.
13. Kumaran N, Rubin GS, Kalitzeos A, et al. A cross-sectional and longitudinal study of retinal sensitivity in RPE65-associated Leber congenital amaurosis. *Invest Ophthalmol Vis Sci.* 2018;59:3330–3339.
 14. Paunescu K, Wabbers B, Preising MN, Lorenz B. Longitudinal and cross-sectional study of patients with early-onset severe retinal dystrophy associated with RPE65 mutations. *Graefes Arch Clin Exp Ophthalmol.* 2005;243:417–426.
 15. Thompson DA, Gyurus P, Fleischer LL, et al. Genetics and phenotypes of RPE65 mutations in inherited retinal degeneration. *Invest Ophthalmol Vis Sci.* 2000;41:4293–4299.
 16. Wojtkowski M, Srinivasan V, Fujimoto JG, et al. Three-dimensional retinal imaging with high-speed ultrahigh-resolution optical coherence tomography. *Ophthalmology.* 2005;112:1734–1746.
 17. Van Hooser JP, Aleman TS, He YG, et al. Rapid restoration of visual pigment and function with oral retinoid in a mouse model of childhood blindness. *Proc Natl Acad Sci USA.* 2000;97:8623–8628.
 18. Jacobson SG, Aleman TS, Cideciyan AV, et al. Identifying photoreceptors in blind eyes caused by RPE65 mutations: prerequisite for human gene therapy success. *Proc Natl Acad Sci USA.* 2005;102:6177–6182.
 19. Jacobson SG, Aleman TS, Cideciyan AV, et al. Human cone photoreceptor dependence on RPE65 isomerase. *Proc Natl Acad Sci USA.* 2007;104:15123–15128.
 20. Jacobson SG, Cideciyan AV, Aleman TS, et al. Photoreceptor layer topography in children with Leber congenital amaurosis caused by RPE65 mutations. *Invest Ophthalmol Vis Sci.* 2008;49:4573–4577.
 21. Jacobson SG, Aleman TS, Cideciyan AV, et al. Defining the residual vision in Leber congenital amaurosis caused by RPE65 mutations. *Invest Ophthalmol Vis Sci.* 2009;50:2368–2375.
 22. Chung DC, Bertelsen M, Lorenz B, et al. The natural history of inherited retinal dystrophy due to biallelic mutations in the RPE65 gene. *Am J Ophthalmol.* 2019;199:58–70.
 23. Staurengi G, Sadda S, Chakravarthy U, Spaide RF; International Nomenclature for Optical Coherence Tomography (IN*OCT) Panel. Proposed lexicon for anatomic landmarks in normal posterior segment spectral-domain optical coherence tomography: the IN*OCT consensus. *Ophthalmology.* 2014;121:1572–1578.
 24. Birch DG, Locke KG, Wen Y, Locke KI, Hoffman DR, Hood DC. Spectral-domain optical coherence tomography measures of outer segment layer progression in patients with X-linked retinitis pigmentosa. *JAMA Ophthalmol.* 2013;131:1143–1150.
 25. Hariri AH, Zhang HY, Ho A, et al. Quantification of ellipsoid zone changes in retinitis pigmentosa using en face spectral domain-optical coherence tomography. *JAMA Ophthalmol.* 2016;134:628–635.
 26. Tee JJJ, Carroll J, Webster AR, Michaelides M. Quantitative analysis of retinal structure using spectral-domain optical coherence tomography in RPGR-associated retinopathy. *Am J Ophthalmol.* 2017;178:18–26.
 27. Tee JJJ, Yang Y, Kalitzeos A, Webster A, Bainbridge J, Michaelides M. Natural history study of retinal structure, progression, and symmetry using ellipsoid zone metrics in RPGR-associated retinopathy. *Am Ophthalmol.* 2019;198:111–123.
 28. Dorey CK, Wu G, Ebenstein D, Garsd A, Weiter JJ. Cell loss in the aging retina. Relationship to lipofuscin accumulation and macular degeneration. *Invest Ophthalmol Vis Sci.* 1989;30:1691–1699.
 29. Scholl HP, Chong NH, Robson AG, Holder GE, Moore AT, Bird AC. Fundus autofluorescence in patients with Leber congenital amaurosis. *Invest Ophthalmol Vis Sci.* 2004;45:2747–2752.
 30. Lorenz B, Wabbers B, Wegscheider E, Hamel CP, Drexler W, Preising MN. Lack of fundus autofluorescence to 488 nanometers from childhood on in patients with early-onset severe retinal dystrophy associated with mutations in RPE65. *Ophthalmology.* 2004;111:1585–1594.
 31. Hull S, Holder GE, Robson AG, et al. Preserved visual function in retinal dystrophy due to hypomorphic RPE65 mutations. *Br J Ophthalmol.* 2016;100:1499–1505.
 32. Ramachandran R, C XC, Lee D, et al. Reliability of a manual procedure for marking the EZ endpoint location in patients with retinitis pigmentosa. *Transl Vis Sci Technol.* 2016;5:6.
 33. Cai CX, Light JG, Handa JT. Quantifying the rate of ellipsoid zone loss in Stargardt disease. *Am J Ophthalmol.* 2018;186:1–9.
 34. Sun LW, Johnson RD, Langlo CS, et al. Assessing photoreceptor structure in retinitis pigmentosa and Usher syndrome. *Invest Ophthalmol Vis Sci.* 2016;57:2428–2442.
 35. Huang Y, Cideciyan AV, Papastergiou GI, et al. Relation of optical coherence tomography to microanatomy in normal and RD chickens. *Invest Ophthalmol Vis Sci.* 1998;39:2405–2416.
 36. Sundaram V, Wilde C, Aboshiha J, et al. Retinal structure and function in achromatopsia: implications for gene therapy. *Ophthalmology.* 2014;121:234–245.
 37. Georgiou M, Litts KM, Kalitzeos A, et al. Adaptive optics retinal imaging in CNGA3-associated achromatopsia: retinal characterization, interocular symmetry, and intrafamilial variability. *Invest Ophthalmol Vis Sci.* 2019;60:383–396.
 38. Langlo CS, Patterson EJ, Higgins BP, et al. Residual foveal cone structure in CNGB3-associated achromatopsia. *Invest Ophthalmol Vis Sci.* 2016;57:3984–3995.
 39. Luthardt AF, Meisner C, Monhart M, Krapp E, Mast A, Schiefer U. Validation of a new static perimetric thresholding strategy (GATE). *Br J Ophthalmol.* 2015;99:11–15.
 40. Weleber RG, Smith TB, Peters D, et al. VFMA: topographic analysis of sensitivity data from full-field static perimetry. *Transl Vis Sci Technol.* 2015;4:14.
 41. Tee JJJ, Yang Y, Kalitzeos A, et al. Characterization of visual function, interocular variability and progression using static perimetry-derived metrics in RPGR-associated retinopathy. *Invest Ophthalmol Vis Sci.* 2018;59:2422–2436.
 42. Jacobson SG, Cideciyan AV, Ratnakaram R, et al. Gene therapy for Leber congenital amaurosis caused by RPE65 mutations: safety and efficacy in 15 children and adults followed up to 3 years. *Arch Ophthalmol.* 2012;130:9–24.
 43. Cideciyan AV, Jacobson SG, Beltran WA, et al. Human retinal gene therapy for Leber congenital amaurosis shows advancing retinal degeneration despite enduring visual improvement. *Proc Natl Acad Sci USA.* 2013;110:E517–E525.
 44. Jacobson SG, Cideciyan AV, Roman AJ, et al. Improvement and decline in vision with gene therapy in childhood blindness. *N Engl J Med.* 2015;372:1920–1926.
 45. Bainbridge JW, Mehat MS, Sundaram V, et al. Long-term effect of gene therapy on Leber's congenital amaurosis. *N Engl J Med.* 2015;372:1887–1897.
 46. Grover S, Murthy RK, Brar VS, Chalam KV. Comparison of retinal thickness in normal eyes using Stratus and Spectralis optical coherence tomography. *Invest Ophthalmol Vis Sci.* 2010;51:2644–2647.
 47. Hassenstein A, Meyer CH. Clinical use and research applications of Heidelberg retinal angiography and spectral-domain optical coherence tomography - a review. *Clin Exp Ophthalmol.* 2009;37:130–143.

48. Carroll J, Dubra A, Gardner JC, et al. The effect of cone opsin mutations on retinal structure and the integrity of the photoreceptor mosaic. *Invest Ophthalmol Vis Sci.* 2012;53:8006–8015.
49. Georgiou M, Kalitzeos A, Patterson EJ, Dubra A, Carroll J, Michaelides M. Adaptive optics imaging of inherited retinal diseases. *Br J Ophthalmol.* 2018;102:1028–1035.
50. *SPECTRALIS Product Family User Manual Software Version 6.9*: Heidelberg Engineering GmbH; 2017:185–186.
51. Lima LH, Cella W, Greenstein VC, et al. Structural assessment of hyperautofluorescent ring in patients with retinitis pigmentosa. *Retina (Philadelphia, PA).* 2009;29:1025–1031.
52. Lujan BJ, Roorda A, Croskrey JA, et al. Directional optical coherence tomography provides accurate outer nuclear layer and Henle fiber layer measurements. *Retina (Philadelphia, PA).* 2015;35:1511–1520.
53. Georgiou M, Kane T, Tanna P, et al. Prospective cohort study of childhood-onset Stargardt disease: fundus autofluorescence imaging, progression, comparison with adulthood-onset disease, and disease symmetry. *Am J Ophthalmol.* 2020;211:159–175.