# Why birdshot retinochoroiditis should rather be called 'HLA-A29 uveitis'?

Carl P Herbort Jr,<sup>1,2</sup> Carlos Pavésio,<sup>3</sup> Phuc LeHoang,<sup>4</sup> Bahram Bodaghi,<sup>4</sup> Christine Fardeau,<sup>4</sup> Philippe Kestelyn,<sup>5</sup> Piergiorgio Neri,<sup>6</sup> Marina Papadia<sup>1,7</sup>

#### BIRDSHOT RETINOCHOROIDITIS: THE ORIGINS OF THE DISEASE NAME

Birdshot retinochoroiditis (BRC) is a uveitis predominantly affecting the posterior segment of the eye with dual, independent retinal and choroidal inflammation and almost only seen in Caucasians. 1 2 Ryan and Maumenee first described the bilateral retinochoroidal inflammatory disease in early 1980, reporting on 13 patients.<sup>2</sup> These authors called it 'birdshot retinochoroidopathy' because they found that lesions had a pattern comparable to that seen in wounds produced by birdshot shotguns. Later in 1980, Kaplan and Aaberg published a series of four similar cases 'involving a choroidal and retinal pigment epithelium disease not previously described', which they also called birdshot retinochoroidopathy.3 In 1981, Gass described 11 similar cases and called the disease vitiliginous chorioretinitis.<sup>4</sup>

In these first articles on the disease, clinicians had no choice but to rely on fundus examination and fluorescein angiography (FA). Therefore, the striking choroidal involvement seen on fundus examination was at the origin of the eponym the authors chose to give to the disease, because both 'birdshot' and 'vitiliginous' refer to the typical rice-shaped, depigmented choroidal birdshot fundus lesions (BFLs) that strongly and specifically characterised the condition. Of the two designations, 'birdshot' became the universally used and accepted term. It is

understandable that such remarkable choroidal signs determined the naming of the disease because the retinal and FA signs were so much less specific and pathognomonic. Nevertheless, an important FA sign was noted by Gass, who observed retinal vasculitis of small and large vessels and the profuse leakage of fluorescein into the retina in the early disease, as well as a reduced presence of fluorescein in the large veins. He interpreted this feature as a substantial delay in retinal arteriovenous circulation, an explanation that was later shown to be inexact, thanks to the use of dual FA/indocyanine green angiography

(ICGA) (see below).<sup>5</sup> Retinal involvement was accounted for by calling the disease a retinochoroiditis or a chorioretinitis. Often the disease was also called a retinochoroidopathy or a chorioretinopathy, which was inadequate because it is clearly inflammatory, so that the suffix '-itis' should have been used.

## THE IMPORTANCE OF HLA-A29 HISTOCOMPATIBILITY ANTIGEN AS A DISEASE-DEFINING CRITERION

Association of BRC with the HLA-A29 major tissue histocompatibility (MHC) antigen was first reported in 1982, 2 years after the entity was originally described. The association rate was estimated to be approximately 95% in subsequent reports. LeHoang *et al*<sup>9</sup> found that BRC was associated with the HLA-A29-2 subtype, with a subsequent study confirming this link as well as an association with the HLA-A29-1 subtype. The HLA-A29 MHC antigen is present in around 7% of Caucasian populations. It is increasingly

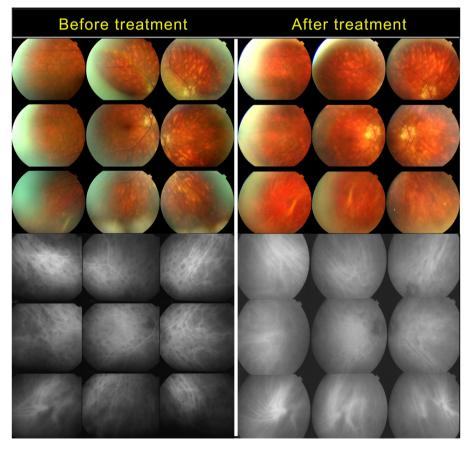

**Figure 1** Birdshot fundus lesions (BFLs) do not correspond to hypofluorescent dark dots (HDDs). Case of birdshot retinochoroiditis that lasted for >5 years before the patient agreed to treatment. Top left: untreated patient; many BFLs are present in the fundus. Bottom left, indocyanine green angiography (ICGA) frame, the presence of numerous HDDs indicating active disease; however, there are more angiographically silent BFLs than HDDs. Top right: the fundus after 7 years of treatment with persisting BFLs. Bottom right: ICGA frame showing that neither resolved HDDs nor BFLs appear on ICGA (angiographically silent).

Correspondence to Dr Carl P Herbort Jr, Retinal and Inflammatory Eye Diseases, Centre for Ophthalmic Specialized Care (COS), Rue Charles-Monnard 6, Lausanne CH-1003, Switzerland; cph@herbortuveitis.ch

<sup>&</sup>lt;sup>1</sup>Retinal and Inflammatory Eye Disease, Centre for Ophthalmic Specialized Care (COS), Clinic Montchoisi Teaching Centre, Lausanne, Switzerland; <sup>2</sup>University of Lausanne, Lausanne, Switzerland; <sup>3</sup>National Institute for Health Research Biomedical Research Centre at Moorfields Eye Hospital NHS Foundation Trust and UCL Institute of Ophthalmology, London, UK; <sup>4</sup>Department of Ophthalmology, DHU View Maintain, La Pitié Salpêtrière University Hospital, Université Pierre et Marie Curie, Paris, France; <sup>5</sup>Department of Ophthalmology, University of Ghent, Ghent, Belgium; <sup>6</sup>Department of Clinical and Experimental Medicine, Ocular Immunology Unit, The Eye Clinic, Ospedali Riuniti di Ancona, Polytechnic University of Marche-Ancona, Ancona, Italy; <sup>7</sup>Department of Ophthalmology, Ospedale Padre Antero Micone, Genova, Genova, Italy

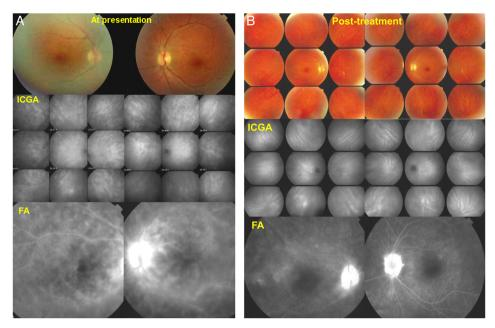

Figure 2 (A) Case of birdshot retinochoroiditis diagnosed before birdshot fundus lesions (BFLs) were visible. Top: fundus pictures of the right and left eye. No BFLs seen. Middle: indocyanine green angiography (ICGA) showing numerous HDDs on both sides. Bottom: diffuse retinal vasculitis involving veins of all sizes with diffuse leakage. (B) Same case as (A) after 10 years of immunosuppressive therapy. Top: fundus pictures of right and left eye showing absence of typical BFLs. Middle: ICGA shows a totally normal choroid indicating that the choroid is responding easily to immunosuppressive therapy with resolution of all lesions. Bottom: fluorescein angiography (FA) shows that retinal vasculitis is substantially improved; however, discreet leakage is still present, and there is bilateral disc hyperfluorescence.

#### Box 1 Global diagnostic criteria for birdshot retinochoroiditis (BRC)/HLA-A29 uveitis

- 1. Presence of vitritis in one or both eyes (required)
- 2. Presence of retinal vasculitis in one or both eyes (required)
- 3. Stromal choroiditis, as evidenced by ICGA, in both eyes (required)
- 4. HLA-A29 antigen positivity (required)
- 5. Visual field anomalies in one or both eyes (supportive)
- 6. Absence of extraocular inflammatory site (supportive)
- Presence of rice-shaped depigmented 'birdshot lesions' (BRC fundus lesions) (strongly supportive but not required)

BRC, birdshot retinochoroiditis; ICGA, indocyanine green angiography.

likely that the association is closer to 100% rather than >95% because false negatives were not so rare when the antibody testing method was used. 12 The rate of false-negative results could be reduced with PCR-based testing. 12 The disease has no known extraocular inflammation sites and vet features the strongest known HLA association with an MHC antigen with a greatly increased OR of 157.5 for the disease when the HLA-A29.02 allele is present.<sup>13</sup> Truly HLA-A29-negative birdshot patients are a rarity if they exist at all, and restricting the diagnosis to PCR-positive HLA-A29 patients would exclude a very tiny proportion of cases, if any. Therefore, the presence of HLA-A29 antigen should be considered an essential criterion for diagnosing BRC.

## ICGA IS ESSENTIAL IN DETECTING OCCULT CHOROIDITIS AND PERFORM EARLY DIAGNOSIS

Together with HLA testing, the second most important element that has drastically changed the appraisal of BRC was the fact that ICGA became available to image the choroid. ICGA first came into clinical use in the early 1990s and enabled insight into choroidal inflammation. <sup>14</sup> One substantial advantage of this method was that it made possible the detection of occult choroidal lesions that were inaccessible using other investigational methods. <sup>15</sup> ICGA allowed clinicians to subdivide choroidal inflammation into choriocapillaritis entities (eg, acute posterior multifocal placoid pigment epitheliopathy or idiopathic multifocal choroiditis) and stromal choroiditis

(eg, Vogt-Koyanagi-Harada (VKH) disease and BRC). 17 18

ICGA findings in BRC were standardised in 1999. 19 Relevant ICGA signs for diagnosis and disease monitoring are the presence of hypofluorescent dark dots (HDDs) and fuzziness of large choroidal vessels. HDDs were suspected to arise from spaceoccupying stromal inflammatory foci, a hypothesis that Gaudio et al<sup>20</sup> confirmed histopathologically. Many HDDs in BRC become isofluorescent on late angiographic frames, which indicates that (unlike in VKH) lesions do not occupy the full thickness of the choroidal stroma and do not involve the inner choroid.21 Fuzziness of choroidal vessels indicates vasculitis of large choroidal vessels.14

In several reports, HDDs were thought and reported to be the angiographic expression of BFLs.<sup>22</sup> They are not, however, because we now know that BFLs are silent on ICGA and correspond to inactive depigmented cicatricial areas where pigment has been destroyed by the inflammatory mechanism. BFLs can coexist with HDDs, meaning that the disease has been present for some time and is still active (figure 1). On the other hand, HDDs may be absent in the presence of BFLs, meaning that the disease is no longer active and that what we see are simply areas devoid of melanocytes, marking regions of previously active stromal choroiditis (figure 1).

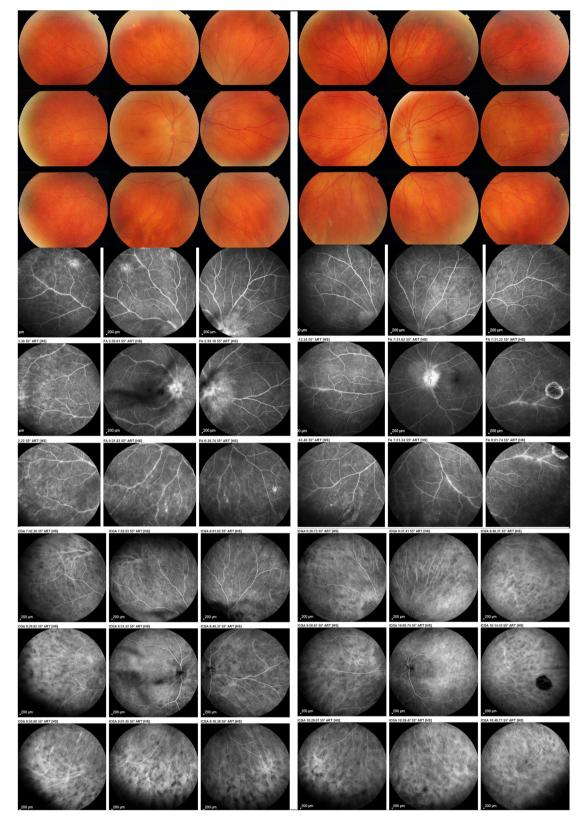

**Figure 3** Case of birdshot retinochoroiditis without birdshot fundus lesions at presentation. The patient was referred for retinal vasculitis and also complained of floaters bilaterally. Posterior segment showed numerous vitreous opacities but no fundus lesions (top). Middle: diffuse retinal vasculitis in both eyes. Bottom: typical indocyanine green angiography signs of stromal choroiditis with numerous HDDs and non-recognizable pattern of choroidal vessels. The patient was immediately tested for the presence of HLA-A29 antigen, which was indeed positive.

HDDs resolved in treatment-naïve patients with BRC having BFLs without affecting substantially their size or

number,<sup>23</sup> precisely because BFLs correspond to areas of depigmentation that no longer have any active inflammation once

the stromal pigment islets have been 'digested'. This explains why BRC fundus lesions are angiographically silent. The

third scenario that can arise consists of HDDs without BFLs, indicating early disease before cicatricial depigmentation has occurred (see below) (figure 2).

ICGA also demonstrated that choroidal and retinal inflammation develop independently, showing that areas of retinal capillary leakage seen on FA do not correspond to HDDs.<sup>24</sup> Dual FA/ICGA makes it clear that choroidal inflammation promptly responds to therapy, whereas retinal inflammation is more resistant and is responsible for most of the symptoms and morbidity caused by the disease.<sup>25</sup>

ICGA also made it possible to explain the apparent perfusion delay of retinal veins reported by Gass, which in fact is a 'pseudo-delay' caused by massive extrusion of fluorescein into the retina, while ICGA retinal arteriovenous circulation time is normal.<sup>5</sup>

## ICGA, CRUCIAL FOR EARLY DIAGNOSIS/EARLY TREATMENT, MODIFIED THE PHENOTYPE OF BRC

By far the most important impact of ICGA in BRC was that choroidal involvement can be detected before the typical choroidal birdshot lesions are seen on funduscopy (figure 2).<sup>26</sup> Moreover, among patients treated before the development of BFLs, the appearance of such lesions could be prevented altogether in five of six cases treated within a mean of 6.5 months of the onset of symptoms. In addition, such lesions were not observed during a mean follow-up period of 10 years under treatment, implying a change in the phenotype of BRC (figure 2).<sup>23</sup> In this regard, BRC behaved like VKH, another stromal choroiditis in which early, aggressive and prolonged treatment can prevent the development of sunset glow fundus.<sup>27</sup> The preponderant role of ICGA in BRC has been reported by several groups in Europe and recently also in the USA. 19 28-30 Indeed, prevention of BRC fundus lesions requires early diagnosis, which is not possible with the present diagnostic criteria.

### THE NEED FOR APPROPRIATE DIAGNOSTIC CRITERIA OF BRC

In 2006, a group of experts published research criteria for the diagnosis of BRC. <sup>31</sup> However, these criteria fail to truly characterise BRC, especially early stage disease. The major shortcomings are the omission of ICGA signs, which are present in 100% of cases <sup>19</sup> <sup>23</sup>; the lack of any reference to the visual field changes that are present in almost 100% of cases at presentation, depending on the onset of symptoms <sup>32</sup> <sup>33</sup>; the characterisation of HLA-A29 antigen as

a merely supporting factor, even though it is present in almost 100% of cases when PCR testing is used and the lack of acknowledgement that keratic precipitates cannot be an exclusion criterion because they are present in 15.8%–23% of treatment-naïve patients.<sup>2</sup> <sup>4</sup> <sup>34</sup> In our series, the 3/19 (15.8%) patients with keratic precipitates had been evolving for more than 3 years without treatment.<sup>34</sup>

There is an urgent need for new and proper diagnostic criteria for the appropriate appraisal and management of BRC, especially for early disease. In our studies, we used the following criteria for the diagnosis of BRC: (1) presence of vitritis and retinal vasculitis in one or both eves. (2) visual field anomalies in one or both eyes, (3) stromal choroiditis as evidenced by ICGA in both eyes (required), HLA-A29 antigen positivity (required) and absence of extraocular inflammation sites. An additional (but not any more requested) strongly suggestive criterion is the presence of BFLs. Such criteria are to be recommended for use in clinical practice as they correspond to the reality of the disease presentation (box 1).

### HLA-A29 UVEITIS, A MORE APPROPRIATE NAME FOR BRC?

In case of fulfilment of the above-listed clinical and investigational (especially angiographic) characteristics, birdshot cases can be expected to be associated with HLA-A29 positivity almost 100% of the time as long as PCR methodology is used; this rate is by far the highest known association with HLA a disease. Furthermore, if the diagnostic criteria cited here are used together with HLA-A29 determination, early diagnosis before the pathognomonic BFLs are seen, becomes possible. It would therefore be justified and even advisable to rename the disease after the most frequent characteristic element associated with it, the HLA-A29 antigen, which must be elevated to a disease-defining criterion. Indeed, in the early stage of disease, birdshot lesions are not disease defining, and classically relying on their presence leads to diagnostic delay when early diagnosis and treatment are so important.<sup>33</sup>

In practice, cases devoid of fundus lesions that were referred to us with vitritis and FA signs compatible with BRC usually were sent with the a diagnosis of retinal vasculitis (figure 3). When performing ICGA, which is absolutely necessary with such a constellation, the presence of bilateral ICGA angiographic signs including HDDs and fuzziness of vessels invariably led to HLA testing.

HLA-A29 positivity confirmed the diagnosis in the absence of any BFLs, making HLA-A29 antigen rather than BFLs the hallmark of the disease.

### PERSPECTIVE AND CONCLUDING REMARKS

BRC has been characterised by a strong clinical phenotype since its initial description. Subsequently, additional and even stronger investigational disease-defining criteria have become available. HLA-A29 histocompatibility antigen was first estimated to be present in up to 95% of BRC cases, but was finally found to be present in almost 100% of cases when PCR methodology was used. 12 Long-neglected ICGA showed a stromal choroiditis in 100% of cases. Together, these two strong disease-defining criteria have opened the way to early diagnosis of the disease, no longer requiring the presence of BFLs, representing a diagnostic delay until BFLs appear. Recent data have even shown that in case of early and sustained treatment, birdshot lesions are prevented altogether, changing the phenotype of BRC.<sup>23</sup> In this context of a disease without BFL, the traditional name no longer corresponds to the new reality of this clinical entity. To retain it could even have a deleterious effect on disease management by delaying therapeutic intervention during the wait for birdshot lesions to arise. 'HLA-A29 uveitis' more adequately reflects the current, updated clinical context. This name change would have the same implications as HLA-B27 uveitis because terms reference diseases which the etiopathogenicity is unknown but the exact course of the disease is well-established.

Competing interests None declared.

**Provenance and peer review** Commissioned; externally peer reviewed.



#### OPFN ACCESS

**Open Access** This is an Open Access article distributed in accordance with the Creative Commons Attribution Non Commercial (CC BY-NC 4.0) license, which permits others to distribute, remix, adapt, build upon this work non-commercially, and license their derivative works on different terms, provided the original work is properly cited and the use is non-commercial. See: http://creativecommons.org/licenses/by-nc/4.0/



**To cite** Herbort CP, Pavésio C, LeHoang P, et al. Br J Ophthalmol 2017;**101**:851–855.

Published Online First 17 March 2017

*Br J Ophthalmol* 2017;**101**:851–855. doi:10.1136/bjophthalmol-2016-309764

#### **REFERENCES**

- 1 Gasch AT, Smith JA, Whitcup SM. Birdshot retinochoroidopathy. *Br J Ophthalmol* 1999;83:241–9.
- 2 Ryan SJ, Maumenee AE. Birdshot retinochoroidopathy. *Am J Ophthalmol* 1980;89:31–45.
- Kaplan HJ, Aaberg TM. Birdshot retinochoroidopathy. *Am J Ophthalmol* 1980:90:773–82.
- 4 Gass JDM. Vitiliginous chorioretinitis. *Arch Ophthalmol* 1981:99:1778–87.
- 5 Guex-Crosier Y, Herbort CP. Prolonged retinal arterio-venous circulation time by fluorescein but not by indocyanine green angiography in birdshot chorioretinopathy. *Ocul Immunol Inflamm* 1997:5:203–6.
- 6 Nussenblatt RB, Mittal KK, Ryan S, et al. Birdshot retinochoroidopathy associated with HLA-A29 antigen and immune responsiveness to retinal S-antigen. Am J Ophthalmol 1982;94:147–58.
- 7 Baarsma GS, Priem HA, Kijlstra A. Association of birdshot retinochoroidopathy and HLA-A29 antigen. Curr Eye Res 1990;9(Suppl):63–8.
- Brézin AP, Monnet D, Cohen JH, et al. HLA-A29 and birdshot chorioretinopathy. Ocul Immunol Inflamm 2011:19:397–400.
- 9 LeHoang P, Ozdemir N, Benhamou A, et al. HLA-A29.2 subtype associated with birdshot retinochoroidopathy. Am J Ophthalmol 1992;113:33–5.
- Levinson RD, Rajalingam R, Park MS, et al. Human leukocyte antigen A29 subtypes associated with birdshot retinochoroidopathy. Am J Ophthalmol 2004;138:631–4.
- Wee R, Papaliodis G. Genetics of birdshot chorioretinopathy. Semin Ophthalmol 2008;23:53–7.
- Wender JD, Fu AD, Jumper JM, et al. False negative antibody-based HLA-A29 typing in two patients with birdshot chorioretinopathy. Br J Ophthalmol 2008;92:1153–4.

- Kuiper JJ, Van Setten J, Ripke S, et al. A genomewide association study identifies a functional ERAP2 haplotype associated with birdshot chorioretinopathy. Hum Mol Genet 2014;23:6081–7.
- 14 Herbort CP, LeHoang P, Guex-Crosier Y. Schematic interpretation of indocyanine green angiography in posterior uveitis using a standard angiographic protocol. *Ophthalmology* 1998;105:432–40.
- Herbort CP, Mantovani A, Papadia M. Use of indocyanine green angiography in uveitis. Int Ophthalmol Clin 2012;52:13–31.
- Herbort CP, Neri P, Abu El Asrar AA, et al. Is ICGA still relevant in inflammatory eye disorders? Why this question has to be dealt with separately from other eye conditions. Retina 2012;32:1701–3.
- Herbort CP, Papadia M, Mantovani A. Classification of choroiditis based on inflammatory lesion process rather than fundus appearance: enhanced comprehension through the ICGA concepts of the iceberg and jellyfish effects. Klin Monbl Augenheilk 2012;229:306–13.
- Bouchenaki N, Herbort CP. Stromal choroiditis. In: Pleyer U, Mondino B, eds. Essentials in ophthalmology: uveitis and immunological disorders. Berlin, Heidelberg, New York: Springer, 2004:234–53.
- 19 Fardeau C, Herbort CP, Kullmann N, et al. Indocyanine green angiography in birdshot chorioretinopathy. Ophthalmology 1999;106:1928–34.
- Gaudio PA, Kaye DB, Crawford JB. Histopathology of birdshot retinochoroidopathy. Br J Ophthalmol 2002;86:1439–41.
- 21 Papadia M, Herbort CP. Reappraisal of birdshot retinochoroiditis (BRC): a global approach. Graefes Arch Clin Exp Ophthalmol 2013;251:861–9.
- 22 Leder HA, Galor A, Thorne JE, et al. Disappearance of classic birdshot spots after immunosuppression with tacrolimus and mycophenolate mofetil. Br J Ophthalmol 2008;92:291.
- 23 Knecht PB, Papadia M, Herbort CP. Early and sustained treatment modifies the phenotype of birdshot retinochoroiditis. *Int Ophthalmol* 2014;34:563–74.
- 24 Herbort CP, Probst K, Cimino L, *et al.* Differential inflammatory involvement in retina and choroid in

- birdshot chorioretinopathy. *Klin Monbl Augenheilkd* 2004;221:351–6.
- Papadia M, Jeannin B, Herbort CP. OCT findings in birdshot chorioretinitis: a glimpse into retinal disease evolution. *Ophthalmic Surg Lasers Imaging* 2012;43: \$25–31.
- 26 Papadia M, Herbort CP. Indocyanine green angiography (ICGA) is essential for the early diagnosis of birdshot chorioretinopathy. Klin Monbl Augenheilkd 2012;229:348–52.
- 27 Bouchenaki N, Herbort CP. Indocyanine green angiography guided management of Vogt-Koyanagi-Harada disease. J Ophthalmic Vis Res 2013;6: 241–8
- 28 Howe LJ, Stanford MR, Graham EM, et al. Choroidal abnormalities in birdshot chorioretinopathy: an indocyanine green angiography study. Eye (Lond) 1997;11(Pt 4):554–9.
- 29 Desmettre T, Cohen SY, Devoisselle JM, et al. Current uses and indications of indocyanine green angiography. J Fr Ophtalmol 2011;34:568–82.
- Reddy AK, Gonzalez MA, Henry CR, et al. Diagnostic sensitivity of indocyanine green angiography for birdshot chorioretinopathy. JAMA Ophthalmol 2015;133:840–3.
- 31 Levinson RD, Brezin A, Rothova A, et al. Research criteria for the diagnosis of birdshot chorioretinopathy: results of an international consensus conference. Am J Ophthalmol 2006;141:185–7. http://dx.doi.org/10.1016/j. aio.2005.08.025
- 32 de Courten C, Herbort CP. Potential role of computerized visual field testing for the appraisal and follow-up of birdshot chorioretinopathy. *Arch Ophthalmol* 1998;116:1389–91.
- Thorne JE, Jabs DA, Kedhar SR, et al. Loss of visual field among patients with birdshot chorioretinopathy. Am J Ophthalmol 2008;145:23–8.
- 34 Knecht PB, Papadia M, Herbort CP. Granulomatous keratic precipitates in birdshot retinochoroiditis. *Int Ophthalmol* 2013;33:133–7.
- Papadia M, Herbort CP Jr. New concepts in the appraisal and management of birdshot retinochoroiditis, a global perspective. *Int Ophthalmol* 2015;35:287–301.