Serveur Académique Lausannois SERVAL serval.unil.ch

Author Manuscript

Faculty of Biology and Medicine Publication

This paper has been peer-reviewed but dos not include the final publisher proof-corrections or journal pagination.

Published in final edited form as:

Title: Pasteurella multocida zoonotic ascending infection: an unusual

cause of tubo-ovarian abscess.

Authors: Baud D, Bizzini A, Jaton K, Achtari C, Prod'hom G, Greub G

Journal: Vector borne and zoonotic diseases

Year: 2012 Jan

Volume: 12

Issue: 1

Pages: 84-5

DOI: 10.1089/vbz.2011.0610

In the absence of a copyright statement, users should assume that standard copyright protection applies, unless the article contains an explicit statement to the contrary. In case of doubt, contact the journal publisher to verify the copyright status of an article.





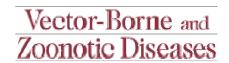

Vector-Borne and Zoonotic Diseases: http://mc.manuscriptcentral.com/vbz

PASTEURELLA MULTOCIDA ZOONOTIC ASCENDING INFECTION: AN UNUSUAL CAUSE OF TUBOOVARIAN ABSCESS

Journal:	Vector-Borne and Zoonotic Diseases
Manuscript ID:	VBZ-2011-0610.R1
Manuscript Type:	Short Communication
Date Submitted by the Author:	n/a
Complete List of Authors:	Baud, David; University Hospital Centre and University of Lausanne, Maternity, Obstetrics and Gynecology Bizzini, Alain; University Hospital Centre and University of Lausanne, Institute of Microbiology Jaton, Katia; University Hospital Centre and University of Lausanne, Institute of Microbiology Achtari, Chahin; University Hospital Centre and University of Lausanne, Maternity, Obstetrics and Gynecology Prod'hom, Guy; University Hospital Centre and University of Lausanne, Institute of Microbiology Greub, Gilbert; University Hospital Centre and University of Lausanne, Institute of Microbiology; University Hospital Centre and University of Lausanne, Infectious diseases Service
Keyword:	Zoonotic
Abstract:	We report a tubo-ovarian abscess due to Pasteurella multocida. This zoonotic infection was likely of ascending origin, since Pasteurella was also isolated from vaginal swab.

SCHOLARONE™ Manuscripts

PASTEURELLA MULTOCIDA ZOONOTIC ASCENDING INFECTION:

AN UNUSUAL CAUSE OF TUBOOVARIAN ABSCESS

David Baud^{1*}, Alain Bizzini^{2*}, Katia Jaton², Chahin Achtari¹, Guy Prod'hom² and Gilbert Greub^{2,3}

Corresponding author: Gilbert Greub

Institute of Microbiology

University Hospital Center and University of Lausanne

Bugnon 48

1011 Lausanne

SWITZERLAND

Phone: (00) 41 21 314 49 79

Fax: (00) 41 21 314 40 60

Email: gilbert.greub@chuv.ch

Word count: 487 (main text), 25 (abstract)

^{*} Equally contributing authors

¹ Department of Obstetrics and Gynaecology, University Hospital of Lausanne, Maternity-CHUV, Lausanne, Switzerland

² Institute of Microbiology, University Hospital Centre and University of Lausanne, Lausanne, Switzerland

³ Infectious diseases Service, University Hospital Centre and University of Lausanne, Lausanne, Switzerland

ABSTRACT:

We report a tubo-ovarian abscess due to *Pasteurella multocida*. This zoonotic infection was likely of ascending origin, since *Pasteurella* was also isolated from vaginal swab.

Keywords: Pasteurella multocida, tubo-ovarian abscess, zoonotic

infection, urogenital infection

TEXT

A 34-year old woman, gravida 1, para 1, with an uneventful past medical and surgical history, presented after two months of worsening low abdominal pain and flu-like syndrome. She exhibited no urinary, digestive or pulmonary symptoms. She had normal regular menstrual cycles and did not present any past gynaecological problems. A copper intra-uterine device (IUD) was inserted three years ago after the birth of her first child. She was living alone and denied any sexual partners for 2 years.

Her admission vital signs were normal, with temperature of 37°C. Physical examination showed diffuse tenderness of the low abdomen. Cervical examination revealed bilateral pelvic tenderness. Vaginal discharge appeared physiologic. The patient denied any contact with pets or other animals, except her parents' two dogs, who she regularly takes care of. However, she did not present any skin lesions or scratches.

Laboratory analysis showed a white cell count of 20'000 cell/µl and a CRP of 276 mg/l. The patient immediately received amoxicillin-clavulanate, metronidazole and doxycycline intravenously, but developed spiking fever after treatment initiation. Thoraco-abdominal CT-scan revealed a 7 cm right-sided abdominal mass and multiple retro-peritoneal adenopathies. Vaginal ultrasound confirmed the presence of an organised tubo-ovarian abscess (Figure 1A), without free abdominal liquid. The patient underwent laparoscopy, which showed a pelvic mass adherent to bowel, the omentum and to the posterior wall of the uterus. Despite inflammation of the peritoneum, there was neither intraperitoneal pus nor adhesions. There was no evidence of diverticulitis or appendicitis. During laparoscopic adhesiolysis, this adherent mass ruptured, showing a caseous thick content (Figure 1B).

Postoperatively, the patient defervesced rapidly under the same intravenous antibiotics. Serologies (HIV, HBV and HCV) were all negative. Histopathology showed a tubo-ovarian empyema. Blood, urine and IUD cultures remained sterile. All samples were PCR negative

for *Chlamydia trachomatis*, *Neisseria gonorrhoeae* and *Mycobacterium tuberculosis*. A broad-spectrum 16SrRNA eubacterial PCR performed on the abdominal washing and on the caseous tubo-ovarian abscess revealed *Pasteurella multocida* DNA. Later, conventional cultures of these samples demonstrated the presence of *P. multocida* after enrichment step and two colonies were recovered from vaginal swab primocultures. The patient was discharged on day 5 post-surgery and underwent a 14-day course of oral amoxicillin-clavulanate, with a favourable outcome.

Pasteurella multocida is a gram-negative coccobacillus present in oral flora of domestic and wild animals [1]. Human infection is rare and mostly seen in children or immuno-compromised patients [2]. Zoonotic transmission results from pet bites or scratches [3] and can cause severe infections, including pneumonia, necrotizing fasciitis, septic shock and meningitis. Pasteurella multocida infection of the uro-genital tract has been reported [4-10] related to miscarriage in pregnant women [11].

Previously described *Pasteurella multocida* tubo-ovarian abscesses have been associated with bacteremia secondary to pet scratches or bites [4, 6, 7]. <u>A Pasteurella multocida</u> bacteremia may lead to a secondary tuboovarian localization and subsequently to vaginal discharge containing the bacterium. In our case, *Pasteurella multocida* was recovered from both hte vaginal swab and tubo-ovarian abscess. <u>Since the patient had neither skin bite, scratches nor a positive history of such events,</u> an ascending <u>vaginal Pasteurella</u> infection may <u>have occurred</u>. Tubo-ovarian abscess secondary to such an uncommon organism, likely of zoonotic origin, should be considered in absence of other more common etiology in the differential diagnosis of pelvic inflammatory disease.

ACKNOWLEDGMENTS

We warmly thanks Olivier Cottier for laparoscopic images, Malgorzata Kempf Haber for ultrasound images and the laboratory technicians of the diagnostic microbiology laboratory of the University Hospital of Lausanne, Switzerland. We thank Paulina Cybulska for critical review of the manuscript. David Baud is supported by the "Société Académique Vaudoise" through the "Paul Blanc" grant, the SICPA Foundation, "Air Canada Travel Grant" and the Foundation for Research and Development in Gynecology and Obstetrics of Lausanne, Switzerland. Gilbert Greub is supported by the Leenards Foundation through a career award entitled Bourse Leenards pour la relève académique en médecine clinique à Lausanne.

DISCLOSURE STATEMENT

No competing financial interests exist.

Reference List

- (1) Oehler RL, Velez AP, Mizrachi M, Lamarche J, Gompf S. Bite-related and septic syndromes caused by cats and dogs. Lancet Infect Dis 2009 Jul; 9(7):439-47.
- (2) Kristinsson G. Pasteurella multocida infections. Pediatr Rev 2007 Dec; 28(12):472-3.
- (3) Iaria C, Cascio A. Please, do not forget *Pasteurella multocida*. Clin Infect Dis 2007 Oct 1; 45(7):940.
- (4) Teng FY, Cardone JT, Au AH. *Pasteurella multocida* tubo-ovarian abscess in a virgin. Obstet Gynecol 1996 May; 87(5 Pt 2):883.
- (5) Lukban JC, Baker MS. *Pasteurella multocida* isolation from a tuboovarian abscess. A case report. J Reprod Med 1995 Aug; 40(8):603-5.
- (6) Rowe J, Mikuta J. Cat-scratch salpingitis. N Engl J Med 1992 Nov 5; 327(19):1395-6.
- (7) Myckan KA, Booth CM, Mocarski E. *Pasteurella multocida* bacteremia and tuboovarian abscess. Obstet Gynecol 2005 Nov; 106(5 Pt 2):1220-2.
- (8) Liu W, Chemaly RF, Tuohy MJ, LaSalvia MM, Procop GW. *Pasteurella multocida* urinary tract infection with molecular evidence of zoonotic transmission. Clin Infect Dis 2003 Feb 15; 36(4):E58-E60.
- (9) Loiez C, Wallet F, Husson MO, Courcol RJ. *Pasteurella multocida* and intrauterine device: a woman and her pets. Scand J Infect Dis 2002; 34(6):473.
- (10) Riley UB, De P. *Pasteurella multocida*--an uncommon cause of obstetric and gynaecological sepsis. J Infect 1995 Jul; 31(1):51-3.
- (11) Waldor M, Roberts D, Kazanjian P. In utero infection due to *Pasteurella multocida* in the first trimester of pregnancy: case report and review. Clin Infect Dis 1992 Feb; 14(2):497-500.

FIGURE 1

Ultrasound (A) and laparoscopic (B) pictures showing the tubo-ovarian abscess and its caseous content.

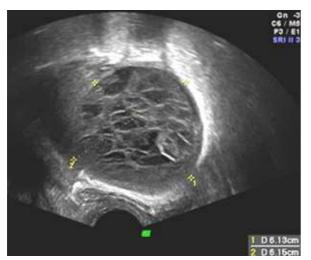

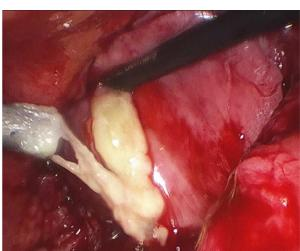

A B

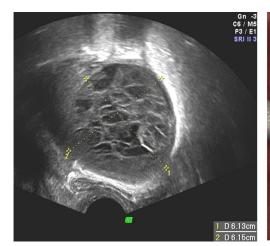

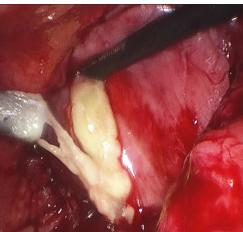

Ultrasound (A) and laparoscopic (B) pictures showing the tubo-ovarian abscess and its caseous content. 183x84mm~(300~x~300~DPI)