

Serveur Académique Lausannois SERVAL serval.unil.ch

Author Manuscript

Faculty of Biology and Medicine Publication

This paper has been peer-reviewed but does not include the final publisher proof-corrections or journal pagination.

Published in final edited form as:

Title: Performance of 18F-FET versus 18F-FDG-PET for the diagnosis and grading of brain tumors: systematic review and meta-analysis.

Authors: Dunet V, Pomoni A, Hottinger A, Nicod-Lalonde M, Prior JO

Journal: Neuro-oncology

Year: 2016 Mar

Issue: 18

Volume: 3

Pages: 426-34

DOI: [10.1093/neuonc/nov148](https://doi.org/10.1093/neuonc/nov148)

In the absence of a copyright statement, users should assume that standard copyright protection applies, unless the article contains an explicit statement to the contrary. In case of doubt, contact the journal publisher to verify the copyright status of an article.

Performance of ^{18}F -FET versus ^{18}F -FDG-PET for the diagnosis and grading of brain tumors: Systematic review and meta-analysis

**Vincent Dunet¹, Anastasia Pomoni², Andreas Hottinger^{3,4},
Marie Nicod-Lalonde², John O. Prior²**

Department of ¹Radiology, ²Nuclear Medicine, ³Clinical Neurosciences, ⁴Oncology, Lausanne University Hospital, Rue du Bugnon 46, CH-1011, Lausanne, Switzerland

Running title: Meta-analysis on FET vs. FDG-PET in brain tumors

Corresponding author: Dr. Vincent Dunet, MD, BSc, Department of Radiology, Lausanne University Hospital, Rue du Bugnon 46, 1011, Lausanne, Switzerland. Phone: +41213144444 Fax: +41213144443. E-mail: Vincent.Dunet@chuv.ch

Funding: The authors declare they did not receive any funding for this study.

Conflicts of interest: The authors do not declare any potential conflict of interest relevant to this article.

Word count: 5'962

ABSTRACT (241 words)

Background: For the past decade ^{18}F -Fluoro-ethyl-L-tyrosine (FET) and ^{18}F -fluoro-deoxy-glucose (FDG) positron emitting tomography (PET) have been used for the assessment of patients with brain tumor. However, direct comparison studies only reported limited number of patients. Our purpose was to compare the diagnostic performance of FET and FDG-PET.

Methods: We examined studies published between January 1995 and January 2015 in the PUBMED database. To be included the study should: 1) use FET and FDG-PET for the assessment of patients with isolated brain lesion 2) use histology as the gold standard. Analysis was performed on a per patient basis. Study quality was assessed with STARD and QUADAS criteria.

Results: Five studies (119 patients) were included. For the diagnosis of brain tumor, FET-PET demonstrated a pooled sensitivity of 0.94 (95% confidence interval [CI]: 0.79-0.98) and pooled specificity of 0.88 (95%CI:0.37-0.99), with an area under the curve (AUC) of 0.96 (95%CI:0.94-0.97), a positive likelihood ratio (LR+) of 8.1 (95%CI:0.8-80.6) and negative likelihood ratio (LR-) of 0.07 (95%CI: 0.02-0.30) while FDG-PET demonstrated a sensitivity of 0.38 (95%CI:0.27-0.50) and specificity of 0.86 (95%CI:0.31-0.99), with an AUC of 0.40 (95%CI:0.36-0.44), a LR+ of 2.7 (95%CI:0.3-27.8) and LR- of 0.72 (95%CI:0.47-1.11). Target-to-background ratios of either FDG or FET however allow distinction between low and high-grade gliomas ($p>0.11$).

Conclusions:

For brain tumor diagnosis, FET-PET performed much better than FDG and should be preferred when assessing a new isolated brain tumor. For glioma grading, both tracers however showed similar performances.

N-O-D-15-00235R1

Keywords: PET, brain tumor, meta-analysis, ^{18}F -Fluoro-ethyl-tyrosine, ^{18}F -Fluoro-deoxy-glucose

INTRODUCTION

Primary brain tumors have an annual age-adjusted incidence rate of 28 per 100'000 in adults. Gliomas represent 28% of all tumors but 80% of malignant tumors ¹. The World Health Organization (WHO) currently divides gliomas in four grades. Grade I and II tumors are considered as low-grade tumors that have a prolonged clinical course. Grade III (anaplastic glioma) or grade IV (glioblastoma) tumors are considered as high-grade lesions rapidly leading to death when left untreated ². Adequate tumor diagnosis and grading is thus crucial to initiate proper treatment and improve patient's outcome.

Molecular imaging with positron-emission tomography (PET) helps to identify and delineate areas of tumor with increased growth activity ³. PET with ¹⁸F-fluoro-deoxy-glucose (FDG) was first used to detect and distinguish between low and high-grade tumors ⁴. However, FDG-PET is limited by high uptake in normal brain and unspecific uptake in inflammatory benign lesions ⁵. ¹⁸F-fluoro-ethyl-L-tyrosine (FET) is an artificial amino acid, which provides well-contrasted images in both high- and low-grade tumors while decreasing effective dose as compared to FDG ⁶. FET-PET demonstrated value for guiding biopsy ^{7,8}, for diagnosing primary brain tumor ^{9,10}, for directing radiotherapy ¹¹ and for distinguishing between tumor recurrence and radionecrosis after initial therapy ^{12,13}. Moreover, dynamic FET-PET analysis helps in differentiating low- from high-grade tumors ^{9,14,15} and in predicting patient's outcome ¹⁶⁻¹⁸.

Since FDG-PET is poorly reliable in predicting the neoplastic nature of a lesion due to uptake by inflammatory lesions, amino acid tracers such as FET have been developed in the past decades to increase specificity. However, to date, only a few studies limited to small patient populations directly compared FDG and FET diagnostic value.

The purpose of this report is firstly to systematically review studies of the literature and perform a meta-analysis on diagnostic performance of FDG and FET-PET in patients

with brain tumors, and secondly to assess whether tracer uptake may allow distinction between non-tumor and tumor lesions.

MATERIALS AND METHODS

Data Sources and Search

As the first reported study about FET synthesis was published in 1999 by Wester et al.¹⁹, we performed a systematic search in the medical database PUBMED for English publications from January 1995 to January 2015 using the following search: “(“O-(2-fluoroethyl)tyrosine” [all fields] OR “(18F)fluoroethyltyrosine” [all fields] OR “Fluorodeoxyglucose F18” [Mesh]) AND (“PET” [all fields]) AND (“Glioma” [Mesh]) AND (“Humans” [Mesh])”. Errata, reviews, preclinical, animal, and nonradiopharmaceutical studies were excluded.

Study Selection

We considered studies using FET and FDG-PET for the assessment of patients with suspected brain tumors. Inclusion criteria were: 1) FET and FDG-PET used in the same patients with a newly diagnosed brain lesion or patients with suspicion of recurrence of a brain tumor; 2) patients who underwent or did not undergo radiotherapy, surgery, or chemotherapy before the PET studies; 3) use of histology as the gold standard to assess diagnostic performance. Studies in abstract form, case reports and studies including fewer than 10 patients were excluded.

Data Extraction and Quality Assessment

For each selected publication we extracted the following information: first author, year of publication, study population (number of patients who underwent FET and FDG for the assessment of brain tumor, sex, age, and histology), FET and FDG results (positive or negative, and target-to-background [TBR] ratio when reported). When possible, data were

recorded at the patient level. We used both checklists of the Quality Assessment of Diagnostic Accuracy Studies (QUADAS, scale 0–14) and Standards for Reporting Studies of Diagnostic Accuracy (STARD, scale 0–25) to assess study quality and applicability^{20,21}.

Statistical Analysis

All analyses were performed at the patient level with Stata 13.1 software (StataCorp LP, College Station, TX). A p-value less than 0.05 was considered statistically significant. Continuous variables are presented as mean± standard deviation (SD) or median (interquartile range [IQR]). Dichotomized histologic diagnosis (tumor or not, glioma or not) according to the classification of tumors of the central nervous system of the WHO² and the third edition of the International Classification of Diseases for Oncology (ICD-O-3) was used as the gold standard. Gliomas were defined by ICD-O-3 codes 9380-9384, 9391-9460, and 9480. Each study had its own criteria for defining FET and FDG-PET positivity. The bivariate mixed-effects regression model was applied for data synthesis. Average sensitivity, specificity, positive and negative likelihood ratio (LR), diagnostic odds ratio (OR) and the respective 95% confidence intervals (95%CI) were calculated from the maximum likelihood estimates and graphically assessed by summarized receiver-operating-characteristic (SROC) curves. Forest plots, X^2 test and Cochran Q were used to graphically and statistically assess heterogeneity of the results between studies. To statistically quantify inconsistency of the results between the studies we used the I^2 statistic, which describes the percentage of total variation across studies attributable to heterogeneity rather than chance. The Funnel plot asymmetry test was used to assess publication bias. Finally after pooling all the patients, a ROC curve comparison between FDG and FET-PET performance for the diagnostic of either brain tumor versus non-tumor lesions and brain glioma versus non-glioma lesions was performed. By convention, the small letter n and the capital letter N were used in the figures and text when describing the

number of studies (n) and the number of patients (N).

Secondary analyses were performed at the patient level to compare quantitative FDG and FET uptake values. Patients were classified in three groups according to histological diagnosis (non-glioma tumor, glioma or non-tumor lesion). We then compared, among the groups, mean TBR (mean activity of the lesion divided by mean activity of the contralateral brain) or maximum TBR (maximum activity of the lesion divided by mean activity of the contralateral brain) measured on FDG and FET-PET images by Kruskal-Wallis test. We also compared mean TBR and maximum TBR values in glioma according to WHO grade to assess the ability of FDG and FET-PET to distinguish between low and high-grade gliomas.

RESULTS

Study Characteristics

In total, 253 papers were identified in the PUBMED database. After exclusion of review articles (n [studies]= 16), case reports (n= 31), preclinical and animal studies (n= 25), errata and comments (n=5), 176 studies about the use of PET in humans with brain tumors were found. After applying the inclusion criteria, 3 studies remained, excluding reports using FDG-PET alone (n=56), FET-PET alone (n=45) or other tracers alone or in combination with FDG-PET (n=72). Two additional studies were found through reference screening of the papers (Figure 1).

Overall, five studies including 190 patients (Table 1) respected the inclusion criteria and were included²²⁻²⁶. In one study²⁶ all patients did not have both FDG and FET-PET for evaluation, only patients who underwent both imaging modalities (N=23) were thus included in the analysis. In one study²⁴, the histological diagnosis could not be established in three patients, and therefore only the remaining 18 patients were included in the analysis. Finally, in the study by Floeth et al.²², we included 11 of 14 reported patients who had both FDG and

FET-PET examinations. Thus 119 patients remained (median age: 45[37-57] years, mean age: 46±14 years, sex ratio: 2.2 M:F). Of these patients, 90 patients had a brain tumor, of whom 43 had a low-grade glioma and 39 a high-grade glioma. Low-grade gliomas included pilocytic astrocytoma (N=1), ganglioglioma (N=1), astrocytomas (N=20), oligoastrocytomas (N=7), oligodendrogliomas (N=10) and four unspecified low-grade gliomas. High-grade gliomas included anaplastic astrocytomas (N=14), anaplastic oligoastrocytomas (N=5), anaplastic oligodendroglioma (N=1) and glioblastomas (N=19). Eight patients had a non-glioma brain tumor: metastasis (N=3), lymphoma (N=2), invasive adenoma (N=1), ganglioneuroblastoma (N=1) and meningioma (N=1). Twenty-nine patients had non-tumoral lesions including 9 abscesses or empyemas, 4 hemorrhages, 2 encephalitis, 1 cortical dysplasia and 13 unspecified lesions.

Performances of FDG and FET-PET

From the five selected studies, four with a total of 104 patients were used in the bivariate mixed-effects regression model. The fifth one²⁵ could not be included because it did not report any true-negative or false-positive case to compute specificity. However, the pooled results of the five studies (N=119 patients) were used to compare area under the curve of FDG and FET-PET. Criteria for FET and FDG-PET positivity varied between studies. Positivity definition was based on qualitative visual analysis as compared to non-tumor brain background in four studies²³⁻²⁶ or on quantitative assessment of TBR using defined threshold in one study²².

Including four of the five selected studies, FDG-PET demonstrated an overall sensitivity of 0.38 (95%CI: 0.27–0.50) and specificity of 0.86 (95%CI: 0.31–0.99), with an area under the curve of 0.40 (95%CI: 0.36–0.44), positive LR of 2.7 (95%CI: 0.3–27.8), negative LR of 0.72 (95%CI: 0.47–1.11) and diagnostic OR of 4 (95%CI: 0–58) for the

diagnosis of brain tumoral versus non-tumoral lesions. FET-PET demonstrated a sensitivity of 0.94 (95%CI: 0.79–0.98) and specificity of 0.88 (95%CI: 0.37–0.99), with an area under the curve of 0.96 (95%CI: 0.94–0.97), positive LR of 8.1 (95%CI: 0.8–80.6), negative LR of 0.07 (95%CI: 0.02–0.30) and diagnostic OR of 113 (95%CI: 4–2975).

For the diagnosis of glioma versus non-glioma lesions, FDG-PET demonstrated an overall sensitivity of 0.35 (95%CI: 0.11–0.71) and specificity of 0.65 (95%CI: 0.48–0.79), with an area under the curve of 0.60 (95%CI: 0.56–0.65), positive LR of 1.0 (95%CI: 0.4–2.7) negative LR of 1.0 (95%CI: 0.58–1.73) and diagnostic OR of 1.0 (95%CI: 0–5) whilst FET-PET demonstrated an overall sensitivity of 0.92 (95%CI: 0.75–0.98) and specificity of 0.62 (95%CI: 0.43–0.79), with an area under the curve of 0.89 (95%CI: 0.86–0.91), positive LR of 2.4 (95%CI: 1.4–4.1), negative LR of 0.13 (95%CI: 0.04–0.48) and diagnostic OR of 18 (95%CI: 4–92).

By pooling patients' results of the five selected studies (N=119), FET-PET's area under the curve (0.85 [95%CI: 0.77–0.93]) was significantly higher than FDG-PET's area under the curve (0.56 [95%CI: 0.47–0.66], $p<0.0001$) for the diagnosis of brain tumor (Figure 2). For the diagnosis of glioma, FET-PET's area under the curve (0.76 [95%CI: 0.67–0.84]) was also significantly higher than FDG-PET's area under the curve (0.49 [95%CI: 0.40–0.58], $p<0.0001$).

Assessment of Heterogeneity, Inconsistency and Quality Studies

For the differentiation between brain tumoral and non-tumoral lesions, a Forest plot did not show any significant performance heterogeneity (Cochran $Q=3.4$, $p=0.092$) but mild inconsistency between studies (I^2 41% attributable to heterogeneity rather than chance) for FDG-PET. There was neither performance heterogeneity (Cochran $Q=1.3$, $p=0.27$) nor inconsistency (I^2 0%) between studies for FET-PET. For the diagnosis of brain glioma versus

non-glioma lesions, a Forest plot showed major inconsistency between studies for FDG-PET (I^2 100%) but not for FET-PET (I^2 0%). This was mainly due to heterogeneity and inconsistency of sensitivity (Cochran $Q=9.10$, $p=0.03$ and I^2 67%) due to the high sensitivity value of FDG-PET in the study by Floeth et al.²² that includes only high grade gliomas with no false negative case (Figure 3). Funnel plots did not demonstrate publication bias for FDG ($p>0.051$) or FET ($p>0.18$) PET analysis. QUADAS and STARD scores for the assessment of study quality are reported in Figure 4.

Quantitative analysis

Among the five studies selected, only two ($N=63$) reported mean and maximum TBR values of the lesions for both FDG and FET-PET. Among these 63 cases, 47 gliomas, 2 non-glioma tumors and 14 non-tumoral lesions were included. Of the 47 gliomas, 22 were low-grade and 25 high-grade lesions. Neither mean TBR (1.3 ± 0.5 vs. 1.1 ± 0.5 , $p=0.14$) nor maximum TBR (2.0 ± 1.0 vs. 1.8 ± 0.9 , $p=0.32$) on FDG-PET were significantly different between tumoral and non-tumoral lesions. On FET-PET images, both mean TBR (2.1 ± 0.8 vs. 1.4 ± 0.3 , $p=0.0015$) and maximum TBR (2.9 ± 1.2 vs. 1.9 ± 0.5 , $p=0.0007$) were significantly higher in tumoral than in non-tumoral lesions.

There was no statistically significant difference of mean TBR (2.1 ± 0.9 vs. 2.0 ± 0.1 , $p=0.69$) and maximum TBR values (3.0 ± 1.2 vs. 2.6 ± 0.1 , $p=0.40$) on FET-PET images between glial and non-glial tumors. FDG mean TBR (1.3 ± 0.5 vs. 1.7 ± 1.3 , $p=0.88$) and maximum TBR values (2.0 ± 0.9 vs. 2.5 ± 1.9 , $p=0.88$) were also not significantly different between glial and non-glial tumors.

Taking into account all gliomas ($N=47$), while mean TBR (2.1 ± 0.9 vs. 1.4 ± 0.3 , $p=0.003$) and maximum TBR values (3.0 ± 1.2 vs. 1.9 ± 0.5 , $p=0.0009$) on FET-PET images were significantly higher than in non-tumoral lesions, neither mean TBR (1.3 ± 0.5 vs. 1.1 ± 0.6 ,

p=0.15) nor maximum TBR values (2.0 ± 0.9 vs. 1.8 ± 0.9 , $p=0.33$) on FDG-PET images were significantly different. However, both mean TBR and maximum TBR on FDG and FET-PET images were significantly higher in high-grade lesion (N=25) when compared to low-grade lesions (N=22) (Figure 5). ROC curve analysis showed that a mean TBR of at least 1.4 and a maximum TBR of at least 1.8 had the best value to distinguish between low and high-grade glioma with FDG-PET reaching a sensitivity, specificity and accuracy of 0.60, 0.91, 0.74 and 0.72, 0.73, 0.72 respectively. For FET-PET we observed that a mean TBR of at least 2.0 and a maximum TBR of at least 3.0 reached a sensitivity, specificity and accuracy of 0.88, 0.73, 0.81 and 0.80, 0.82, 0.81 respectively. Performances of these thresholds for glioma grading were not different between FDG and FET-PET using mean TBR ($p=0.22$) or maximum TBR ($p=0.11$).

DISCUSSION

The main results of this meta-analysis may be summarized as follows: (1) FET-PET demonstrated significantly higher diagnostic performance for the diagnosis of brain tumor (AUC of 0.96 vs. 0.40, $p<0.0001$) and glioma (AUC of 0.89 vs. 0.60, $p<0.0001$) as compared to FDG-PET; (2) Mean and maximum TBR values on FET-PET can distinguish between tumoral and non-tumoral lesions in the brain while mean and maximum TBR values on FDG-PET cannot; and (3) Both FDG and FET quantitative parameters allow distinction between low and high-grade gliomas.

Due to the known lack of specificity of conventional MRI to non-invasively characterize brain lesions, metabolic imaging using PET tracers has been increasingly studied. FDG-PET being limited by high uptake in normal brain and unspecific uptake in inflammatory benign lesions, radiolabeled amino acids tracers such as ^{11}C -methionine (MET) and ^{18}F -fluoro-ethyl-tyrosine have been developed to overcome these limitations. FET-PET

has demonstrated its value for the diagnosis^{9,10} and grading^{9,14,15} of newly identified brain tumor, for the diagnosis²⁷ and grading²⁸ of tumor recurrence, for the differentiation between brain tumor recurrence and radiation necrosis^{12,13} and for the assessment of treatment response²⁹ with lower radiation burden than FDG-PET⁶. However, only few studies with small patient populations report direct comparison of FET and FDG-PET for the qualitative and quantitative characterization of brain lesions in humans. In the presented meta-analysis, we demonstrated the strong advantage of FET-PET over FDG-PET for the diagnosis of brain tumors (AUC of 0.96 vs. 0.40, $p < 0.0001$) and gliomas (AUC of 0.89 vs. 0.60, $p < 0.0001$). This is in line with a recent meta-analysis reporting the good performance of FET-PET with an area under the curve of 0.84 (95%CI: 0.80-0.87) for the initial assessment of patients with new isolated brain lesions⁹. Regarding clinical applications, due to positive and negative likelihood ratios of 2.7 (95%CI: 0.3-27.8) and 0.72 (95%CI: 0.47-1.11) respectively, FDG-PET qualitative analysis has very small informational value for the differentiation of brain tumors versus non-tumoral lesions. In contrast, FET-PET positive and negative likelihood ratios (8.1 [95%CI: 0.8-80.6] and 0.07 [95%CI: 0.02-0.30], respectively) indicate that FET-PET may help to exclude and to confirm the diagnosis of brain tumor. The higher accuracy for brain tumor diagnosis was also demonstrated with other radiolabeled amino acid tracers as compared to FDG-PET³⁰⁻³³, especially in a recent meta-analysis by Zhao et al.³³ who argued for the excellent diagnostic performance of MET while conceding the major inconvenience of tracer supply.

Regarding quantitative analysis, only mean and maximum TBR values on FET-PET images had the ability to distinguish between tumoral and non-tumoral brain lesions, mainly due to high FDG uptake in inflammatory lesions such as abscess, as previously demonstrated⁵. Based on the small number of cases where uptake quantification of the two tracers was performed, respective values for the differentiation of non-glioma versus glioma

tumors could not reliably be assessed in our study. However, both tracers were able to distinguish between low grade and high-grade gliomas, which is consistent with previously published studies on FET-PET^{9,14,15,28,34} and FDG-PET^{4,35-38}. Though mean and maximum TBR cut-off values were different between FDG and FET-PET, performances were similar with both tracers ($p>0.11$) and close to those reported in the literature^{4,14,15}. Similar performance for distinguishing low and high-grade gliomas has also been reported for FDG-PET and MET-PET^{35,37}. Among current amino acid tracers, the performance of FET-PET for glioma grading seems however to be better than 18F-fluoro-dihydroxy-phenylalanine (FDOPA)³⁹ and MET⁴⁰, the use of time-activity curve parameters from dynamic FET-PET acquisition^{14,28,34,40} even improving tumor characterization. It is however important to take into account that glioma is a heterogeneous histological family. Oligodendroglial component may have a singular behavior both on FET-PET⁴¹ and FDG-PET³⁵ that may impair diagnostic accuracy for both examination types. In a recent study, Manabe et al.³⁵ thus concluded that the results of PET imaging should be revised after obtaining histology report to better classify patient recurrence risk.

Substantial data in the literature also demonstrated the value of FET-PET for guiding and evaluating response to therapy, and for the prediction of patient outcome. FET-PET may help to delineate tumoral volume before radiotherapy^{11,42}, to monitor the effects of radiotherapy^{43,44} and chemotherapy^{45,46}. The prognostic value of FET-PET has also been demonstrated for the assessment of low-grade and high-grade gliomas. Floeth et al.¹⁷ first found that low-grade gliomas exhibiting a diffuse tumoral pattern with positive uptake on baseline FET-PET have a significant lower progression-free survival. Two recent studies reported that dynamic FET-PET analysis could also help in identifying low-grade gliomas at high-risk of progression^{47,48}. FET-PET is also useful to evaluate patient prognosis in the preoperative, postoperative and pre-radiative phases of high-grade gliomas management

^{16,29,49-53}. Untreated gliomas with high TBR on baseline static FET-PET images have a lower overall survival ⁴⁹, while grade III astrocytoma tumors with an early minimal time-to-peak on dynamic FET-PET images exhibit similar survival than glioblastoma ⁵⁰. Higher postoperative residual tumor volume on FET-PET and decreasing time-activity-curve ^{51,52} as well as decreasing time-activity-curve prior re-irradiation of recurrent glioblastoma ⁵³ were also related to impaired patient survival. In contrast, early TBR decrease on serial static FET-PET examinations ^{16,29,54} but not dynamic FET-PET parameters changes ⁵⁴ after radiochemotherapy in glioblastoma was associated with a better patient survival. Though the prognostic value of FDG-PET has also been reported in newly diagnosed and recurrent gliomas prior therapy ⁵⁵⁻⁵⁷ and for response assessment ⁵⁸, it seems to be lower than for amino acid tracers PET ^{37,59}.

Regarding the development of hybrid PET/MR imaging, it is furthermore worthy to mention that the respective value of combining FDG and FET-PET with MRI techniques cannot be deduced from this meta-analysis. FET-PET increases MRI accuracy ^{7,8} to guide biopsies, and notably helps in determining the outcome of patients with low-grade glioma ¹⁷. However, only few studies report combination of multiparametric MRI with quantitative analysis of FDG ³⁸ or FET-PET ^{41,60,61}. Yoon et al. ³⁸ concluded that in case of concordant results of multiparametric MR techniques for high-grade lesions, the additive value of FDG PET may be limited. In contrast, combination of dynamic FET-PET with diffusion MRI improves glioma grading ⁴¹ and improves presurgical biopsy guidance ⁶¹ as compared to a single modality approach. Furthermore, spatial congruence of increased FET or FDOPA uptake area and abnormal area on enhanced MRI ⁶² or perfusion weighted MRI ^{60,63} are different, highlighting that practical guidelines for interpreting multimodal imaging have to be developed to ensure accurate glioma classification. The diagnostic superiority of combined FET-PET/MRI over FDG-PET/MRI in a same patient population also remains to be

demonstrated. Finally, although Heinzl et al.⁶⁴ demonstrated that the combined use of FET-PET and conventional MRI was cost-effective in the planning of biopsies of glioma, the cost-effectiveness of multiparametric MRI associated or not with FDG or FET-PET remains to be determined.

Our systematic review of the literature only found five studies that directly compare FDG and FET-PET for assessing patients with suspected brain tumor. While all achieved a good quality (QUADAS scores >10 and STARD scores >18), the small number of studies resulted in substantial inconsistency between study results for FDG-PET but not for FET-PET. No publication bias was observed for both tracers. There were however some limitations. First, only 4 studies were included in the meta-analysis because of the absence of true negative and false negative cases in one study. Second, due to the small number of pooled patients, a definitive conclusion about the value of FDG and FET TBR to differentiate gliomas (N= 47) versus non-glioma tumors (N= 2) cannot be reliably made. Though we did not observe patients characteristics overlap, the two studies that gave TBR values both on FDG and FET-PET came from the same institution, emphasizing the need of multicenter prospective studies to overcome limitations of single center multiple retrospective reports. Multicenter prospective studies could also assess the comparative value of parameters extracted from dynamic PET acquisition (i.e time-activity-curve for FET or cerebral metabolic rate of glucose for FDG) and from multiparametric MRI for the diagnostic and prognostic assessment of patients with brain tumors, which could not be performed hereby.

On the basis of our systematic review and meta-analysis we could recommend that though FET-PET should be preferred to FDG-PET for the diagnosis of brain tumor and glioma. Moreover, FET and FDG TBR may be used indifferently to distinguish between low and high-grade gliomas. Multicentric multitracer studies should be developed to assess the respective values of dynamic PET parameters notably to distinguish between gliomas and

non-glioma tumors. Regarding the emergence of hybrid PET/MR imaging, development of integrated interpretation guidelines and evaluation of diagnostic performance and cost-effectiveness of multiparametric MRI in comparison or in combination with PET is also mandatory in order to avoid wasting time and funds.

CONCLUSION

This systematic review and meta-analysis indicate that FET-PET has significant higher diagnostic performance for the diagnosis of brain tumor and glioma than FDG-PET. Although both FDG and FET quantitative parameters allow distinction between low and high-grade tumors, only TBR values on FET-PET can distinguish between tumoral and non-tumoral lesions, confirming FET-PET superiority over FDG-PET for brain lesion characterization. Additive value and cost-effectiveness of the use of FDG and FET-PET in combination with multiparametric MRI in the same population have to be assessed considering the development of hybrid PET/MR imaging and should provide new insights to reduce diagnostic time and cost.

REFERENCES

1. Ostrom QT, Gittleman H, Liao P, et al. CBTRUS statistical report: primary brain and central nervous system tumors diagnosed in the United States in 2007-2011. *Neuro Oncol.* 2014; 16 Suppl 4:iv1-63.
2. Louis DN, Ohgaki H, Wiestler OD, et al. The 2007 WHO classification of tumours of the central nervous system. *Acta Neuropathol.* 2007; 114(2):97-109.
3. la Fougere C, Suchorska B, Bartenstein P, Kreth FW, Tonn JC. Molecular imaging of gliomas with PET: opportunities and limitations. *Neuro-oncology.* 2011; 13(8):806-819.
4. Delbeke D, Meyerowitz C, Lapidus RL, et al. Optimal cutoff levels of F-18 fluorodeoxyglucose uptake in the differentiation of low-grade from high-grade brain tumors with PET. *Radiology.* 1995; 195(1):47-52.
5. Salber D, Stoffels G, Pauleit D, et al. Differential uptake of O-(2-18F-fluoroethyl)-L-tyrosine, L-3H-methionine, and 3H-deoxyglucose in brain abscesses. *J Nucl Med.* 2007; 48(12):2056-2062.
6. Pauleit D, Floeth F, Herzog H, et al. Whole-body distribution and dosimetry of O-(2-[18F]fluoroethyl)-L-tyrosine. *Eur J Nucl Med Mol Imaging.* 2003; 30(4):519-524.
7. Pauleit D, Floeth F, Hamacher K, et al. O-(2-[18F]fluoroethyl)-L-tyrosine PET combined with MRI improves the diagnostic assessment of cerebral gliomas. *Brain.* 2005; 128(Pt 3):678-687.
8. Floeth FW, Pauleit D, Wittsack HJ, et al. Multimodal metabolic imaging of cerebral gliomas: positron emission tomography with [18F]fluoroethyl-L-tyrosine and magnetic resonance spectroscopy. *J Neurosurg.* 2005; 102(2):318-327.
9. Dunet V, Rossier C, Buck A, Stupp R, Prior JO. Performance of 18F-fluoro-ethyl-tyrosine (18F-FET) PET for the differential diagnosis of primary brain tumor: a systematic review and Metaanalysis. *J Nucl Med.* 2012; 53(2):207-214.
10. Weckesser M, Langen KJ, Rickert CH, et al. O-(2-[18F]fluorethyl)-L-tyrosine PET in the clinical evaluation of primary brain tumours. *Eur J Nucl Med Mol Imaging.* 2005; 32(4):422-429.
11. Weber DC, Zilli T, Buchegger F, et al. [(18)F]Fluoroethyltyrosine- positron emission tomography-guided radiotherapy for high-grade glioma. *Radiat Oncol.* 2008; 3:44.

12. Spaeth N, Wyss MT, Weber B, et al. Uptake of 18F-fluorocholine, 18F-fluoroethyl-L-tyrosine, and 18F-FDG in acute cerebral radiation injury in the rat: implications for separation of radiation necrosis from tumor recurrence. *J Nucl Med.* 2004; 45(11):1931-1938.
13. Bolcaen J, Descamps B, Deblaere K, et al. (18)F-fluoromethylcholine (FCho), (18)F-fluoroethyltyrosine (FET), and (18)F-fluorodeoxyglucose (FDG) for the discrimination between high-grade glioma and radiation necrosis in rats: a PET study. *Nucl Med Biol.* 2015; 42(1):38-45.
14. Popperl G, Kreth FW, Mehrkens JH, et al. FET PET for the evaluation of untreated gliomas: correlation of FET uptake and uptake kinetics with tumour grading. *Eur J Nucl Med Mol Imaging.* 2007; 34(12):1933-1942.
15. Rapp M, Heinzl A, Galldiks N, et al. Diagnostic performance of 18F-FET PET in newly diagnosed cerebral lesions suggestive of glioma. *J Nucl Med.* 2013; 54(2):229-235.
16. Piroth MD, Pinkawa M, Holy R, et al. Prognostic value of early [(18)f]fluoroethyltyrosine positron emission tomography after radiochemotherapy in glioblastoma multiforme. *Int J Radiat Oncol Biol Phys.* 2011; 80(1):176-184.
17. Floeth FW, Pauleit D, Sabel M, et al. Prognostic value of O-(2-18F-fluoroethyl)-L-tyrosine PET and MRI in low-grade glioma. *J Nucl Med.* 2007; 48(4):519-527.
18. Floeth FW, Sabel M, Stoffels G, et al. Prognostic value of 18F-fluoroethyl-L-tyrosine PET and MRI in small nonspecific incidental brain lesions. *J Nucl Med.* 2008; 49(5):730-737.
19. Wester HJ, Herz M, Weber W, et al. Synthesis and radiopharmacology of O-(2-[18F]fluoroethyl)-L-tyrosine for tumor imaging. *J Nucl Med.* 1999; 40(1):205-212.
20. Bossuyt PM, Reitsma JB, Bruns DE, et al. Towards complete and accurate reporting of studies of diagnostic accuracy: The STARD Initiative. *Radiology.* 2003; 226(1):24-28.
21. Whiting P, Rutjes AW, Reitsma JB, Bossuyt PM, Kleijnen J. The development of QUADAS: a tool for the quality assessment of studies of diagnostic accuracy included in systematic reviews. *BMC Med Res Methodol.* 2003; 3:25.
22. Floeth FW, Pauleit D, Sabel M, et al. 18F-FET PET differentiation of ring-enhancing brain lesions. *J Nucl Med.* 2006; 47(5):776-782.
23. Pauleit D, Stoffels G, Bachofner A, et al. Comparison of (18)F-FET and (18)F-FDG PET in brain tumors. *Nucl Med Biol.* 2009; 36(7):779-787.

24. Lau EW, Drummond KJ, Ware RE, et al. Comparative PET study using F-18 FET and F-18 FDG for the evaluation of patients with suspected brain tumour. *J Clin Neurosci*. 2010; 17(1):43-49.
25. Plotkin M, Blechschmidt C, Auf G, et al. Comparison of F-18 FET-PET with F-18 FDG-PET for biopsy planning of non-contrast-enhancing gliomas. *Eur Radiol*. 2010; 20(10):2496-2502.
26. Pichler R, Dunzinger A, Wurm G, et al. Is there a place for FET PET in the initial evaluation of brain lesions with unknown significance? *Eur J Nucl Med Mol Imaging*. 2010; 37(8):1521-1528.
27. Popperl G, Gotz C, Rachinger W, Gildehaus FJ, Tonn JC, Tatsch K. Value of O-(2-[18F]fluoroethyl)-L-tyrosine PET for the diagnosis of recurrent glioma. *Eur J Nucl Med Mol Imaging*. 2004; 31(11):1464-1470.
28. Popperl G, Kreth FW, Herms J, et al. Analysis of 18F-FET PET for grading of recurrent gliomas: is evaluation of uptake kinetics superior to standard methods? *J Nucl Med*. 2006; 47(3):393-403.
29. Galldiks N, Langen KJ, Holy R, et al. Assessment of Treatment Response in Patients with Glioblastoma Using O-(2-18F-Fluoroethyl)-L-Tyrosine PET in Comparison to MRI. *J Nucl Med*. 2012.
30. Chen W, Silverman DH, Delaloye S, et al. 18F-FDOPA PET imaging of brain tumors: comparison study with 18F-FDG PET and evaluation of diagnostic accuracy. *J Nucl Med*. 2006; 47(6):904-911.
31. Karunanithi S, Sharma P, Kumar A, et al. 18F-FDOPA PET/CT for detection of recurrence in patients with glioma: prospective comparison with 18F-FDG PET/CT. *Eur J Nucl Med Mol Imaging*. 2013; 40(7):1025-1035.
32. Yamamoto Y, Nishiyama Y, Kimura N, et al. 11C-acetate PET in the evaluation of brain glioma: comparison with 11C-methionine and 18F-FDG-PET. *Mol Imaging Biol*. 2008; 10(5):281-287.
33. Zhao C, Zhang Y, Wang J. A meta-analysis on the diagnostic performance of (18)F-FDG and (11)C-methionine PET for differentiating brain tumors. *AJNR Am J Neuroradiol*. 2014; 35(6):1058-1065.
34. Calcagni ML, Galli G, Giordano A, et al. Dynamic O-(2-[18F]fluoroethyl)-L-tyrosine (F-18 FET) PET for glioma grading: assessment of individual probability of malignancy. *Clin Nucl Med*. 2011; 36(10):841-847.

35. Manabe O, Hattori N, Yamaguchi S, et al. Oligodendroglial component complicates the prediction of tumour grading with metabolic imaging. *Eur J Nucl Med Mol Imaging*. 2015.
36. Mertens K, Acou M, Van Hauwe J, et al. Validation of 18F-FDG PET at conventional and delayed intervals for the discrimination of high-grade from low-grade gliomas: a stereotactic PET and MRI study. *Clin Nucl Med*. 2013; 38(7):495-500.
37. Singhal T, Narayanan TK, Jacobs MP, Bal C, Mantil JC. 11C-methionine PET for grading and prognostication in gliomas: a comparison study with 18F-FDG PET and contrast enhancement on MRI. *J Nucl Med*. 2012; 53(11):1709-1715.
38. Yoon JH, Kim JH, Kang WJ, et al. Grading of cerebral glioma with multiparametric MR imaging and 18F-FDG-PET: concordance and accuracy. *Eur Radiol*. 2014; 24(2):380-389.
39. Kratochwil C, Combs SE, Leotta K, et al. Intra-individual comparison of (1)(8)F-FET and (1)(8)F-DOPA in PET imaging of recurrent brain tumors. *Neuro Oncol*. 2014; 16(3):434-440.
40. Moulin-Romsee G, D'Hondt E, de Groot T, et al. Non-invasive grading of brain tumours using dynamic amino acid PET imaging: does it work for 11C-methionine? *Eur J Nucl Med Mol Imaging*. 2007; 34(12):2082-2087.
41. Dunet V, Maeder P, Nicod-Lalonde M, et al. Combination of MRI and dynamic FET PET for initial glioma grading. *Nuklearmedizin*. 2014; 53(4):155-161.
42. Niyazi M, Geisler J, Siefert A, et al. FET-PET for malignant glioma treatment planning. *Radiother Oncol*. 2011; 99(1):44-48.
43. Weber DC, Casanova N, Zilli T, et al. Recurrence pattern after [(18)F]fluoroethyltyrosine-positron emission tomography-guided radiotherapy for high-grade glioma: a prospective study. *Radiother Oncol*. 2009; 93(3):586-592.
44. Popperl G, Gotz C, Rachinger W, et al. Serial O-(2-[(18)F]fluoroethyl)-L-tyrosine PET for monitoring the effects of intracavitary radioimmunotherapy in patients with malignant glioma. *Eur J Nucl Med Mol Imaging*. 2006; 33(7):792-800.
45. Popperl G, Goldbrunner R, Gildehaus FJ, et al. O-(2-[18F]fluoroethyl)-L-tyrosine PET for monitoring the effects of convection-enhanced delivery of paclitaxel in patients with recurrent glioblastoma. *Eur J Nucl Med Mol Imaging*. 2005; 32(9):1018-1025.

46. Galldiks N, Rapp M, Stoffels G, et al. Response assessment of bevacizumab in patients with recurrent malignant glioma using [18F]Fluoroethyl-L-tyrosine PET in comparison to MRI. *Eur J Nucl Med Mol Imaging*. 2013; 40(1):22-33.
47. Thon N, Kunz M, Lemke L, et al. Dynamic 18F-FET PET in suspected WHO grade II gliomas defines distinct biological subgroups with different clinical courses. *International journal of cancer. Journal international du cancer*. 2015; 136(9):2132-2145.
48. Jansen NL, Suchorska B, Wenter V, et al. Dynamic 18F-FET PET in newly diagnosed astrocytic low-grade glioma identifies high-risk patients. *J Nucl Med*. 2014; 55(2):198-203.
49. Gempt J, Bette S, Ryang YM, et al. 18F-fluoro-ethyl-tyrosine positron emission tomography for grading and estimation of prognosis in patients with intracranial gliomas. *European journal of radiology*. 2015; 84(5):955-962.
50. Jansen NL, Suchorska B, Wenter V, et al. Prognostic significance of dynamic 18F-FET PET in newly diagnosed astrocytic high-grade glioma. *J Nucl Med*. 2015; 56(1):9-15.
51. Piroth MD, Holy R, Pinkawa M, et al. Prognostic impact of postoperative, pre-irradiation (18)F-fluoroethyl-l-tyrosine uptake in glioblastoma patients treated with radiochemotherapy. *Radiother Oncol*. 2011; 99(2):218-224.
52. Suchorska B, Jansen NL, Linn J, et al. Biological tumor volume in 18FET-PET before radiochemotherapy correlates with survival in GBM. *Neurology*. 2015; 84(7):710-719.
53. Niyazi M, Jansen N, Ganswindt U, et al. Re-irradiation in recurrent malignant glioma: prognostic value of [18F]FET-PET. *J Neurooncol*. 2012; 110(3):389-395.
54. Piroth MD, Liebenstund S, Galldiks N, et al. Monitoring of radiochemotherapy in patients with glioblastoma using O-(2-(1)(8)Fluoroethyl)-L-tyrosine positron emission tomography: is dynamic imaging helpful? *Molecular imaging*. 2013; 12(6):388-395.
55. Colavolpe C, Chinot O, Metellus P, et al. FDG-PET predicts survival in recurrent high-grade gliomas treated with bevacizumab and irinotecan. *Neuro Oncol*. 2012; 14(5):649-657.
56. Colavolpe C, Metellus P, Mancini J, et al. Independent prognostic value of pre-treatment 18-FDG-PET in high-grade gliomas. *J Neurooncol*. 2012; 107(3):527-535.
57. Tralins KS, Douglas JG, Stelzer KJ, et al. Volumetric analysis of 18F-FDG PET in glioblastoma multiforme: prognostic information and possible role in definition of target volumes in radiation dose escalation. *J Nucl Med*. 2002; 43(12):1667-1673.

58. Charnley N, West CM, Barnett CM, et al. Early change in glucose metabolic rate measured using FDG-PET in patients with high-grade glioma predicts response to temozolomide but not temozolomide plus radiotherapy. *Int J Radiat Oncol Biol Phys.* 2006; 66(2):331-338.
59. Kim S, Chung JK, Im SH, et al. 11C-methionine PET as a prognostic marker in patients with glioma: comparison with 18F-FDG PET. *Eur J Nucl Med Mol Imaging.* 2005; 32(1):52-59.
60. Filss CP, Galldiks N, Stoffels G, et al. Comparison of 18F-FET PET and perfusion-weighted MR imaging: a PET/MR imaging hybrid study in patients with brain tumors. *J Nucl Med.* 2014; 55(4):540-545.
61. Gempt J, Soehngen E, Forster S, et al. Multimodal imaging in cerebral gliomas and its neuropathological correlation. *European journal of radiology.* 2014; 83(5):829-834.
62. Nowosielski M, DiFranco MD, Putzer D, et al. An intra-individual comparison of MRI, [18F]-FET and [18F]-FLT PET in patients with high-grade gliomas. *PloS one.* 2014; 9(4):e95830.
63. Cicone F, Filss CP, Minniti G, et al. Volumetric assessment of recurrent or progressive gliomas: comparison between F-DOPA PET and perfusion-weighted MRI. *Eur J Nucl Med Mol Imaging.* 2015; 42(6):905-915.
64. Heinzl A, Stock S, Langen KJ, Muller D. Cost-effectiveness analysis of FET PET-guided target selection for the diagnosis of gliomas. *Eur J Nucl Med Mol Imaging.* 2012; 39(7):1089-1096.

Figure and captions

Figure 1. Flowchart of study selection

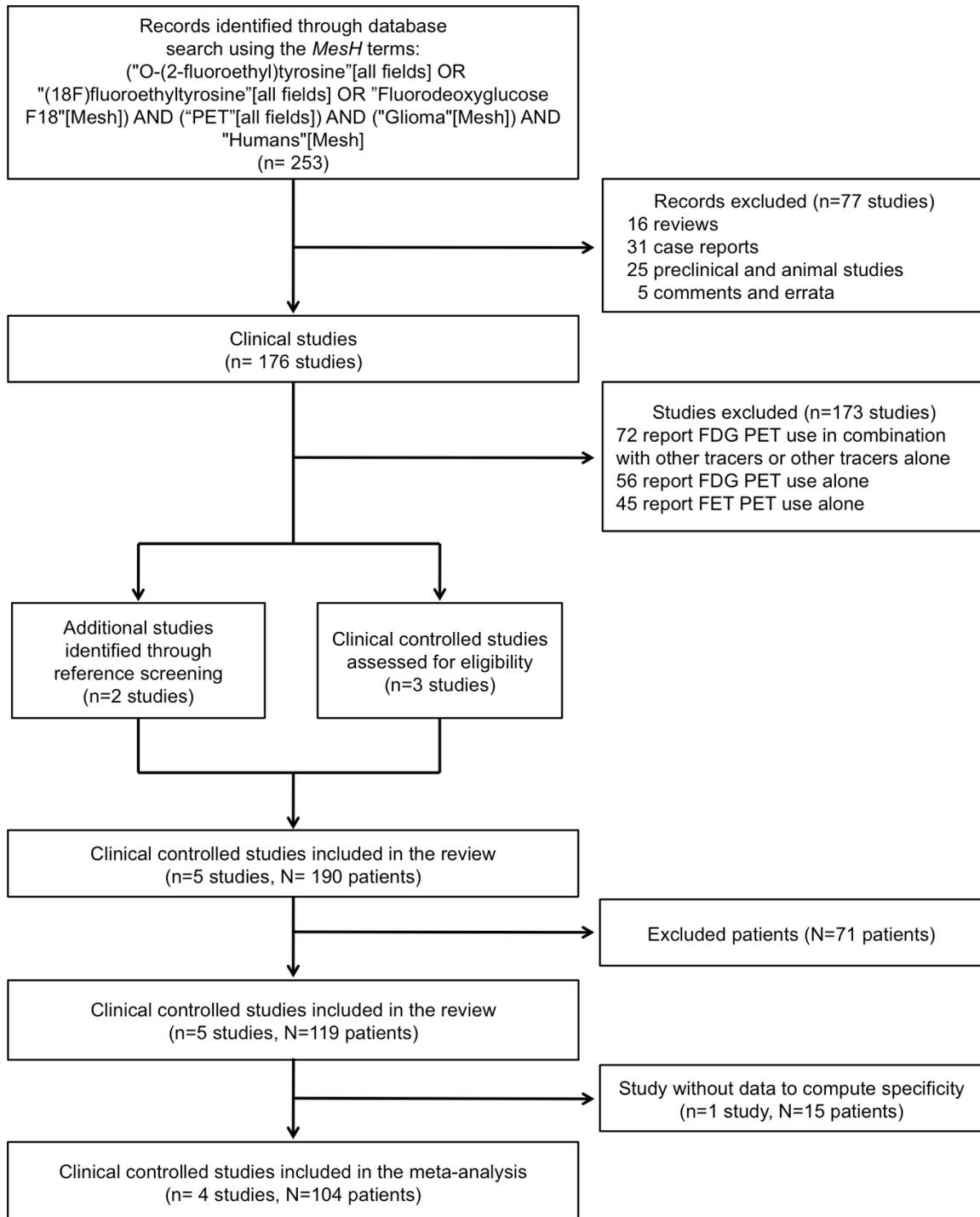

Figure 2. Receiver Operating Characteristics curves for discrimination between brain tumoral and non-tumoral lesion for FDG-PET and FET-PET (N= 119 patients). Dashed line indicates FDG-PET; solid line indicates FET-PET; fine dashed line indicates chance.

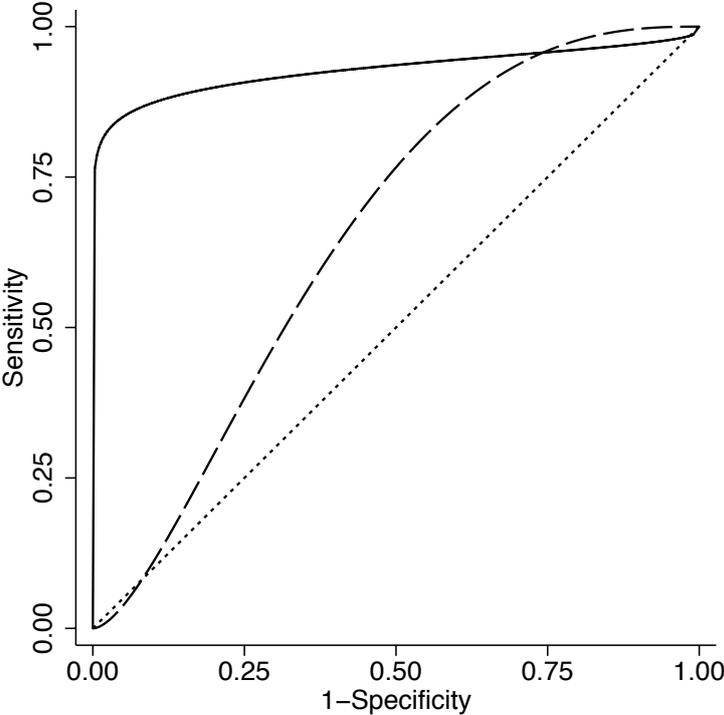

Figure 3. Forest plot of studies included in the meta-analysis for discrimination between glioma versus non-glioma lesions with FDG-PET.

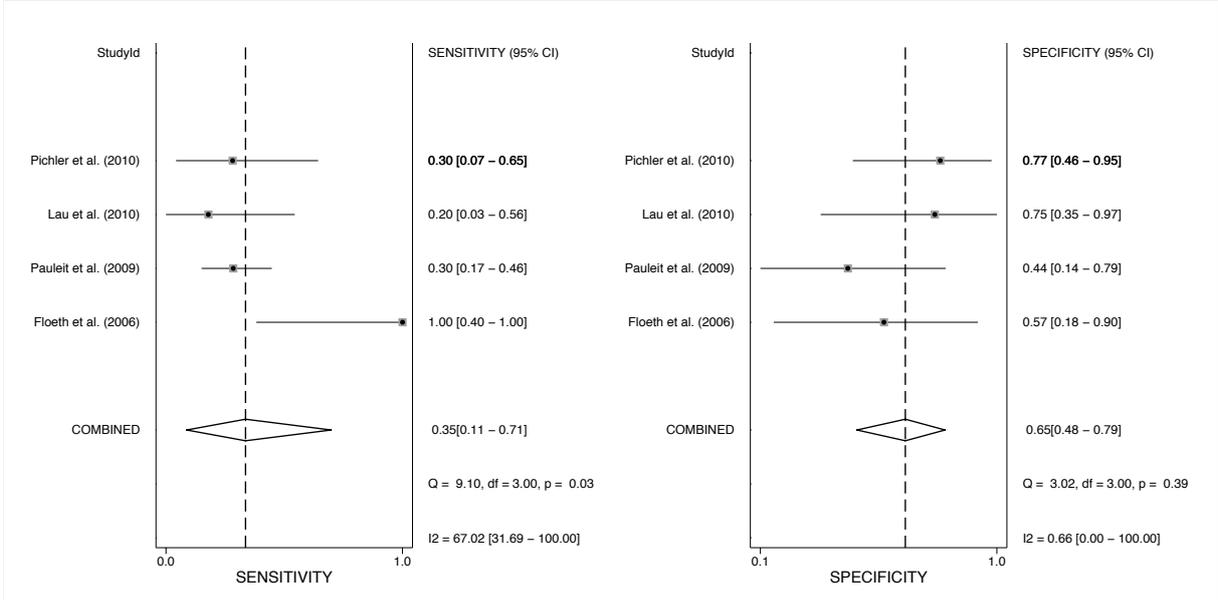

Figure 4. Study quality grading using QUADAS scores (range 0-14) and STARD scores (range 0-25). * Studies included in the meta-analysis. Dashed line indicates maximal score for QUADAS.

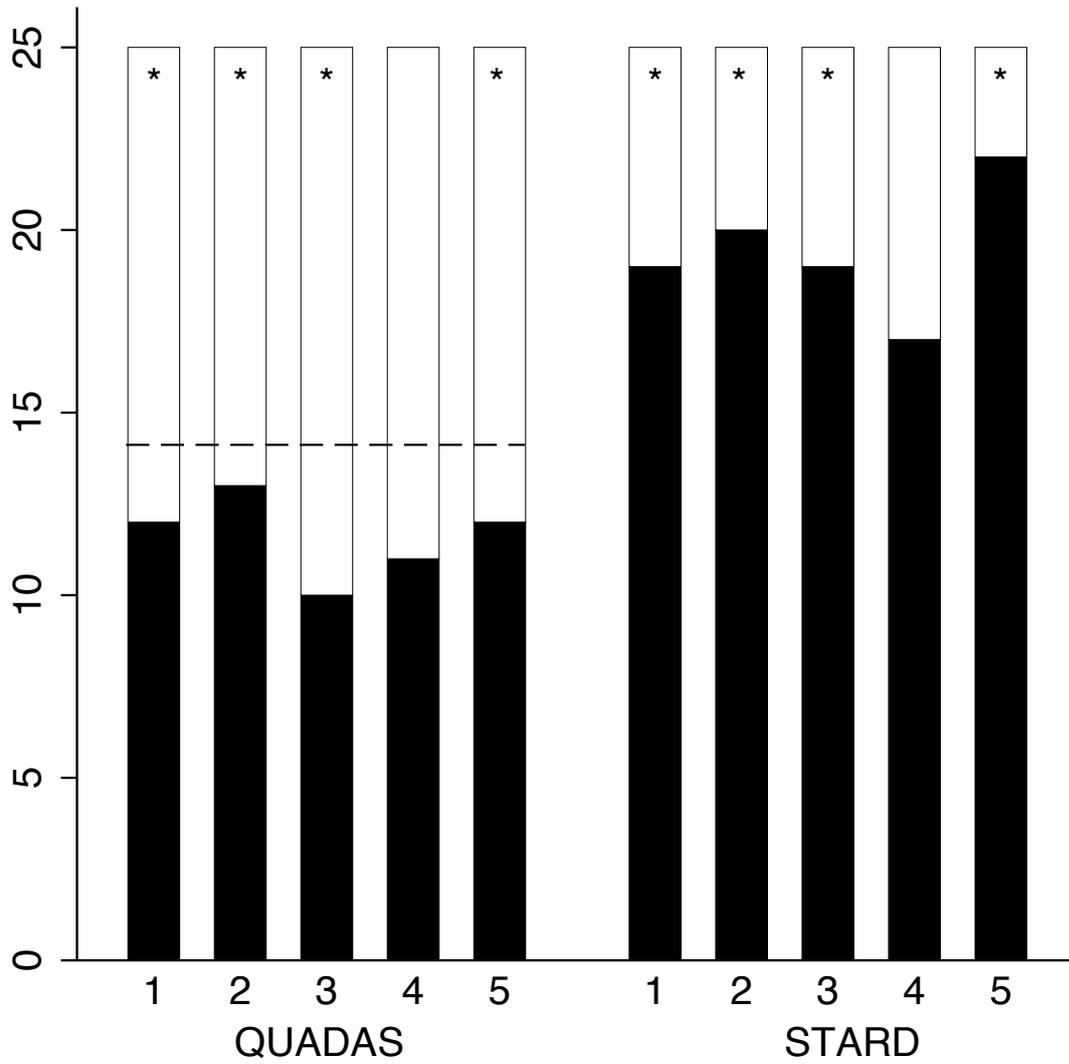

Figure 5. TBR comparison according to histologic WHO grading. Light gray and medium light gray indicate mean TBR and maximum TBR from FDG-PET, medium dark and dark grey indicate mean TBR and maximum TBR from FET-PET. *p=0.0028 versus WHO grade I-II; **p=0.0065 versus WHO grade I-II, †p=0.0001 versus WHO grade I-II. For comparison between non-tumoral lesions and WHO grade I-II gliomas, all p-values>0.44.

