

Serveur Académique Lausannois SERVAL serval.unil.ch

Author Manuscript

Faculty of Biology and Medicine Publication

This paper has been peer-reviewed but does not include the final publisher proof-corrections or journal pagination.

Published in final edited form as:

Title: C19orf12 mutation leads to a pallido-pyramidal syndrome.

Authors: Kruer MC, Salih MA, Mooney C, Alzahrani J, Elmalik SA, Kabiraj MM, Khan AO, Paudel R, Houlden H, Azzedine H, Alkuraya F

Journal: Gene

Year: 2014 Mar 10

Volume: 537

Issue: 2

Pages: 352-6

DOI: 10.1016/j.gene.2013.11.039

In the absence of a copyright statement, users should assume that standard copyright protection applies, unless the article contains an explicit statement to the contrary. In case of doubt, contact the journal publisher to verify the copyright status of an article.



Published in final edited form as:

Gene. 2014 March 10; 537(2): 352–356. doi:10.1016/j.gene.2013.11.039.

C19orf12 mutation leads to Karak pallido-pyramidal syndrome

Michael C. Kruer^{1,2,#,*}, Mustafa A. Salih^{3,*}, Catherine Mooney⁴, Jawahir Alzahrani⁵, Salah A. Elmalik⁶, Mohammad M. Kabiraj⁷, Arif O. Khan⁸, Reema Paudel⁹, Henry Houlden⁹, Hamid Azzedine^{10,§}, and Fowzan Alkuraya^{5,11,12,§}

¹Sanford Children's Health Research Center, Sioux Falls, SD USA ²Division of Pediatric Neurology, Sanford Children's Specialty Clinic, Sioux Falls, SD USA ³Division of Pediatric Neurology, College of Medicine, King Saud University, Riyadh, Saudi Arabia (SA) ⁴School of Medicine and Medical Science, University College Dublin, Dublin, Ireland ⁵Department of Genetics, King Faisal Specialist Hospital and Research Center, Riyadh, SA ⁶Department of Physiology, College of Medicine, King Saud University, Riyadh, SA ⁷Department of Neurosciences, Armed Forces Hospital, Riyadh, SA ⁸Division of Pediatric Ophthalmology, King Khaled Eye Specialist Hospital, Riyadh, SA ⁹Reta Lila Weston Laboratories and Department of Molecular Neuroscience ¹⁰Department of Medical Genetics, Faculty of Biology and Medicine, University of Lausanne, Switzerland ¹¹Department of Pediatrics, King Khalid University Hospital and College of Medicine, King Saud University, Riyadh, SA ¹²Department of Anatomy and Cell Biology, College of Medicine, Alfaisal University, Riyadh, SA

Abstract

Pallido-pyramidal syndromes combine dystonia with or without parkinsonism and spasticity as part of a mixed neurodegenerative disorder. Several causative genes have been shown to lead to pallido-pyramidal syndromes, including *FBXO7*, *ATP13A2*, *PLA2G6*, *PRKN* and *SPG11*. In particular, mutations in *PLA2G6* have been identified in patients with Karak syndrome, a neurodegenerative disorder that features ataxia, dystonia-parkinsonism, dementia and spasticity with neuroradiologic evidence of cerebellar atrophy and/or brain iron deposition. Some patients with phenotypic Karak syndrome do not have demonstrable mutations in *PLA2G6*. Using homozygosity mapping and direct sequencing in a multiplex consanguineous Saudi Arabian family with Karak syndrome, we identified a homozygous p.G53R mutation in *C19orf12*. Our findings expand the phenotypic spectrum associated with *C19orf12* mutations.

© 2013 Elsevier B.V. All rights reserved.

#Corresponding author: Michael Kruer, MD Sanford Children's Health Research Center, (T) 1-605-312-6419 (F) 1-605-312-9806, michael.kruer@sanfordhealth.org.

*These authors should be considered joint first authors

§These authors should be considered joint senior authors

Publisher's Disclaimer: This is a PDF file of an unedited manuscript that has been accepted for publication. As a service to our customers we are providing this early version of the manuscript. The manuscript will undergo copyediting, typesetting, and review of the resulting proof before it is published in its final citable form. Please note that during the production process errors may be discovered which could affect the content, and all legal disclaimers that apply to the journal pertain.

Introduction

In 2003, Mubaidin and colleagues reported a pallido-pyramidal syndrome that consisted of mixed ataxia, spasticity, and extrapyramidal features, which they designated “Karak syndrome” after the village the index patients hailed from¹. Karak syndrome (MIM 610217) typically begins in school-age, and initially presents with ataxia. A mixed neurodegenerative course then results, with progressive dementia, dystonia and/or parkinsonism, and spasticity ensuing. Neuroimaging demonstrates cerebellar atrophy and hypointensity of the substantia nigra and globus pallidus on T2-weighted MRI sequences. The index family was ultimately found to harbor mutations in *PLA2G6*² but genetic heterogeneity has been suspected. We report the identification of mutations in *C19orf12* in a multiplex consanguineous Saudi kindred clinically characterized as *PLA2G6*-negative Karak syndrome.

Materials & Methods

Patients

The probands derived from a multiplex consanguineous Saudi pedigree (Figure 1).

Patient 1 (VII:5)—The patient was a male born at term after an unremarkable pregnancy. Early milestones were attained at appropriate ages, and the patient walked at age one. At four years of age, the patient developed an abnormal gait. A progressive motor decline ensued, leaving the patient reliant on a wheelchair for locomotion at age 17. Dementia became evident in late adolescence, with anxiety and phobias emerging at that time. Examination at age 20 disclosed persistent nystagmus on lateral gaze, distal muscle wasting of the upper and lower limbs (Figure 1), upper limb dystonia and pyramidal tract signs of the upper and lower limbs, with kyphoscoliosis of the cervical and thoracic spine, and flexion contractures of the knee joints, and pes equinovarus foot deformities bilaterally. Evoked motor potentials demonstrated slowed velocity and reduced amplitude. MRI demonstrated bilateral T2 hypointensity of the globus pallidus and substantia nigra.

Patient 2 (VII:7)—This patient is the brother of Patient 1, was also born at term after an unremarkable pregnancy. He walked at one year, and developed gait impairment at age 6 years. Gait progressively declined, and cognitive impairment was noted in adolescence. Examination at age 15 years revealed anxiety with self-injurious behaviors, insomnia, and slowed vertical saccades. Bradykinesia and pyramidal tract signs were evident, and bilateral equinovarus deformities were noted. Echocardiogram, lipid panel, and blood smear for acanthocytes were negative. Nerve conduction studies (done at the age of 15 years) showed normal motor conduction velocity (MCV) and distal motor latency (DML) of median, ulnar and tibial nerves. Compound motor action potential amplitudes (CMAPs) of median and ulnar nerves were normal, while that of tibial nerve was slightly reduced (2.3 mV). Sensory nerve action potential amplitudes (SNAPs) of median, ulnar and sural nerves were normal. Electromyography (EMG) revealed normal findings. Visual evoked potentials (VEP), electroretinography (ERG) and brain auditory evoked responses (BAER) revealed normal results. MRI exhibited T2 hypointensity of the globus pallidus and substantia nigra.

Patient 3 (VII:2)—This patient was also born at term, and walked at age 15 months. At age 9, he developed ataxia and cognitive impairment. At age 10, he developed spasticity of the lower limbs. At the time of most recent examination at age 16, the patient exhibited gait impairment, bradykinesia, and pyramidal tract signs. MRI disclosed evidence of cerebellar atrophy in addition to T2 hypointensity of the globus pallidus and substantia nigra (Figure 1).

Genotyping

Genomic DNA was extracted from blood using established methods. Sanger sequencing excluded pathogenic variants in *PANK2* and *PLA2G6* prior to genotyping. Primers were designed to span coding exons of each gene along with 10–20 bp of adjacent intronic sequences (sequences available upon request). Genotyping was performed on the Axiom platform following the manufacturer's instructions (Affymetrix, Santa Clara, CA). Homozygosity mapping was performed using autoSNPa as previously described³. While several runs of homozygosity were identified per patient, we focused on a large run of homozygosity on chromosome 19 found to be shared by the affected members of the family and absent in unaffected members (hg19 chr19: 28281401-39670046).

Results

Sequencing

Mutations in *C19orf12* have previously been shown to lead to a phenotype similar to that seen with *PLA2G6* mutation⁴. As *C19orf12* fell within the identified linkage interval, Sanger sequencing of the *C19orf12* gene was performed. This analysis identified a homozygous c.157G>A, p.G53R (NM_001031726.2) mutation in all affected family members. The G53R mutation falls within the protein's putative transmembrane region as do several other reported pathogenic mutations (Figure 2).

In silico analysis

Although this sequence variant is listed as rs200133991 in dbSNP (<http://www.ncbi.nlm.nih.gov/projects/SNP/>), the variant is predicted to be “deleterious” by SIFT (<http://sift.jcvi.org>) and “probably damaging” by PolyPhen2 (<http://genetics.bwh.harvard.edu/pph2>). The 1000Genomes database (<http://www.1000genomes.org/>) annotates the allele frequencies of the C (G) and T (A) nucleotides (YRI) as: C: 0.994, T: 0.006, indicating that this sequence variant represents a rare allele. In addition, c.157G>A has been previously reported as pathogenic in heterozygous form⁵.

Short linear protein binding motifs (SLiMs) were predicted using SLiMPred⁶, protein intrinsic disorder was predicted with IUPred⁷ and three class protein secondary structure (Helix, Strand and Coil) was predicted by Distill⁸. Transmembrane regions were predicted using published algorithms^{9–14}. *In silico* mutation modeling indicated that the sequence change would have little effect on secondary structure or short linear protein interacting motifs (Figure 3) suggesting that abnormal protein-lipid interactions may account for this mutation's pathogenicity, perhaps by impairing insertion within the mitochondrial

membrane. Consistent with such a paradigm, the G53R mutation is predicted to disrupt a glycine zipper motif crucial for membrane interaction (Figure 3)¹⁵.

Discussion

We thus report a homozygous p.G53R mutation in *C19orf12*, a newly identified cause of neurodegeneration with brain iron accumulation (NBIA)⁵ in a large multiplex Saudi family with pallido-pyramidal syndrome. Clinically, affected members of this family were considered to be affected with *PLA2G6*-negative Karak syndrome. A novel imaging finding not previously reported in *C19orf12*-associated NBIA seen in this family was cerebellar atrophy. In addition, all affected patients presented with ataxia that was later overshadowed by spasticity and dystonia-parkinsonism. There was no evidence of optic atrophy or peripheral neuropathy in the case (Patient 2) who had detailed neurophysiologic testing at the age of 15 years. Nevertheless, evoked motor potentials demonstrated slowed velocity and reduced amplitude in Patient 1 at the age of 20 years, suggesting that the distal muscle wasting found on examination (Figure 1) is due to a central axonopathy rather than peripheral nerve involvement.

Our findings indicate that mutations in *C19orf12* should be considered in the differential diagnosis of patients presenting with pallido-pyramidal syndromes. Unlike patients with mutations in *FBXO7*, *SPG11* and *PRKN*, who can also present with a pallido-pyramidal syndrome¹⁶, patients with *C19orf12* mutations typically exhibit brain iron deposition in the globus pallidus and substantia nigra similar to many patients with *PLA2G6* mutations. Patients with *ATP13A2* typically also present with pallido-pyramidal syndrome, but only rarely demonstrate accumulation of brain iron¹⁷. *C19orf12* can thus be considered in cases of *PLA2G6*-negative Karak syndrome. Although Karak syndrome is classified as a form of NBIA, it is important to recognize that many patients with mutations in *PLA2G6* do not feature brain iron deposition, and it is not known whether iron deposition in the brain is an invariant feature of *C19orf12*-associated disease. Finally, it remains to be seen whether gene mutations that lead to similar clinical presentations will be found to intersect in common pathways at the molecular level.

Acknowledgments

We thank the patients and their family, without whom this work would not have been possible. MCK receives research support from the Dystonia Medical Research Foundation and Child Neurology Foundation.

References

1. Mubaidin A, Roberts E, Hampshire D, Dehyat M, Shurbaji A, Mubaidien M, Jamil A, Al-Din A, Kurdi A, Woods CG. Karak syndrome: a novel degenerative disorder of the basal ganglia and cerebellum. *J Med Genet.* 2003; 40(7):543–6. [PubMed: 12843330]
2. Morgan NV, Westaway SK, Morton JE, Gregory A, Gissen P, Sonek S, et al. *PLA2G6*, encoding a phospholipase A2, is mutated in neurodegenerative disorders with high brain iron. *Nat Genet.* 2006; 38(7):752–4. [PubMed: 16783378]
3. Carr IM, Flintoff K, Taylor GR, Markham AF, Bonthron DT. Interactive visual analysis of SNP data for rapid autozygosity mapping in consanguineous families. *Human Mutation.* 2006; 27:1041–6. [PubMed: 16941472]

4. Kruer MC, Boddaert N. Neurodegeneration with brain iron accumulation: a diagnostic algorithm. *Semin Pediatr Neurol.* 2012 Jun; 19(2):67–74. [PubMed: 22704259]
5. Hartig MB, Iuso A, Haack T, Kmiec T, Jurkiewicz E, Heim K, et al. Absence of an orphan mitochondrial protein, c19orf12, causes a distinct clinical subtype of neurodegeneration with brain iron accumulation. *Am J Hum Genet.* 2011; 89(4):543–50. [PubMed: 21981780]
6. Mooney C, Pollastri G, Shields DC, Haslam NJ. Prediction of short linear protein binding regions. *J Molec Biol.* 2012; 415(1):193–204. [PubMed: 22079048]
7. Dosztanyi Z, Csizmok V, Tompa P, Simon I. IUPred: web server for the prediction of intrinsically unstructured regions of proteins based on estimated energy content. *Bioinformatics.* 2005; 21(16): 3433–3434. [PubMed: 15955779]
8. Bau D, Martin A, Mooney C, Vullo A, Walsh I, Pollastri G. Distill: a suite of web servers for the prediction of one-, two- and three-dimensional structural features of proteins. *BMC Bioinformatics.* 2006; 7(1):402. [PubMed: 16953874]
9. Krogh A, Larsson B, von Heijne G, Sonnhammer ELL. Predicting transmembrane protein topology with a hidden Markov model: application to complete genomes. *J Mol Biol.* 2001; 305:567–580. [PubMed: 11152613]
10. Rost B, Yachdav G, Liu J. The PredictProtein Server. *Nucl Acids Res.* 2004; 32(Web Server issue):W321–W326. [PubMed: 15215403]
11. Letunic I, Doerks T, Bork P. SMART 7: recent updates to the protein domain annotation resource. *Nucl Acids Res.* 2012; 40(D1):D302–D305. [PubMed: 22053084]
12. Nugent T, Ward S, Jones DT. The MEMPack alpha-helical transmembrane protein structure prediction server. *Bioinformatics.* 2011; 27:1438–1439. [PubMed: 21349872]
13. Punta M, Coghill PC, Eberhardt RY, Mistry J, Tate J, Boursnell C, et al. The Pfam protein families database. *Nucl Acids Res.* 2012; 40(Database issue):D290–301. [PubMed: 22127870]
14. Viklund H, Elofsson A. Best alpha-helical transmembrane protein topology predictions are achieved using hidden Markov models and evolutionary information. *Prot Sci.* 2004; 13:1908–1917.
15. Kim S, Jeon TJ, Oberai A, Yang D, Schmidt JJ, Bowie JU. Transmembrane glycine zippers: physiological and pathological roles in membrane proteins. *Proc Natl Acad Sci USA.* 2005; 102(40):14278–83. [PubMed: 16179394]
16. Paisán-Ruiz C, Guevara R, Federoff M, Hanagasi H, Sina F, Elahi E, et al. Early-onset L-dopa-responsive parkinsonism with pyramidal signs due to ATP13A2, PLA2G6, FBXO7 and spatacsin mutations. *Mov Disord.* 2010; 25(12):1791–800. [PubMed: 20669327]
17. Schneider SA, Paisan-Ruiz C, Quinn NP, Lees AJ, Houlden H, Hardy J, Bhatia KP. ATP13A2 mutations (PARK9) cause neurodegeneration with brain iron accumulation. *Mov Disord.* 2010 Jun 15; 25(8):979–84. [PubMed: 20310007]
18. Dezfouli MA, Alavi A, Rohani M, Rezvani M, Nekuie T, Klotzle B, et al. PANK2 and C19orf12 mutations are common causes of neurodegeneration with brain iron accumulation. *Mov Disord.* 2012 Nov 19. Epub ahead of print. 10.1002/mds.25271
19. Deschauer M, Gaul C, Behrmann C, Prokisch H, Zierz S, Haack TB. C19orf12 mutations in neurodegeneration with brain iron accumulation mimicking juvenile amyotrophic lateral sclerosis. *J Neurol.* 2012; 259(11):2434–9. [PubMed: 22584950]
20. Horvath R, Holinski-Feder E, Neeve VC, Pyle A, Griffin H, Ashok D, et al. A new phenotype of brain iron accumulation with dystonia, optic atrophy, and peripheral neuropathy. *Mov Disord.* 2012; 27(6):789–93. [PubMed: 22508347]
21. Panteghini C, Zorzi G, Venco P, Dusi S, Reale C, Brunetti D, et al. C19orf12 and FA2H mutations are rare in Italian patients with neurodegeneration with brain iron accumulation. *Semin Pediatr Neurol.* 2012; 19(2):75–81. [PubMed: 22704260]

Research Highlights

- The pallido-pyramidal syndrome is genetically heterogeneous
- We report a new family with pallido-pyramidal syndrome and mutations in *C19orf12*
- This mutation disrupts a glycine zipper motif crucial for protein-lipid interaction
- Mutations in *C19orf12* lead to a mixed movement disorder phenotype

Highlights

- Although mutations in *PLA2G6* have been shown to lead to Karak syndrome, an autosomal recessive pallido-pyramidal syndrome, the syndrome is genetically heterogeneous
- We report homozygosity mapping and candidate gene sequencing in a consanguineous family with Karak syndrome, leading to the identification of a homozygous p.G53R mutation in *C19orf12*
- This mutation is predicted to disrupt a glycine zipper motif crucial for protein-lipid interactions important for the normal function of this transmembrane protein
- Mutations in *C19orf12* can thus lead to a mixed movement disorder phenotype, combining spasticity, ataxia, dystonia, and parkinsonism with cerebellar atrophy on MRI



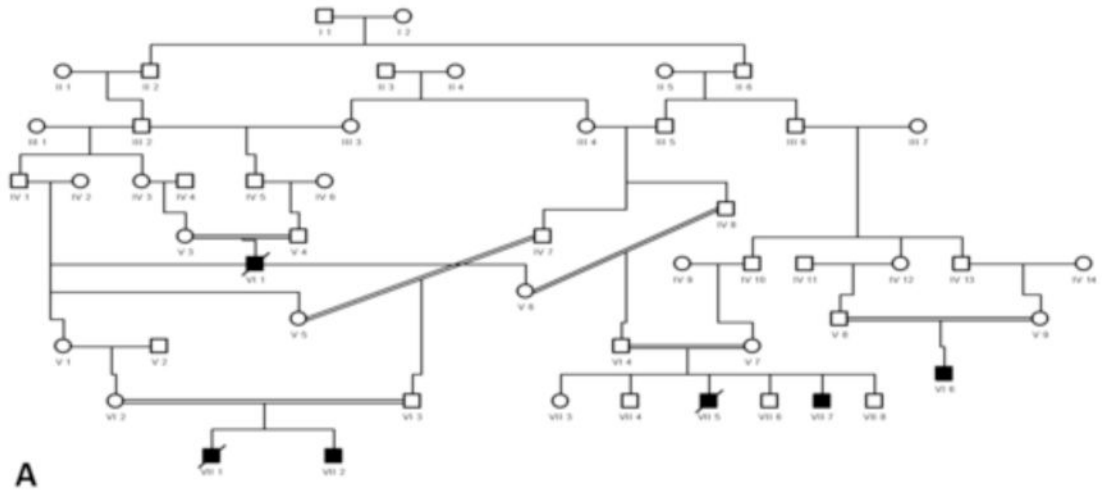

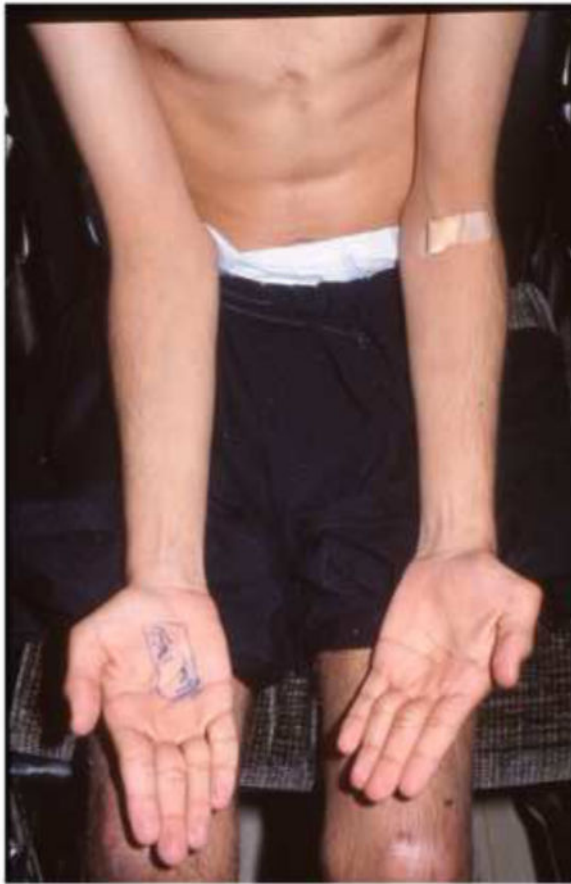

Author Manuscript

Author Manuscript

Author Manuscript

Author Manuscript

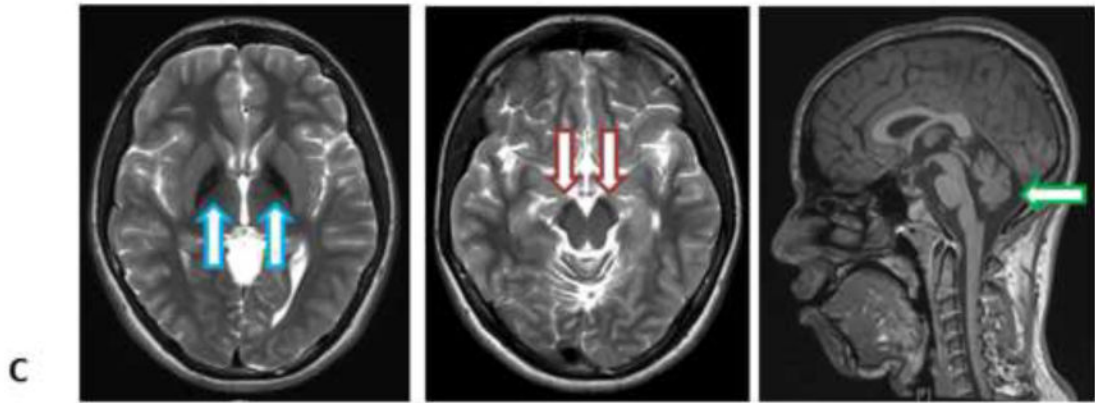

Figure 1. Index family

(A) Family pedigree. (B) Distal wasting of the upper limbs. Atrophy of the thenar and hypothenar muscles. (C) MRI features of affected individuals. MRI from patient 3 demonstrates T2 hypointensity of the globus pallidus, substantia nigra, and cerebellar atrophy consistent with Karak syndrome.

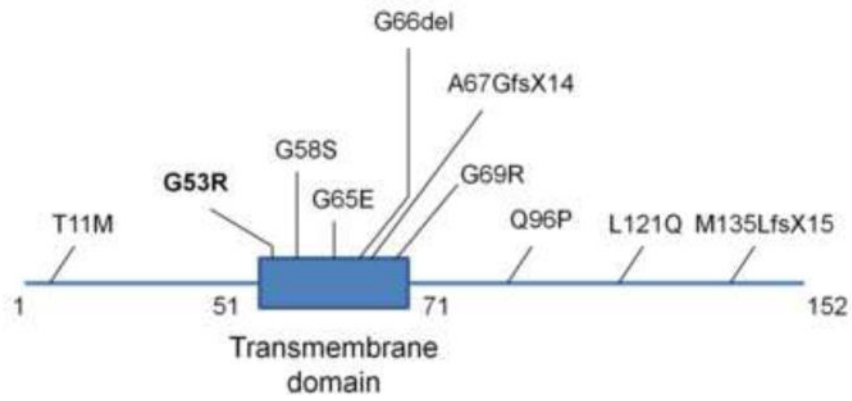

Figure 2. Catalog of *C19orf12* mutations

Shown are reported mutations^{5,18–21}, including the present one based on UniProtKB Q9NSK7. Mutations cluster around the putative transmembrane region.

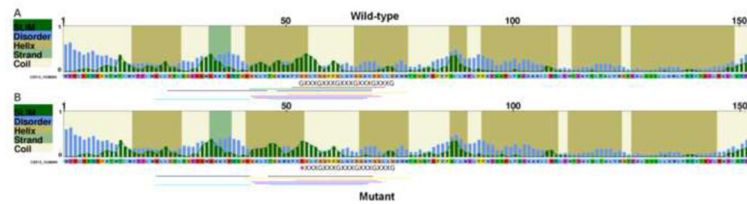

Figure 3. *In silico* analysis of the effect of p.G53R on protein binding regions, secondary structure, intrinsic disorder and transmembrane domain prediction

There is little change in the predicted secondary structure, protein disorder or short linear protein-binding motifs (SLiMs). Although some algorithms predicted no or small changes in the putative transmembrane (TM) region [MEMSAT-SVM/MEMSAT3 (magenta), PRO (cyan), PRODIV (blue), PolyPhobius (yellow), PHDhtm (orange), SMART/TMHMM (green), UniProt (red)], C19orf12 is annotated by Pfam as a glycine zipper-containing OmpA-like membrane domain. Glycine-zipper motifs (typically GxxxGxxxG repeats) strongly drive right-handed helix packing and mutations in the motif can block channel formation¹⁵. The p.G53R mutation disrupts this important structural motif, possibly disrupting TM region architecture (as shown by changes in TM region prediction).