

European Journal of Cardio-thoracic Surgery 28 (2005) 334

EUROPEAN JOURNAL OF CARDIO-THORACIC SURGERY

www.elsevier.com/locate/ejcts

## Images in cardio-thoracic surgery

## Atypical presentation of mature teratoma mimicking hydatidosis

Franco Gambazzi<sup>a,\*</sup>, Alex Ochsner<sup>a</sup>, Hans-Beat Ris<sup>b</sup>, Hans-Reinhard Zerkowski<sup>a</sup>

<sup>a</sup>Division of Cardiothoracic Surgery, University Hospital, Spitalstrasse 21, CH-4031 Basel, Switzerland <sup>b</sup>Division of Thoracic Surgery, University Hospital, 46 rue du Bugnon, CH-A0AA, Lausanne, Switzerland

Received 1 March 2005; received in revised form 28 March 2005; accepted 30 March 2005; Available online 4 June 2005

Keywords: Thoracic echinococcosis; Teratoma

Suspicion of a thoracic echinococcosis by radiologic findings (Figs. 1 and 2) in a 38-year-old asymptomatic Swiss woman with periodical stays in India. An antihelminthic 2-week therapy was followed by surgical resection, strictly

avoiding dissemination. Surprisingly, the cyst contained hair and seborrhoeic liquid. Histological confirmation of a mature teratoma.

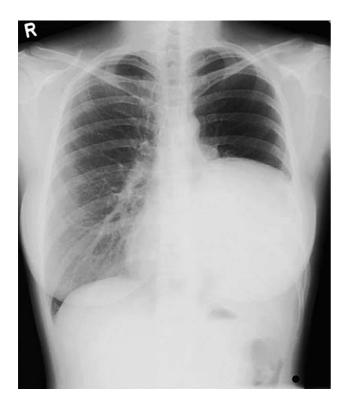

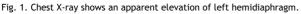

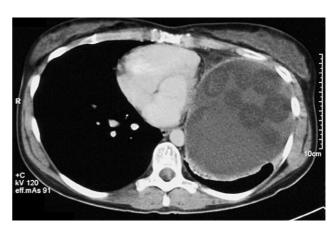

<sup>\*</sup> Corresponding author. Tel.: +41 61 265 71 99; fax: +41 61 265 73 24. E-mail address: fgambazzi@uhbs.ch (F. Gambazzi).