Case Report



HAND 2024, Vol. 19(8) NP7–NP12 © The Author(s) 2024

Article reuse guidelines: sagepub.com/journals-permissions DOI: 10.1177/15589447231221171 journals.sagepub.com/home/HAN

# Post-traumatic AV Fistula of the Hand Successfully Treated With Percutaneous Endovascular Laser Ablation: Report of a Case

# Marco Fresa<sup>1</sup>, Laura Bruschi<sup>1</sup>, Sarah Grognuz<sup>1</sup>, Joachim Meuli<sup>2</sup>, Laurent Wehrli<sup>2</sup>, and Lucia Mazzolai<sup>1</sup>

#### Abstract

Acquired arteriovenous fistula (AVF) in the hand can occur after trauma, fracture, or surgery. It is a rare condition, and only a few cases have been reported in the literature. Clinically they appear as palpable or painful lesions that persist long after the local hematoma has resolved. We report a case of a young patient presenting with long-standing and invalidating pain of the hand caused by a post-traumatic AVF, treated with percutaneous endovascular laser ablation.

**Keywords:** arteriovenous fistula, duplex ultrasound, hand lesion, hand trauma, ultrasound-guided laser ablation, vascular injury

### Introduction

Post-traumatic arteriovenous fistula (AVF) is a rare condition. It is usually caused by vessel injury from sharp and penetrating objects or after bone fracture. Iatrogenic fistulas are also described after surgery, finger transplantation, or catheterization.<sup>1-3</sup> They are associated with an inexplicable pain lasting long after resolution of the local injury, and often irradiating proximally because of venous pressure overload. We report here the case of a young patient with post-traumatic AVF who was referred to our department because of a persistent and invalidating pain in the upper limb.

## **Case Report**

A 14-year-old left-handed female patient presented with a hematoma on the palmar side of her dominant hand after playing handball at school. After 2 weeks, the bruise completely disappeared leaving a persistent pain localized at the mid-metacarpal and radiating into the third and fourth fingers as well as back up to the elbow. Clinically there was no edema, no palpable mass, no pulsatility, but a small vascular superficial network 3-cm wide at the center of the mid-metacarpal and an asymmetrical enlargement of hand dorsal veins (Figure 1).

After 1 month of clinical follow-up, she reported worsening of symptoms. Magnetic resonance imaging (MRI) showed an enlarged aspect of both palmar and dorsal venous systems, with a fast venous network enhancement in the arterial phase, consistent with an AVF (Figure 2). An accurate Doppler ultrasound revealed a typical anatomy of the arterial system and a small AVF connecting the third common digital artery with one of its satellite veins, thus nourishing a pulsatile and enlarged venous network in the carpus. At the site of the fistula, the artery was measuring 2.00 mm in diameter, the vein 1.20 mm, and the connection was only visible by the color Doppler aliasing phenomenon, but too small to be measurable in size. Arterial inflow to the hand, calculated as the sum of the radial plus the ulnar flow, was 82 mL/min compared with 65 mL/min on the right hand (Figure 3).

Due to the small entity of the AV connection, we first opted for a conservative approach, prescribing a compressive custom-made glove that offered some pain relief at first, but soon became ineffective.

After 2 months, despite the compression glove, the pain was invalidating, present day and night, nonresponsive to systemic painkillers, and the arterial inflow to the hand increased to 176 mL/min.

#### **Corresponding Author:**

<sup>&</sup>lt;sup>1</sup>Department of Angiology, Center for Malformation and Rare Vascular Diseases, Lausanne University Hospital (CHUV), Switzerland <sup>2</sup>Department of Plastic Surgery, Hand division, Lausanne University Hospital (CHUV), Switzerland

Marco Fresa, Department of Angiology, Center for Malformation and Rare Vascular Diseases, Lausanne University Hospital, Chemin de Mont Paisible, 18, Lausanne 1011, Switzerland. Email: marco.fresa@chuv.ch

After a multidisciplinary discussion involving angiologists, interventional radiologists, and hand surgeons, a minimally invasive approach with a thermal endovascular laser

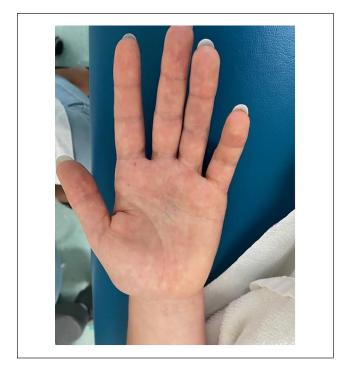

**Figure 1.** Slightly visible bluish discoloration of the palmar side of the distal carpus.

ablation was proposed to the patient and her parents, keeping the surgical option as a second-line strategy. Endovascular embolization was considered not feasible due to the small AV connection and the risk for the terminal vascularization of the third and fourth fingers.

Under loco-regional anesthesia, a ultrasound-guided percutaneous puncture of the digital vein approximately 1 cm distally to the fistula was performed with a 16G catheter (BD Venflon Pro), thus obtaining a venous drawback. A 1940-nm wavelength laser delivered by a 400-nm radial fiber (LSO Medical, Loos, France) was inserted through the catheter into the vein up to 1 cm proximally to the fistula (Figure 4).

A total of 3 mL of tumescent anesthesia (100 mL of 0.9% NaCl with 8 mL lidocaine 1%/epinephrine 10  $\mu$ g/mL and 1 mL of sodium bicarbonate 8.4%) was then injected around the vein to obtain a sufficient separation from the digital artery and create a venous spasm around the laser fiber.

To adjust the power in such a small vessel, the thermal ablation was performed under continuous ultrasound guidance with a power of 1.5 W, with a total energy of 65 J delivered over 2 cm.

Immediate result was satisfying, with a patent artery and a normal vascularization of the finger. The procedure lasted 45 minutes.

At days 1 and 7 postoperatively, we found no neurological complication, no hematoma, and no finger flow impairment. The patient reported complete resolution of symptoms within 3 days. Ultrasound showed a sclerosis of the treated vein, disappearance of the AVF, and a patent

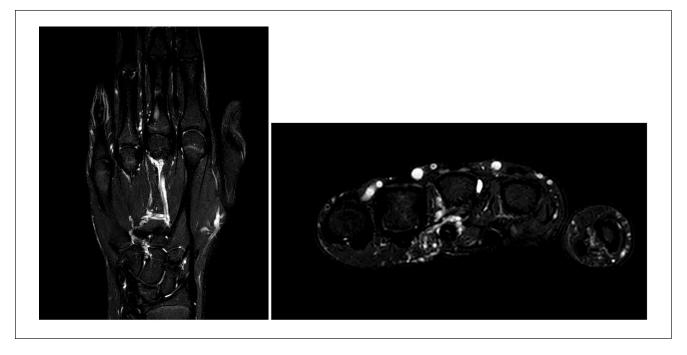

**Figure 2.** Preoperative T2-phase magnetic resonance imaging, showing simultaneous enhancement of the common digital artery and vein and enlargement of a deep and superficial venous network.

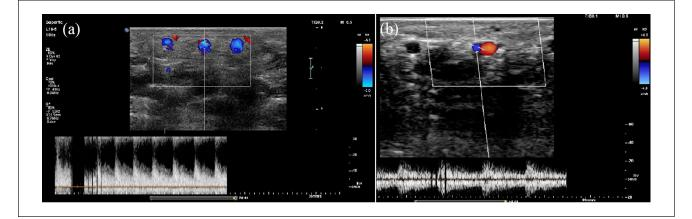

**Figure 3.** Color Doppler ultrasound assessment of the fistula: (a) low-resistance flow pattern in the involved digital artery and (b) fistula with a pulsatile flow into the common digital satellite vein.

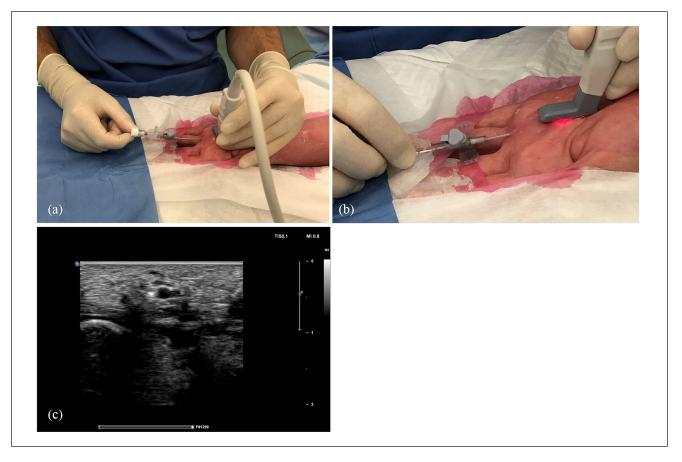

**Figure 4.** (a) Percutaneous ultrasound-guided cannulation of the common digital vein, obtaining a drawback and (b) insertion of the optic fiber, (c) whose advancement and position are confirmed under ultrasonography.

common digital artery, with a normalization of the flow pattern and of the cumulated radial and cubital flow that came back to a normal value of 40 mL/min, symmetrical to the right side (Figure 5).

The MRI at 3 months showed a normal vascularization of the hand, with no sign of AVF (Figure 6). During the next 24 months of clinical follow-up, the patient remained asymptomatic.

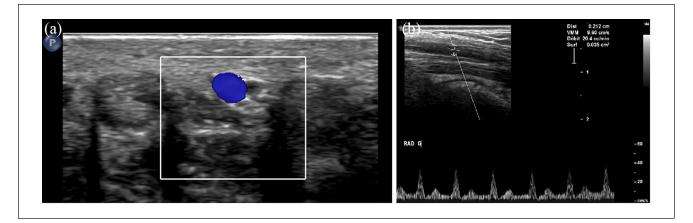

Figure 5. Ultrasound showing (a) disappearance of the treated vein, and patency of the artery, (b) with normalization of the flow pattern.

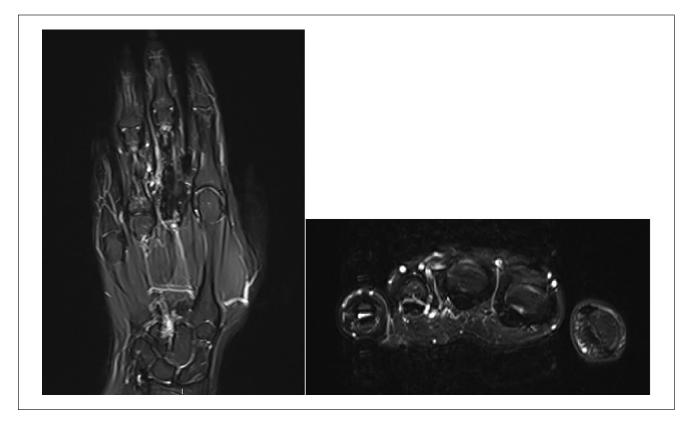

Figure 6. Three-month magnetic resonance imaging control that shows a normal vascularization of the hand, without early venous enhancement or enlargement.

# Discussion

Blunt or penetrating trauma of the upper limb can result in vascular injuries. Diagnosis is made by clinical evaluation, color Doppler ultrasound, and MRI.<sup>1-6</sup> Clinical presentation varies from asymptomatic and self-resolving lesions to more severe conditions. These include the development of an AVF

of the injured vessel that can be responsible of pain, venous insufficiency, and dilatation of the feeding artery or the surrounding veins and potentially evolve in heart failure.

If the AVF is small enough, it can disappear spontaneously over time.<sup>4</sup> There are only few reports of such acquired AVFs in the literature. The rationale of treatment lies in the interruption on the connection between the artery and the vein. Surgery is the oldest described technique.<sup>7-10</sup> The challenge of an open surgical approach resides in the difficulty of a precise location of the AV connection, resulting in wide dissection of deep tissues and scarring sequelae. The endovascular approach aims to occlude the AV connection or the feeding artery using embolic agents or devices.<sup>11</sup> In the hand, this approach clashes with anatomical limitations in terms of sacrifice of distal terminal arteries.

Laser treatment techniques are routinely used in the vascular field, especially for varicose veins, vascular tumors, and malformations.<sup>12,13</sup> An optic fiber is inserted percutaneously in the vessel and delivers an amplified light energy which is absorbed by the vascular wall, cauterizing it. Its limitation consists in the diameter of the fiber that has to be inserted in the target vessel through a catheter of at least 1.63 mm of diameter, rendering technically challenging a cannulation of a smaller vessel. This technique requires a trained vascular specialist and a proficient use of the ultrasound. We found a similar case of employment of this technique in the foot,<sup>14</sup> but no previous report in the upper limb exists.

A case-by-case meticulous analysis of the vascular anatomy is essential.<sup>15,16</sup> We planned a thermal ablation of the digital vein in the mid-metacarpal, at the level of the arterial connection, presuming that cauterizing the vein would be sufficient to resolve the AVF, sparing the artery.

In fact, the vein measured 1.20 mm, without dilatation under loco-regional anesthesia nor under proximal tourniquet, but an ultrasound-guided cannulation with a 16G Venflon (Becton Dickinson, Franklin Lakes, New Jersey, United States) was achieved and inserting the laser fiber was not difficult. The ultrasound-guided injected tumescent anesthesia separates the fiber from the artery and other surrounding tissues, thus absorbing the laser energy and avoiding thermal injury beyond the vein wall.

Apart from technical aspects discussed above, there are no clear inclusion or exclusion criteria for this technique, but an accurate damage risk analysis of the arterial circulation must be assessed. Potential risks could be digital ischemia, hematoma, skin burn, and neurological impairment.

# Conclusion

The diagnosis and follow-up of post-traumatic AVF should be done in experienced vascular centers. Most of these conditions are self-resolving. The color Doppler ultrasound is the cornerstone technique of imaging, offering the possibility of a precise monitoring of the blood flow rate over time.

Multiple considerations as the location of the AVF, the vascular anatomy, the size of the AV connection, and the flow rate should guide the choice of treatment, that is, mostly surgical or endovascular. Percutaneous laser ablation, however, is a minimally invasive technique that offers precision and may represent an option in selected cases.

#### **Ethical Approval**

This study was approved by our institutional review board.

#### Statement of Human and Animal Rights

This article does not contain any studies with human or animal subjects.

#### **Statement of Informed Consent**

Informed consent was obtained from the patient included in the study and her family.

#### **Declaration of Conflicting Interests**

The author(s) declared no potential conflicts of interest with respect to the research, authorship, and/or publication of this article.

#### Funding

The author(s) received no financial support for the research, authorship, and/or publication of this article.

#### **ORCID** iDs

Marco Fresa (D) https://orcid.org/0000-0002-2570-6937

Joachim Meuli (D https://orcid.org/0000-0002-8433-3288

#### References

- Matsubara J, Seko T, Ohta T, et al. Arterio-venous fistula formation after hand replantation. *Jpn J Surg.* 1983;13(3):207-210.
- Jones NF, Brown EE, Khiabani KT. Iatrogenic arteriovenous fistula after revascularization of the hand. *J Reconstr Microsurg*. 2005;21(5):283-286.
- Ninković M, Sućur D, Starović B, et al. Arteriovenous fistulae after free flap surgery in a replanted hand. *J Hand Surg Br*. 1992;17(6):657-659.
- Bergstein JM, Blair JF, Edwards J, et al. Pitfalls in the use of color-flow duplex ultrasound for screening of suspected arterial injuries in penetrated extremities. *J Trauma*. 1992;33(3):395-402.
- Fry WR, Smith RS, Sayers DV, et al. The success of duplex ultrasonographic scanning in diagnosis of extremity vascular proximity trauma. *Arch Surg.* 1993;128(12):1368-1372.
- Montorfano MA, Pla F, Vera L, et al. Point-of-care ultrasound and Doppler ultrasound evaluation of vascular injuries in penetrating and blunt trauma. *Crit Ultrasound J.* 2017;9(1):5.
- May JW Jr, Atkinson R, Rosen H. Traumatic arteriovenous fistula of the thumb after blunt trauma: a case report. *J Hand Surg Am*. 1984;9(2):253-255.
- Ha JF, Sieunarine K. Arteriovenous fistula secondary to recurrent metacarpophalangeal joint dislocation: a case report. *Ochsner J.* 2009;9(1):14-16.
- Miyake K, Kikuchi S, Koya A, et al. Digital arteriovenous fistula formation associated with bone fracture induced blunt trauma. *Int J Angiol.* 2019;28(2):142-144.
- Gormus N, Karabacakoglu A, Solak H, et al. Post-traumatic arteriovenous fistula presented with hypertrophic palmaris digitalis II. *Ann Vasc Surg.* 2003;17(6):690-692.

- Keskin K, Olcay A, Eren F. Percutaneous antegrade transarterial treatment of traumatic radial arteriovenous fistula. *Turk Kardiyol Dern Ars.* 2013;41(3):238-240.
- Schwarz T, von Hodenberg E, Furtwängler C, et al. Endovenous laser ablation of varicose veins with the 1470nm diode laser. *J Vasc Surg.* 2010;51(6):1474-1478.
- Werner JA, Lippert BM, Gottschlich S, et al. Ultrasoundguided interstitial Nd: YAG laser treatment of voluminous hemangiomas and vascular malformations in 92 patients. *Laryngoscope*. 1998;108(4, pt 1):463-470.
- Andrada L, Link D, Dahle S, et al. Application of intralesion ultrasound-guided laser ablation for plantar foot mass involving arteriovenous fistula: a case report. *J Foot Ankle Surg.* 2022;61(2):414-416.
- Zarzecki MP, Popieluszko P, Zayachkowski A, et al. The surgical anatomy of the superficial and deep palmar arches: a meta-analysis. *J Plast Reconstr Aesthet Surg.* 2018;71(11):1577-1592.
- 16. Tan RES, Lahiri A. Vascular anatomy of the hand in relation to flaps. *Hand Clin*. 2020;36(1):1-8.