Serveur Académique Lausannois SERVAL serval.unil.ch

Author Manuscript

Faculty of Biology and Medicine Publication

This paper has been peer-reviewed but does not include the final publisher proof-corrections or journal pagination.

Published in final edited form as:

Title: CD73 expression in normal and pathological human

hepatobiliopancreatic tissues.

Authors: Sciarra A, Monteiro I, Ménétrier-Caux C, Caux C, Gilbert B,

Halkic N, La Rosa S, Romero P, Sempoux C, de Leval L

Journal: Cancer immunology, immunotherapy: CII

Year: 2019 Mar

Issue: 68

Volume: 3

Pages: 467-478

DOI: 10.1007/s00262-018-2290-1

In the absence of a copyright statement, users should assume that standard copyright protection applies, unless the article contains an explicit statement to the contrary. In case of doubt, contact the journal publisher to verify the copyright status of an article.





Cancer Immunology, Immunotherapy

CD73 expression in normal and pathological human hepatobiliopancreatic tissues --Manuscript Draft--

Manuscript Number:	CIIM-D-18-00224R2								
Full Title:	CD73 expression in normal and pathological human hepatobiliopancreatic tissues								
Article Type:	Original Article								
Funding Information:	FP7 Ideas: European Research Council (602200) Dr. Christophe	Caux							
Abstract:	Background: the tumor-expressed CD73 ectonucleotidase generates immune tolerance and promotes invasiveness via adenosine production from degradation of AMP. While anti-CD73 blockade treatment is a promising tool in cancer immunotherapy, a characterization of CD73 expression in human hepatobiliopancrear system is lacking. Patients and methods: CD73 expression was investigated by immunohistochemistry in a variety of non-neoplastic and neoplastic conditions of the liver, pancreas and biliary tract. Results: CD73 was expressed in normal hepatobiliopancreatic tissues with subcellulat specific patterns of staining: canalicular in hepatocytes, and apical in cholangiocytes and pancreatic ducts. CD73 was present in all hepatocellular carcinoma (HCC), in all pancreatic ductal adenocarcinoma (PDAC), and in the majority of intra and extrahepatic cholangiocellular carcinomas, whereas it was detected only in a subset of pancreatic neuroendocrine neoplasms and almost absent in acinar cell carcinoma. In addition to the canonical pattern of staining, an aberrant membranous and/or cytoplasmic expression was observed in invasive lesions, especially in HCC and PDAC. These two entities were also characterized by a higher extent and intensity of staining as compared to other hepatobiliopancreatic neoplasms. In PDAC, aberrant CD73 expression was inversely correlated with differentiation (p<0.01) and was helpfit to identify isolated discohesive tumor cells. Additionally, increased CD73 expression was associated with reduced overall survival (HR 1.013) and loss of E-Cadherin. Conclusions: consistent CD73 expression supports the rationale for testing anti-CD73 therapies in patients with hepatobiliopancreatic malignancies. Specific patterns of expression could also be of help in the routine diagnostic workup.								
Corresponding Author:	Laurence de Leval Lausanne University Hospital Lausanne, SWITZERLAND								
Corresponding Author Secondary Information:									
Corresponding Author's Institution:	Lausanne University Hospital								
Corresponding Author's Secondary Institution:									
First Author:	Amedeo Sciarra								
First Author Secondary Information:									
Order of Authors:	Amedeo Sciarra								
	Inês Monteiro								
	Christine Ménétrier-Caux								
	Christophe Caux								
	Benoit Gilbert								
	Nermin Halkic								
	Stefano La Rosa								
	Pedro Romero								

	Christine Sempoux Laurence de Leval
Order of Authors Secondary Information:	
Author Comments:	
Additional Information:	
Question	Response
Please provide one or two short sentences highlighting what makes your manuscript especially interesting. This précis is meant for our table of contents and must not exceed 250 characters, including spaces. Please include an identical précis in your manuscript text, following the abstract	Translational investigation of CD73 expression in hepatobiliopancreatic malignancies suggests a rationale for testing anti-CD73 therapies in these tumors and its use in the routine diagnostic pathological workup.

CD73 expression in normal and pathological human hepatobiliopancreatic tissues

Amedeo Sciarra^{1*}, Inês Monteiro^{1*}, Christine Ménétrier-Caux², Christophe Caux², Benoit Gilbert¹, Nermin Halkic³, Stefano La Rosa¹, Pedro Romero⁴, Christine Sempoux^{1**}, and Laurence de Leval^{1**}

- * First co-authors; ** Co-corresponding authors
- 1. Service of Clinical Pathology, Institute of Pathology, Lausanne University Hospital, Lausanne, Switzerland.
- 2. Innovation in Immuno-monitoring and Immunotherapy Platform (PI3), Léon Bérard Cancer Center, Lyon, France.
- 3. Department of Visceral Surgery, Lausanne University Hospital, Lausanne, Switzerland.
- 4. Department of Oncology, Faculty of Biology and Medicine, University of Lausanne, Lausanne Switzerland.

Correspondence: Prof. Laurence de Leval MD PhD and Prof. Christine Sempoux MD PhD, Service of Clinical Pathology, Institute of Pathology, Lausanne University Hospital, rue du Bugnon 25, CH-1011 Lausanne, Switzerland, laurence.deleval@chuv.ch, christine.sempoux@chuv.ch.

ORCID:

Amedeo Sciarra 0000-0002-7550-0312

Christine Sempoux 0000-0003-1375-3979

Laurence de Leval 0000-0003-3994-516X

NOTE ON PREVIOUS PUBLICATION

Part of the current work was presented as a poster at the 30th European Congress of Pathology, held by the European Society of Pathology in Bilbao, Spain on 8-12 September 2018 (poster 014, session PS14). Poster abstract, entitled "CD73 in hepatobiliopancreatic system: a potential target for immunotherapy and additional tool for the pathological diagnosis" was published on Virchows Arch vol.473 (Suppl. 1): S124, 2018. [1]

ABSTRACT

Background: the tumor-expressed CD73 ectonucleotidase generates immune tolerance and promotes invasiveness via adenosine production from degradation of AMP. While anti-CD73 blockade treatment is a promising tool in cancer immunotherapy, a characterization of CD73 expression in human hepatobiliopancreatic system is lacking.

Patients and methods: CD73 expression was investigated by immunohistochemistry in a variety of non-neoplastic and neoplastic conditions of the liver, pancreas and biliary tract.

Results: CD73 was expressed in normal hepatobiliopancreatic tissues with subcellular-specific patterns of staining: canalicular in hepatocytes, and apical in cholangiocytes and pancreatic ducts. CD73 was present in all hepatocellular carcinoma (HCC), in all pancreatic ductal adenocarcinoma (PDAC), and in the majority of intra and extrahepatic cholangiocellular carcinomas, whereas it was detected only in a subset of pancreatic neuroendocrine neoplasms and almost absent in acinar cell carcinoma. In addition to the canonical pattern of staining, an aberrant membranous and/or cytoplasmic expression was observed in invasive lesions, especially in HCC and PDAC. These two entities were also characterized by a higher extent and intensity of staining as compared to other hepatobiliopancreatic neoplasms. In PDAC, aberrant CD73 expression was inversely correlated with differentiation (p<0.01) and was helpful to identify isolated discohesive tumor cells. Additionally, increased CD73 expression was associated with reduced overall survival (HR 1.013) and loss of E-Cadherin.

Conclusions: consistent CD73 expression supports the rationale for testing anti-CD73 therapies in patients with hepatobiliopancreatic malignancies. Specific patterns of expression could also be of help in the routine diagnostic workup.

KEY WORDS

CD73, ecto-5'-nucleotidase, immunohistochemistry, hepatocellular carcinoma, pancreatic carcinoma, cholangiocarcinoma.

PRÉCIS

Translational investigation of CD73 expression in hepatobiliopancreatic malignancies suggests a rationale for testing anti-CD73 therapies in these tumors and its use in the routine diagnostic pathological workup.

ABBREVIATIONS

ACC: acinar cell carcinoma

BillN: bile duct intraepithelial neoplasia

EMT: epithelial to mesenchymal transition

HIF1: hypoxia-inducible factor 1

ICC: intrahepatic cholangiocellular carcinoma

IPMN: intraductal papillary mucinous neoplasms

MCA: mucinous cystadenoma

PanIN: pancreatic intraepithelial neoplasia

PanNEC: pancreatic neuroendocrine tumor and carcinoma

PanNET: pancreatic neuroendocrine tumor

PDAC: pancreatic ductal adenocarcinoma

TC: tumor cells

TIMC: tumor infiltrating mononuclear cells

INTRODUCTION

CD73, encoded by *NT5E* gene, is an ectoenzyme with a 5'-nucleotidase activity, converting extracellular ATP-derived AMP to adenosine. [2] Expression of this enzyme was initially described in endothelial cells, and subsequent human transcriptome and proteome analyses have shown that it is present in most normal tissues. [3-6]

In physiological conditions, adenosine is present in the extracellular space at low levels, while under hypoxia or inflammation extracellular adenosine levels can increase. [7, 8] In these circumstances, adenosine attenuates the inflammatory and immune responses, prevents collateral tissue damage, stimulates angiogenesis and promotes cell-matrix interactions and cell migration. [7-10]

In tumors, the role of CD73 was investigated with animal models of solid neoplasms, including tumor xenografts (ectopic and orthotopic), and with murine and human tumor cell lines. Collectively, these studies showed that CD73 can influence the tumor microenvironment through enzymatic and non-enzymatic functions, by sustaining cell proliferation, angiogenesis, reducing cell-cell adhesion, promoting epithelial to mesenchymal transition (EMT), and generating immune tolerance. [11-13] Several studies have identified CD73 expression in human malignant neoplasms, such as glioma, melanoma, breast, colon, pancreas, kidney, bladder, prostate and ovarian cancers. In these studies, various materials have been examined (cell lines, tumor tissues), and different methods were used to assess CD73 mRNA or protein levels, by flow cytometry, western blot or IHC. [3, 4, 7, 10, 14-24]

The mechanisms underpinning the deregulation of CD73 expression in tumors are not completely characterized, but may involve endocrine modulation by oestrogens or thyroid hormones, hypoxia (via the hypoxia-inducible factor-1 α , HIF1 α), and pro-inflammatory cytokines, such as IFN- α and IFN- β (upregulation) or IFN- γ , lipopolysaccharides, and glutamic acid (downregulation). [25] Other authors

demonstrated in human melanoma cell lines that *NT5E* is subject to CpG methylation-dependent transcriptional silencing. In the same study, on clinical cases, it was shown that metastases developed more commonly from primary melanomas lacking *NT5E* promoter methylation. [26] A potentially adverse prognostic role of CD73 has also been highlighted in a pooled meta-analysis of gene expression analysis and IHC data from studies including ovarian, renal, gastrointestinal, breast and prostate cancer cases and in a study on human malignant melanoma from our group. [27, 28]

Data generated from public datasets accessible from cBioPortal show consistent CD73 mRNA expression in all investigated tumor types, at variable levels (Fig. S1). [29, 30] Notably, potentially interesting results could be expected from the evaluation of CD73 protein expression in hepatobiliopancreatic tumors, because high CD73 mRNA levels are found in liver and pancreatic cancer. [29, 30] Moreover, integrative analysis of TCGA RNA samples of pancreatic cancer suggests an unfavorable prognostic value of higher CD73 mRNA levels. [6] However, to date, no study has characterized CD73 expression in the hepatobiliopancreatic system (normal and pathological), or in tumor-infiltrating mononuclear cells in neoplasms occurring in these sites.

The aims of this study were to examine the expression of CD73 in normal, inflammatory and neoplastic specimens of human liver, extrahepatic biliary tract and pancreas, in order to define baseline and tumor-related expression of this molecule, to assess the potential use of CD73 IHC as a complementary diagnostic tool in histopathology, and to explore future perspectives for CD73 targeted therapies in hepatobiliopancreatic malignancies.

MATERIALS AND METHODS

Cases under study

Formalin-fixed paraffin-embedded samples from 202 surgical specimens, representative of various hepatobiliopancreatic non-neoplastic and neoplastic conditions, were retrieved from the archival files of the Institute of Pathology of the Lausanne University Hospital (1996-2017). In addition, 19 cases of acinar cell carcinoma (ACC), published in a previous study were obtained from the Ospedale di Circolo, Varese, Italy. [31] For neoplastic samples, the baseline clinico-pathological features extracted from medical and pathological records are summarized in Supp. Table 1, and overall survival data were recorded. When necessary, the TNM staging classification was reviewed and updated to be consistent with the 2017 edition. [32]

Immunohistochemistry

IHC was performed using a CD73-specific (D7F9A, rabbit monoclonal, #13160, Cell Signaling) and an E-Cadherin- specific (NCH-38, mouse monoclonal, #M3612, Agilent Dako) antibodies using the Ventana BenchMark automated stainer. Briefly, for CD73 deparaffinized slides were pre-treated with CC1 for 60 minutes and incubated for 60 minutes at 37°C (dilution 1:100), while for E-Cadherin, they were pre-treated with CC1 for 30 minutes and incubated for 32 minutes at 37°C (dilution 1:50). The Ultraview DAB detection kit (ref. 760-500) was used in both cases. In most representative cases (n=10) an additional double staining for CD73 and E-Cadherin was also performed (same antibodies and dilution, Ventana DISCOVERY yellow and purple detection kits respectively). For CD73, an external control (reactive tonsil) was stained in each batch and positive stain in dendritic and mantle cell was verified, as previously reported. [28, 33]

An adjacent section was stained with Haematoxylin and Eosin (H&E) (Ventana HE 600 system) for morphological reappraisal and to assist IHC interpretation.

Pathological analysis

H&E staining recuts were examined to confirm the original diagnoses, and for evaluation of the density of tumor infiltrating mononuclear cells (TIMC). TIMC density was evaluated within and at the periphery of the invasive tumors and scored as follows: 1: TIMC scattered; 2: TIMC easy to find; 3: TIMC extension similar to that of tumor cells (TC) (Fig. S2A-C), following recommendations previously reported. [34]

For IHC, in non-neoplastic specimens, we recorded: the type of cells showing CD73 expression; the subcellular staining pattern and distribution; and the intensity of staining, scored as follows: 1: mild, 2: moderate and 3: strong. In neoplastic specimens we recorded: the percentage of CD73+ TC (and used a 5% cut off to consider a positive case); and the subcellular staining pattern, distribution and intensity, scored as 1 to 3 as for the normal counterparts (Fig. S2D-F). Endothelial and stromal staining was used as internal control. Since staining intensity was frequently heterogeneous, when areas representing >10% of the lesion stained differently, an average value was used. We also evaluated the number of cases with at least 5% of TC with intensity=3 and the percentage of CD73+ TIMC. E-Cadherin staining was recorded as preserved or reduced/loss. Slides were evaluated independently by two junior pathologists (A. Sciarra and I. Monteiro) and consensus review for harmonization of results was performed with two senior pathologists (C. Sempoux and L. de Leval).

Statistical analysis

All variables were reported as numbers and percentages. Continuous variables were summarized as median with range, and categorical variables as frequency and percentage. Comparisons between groups of quantitative variables were performed using the Mann-Whitney U or Kruskal-Wallis test. Comparisons among groups of qualitative variables were performed using $\chi 2$ and Fisher exact tests. Survival

analyses included univariate and multivariate cox regression model and log-rank test. All tests were two-sided and used a significance level of 0.05. All analyses were performed with SPSS 22.0 (®2013 SPSS Inc., Chicago, IL, USA).

RESULTS

Liver

In normal liver (n=5), and in viral and alcoholic chronic liver disease with cirrhosis (n=5), CD73 was consistently expressed in all hepatocytes with a canalicular pattern of staining and with moderate intensity (score=2) (Fig. S3A). In portal tracts, bile duct epithelium showed a variable fraction of cells with a mild apical pattern of staining (Fig. S3B). The endothelium of sinusoids, portal venules and arteries, and the perineurium, were consistently CD73 positive (intensity score 2). A few lymphoid cells displayed mild to moderate expression. Structural connective tissue and fibrous septa were unstained, both in normal and fibrotic livers.

HCC (n=24)

All cases of HCC featured CD73 expression in at least a fraction of TC (10 to 95%, median 80%) (Table 1). As compared to the normal liver, neoplastic hepatocytes systematically showed an aberrant pattern of CD73 staining (Fig. 2A): beside the preserved canalicular expression, an extension to other parts of the membrane and a cytoplasmic staining were present (Fig. 2B). Occasionally, CD73-negative areas were observed (Fig. 2C). Intensity of staining was stronger than in non-neoplastic liver, often increased in TC at the interface with fibrosis (Fig. 2D). TC with intensity=3 were noted in 15/24 (63%) cases. High (G3) vs low grade (G1-G2) HCC significantly showed a higher number of CD73+ TC (p=0.013).

Intrahepatic cholangiocellular carcinoma (ICC) (n=24)

CD73 was expressed in 14/18 (78%) ICC, in 10% to 95% of TC (median 70%) (Table 1). Malignant cholangiocytes showed an apical staining pattern, similar to that seen in their non-neoplastic counterparts (Fig. 3A). Extension of the staining to other parts of the membrane or to the cytoplasm was observed less frequently (8/14 cases, 57%) as compared to HCC cases (Fig. 3B). Intensity of staining was heterogeneous (Fig. 3C), slightly stronger than on normal bile ducts (median intensity 1.5 vs 1), and TC with intensity=3 were only focally observed, without a specific topographic distribution. CD73 expression was unrelated to tumor grade. High (G3) vs low grade (G1-G2) ICC significantly showed a higher number of CD73+ TC per case (p=0.03) and comprised a larger proportion of cases with TC strongly positive for CD73 (p=0.047).

Extrahepatic biliary tract

In normal extrahepatic biliary tract (n=7) and gallbladder (n=7), a variable fraction of cholangiocytes showed a mild apical, CD73 staining (Fig. S3C and S3D).

Extrahepatic bile duct intraepithelial neoplasia (BillN) and carcinoma (n=25)

BillN lesions adjacent to invasive carcinoma were present in 9 cases, with 5 of them showing a focal apical CD73 staining (Fig. 3D) (Table 1).

By contrast, all invasive bile duct carcinomas showed CD73 staining, involving 15-95% of the tumor cells (median 50%) (Table 1). Malignant cholangiocytes presented a staining pattern similar to that of normal cholangiocytes (Fig. 3E), with aberrant extension to other parts of the membrane or cytoplasm in 7/15 (47%) cases (Fig. 3F). Intensity was mild to moderate (score 1 or 2) with a median value of 1.5 (1-2.5). TC with intensity=3 were noted in 6/15 (40%) cases. High (G3) vs low-grade (G1-

G2) bile duct carcinomas comprised a larger proportion of cases with TC strongly positive for CD73 (p=0.031).

Pancreas

In normal pancreas (n=6), and in chronic pancreatitis (n=4), intralobular and extralobular pancreatic ducts, including the Wirsung canal, featured a variable proportion of CD73+ epithelial cells with an apical pattern of staining, similar to that observed in biliary ducts (Fig. S3E). Acinar cells and Langerhans islet cells were consistently CD73-negative (Fig. S3F). A meshwork of CD73 positive capillaries and supporting stroma was seen in the background. In chronic pancreatitis, the collagen stroma intervening between lobules showed a mild to moderate CD73 staining.

Pancreatic intraepithelial neoplasia (PanIN), pancreatic ductal adenocarcinoma (PDAC) (n=42) and PDAC metastases (n=12)

PanIN lesions adjacent to invasive carcinoma were present in 14/42 cases. CD73 was mildly expressed in 12 of them, in a fraction of the dysplastic cells (10-95%), with an apical staining pattern (intensity score=1) (Fig. 4A) (Table 2). No variation in CD73 staining was noted according to the degree of dysplasia.

By contrast, CD73 was expressed in all cases of invasive PDAC, with a median value of 80% of positive TC (5-95%) and a median intensity of 2 (1-3). TC with intensity=3 were noted in most of cases (26/42, 62%) (Table 1).

Strikingly, differences in staining pattern were observed according to tumor architecture, prompting a separate analysis of CD73, based on tumor grade. Among the 42 PDAC cases, 17 showed a pure well differentiated (G1-G2) histology, 5 a pure poorly differentiated (G3) histology, and 20 comprised both G1-G2 and G3 areas that were analysed separately (Fig. S4). All 37 G1-G2 PDAC areas were CD73 positive

with an apical staining similar to that of pancreatic ducts (Fig. 4B) in 23/37 (62%) cases, and a staining extended to the membrane and/or to the cytoplasm in the remaining cases (Fig. 4C). Conversely, the aberrant CD73 expression was present in all G3 PDAC areas (n=25) (Fig. 4D), at variance with G1-G2 areas (p<0.001) (Table 2). Distinctively, poorly differentiated discohesive TC had strong cytoplasmic CD73 staining (Fig. 4E). In that respect, CD73 IHC was useful to highlight isolated discohesive TC in otherwise better differentiated areas (Fig 4F). Moreover, in G3 PDAC areas, both extent and intensity of staining were higher than in G1-G2 areas: 40-95% vs 5-95%, (p<0.001) and 1.5-3 vs 1-2.5, (p<0.001), respectively. All G3 PDAC showed intensity=3 areas, vs 41% of G1-G2 PDAC (p<0.001).

We also examined 10 nodal metastases and 2 peritoneal metastases, obtained from the same patients. These specimens showed pure G1-G2 or G3 differentiation (Fig. S4), and the same correlation between expression pattern of CD73 and grade as in primary lesions was observed (Table 2 and Supp. Table 2): apical staining in all 8 G1-G2 and aberrant in all 4 G3 metastatic deposits (Fig 4G and 4H). Again, isolated TC were easily identified by CD73 staining (Fig. 4I).

Mucinous pancreatic neoplasms (n=18)

Focal and apical mild to moderate CD73 staining was observed in 1/5 (20%) mucinous cystadenomas (MCA, Fig. S5A) and in 10/13 (77%) intraductal papillary mucinous neoplasms (IPMN), independently of the degree of dysplasia (Fig. S5B and Table 1).

Pancreatic neuroendocrine tumor and carcinoma (PanNET/PanNEC) (n=20/3)

Heterogeneous CD73 expression was seen in 7/20 (35%) PanNET (1/7 G1, 5/12 G2, 1/1 G3) and 1/3 (33%) PanNEC, with a membranous and cytoplasmic pattern of mild or moderate intensity (score 1 or 2), with no peculiar topographic distribution (Fig.S5C)

and in a variable fraction of cells (10-95%), with few TC with intensity=3 in only one PanNET G2 case (Table 1). No relationship was found with grade in PanNET group of cases.

ACC (n=19)

Most ACCs (17/19) were completely negative for CD73 expression in the presence of adequate internal controls (Fig. S5D). Only two cases exhibited a focal (≤10% of TC) CD73 expression, with a membranous and cytoplasmic mild to moderate staining pattern, mainly localized at the interface with peritumoral stroma (Table 1).

TIMC

Results for TIMC are detailed in Table 3. Overall, low TIMC infiltration (quantity score=1) was observed in 114/157 (73%) specimens of invasive tumors. In particular, this feature was observed in almost all cases of extrahepatic biliary tract carcinoma, PanNET/PanNEC and ACC. Score 3 TIMC infiltrates were only present in 4 HCC and 3 PDAC cases. These were characterized by large sheets of mononuclear infiltrating cells within and at the border of tumor, without other specific morphological or clinical characteristics. In all cases, the percentage of CD73 positive TIMC was low (≤20%), and median values were ≤5% for all histotypes, even in score 3 TIMC cases.

Prognostic value of CD73 expression in hepatobiliopancreatic malignancies

Overall survival (OS) data were available for 145 patients (24 HCC, 24 ICC, 19 bile duct carcinoma, 38 PDAC, 21 PanNET/PanNEC and 19 ACC), with a median follow-up of 17 (0.2-107) months. In univariate analysis, a reduced OS for hepatobiliopancreatic malignancies was significantly associated with a pT3-T4 TNM stage (HR=2.242, p=0.016), nodal invasion (HR=4.283, p<0.001), microvascular

invasion (HR=2.760, p=0.009), G2-G3 histology (HR=2.463, p=0.013), as well as an increased percentage of CD73+TC% (HR=1.010, p=0.032), CD73 intensity (HR=1.489, p=0.063) and CD73+TC% intensity=3 (HR=1.026 p=0.006) (Supp. Table 3). Multivariate analysis identified nodal invasion (HR=4.423 [96%IC 1.937 − 10.1], p<0.001), G2-G3 histology (HR=2.381 [95% IC 1.153- 4.917], p=0.019), and an increased percentage of CD73+TC% (HR=1.013 [95% IC 1.001 - 1.025], p=0.032) as independent factors affecting the OS. A 50% CD73+TC cut off separated cases with longer (<50% CD73+TC) and reduced (≥50% CD73+TC) OS (p=0.041, long-rank test) (Fig.S6). Cox univariate subgroup analyses for individual hepatobiliopancreatic malignancy are indicated in Supp. Table 4. Specifically, a significant association of OS and CD73+TC% was observed in HCC and PDAC subgroups.

Putative EMT phenotype (loss of E-Cadherin expression) in CD73+ PDAC

E-Cadherin expression was analysed in the 42 PDAC cases. Areas showing ductal morphology (G1-G2) were characterized by a preserved membranous E-Cadherin staining in all cases. In areas displaying poorly differentiated morphology (G3), a consistent fraction of CD73 positive discohesive single cells were also characterized by a complete or near complete loss of the canonical membranous E-Cadherin expression, consistent with an EMT phenotype (Fig.S7).

DISCUSSION

Recent discovery of CD73 immunosuppressive and pro-angiogenic functions promoting onset and progression of cancer has raised significant hope in the future development of targeted anti-CD73 treatments. [7, 35] However, to achieve this aim, many technical, preclinical and clinical obstacles have still to be overcome, including

the precise characterization of CD73 expression in different normal and neoplastic human tissues.

In this study, we focused on the hepatobiliopancreatic system, selecting a large series of different neoplasms, and corresponding normal tissues and preneoplastic conditions and used IHC. We demonstrated CD73 protein expression in normal liver, biliary tract and pancreas, in accordance with data generated in human transcriptome and proteome analyses. [5, 6] More specifically, in addition to the ubiquitous endothelial staining, we found a restriction to different cell types, with distinct subcellular patterns of staining. In hepatocytes, bile and pancreatic ducts, CD73 was expressed with a polarized, apical pattern, corresponding to the canalicular pole of hepatocytes or the luminal pole of ductal cells. This "baseline" expression pattern was maintained in inflammatory conditions (cirrhosis, pancreatitis), and in non-invasive lesions (BillN, mucinous pancreatic neoplasms, PanlN). In invasive lesions, different patterns of CD73 IHC were observed, in general encompassing an increase in both the extent and intensity of staining that we defined as an "aberrant pattern".

HCC and PDAC were the two entities exemplifying this feature. In these tumors, the normal CD73 polarized distribution (canalicular for the liver and apical for pancreatic ducts) shifted to a more diffuse distribution, with extended membrane staining and a cytoplasmic accumulation.

A cytoplasmic presence of 5' nucleotidase was first documented with immunoelectron analyses of rat liver and kidney, colocalized in multivesicular endosomes, lipoprotein particles, and Golgi membrane. [36] According to the human protein atlas, a cytosolic expression of CD73 has been identified by immunofluorescence microscopy in human adherent myoblast, epidermoid carcinoma, and glioblastoma cell lines, with lower levels as compared to those in the plasma membrane. [5] Therefore, the absence of a cytoplasmic IHC staining in normal tissues could reflect intracellular CD73 levels

below the limit of detection, while the cytoplasmic accumulation of CD73 in tumors cells coupled with an extended membranous staining, may be due to a strongly increased transcriptional activity of NT5E in these entities. For PDAC, this phenomenon is similar to that observed for MUC1 expression, previously reported as a useful marker to distinguish invasive PDAC from reactive alterations. [37] Accordingly, CD73 pattern of staining could be eventually tested as a diagnostic tool, knowing that intense and diffuse membranous/cytoplasmic staining was observed only in neoplastic cases (specificity=100%). We also found CD73 staining very useful to highlight isolated, discohesive PDAC TC dispersed in desmoplastic stroma or in lymph nodes, that could be missed on standard analysis on H&E sections. As such, in the routine diagnostic workup of a pancreatic specimen, a pre-operative biopsy or a surgical sample, an aberrant CD73 pattern of staining might favour the diagnosis of PDAC over reactive ductal atypia in the context of chronic pancreatitis. However, it should be stressed that CD73 IHC can be less helpful in highlighting G1-G2 tumors, as these showed in most of cases an apical pattern of staining similar to normal pancreatic ducts. HCC and PDAC were also characterized by the highest proportion of CD73+ TC and the strongest intensity of staining. Clusters of cells with intense staining were observed in >50% of HCC and PDAC cases, suggesting that CD73 is deregulated and potentially targetable in these two entities. Blockade of CD73 activity in these two neoplasms could be of particular interest, as both HCC and PDAC are considered to be recalcitrant to conventional treatments and their responsiveness to immunotherapy with PD-L1 inhibitors is debated [38-41]

The immune suppressive effect of CD73 is mediated by the extracellular concentration of adenosine, which interacts with signals to immune cells via its ligation to adenosine receptor (AR) and, particularly, to A2AR. [42] Accordingly, it has been demonstrated in in vitro models that A2AR stimulation inhibits a large spectrum of

inflammatory activities including the proliferation, cytokine production and cytotoxicity of T cells. [43, 44] The restoration of T cell proliferation and activity could be an important endpoint in HCC and PDAC as these entities have been consistently reported as characterized by an impaired T cell infiltrate, via increased TGF-beta levels and switching from Th1 to Th2-type cytokine secretion. [45, 46] Moreover, a therapeutic CD73 blockade may prevent its non-enzymatic direct effects on tumor cells leading to reduced cell adhesion and interaction with extracellular matrix. [10] Thus, CD73 blockade could be particularly helpful in these entities, if eventually incorporated in combined immunotherapy strategies. [47]

Refining the results from a previous study, which suggested increased CD73 expression in neoplastic vs normal human pancreas using functional proteomic analysis and IHC, we observed that CD73 expression increased in parallel with morphological tumor grade and that an aberrant pattern was typically observed in poorly differentiated discohesive PDAC cells, suggesting that this molecule is also a marker of biological aggressiveness. [48] Notably, this was the only significant correlation that we observed between CD73 IHC and other clinico-pathological variables. One explanation could be found in the tumoral microenvironment of poorly differentiated tumors. In these conditions, TC suffer from hypoxic stress and adaptively express protective molecules such as HIF-1, which is known to positively regulate CD73 expression. [7, 49, 50] As the amount of released adenosine also depends on the extent and severity of ischemia/necrosis, we sought to assess if CD73 expression was increased at the interface with necrotic areas. However, in our specimens, necrosis was focal and the relationship between ischemia/necrosis and CD73 expression was not evaluable. [51]

One additional possible explanation of the CD73 protein overexpression could be found in EMT. Indeed, increased CD73 levels were detected in cell lines of breast

carcinoma undergoing EMT-induced by TGF-β. [52, 53] While EMT is a hallmark of a more aggressive phenotype and is also induced by HIF-1, TGF-β is secreted by tumors and has an immunosuppressive role similar to that of CD73. [54-56]. Interestingly, EMT has been associated with a shift from the apical-basolateral polarity of epithelial cells towards the anterior-posterior (front-rear) polarity of motile cells, a feature similar to the switch from basal to aberrant extended CD73 membranous staining we observed. [57] A potential link between CD73 and EMT-like phenotype has been recently presented in a mouse model of melanoma showing that, in relapsed melanomas with a mesenchymal-like phenotype, CD73 transcription was induced through the cooperation of released pro-inflammatory cytokines and activating *MAPK* mutations through the c-Jun/AP-1 transcription factor complex. [58] In accordance with these data, a fraction of CD73 strongly positive isolated tumor cells showed a loss of E-Cadherin, one of the most frequently investigated putative EMT biomarker in pancreatic cancer, suggesting that CD73 expression could be, at least partially, associated with an EMT phenotype.

Deregulated, aberrant CD73 expression was less frequently observed in tumors derived from bile ducts (intra and extrahepatic), where the main pattern was still apical and the proportion and intensity of CD73+ TC were lower. Accordingly, TCGA network derived data show lower CD73 mRNA expression in these entities than in HCC and PDAC. [29, 30] We also observed that most of ACC (89%) and PanNET/PanNEC (57%) did not express CD73, this feature epitomizing the negative basal pattern of normal pancreatic acinar and endocrine cells. Our data regarding PanNET/PanNEC are in accordance with those from a recent report indicating that >70% of gastrointestinal NETs and 40% of NECs are CD73 negative. [59] As pancreatic neuroendocrine neoplasms are considered a heterogeneous entity, with PanNEC being molecularly more similar to PDAC than to PanNET, CD73 should be

investigated in more cases to better understand if the CD73 expression is different in PanNET vs PanNEC. [60]

Interestingly, a recent pooled meta-analysis has also suggested the prognostic role of CD73 in many tumors, including some gastrointestinal malignancies. [27] In accordance with these results, in our series, an increased CD73 expression -in terms of percentage of positive cells- was also associated with a reduced overall survival, even if with a very limited impact (HR 1.013). Because CD73 was early identified as an immunoregulatory molecule expressed by lymphocytes, we also evaluated CD73 expression in TIMC. In this series, TIMC quantity was generally low, in accordance with the notion that hepatobiliopancreatic tumors are not strongly immunogenic, except in rare morphological variants. [61, 62] The fraction of CD73 positive TIMC was also consistently low, independently of the extent of the inflammatory infiltrate, tumor histotype and pathological variables. This result supports the notion that the neoplastic cells represent the main source of CD73 in these tumors. [7]

In conclusion, CD73 is consistently expressed in the majority of hepatobiliopancreatic malignancies, with histotype-specific pattern of staining. Strongest and aberrant expression in poorly differentiated tumors, and, particularly, in HCC and PDAC, make these lesions most suitable for a targeted treatment.

AUTHORS CONTRIBUTION

Amedeo Sciarra, Inês Monteiro, Benoit Gilbert, Nermin Halkic, Stefano La Rosa: data collection. Amedeo Sciarra, Inês Monteiro, Christine Sempoux, and Laurence de Leval: data analysis. Amedeo Sciarra, Inês Monteiro, Christine Ménétrier-Caux, Christophe Caux, Stefano La Rosa, Pedro Romero, Christine Sempoux, and Laurence de Leval: drafting. Christine Ménétrier-Caux, Christophe Caux, Christine Sempoux, and Laurence de Leval: study design.

ACKNOWLEDGEMENTS

We thank the FP7 European TumAdoR project (grant 602200), that aims at bringing anti-CD73 mAbs candidates to clinical trial; Prof. Fausto Sessa (Department of Medicine and Surgery, University of Insubria, Varese, Italy) for providing acinar cell carcinoma specimens; Dr. Jerome Pasquier (Institute for Social and Preventive Medicine, Lausanne University Hospital), Dr. sc. Nathalie Piazzon, Dr. sc. Susana Leuba and Mr. Jean-Daniel Roman (Institute of Pathology, Lausanne University Hospital) for their operational support.

FUNDING

This work was supported by the European Community's Seventh Framework Program (FP7/2007-2013) [under grant agreement 602200].

COMPLIANCE WITH ETHICAL STANDARDS

Conflict of interest: the authors declare that they have no conflicts of interest.

Ethical approval and ethical standards: the study protocol was approved by the Vaud cantonal ethics commission on human research (protocol 17/15). All samples were used in accordance with the Declaration of Helsinki.

Informed consent:

Patients' written informed consent was obtained for recent cases (2014-2018). In older cases, the presence of an explicit refusal for the specimen use for research purposes represented an exclusion criterion.

FIGURES LEGEND

FIGURE 1. CD73 in hepatocellular carcinoma.

A, Hepatocellular carcinoma showing strong canalicular and moderate membranous and cytoplasmic staining. B, Hepatocellular carcinoma comprising areas showing heterogeneous CD73 expression ranging from cytoplasmic, canalicular and membranous expression (lower left to upper right). C, Hepatocellular carcinoma mostly negative for CD73 with a cluster of CD73-positive tumor cells. D, Periphery of a hepatocellular carcinoma showing strongly positive tumor cells at the interface with peritumoral fibrosis (asterisk).

FIGURE 2. CD73 in intrahepatic cholangiocellular carcinoma, BillN and extrahepatic bile duct carcinoma.

A, Cholangiocellular carcinoma showing positive neoplastic glands (arrows), showing a mild apical staining admixed with CD73 negative glands. B, Cholangiocellular carcinoma showing moderate intensity homogeneous membranous staining. C, Cholangiocellular carcinoma showing diffuse CD73 staining ranging from mild to strong in intensity. D, BillN showing very focal apical staining in dysplastic cells (arrows). E, Bile duct carcinoma showing mild to moderate apical staining. F, Bile duct carcinoma comprising an area with strong, membranous and cytoplasmic CD73 staining.

FIGURE 3. CD73 in PanIN, primary and metastatic pancreatic adenocarcinoma.

A, PanIN 2 and 3 showing mild apical staining in dysplastic cells. B, G1-G2 pancreatic adenocarcinoma showing mild to moderate apical staining in neoplastic glands. C, G1-G2 primary pancreatic adenocarcinoma showing diffuse apical positivity and focally extended membranous and cytoplasmic strong staining (arrows). D, G3 primary pancreatic adenocarcinoma showing membranous and cytoplasmic strong staining in neoplastic cells. E. G3 primary pancreatic adenocarcinoma discohesive tumoral cells showing strong membranous and cytoplasmic staining. F, Primary pancreatic adenocarcinoma showing admixed discohesive tumoral cells with strong cytoplasmic staining and neoplastic glands with mostly apical moderate staining. G, G2 pancreatic adenocarcinoma nodal metastasis with apical mild staining (asterisk). The adjacent lymphoid follicles show the expected staining of germinal centre (dendritic pattern) and of mantle lymphocytes. (arrows). H. G3 pancreatic adenocarcinoma nodal metastasis with moderate to strong membranous and cytoplasmic staining. Please note the positive internal control staining of nodal sinuses (arrow). I, G3 pancreatic adenocarcinoma nodal metastasis with discohesive tumoral cells with strong membranous and moderate cytoplasmic staining.

References

- 1. Sciarra A, Monteiro I, Ménétrier-Caux C, Caux C, La Rosa S, Romero P, Sempoux C, de Leval L: CD73 in hepatobiliopancreatic system: a potential target for immunotherapy and additional tool for the pathological diagnosis. *Virchows Arch* 2018, **473 (Suppl. 1)**:S124 [Poster 014 PS114 Abstract].
- 2. Zimmermann H, Zebisch M, Strater N: **Cellular function and molecular structure of ecto-nucleotidases**. *Purinergic Signal* 2012, **8**(3):437-502.
- 3. Thomson L, Ruedi J, Glass A, Moldenhauer G, Moller P, Low M, Klemens M, Massaia M, Lucas A: Production and characterization of monoclonal antibodies to the glycosyl phosphatidylinositol-anchored lymphocyte differentiation antigen ecto-5'-nucleotidase (CD73). *HLA* 1990, 35(1):9-19.
- 4. Wu C, Jin X, Tsueng G, Afrasiabi C, Su Al: **BioGPS: building your own mash-up of gene annotations and expression profiles**. *Nucleic Acids Res* 2016, **44**(D1):D313-316.
- 5. Su Al, Wiltshire T, Batalov S, Lapp H, Ching KA, Block D, Zhang J, Soden R, Hayakawa M, Kreiman G *et al*: **A gene atlas of the mouse and human protein-encoding transcriptomes**. *Proc Natl Acad Sci U S A* 2004, **101**(16):6062-6067.
- 6. Uhlen M, Fagerberg L, Hallstrom BM, Lindskog C, Oksvold P, Mardinoglu A, Sivertsson A, Kampf C, Sjostedt E, Asplund A *et al*: **Proteomics. Tissue-based map of the human proteome**. *Science* 2015, **347**(6220):1260419.
- 7. Antonioli L, Yegutkin GG, Pacher P, Blandizzi C, Haskó G: **Anti-CD73 in cancer immunotherapy:** awakening new opportunities. *Trends in cancer* 2016, **2**(2):95-109.
- 8. Colgan SP, Eltzschig HK, Eckle T, Thompson LF: **Physiological roles for ecto-5'-nucleotidase (CD73)**. *Purinergic Signal* 2006, **2**(2):351-360.
- 9. Haskó G, Linden J, Cronstein B, Pacher P: **Adenosine receptors: therapeutic aspects for inflammatory and immune diseases**. *Nature reviews Drug discovery* 2008, **7**(9):759-770.
- 10. Sadej R, Skladanowski AC: **Dual, enzymatic and non-enzymatic, function of ecto-5'-nucleotidase (eN, CD73) in migration and invasion of A375 melanoma cells**. *Acta Biochim Pol* 2012, **59**(4):647-652.
- 11. Gao ZW, Wang HP, Lin F, Wang X, Long M, Zhang HZ, Dong K: **CD73 promotes proliferation and migration of human cervical cancer cells independent of its enzyme activity**. *BMC cancer* 2017, **17**(1):135.
- 12. Wang L, Fan J, Thompson LF, Zhang Y, Shin T, Curiel TJ, Zhang B: **CD73 has distinct roles in nonhematopoietic and hematopoietic cells to promote tumor growth in mice**. *The Journal of clinical investigation* 2011, **121**(6):2371-2382.
- 13. Antonioli L, Pacher P, Vizi ES, Hasko G: **CD39 and CD73 in immunity and inflammation**. *Trends in molecular medicine* 2013, **19**(6):355-367.
- 14. Bono MR, Fernández D, Flores-Santibáñez F, Rosemblatt M, Sauma D: **CD73 and CD39 ectonucleotidases in T cell differentiation: Beyond immunosuppression**. *FEBS letters* 2015, **589**(22):3454-3460.
- 15. Zhang B, Song B, Wang X, Chang XS, Pang T, Zhang X, Yin K, Fang GE: **The expression and clinical significance of CD73 molecule in human rectal adenocarcinoma**. *Tumour Biol* 2015, **36**(7):5459-5466.
- 2hi X, Wang Y, Yu J, Yu J, Zhang L, Yin L, Zhou P: **Potential prognostic biomarker CD73 regulates** epidermal growth factor receptor expression in human breast cancer. *IUBMB life* 2012, **64**(11):911-920.
- 17. Wu XR, He XS, Chen YF, Yuan RX, Zeng Y, Lian L, Zou YF, Lan N, Wu XJ, Lan P: **High expression** of CD73 as a poor prognostic biomarker in human colorectal cancer. *J Surg Oncol* 2012, 106(2):130-137.

- 18. Xu S, Shao QQ, Sun JT, Yang N, Xie Q, Wang DH, Huang QB, Huang B, Wang XY, Li XG *et al*: Synergy between the ectoenzymes CD39 and CD73 contributes to adenosinergic immunosuppression in human malignant gliomas. *Neuro-oncology* 2013, **15**(9):1160-1172.
- 19. Kondo T, Nakazawa T, Murata SI, Katoh R: **Expression of CD73 and its ecto-5'-nucleotidase activity are elevated in papillary thyroid carcinomas**. *Histopathology* 2006, **48**(5):612-614.
- 20. Stella J, Bavaresco L, Braganhol E, Rockenbach L, Farias PF, Wink MR, Azambuja AA, Barrios CH, Morrone FB, Oliveira Battastini AM: **Differential ectonucleotidase expression in human bladder cancer cell lines**. *Urologic oncology* 2010, **28**(3):260-267.
- 21. Oh HK, Sin JI, Choi J, Park SH, Lee TS, Choi YS: **Overexpression of CD73 in epithelial ovarian** carcinoma is associated with better prognosis, lower stage, better differentiation and lower regulatory T cell infiltration. *Journal of gynecologic oncology* 2012, **23**(4):274-281.
- 22. Yang Q, Du J, Zu L: Overexpression of CD73 in prostate cancer is associated with lymph node metastasis. *Pathology oncology research*: *POR* 2013, **19**(4):811-814.
- 23. Turcotte M, Spring K, Pommey S, Chouinard G, Cousineau I, George J, Chen GM, Gendoo DM, Haibe-Kains B, Karn T *et al*: **CD73** is associated with poor prognosis in high-grade serous ovarian cancer. *Cancer Res* 2015, **75**(21):4494-4503.
- 24. Leclerc BG, Charlebois R, Chouinard G, Allard B, Pommey S, Saad F, Stagg J: **CD73 Expression Is an Independent Prognostic Factor in Prostate Cancer**. *Clin Cancer Res* 2016, **22**(1):158-166.
- 25. Gao ZW, Dong K, Zhang HZ: **The roles of CD73 in cancer**. *BioMed research international* 2014, **2014**:460654.
- 26. Wang H, Lee S, Nigro CL, Lattanzio L, Merlano M, Monteverde M, Matin R, Purdie K, Mladkova N, Bergamaschi D *et al*: NT5E (CD73) is epigenetically regulated in malignant melanoma and associated with metastatic site specificity. *Br J Cancer* 2012, **106**(8):1446-1452.
- 27. Wang R, Zhang Y, Lin X, Gao Y, Zhu Y: **Prognositic value of CD73-adenosinergic pathway in solid tumor: A meta-analysis and systematic review**. *Oncotarget* 2017, **8**(34):57327-57336.
- 28. Monteiro I, Vigano S, Faouzi M, Treilleux I, Michielin O, Menetrier-Caux C, Caux C, Romero P, de Leval L: **CD73 expression and clinical significance in human metastatic melanoma**. *Oncotarget* 2018, **9**(42):26659-26669.
- 29. Cerami E, Gao J, Dogrusoz U, Gross BE, Sumer SO, Aksoy BA, Jacobsen A, Byrne CJ, Heuer ML, Larsson E et al: The cBio cancer genomics portal: an open platform for exploring multidimensional cancer genomics data. Cancer Discov 2012, **2**(5):401-404.
- 30. Gao J, Aksoy BA, Dogrusoz U, Dresdner G, Gross B, Sumer SO, Sun Y, Jacobsen A, Sinha R, Larsson E *et al*: Integrative analysis of complex cancer genomics and clinical profiles using the cBioPortal. *Science signaling* 2013, **6**(269):pl1.
- 31. La Rosa S, Adsay V, Albarello L, Asioli S, Casnedi S, Franzi F, Marando A, Notohara K, Sessa F, Vanoli A *et al*: Clinicopathologic study of 62 acinar cell carcinomas of the pancreas: insights into the morphology and immunophenotype and search for prognostic markers. *Am J Surg Pathol* 2012, **36**(12):1782-1795.
- 32. Brierley JD GM, Wittekind C: *TNM Classification of Malignant Tumours,* 8th Edition. New york: John Wiley & Sons; 2016.
- 33. Airas L: **CD73** and adhesion of B-cells to follicular dendritic cells. *Leukemia & lymphoma* 1998, **29**(1-2):37-47.
- 34. Salgado R, Denkert C, Demaria S, Sirtaine N, Klauschen F, Pruneri G, Wienert S, Van den Eynden G, Baehner FL, Penault-Llorca F et al: The evaluation of tumor-infiltrating lymphocytes (TILs) in breast cancer: recommendations by an International TILs Working Group 2014. Annals of oncology: official journal of the European Society for Medical Oncology / ESMO 2015, 26(2):259-271.
- 35. Allard D, Allard B, Gaudreau PO, Chrobak P, Stagg J: **CD73-adenosine: a next-generation target in immuno-oncology**. *Immunotherapy* 2016, **8**(2):145-163.
- 36. Zimmermann H: **5'-Nucleotidase: molecular structure and functional aspects**. *Biochem J* 1992, **285 (Pt 2)**:345-365.

- 37. Monges GM, Mathoulin-Portier MP, Acres RB, Houvenaeghel GF, Giovannini MF, Seitz JF, Bardou VJ, Payan MJ, Olive D: **Differential MUC 1 expression in normal and neoplastic human pancreatic tissue. An immunohistochemical study of 60 samples**. *Am J Clin Pathol* 1999, **112**(5):635-640.
- 38. Knudsen ES, Vail P, Balaji U, Ngo H, Botros IW, Makarov V, Riaz N, Balachandran V, Leach S, Thompson DM *et al*: **Stratification of Pancreatic Ductal Adenocarcinoma: Combinatorial Genetic, Stromal, and Immunologic Markers**. *Clin Cancer Res* 2017, **23**(15):4429-4440.
- 39. Inarrairaegui M, Melero I, Sangro B: Immunotherapy of Hepatocellular Carcinoma: Facts and Hopes. *Clin Cancer Res* 2018, **24**(7):1518-1524.
- 40. Gao HL, Liu L, Qi ZH, Xu HX, Wang WQ, Wu CT, Zhang SR, Xu JZ, Ni QX, Yu XJ: The clinicopathological and prognostic significance of PD-L1 expression in pancreatic cancer: A meta-analysis. Hepatobiliary & pancreatic diseases international: HBPD INT 2018.
- 41. Calderaro J, Rousseau B, Amaddeo G, Mercey M, Charpy C, Costentin C, Luciani A, Zafrani ES, Laurent A, Azoulay D *et al*: **Programmed death ligand 1 expression in hepatocellular carcinoma: Relationship With clinical and pathological features**. *Hepatology* 2016, **64**(6):2038-2046.
- 42. Ohta A: A Metabolic Immune Checkpoint: Adenosine in Tumor Microenvironment. Front Immunol 2016, 7:109.
- 43. Sitkovsky MV, Lukashev D, Apasov S, Kojima H, Koshiba M, Caldwell C, Ohta A, Thiel M: Physiological control of immune response and inflammatory tissue damage by hypoxia-inducible factors and adenosine A2A receptors. *Annu Rev Immunol* 2004, **22**:657-682.
- 44. Allard B, Pommey S, Smyth MJ, Stagg J: **Targeting CD73 enhances the antitumor activity of anti-PD-1 and anti-CTLA-4 mAbs**. *Clin Cancer Res* 2013, **19**(20):5626-5635.
- 45. Shirabe K, Motomura T, Muto J, Toshima T, Matono R, Mano Y, Takeishi K, Ijichi H, Harada N, Uchiyama H *et al*: **Tumor-infiltrating lymphocytes and hepatocellular carcinoma: pathology and clinical management**. *International Journal of Clinical Oncology* 2010, **15**(6):552-558.
- 46. Chang JH, Jiang Y, Pillarisetty VG: **Role of immune cells in pancreatic cancer from bench to clinical application: An updated review**. *Medicine (Baltimore)* 2016, **95**(49):e5541.
- 47. Leone RD, Emens LA: **Targeting adenosine for cancer immunotherapy**. *J Immunother Cancer* 2018, **6**(1):57.
- 48. Haun RS, Quick CM, Siegel ER, Raju I, Mackintosh SG, Tackett AJ: **Bioorthogonal labeling cell-surface proteins expressed in pancreatic cancer cells to identify potential diagnostic/therapeutic biomarkers**. *Cancer biology & therapy* 2015, **16**(10):1557-1565.
- 49. Synnestvedt K, Furuta GT, Comerford KM, Louis N, Karhausen J, Eltzschig HK, Hansen KR, Thompson LF, Colgan SP: Ecto-5'-nucleotidase (CD73) regulation by hypoxia-inducible factor-1 mediates permeability changes in intestinal epithelia. *The Journal of clinical investigation* 2002, 110(7):993-1002.
- 50. Kim Y, Lin Q, Glazer PM, Yun Z: **Hypoxic tumor microenvironment and cancer cell differentiation**. *Current molecular medicine* 2009, **9**(4):425-434.
- 51. Zhang B: **CD73:** a novel target for cancer immunotherapy. *Cancer Res* 2010, **70**(16):6407-6411.
- 52. Yu J, Liao X, Li L, Lv L, Zhi X, Yu J, Zhou P: A preliminary study of the role of extracellular -5'-nucleotidase in breast cancer stem cells and epithelial-mesenchymal transition. *In vitro cellular & developmental biology Animal* 2017, **53**(2):132-140.
- 53. Valcourt U, Carthy J, Okita Y, Alcaraz L, Kato M, Thuault S, Bartholin L, Moustakas A: **Analysis of Epithelial-Mesenchymal Transition Induced by Transforming Growth Factor beta**. *Methods in molecular biology (Clifton, NJ)* 2016, **1344**:147-181.
- 54. Zhang L, Huang G, Li X, Zhang Y, Jiang Y, Shen J, Liu J, Wang Q, Zhu J, Feng X *et al*: **Hypoxia** induces epithelial-mesenchymal transition via activation of **SNAI1** by hypoxia-inducible factor -1alpha in hepatocellular carcinoma. *BMC cancer* 2013, **13**:108.
- 55. Yoshimura A, Muto G: **TGF-beta function in immune suppression**. *Current topics in microbiology and immunology* 2011, **350**:127-147.

- 56. Xiong L, Wen Y, Miao X, Yang Z: NT5E and FcGBP as key regulators of TGF-1-induced epithelial-mesenchymal transition (EMT) are associated with tumor progression and survival of patients with gallbladder cancer. *Cell and tissue research* 2014, **355**(2):365-374.
- 57. Maier HJ, Wirth T, Beug H: **Epithelial-mesenchymal transition in pancreatic carcinoma**. *Cancers* 2010, **2**(4):2058-2083.
- 58. Reinhardt J, Landsberg J, Schmid-Burgk JL, Ramis BB, Bald T, Glodde N, Lopez-Ramos D, Young A, Ngiow SF, Nettersheim D *et al*: **MAPK Signaling and Inflammation Link Melanoma Phenotype Switching to Induction of CD73 during Immunotherapy**. *Cancer Res* 2017, **77**(17):4697-4709.
- 59. Ono K, Shiozawa E, Ohike N, Fujii T, Shibata H, Kitajima T, Fujimasa K, Okamoto N, Kawaguchi Y, Nagumo T *et al*: Immunohistochemical CD73 expression status in gastrointestinal neuroendocrine neoplasms: A retrospective study of 136 patients. *Oncol Lett* 2018, 15(2):2123-2130.
- 60. Hackeng WM, Hruban RH, Offerhaus GJ, Brosens LA: **Surgical and molecular pathology of pancreatic neoplasms**. *Diagn Pathol* 2016, **11**(1):47.
- 61. Lutz ER, Kinkead H, Jaffee EM, Zheng L: **Priming the pancreatic cancer tumor microenvironment for checkpoint-inhibitor immunotherapy**. *Oncoimmunology* 2014, **3**(11):e962401.
- 62. Kasper HU, Drebber U, Stippel DL, Dienes HP, Gillessen A: Liver tumor infiltrating lymphocytes: comparison of hepatocellular and cholangiolar carcinoma. *World J Gastroenterol* 2009, **15**(40):5053-5057.

TABLES

Table 1. CD73 expression in hepatobiliopancreatic neoplastic lesions.

Lesion	Staining pattern In normal counterpart	Staining Pattern in lesion	CD73+ cases	CD73+ TC%	CD73 intensity	CD73+ intensity=3	
			N / tot (%)	Median	Median	N / tot (%)	
				(range)	(range)		
Liver							
HCC	Canalicular (hepatocyte)	Canalicular/membranous/ cytoplasmic	24/24 (100)	80 (10-95)	2 (1-3)	15/24 (63)	
ICC	Apical (cholangiocyte)	Apical/ focally membranous or	20/24 (83)	45 (5-95)	1.5 (1-2)	9/24 (38)	
		cytoplasmic					
Extrahepatic Bile d	uct						
BillN	Apical (cholangiocyte)	Apical	5/9 (56)	5 (5-30)	1 (1)	0	
Carcinoma	Apical (cholangiocyte)	Apical/ focally membranous or	25/25 (100)	40 (10-95)	1.5 (1-2.5)	8/25 (32)	
		cytoplasmic					
Pancreas							
PDAC	Apical (pancreatic duct cell)	Apical/membranous/cytoplasmic	42/42 (100)	80 (5-95)	2 (1-3)	26/42 (62)	
MCA	Apical (pancreatic duct cell)	Apical	1/5 (20)	80 (80)	1.5 (1.5)	0	
IPMN	Apical (pancreatic duct cell)	Apical	10/13 (77)	30 (5-90)	1 (0.5-1)	0	
PanNET/PanNEC	Negative (endocrine islets	Membranous/cytoplasmic	8/23 (35)	27.5 (10-95)	1.75 (1-2)	1/23 (4)	
	cell)						
ACC	Negative (acinic cell)	Membranous/cytoplasmic	2/19 (10)	7.5 (5-10)	2.25 (2-2.5)	1/19 (5)	

Legend: ACC: acinar cell carcinoma; BillN: biliary intraductal neoplasia; ICC: cholangiocellular carcinoma; HCC: hepatocellular carcinoma; IPMN: intraductal papillary mucinous neoplasm; MCA: mucinous cystadenoma; NA: not applicable; PDAC: pancreatic ductal adenocarcinoma; PanNET/PanNEC: pancreatic neuroendocrine tumor/ pancreatic neuroendocrine carcinoma; TC: tumor cells.

Table 2. CD73 expression in PanIN, G1-G2 and G3 primary and metastatic PDAC areas.

Tumor area	CD73+	CD73+ TC%	CD73 intensity	CD73+ TC% intensity=3		
	N / tot (%)	Median (range)	Median (range)	N / tot (%)		
PanIN	12/14 (86)	30 (10-95)	1 (1-1.5)	0		
Primary G1-G2	37/37 (100)	70 (5-95)	1 (1-2)	15/37 (41)		
Primary G3	25/25 (100)	95 (75-95)	3 (1.5-3)	25/25 (100)		
Metastasis G1-G2	8/8 (100)	17 (10-90)	1 (1-1.5)	0		
Metastasis G3	4/4 (100)	95 (90-95)	2.3 (2-2.5)	4/4 (100)		

Legend: PanIN: pancreatic intraepithelial neoplasia; PDAC: pancreatic ductal adenocarcinoma; TC: tumor cells.

Table 3. CD73 expression in TIMC.

Lesion	TIMC quantity	CD73+ TIMC %
	(1/2/3)	Median (range)
Liver		
HCC	16/4/4	1 (1-20)
ICC	17/7/0	2 (1-10)
Extrahepatic Bile duct		
Bile duct carcinoma	21/2/0	5 (1-10)
Pancreas		
PDAC	19/20/3	3 (1-20)
PanNET/PanNEC	22/1/0	1 (1-5)
ACC	19/19	1 (1)

Legend: ACC: acinar cell carcinoma; ICC: cholangiocellular carcinoma; HCC: hepatocellular carcinoma; PDAC: pancreatic ductal adenocarcinoma; PanNET/PanNEC: pancreatic neuroendocrine tumor/pancreatic neuroendocrine carcinoma; TIMC: tumor infiltrating mononuclear cells.

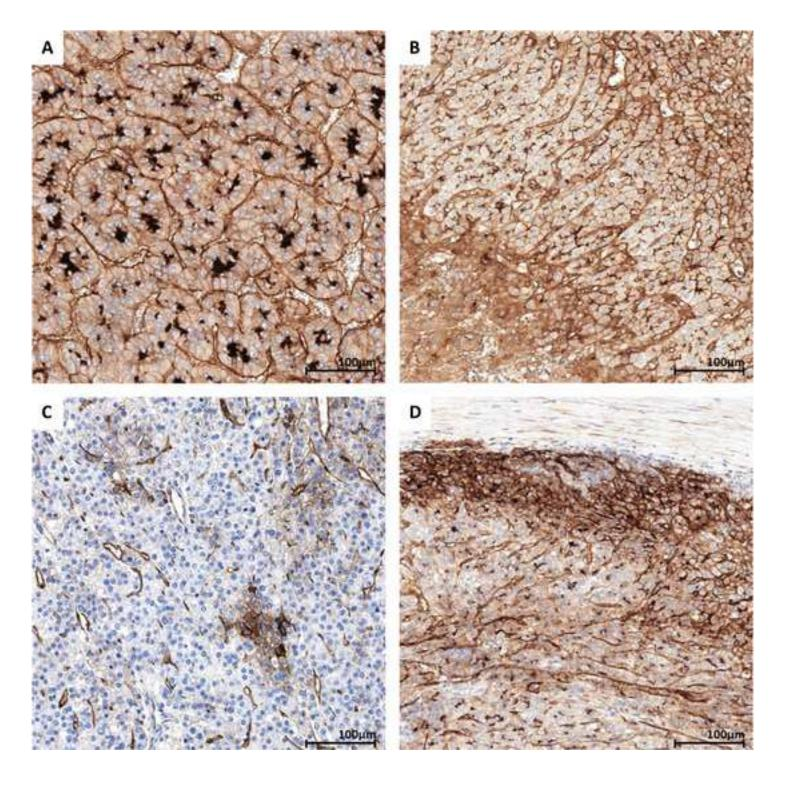

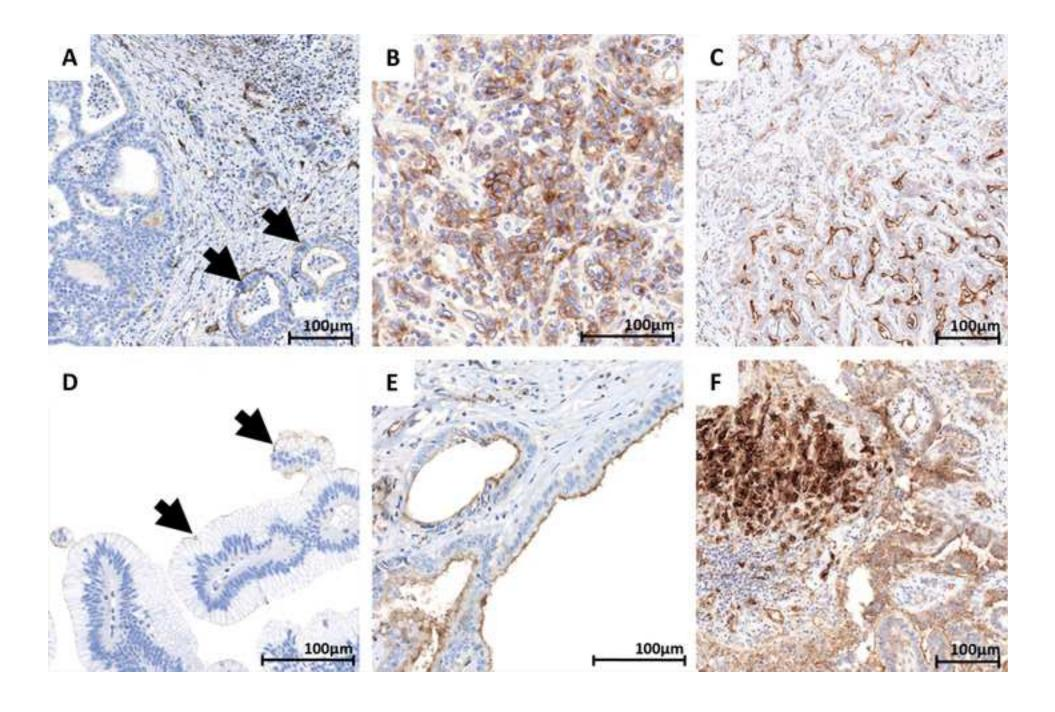

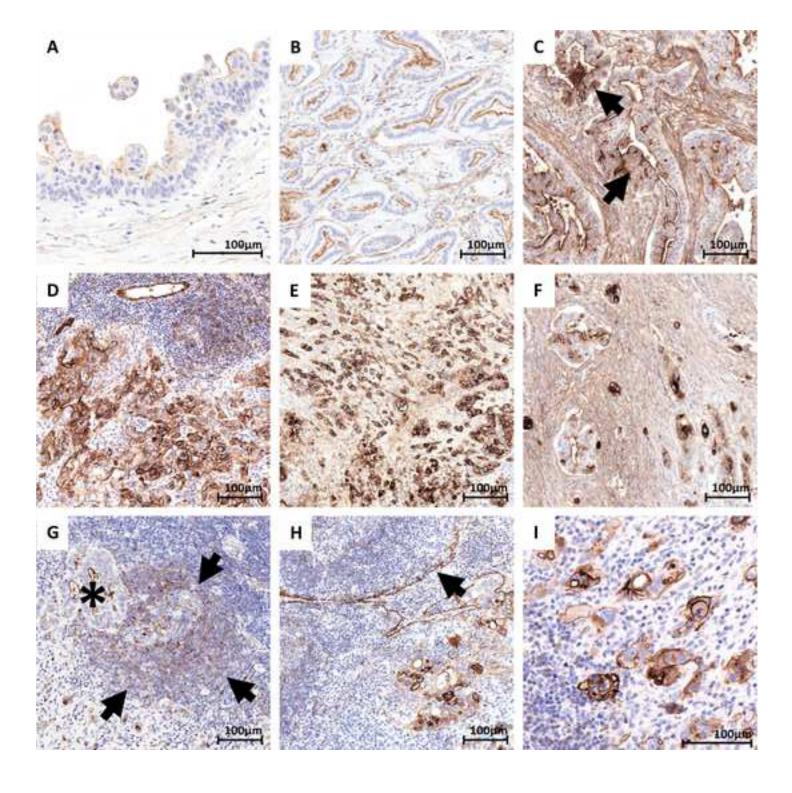

SUPPLEMENTARY MATERIAL

Supp. Table 1. Clinico-pathological features.

Lesion	Gender	Age	pT1-T2	pN+	рМ+	G1-G2	MVI+
	M:F (ratio)	median (range)	N (%)	N (%)	N (%)	N (%)	N (%)
HCC	17:7 (2.4)	63.5 (21-79)	19 (79)	1 (4)	2 (8)	17 (71)	11 (46)
TICC	17.7 (2.4)	03.3 (21-79)	19 (79)	1 (4)	2 (0)	17 (71)	11 (40)
ICC	14:10 (1.4)	69 (50-83)	13 (54)	8 (33)	2 (8)	17 (71)	16 (67)
Bile duct carcinoma	14:11 (1.3)	67 (42-80)	12 (48)	17 (68)	1 (4)	15 (60)	19 (76)
PDAC	27:15 (1.8)	68 (43-85)	29 (69)	36 (86)	6 (14)	20 (48)	32 (76)
Pancreatic MCA	0:5	60 (42-65)	NA	NA	NA	NA	NA
Pancreatic IPMN	7:5 (1.4)	71 (41-78)	NA	NA	NA	NA	NA
PanNET/PanNEC	13:10 (1.3)	52 (34-82)	12 (52)	9 (39)	2 (9)	19 (83)	13 (56)
Pancreatic ACC	16:3 (5.3)	67 (49-84)	10 (53)	5 (26)	8 (42)	NA	8 (42)

Legend: ACC: acinar cell carcinoma; HCC: hepatocellular carcinoma; ICC: cholangiocellular carcinoma; IPMN: intraductal papillary mucinous neoplasm; MCA: mucinous cystadenoma; MVI: microvascular invasion; NA: not assessable; PanIN: pancreatic intraductal neoplasia; PDAC: pancreatic ductal adenocarcinoma; PanNET/PanNEC: pancreatic neuroendocrine tumor/ pancreatic neuroendocrine carcinoma.

Supp. Table 2. CD73 expression in PDAC cases, according to PanIN, G1-G2 and G3 areas, and in paired metastatic deposits.

Case	Tumor	PanIN	PanIN	G1-G2	G1-G2	G 3	G3	Metastasis	Metastasis	Metastasis
	Grade	CD73+ TC%	CD73 intensity	CD73+ TC%	CD73 intensity	CD73+ TC%	CD73 intensity	grade	CD73+ TC%	CD73 intensity
1	G2-G3	30	1	30	1.5	90	2	G1-G2	90	1
2	G2-G3	NA	NA	80	1.5	95	3			
3	G2-G3	NA	1.5	80	2	90	2.5			
4	G2-G3	NA	NA	50	1	90	2.5	G1-G2	15	1
5	G2-G3	10	NA	30	1	90	2.5			
6	G2-G3	30	NA	85	2	90	3	G3	95	2.5
7	G2-G3	NA	NA	80	2	90	3			
8	G2-G3	90	NA	70	1.5	95	1.5			
9	G2-G3	NA	NA	70	1.5	80	2.5			
10	G2-G3	80	1	40	1	80	2	G1-G2	70	1
11	G2-G3	0	1.5	80	1.5	90	2.5	G1-G2	70	1.5
12	G2-G3	80	NA	80	1.5	90	2.5	G3	95	2
13	G2-G3	NA	NA	60	1	70	2.5	G3	95	2.5
14	G2-G3	NA	NA	80	1	95	3			
15	G2-G3	95	1	90	1.5	95	2			
16	G2-G3	NA	NA	95	2.5	90	3			
17	G2-G3	NA	NA	5	1	70	1.5			
18	G2-G3	30	1.5	40	1.5	40	1.5			
19	G2-G3	NA	NA	70	1.5	70	3			
20	G2-G3	NA	NA	30	1	40	1.5			
21	G1-G2	NA	NA	85	1.5	NA	NA	G1-G2	10	1

22	G1-G2	NA	NA	70	1	NA	NA	G1-G2	15	1
23	G1-G2	NA	NA	80	1	NA	NA			
24	G1-G2	NA	NA	0	0	NA	NA			
25	G1-G2	30	0	65	1	NA	NA			
26	G1-G2	15	1	80	1.5	NA	NA			
27	G1-G2	NA	1	90	1.5	NA	NA			
28	G1-G2	NA	NA	70	1	NA	NA			
29	G1-G2	NA	1.5	50	1	NA	NA	G1-G2	15	1
30	G1-G2	NA	1	60	1	NA	NA			
31	G1-G2	NA	NA	80	2	NA	NA			
32	G1-G2	90	NA	80	1.5	NA	NA			
33	G1-G2	NA	NA	60	1	NA	NA	G1-G2	20	1
34	G1-G2	NA	NA	80	1.5	NA	NA	G3	90	2
35	G1-G2	30	1	30	1.5	NA	NA			
36	G1-G2	NA	NA	60	2	NA	NA			
37	G1-G2	NA	NA	NA	NA	90	2.5			
38	pure G3	NA	1	NA	NA	70	2			
39	pure G3	0	NA	NA	NA	95	3			
40	pure G3	NA	0	NA	NA	95	3			
41	pure G3	NA	NA	NA	NA	95	3			
42	pure G3	NA	NA	NA	NA	95	3			

Supp. Table 3. Cox univariate analysis for hepatobiliary malignancies.

Variable (category)	HR	IC 95%	p-value
Age	1.014	(0.985 - 1.044)	0.352
Gender (Male)	0.720	(0.351 - 1.477)	0.370
Pathological T stage (pT3-pT4)	2.242	(1.165 - 4.315)	0.016
Pathological Nodal status (positive)	4.283	(2.047 - 8.962)	< 0.001
Pathological Metastatic disease	0.955	(0.334 - 2.733)	0.932
Microvascular invasion	2.760	(1.290 - 5.904)	0.009
Tumor grade (G2-G3) *	2.463	(1.213 - 5.001)	0.013
CD73+TC%	1.010	(1.001 - 1.020)	0.032
CD73 intensity	1.489	(0.979 - 2.263)	0.063
CD73+TC% intensity=3	1.026	(1.008 - 1.045)	0.006

^{*} ACC were not included for the analysis of this parameter.

Supp. Table 4. Cox univariate analysis for HCC, ICC, Bile duct carcinoma, PDAC, and ACC.

Variable		HCC			ICC		Bi	le duct carci	noma		PDAC			ACC	
	HR	95,0% IC	p-value	HR	95,0% IC	p-value	HR	95,0% IC	p-value	HR	95,0% IC	p-value	HR	95,0% IC	p-value
Age	1.00	(0.9-1.1)	0.95	1.16	(1-1.4)	0.14	0.96	(0.9-1)	0.18	1.02	(1-1.1)	0.46	1.07	(0.9-1.2)	0.31
Gender (Male)	NA			0.68	(0.1-8.7)	0.776	1.11	(0.3-4.7)	0.89	2.58	(0.6-11.8)	0.22	0.65	(0.7-6.3)	0.65
Pathological T stage (pT3-pT4)	2.47	(0.4-15.3)	0.33	NA			0.34	(0.1-2)	0.24	0.79	(0.2-2.6)	0.7	0.16	(0-1.5)	0.11
Pathological Nodal status (positive)	NA			11.9	(1.2-117.7)	0.03	2.7	(0.5-14.4)	0.25	1.41	(0.2-11.1)	0.74	2.17	(0.3-15.4)	0.44
Pathological Metastatic disease	NA			NA			NA			4.27	(0.7-25.6)	0.11	0.91	(0.1-6.5)	0.93
Microvascular invasion	1.92	(0.2-22.1)	0.6	1.79	(0.2-17.3)	0.62	1.64	(0.3-9.4)	0.58	29.59	(0.1-10671.9)	0.26	3.46	(0.6-21.7)	0.19
Tumor grade	4.14	(0.5-37.9)	0.21	0.73	(0.1-7.2)	0.79	1.39	(0.3-7.4)	0.7	1.2	(0.4-3.8)	0.76	NA		
(G2-G3)															
CD73+TC%	0.96	(0.9-1)	0.04	1.01	(1-1)	0.6	1.00	(1-1)	0.79	1.07	(1-1.1)	0.02	1.02	(0.8-1.4)	0.89
CD73 intensity	0.01	(0-0.6)	0.03	1.52	(0.3-9)	0.64	1.86	(0.4-9.4)	0.46	1.41	(0.5-3.8)	0.5	1.3	(0.5-3.5)	0.6
CD73+TC% intensity=3	0.97	(0.9-1.1)	0.67	1.00	(0.8-1.3)	0.99	1.00	(1-1)	0.97	1.02	(1-1)	0.08	0.86	(0.4-1.9)	0.69

Legend: ACC: acinar cell carcinoma; ICC: cholangiocellular carcinoma; HCC: hepatocellular carcinoma; MVI: microvascular invasion; NA: not applicable (insufficient number of cases or events); PDAC: pancreatic ductal adenocarcinoma; TC: tumor cells.

Figure S1. CD73 mRNA levels in tumors according to public datasets accessible from cBioPortal.

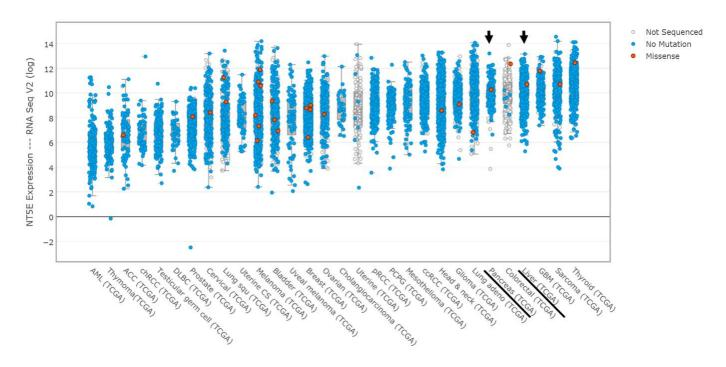

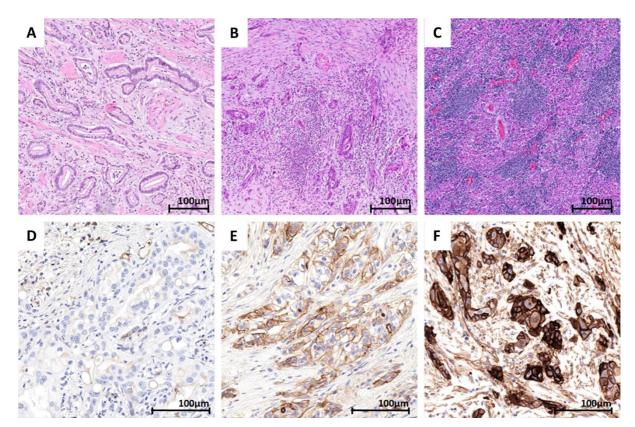

Figure S2. Visual references for the analysis of specimens.

A-C, Quantity of tumor infiltrating mononuclear cells (TIMC) was semiquantitatively scored in a three tiers system: A, scattered (score=1); B, easy to find (score=2); C extension similar to that of tumor cells (score=3). D-F, Intensity of CD73 staining was also evaluated in a three tiers system: D, mild (score=1); E, moderate (score=2) and F, strong (score=3).

Fig. S3. CD73 in normal hepatobiliopancreatic tissues.

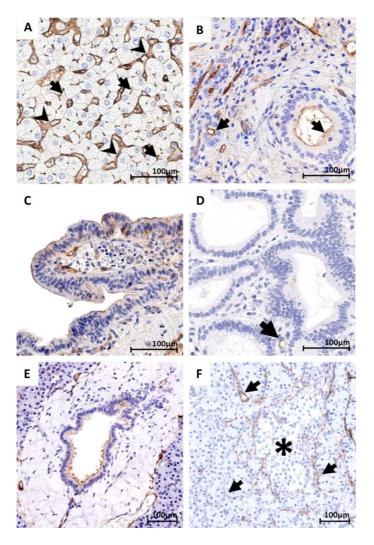

A, Normal liver lobule showing moderate canalicular staining of hepatocytes (arrows) and endothelial sinusoidal staining (arrowheads). B, Normal liver portal tract showing mild apical staining in bile ducts epithelium (arrows). C, Normal common bile duct showing mild apical staining in the epithelial lining. D, Normal bile ducts showing no CD73 staining in the presence a positive internal control (endothelial staining in the adjacent vessel, arrow). E, Normal pancreas, showing mild apical staining of a large pancreatic duct (centre) and adjacent endothelial vascular staining. F, Normal pancreas, showing negative staining in pancreatic acini and Langerhans islet (asterisk) in the presence of positive internal controls (endothelial and stromal staining, arrows).

PDAC cases N=42 Pure G1-G2 G1-G2-G3 Pure G3 N=17 N=20 N=5 Metastasis (G3) PanIN Metastasis (G1-G2) PanIN Metastasis (G1-G2) PanIN N=4 N=4 N=1 N=9 N=4 N=1 Metastasis (G3) N=3

Figure S4. Diagram of CD73 analysis in PDAC specimens.

Figure S5. CD73 in pancreatic mucinous lesions, neuroendocrine tumors and acinar cell carcinoma.

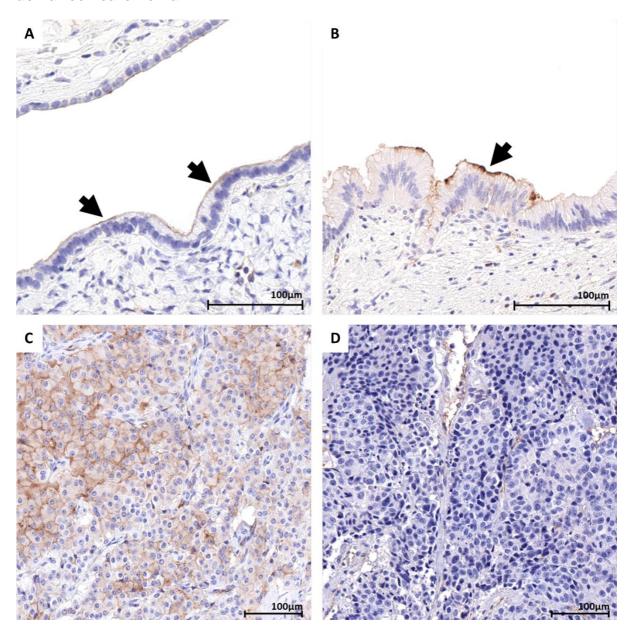

A, Mucinous cystadenoma showing mild (score 1) apical expression in dysplastic cells. B, Intraductal Papillary Mucinous Neoplasia showing focal moderate apical expression in dysplastic cells. C, G2 pancreatic neuroendocrine tumor showing heterogeneous moderate (score 2) membranous and cytoplasmic expression in neoplastic cells. D, Acinar cell carcinoma showing absence of expression in neoplastic cells.

Figure S6. Cumulative overall survival rates for hepatobiliopancreatic malignancies, based on CD73 expression (Kaplan-Meier plot).

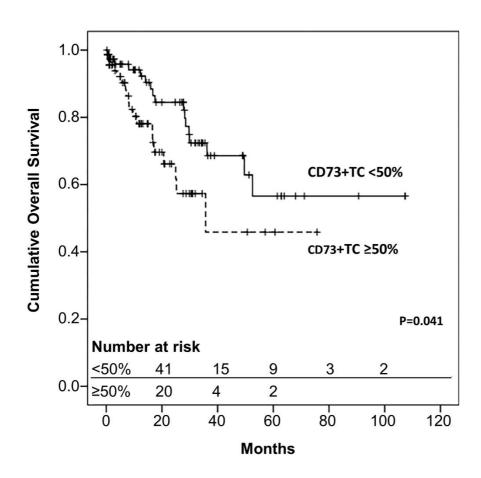

In hepatobiliopancreatic malignancies, the presence of <50% of CD73+ tumor cells (TC) (continuous line) significantly associated with longer overall survival, as compared with cases with \geq 50 of CD73+ TC (p = 0.041, log-rank test).

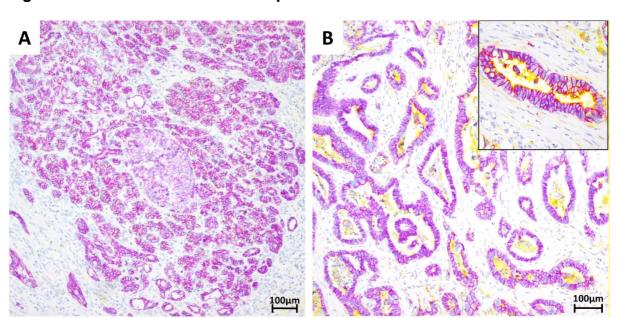

Figure S7. E-Cadherin and CD73 expression PDAC.

A, Non-neoplastic pancreas showing preserved membranous E-Cadherin (purple), without any detectable CD73 staining. B, Moderately differentiated (G2) PDAC showing preserved membranous E-Cadherin and coexistent membranous CD73 staining (yellow). C, Poorly differentiated (G3) PDAC showing a membranous/cytoplasmic CD73 staining associated with a focal loss of E-Cadherin (focal EMT phenotype). D, Poorly differentiated (G3) PDAC showing a membranous/cytoplasmic CD73 staining associated with a diffuse loss of E-Cadherin (extensive EMT phenotype).