Contents lists available at ScienceDirect

Bone



journal homepage: www.elsevier.com/locate/bone

Rapid Communication

Exome sequencing identifies *CTSK* mutations in patients originally diagnosed as intermediate osteopetrosis



Alessandra Pangrazio ^{a,b}, Alessandro Puddu ^{c,d}, Manuela Oppo ^c, Maria Valentini ^c, Luca Zammataro ^b, Ashok Vellodi ^e, Blanca Gener ^f, Isabel Llano-Rivas ^f, Jamal Raza ^g, Irum Atta ^g, Paolo Vezzoni ^{a,b}, Andrea Superti-Furga ^h, Anna Villa ^{a,b}, Cristina Sobacchi ^{a,b,*}

^a UOS/IRGB, Milan Unit, CNR, Milan, Italy

^b Humanitas Clinical and Research Center, Rozzano, Italy

^c CRS4 Bioinformatics Laboratory, Parco Scientifico e Tecnologico POLARIS, Pula, Italy

^d IRGB-CNR, Cittadella Universitaria di Monserrato, Cagliari, Italy

e Great Ormond Street Children's Hospital, London, United Kingdom

^f Servicio de Genética, BioCruces Health Research Institute, Hospital Universitario Cruces, Barakaldo, Spain

^g National Institute of Child Health, Karachi, Pakistan

^h Department of Pediatrics, Lausanne University Hospital and University of Lausanne, Lausanne, Switzerland

ARTICLE INFO

Article history: Received 10 September 2013 Revised 4 November 2013 Accepted 14 November 2013 Available online 20 November 2013

Edited by: Bente Langdahl

Keywords: Exome sequencing CTSK Sclerosing bone disorder Differential diagnosis Therapy

ABSTRACT

Autosomal Recessive Osteopetrosis is a genetic disorder characterized by increased bone density due to lack of resorption by the osteoclasts. Genetic studies have widely unraveled the molecular basis of the most severe forms, while cases of intermediate severity are more difficult to characterize, probably because of a large heterogeneity. Here, we describe the use of exome sequencing in the molecular diagnosis of 2 siblings initially thought to be affected by "intermediate osteopetrosis", which identified a homozygous mutation in the *CTSK* gene. Prompted by this finding, we tested by Sanger sequencing 25 additional patients addressed to us for recessive osteopetrosis and found *CTSK* mutations in 4 of them. In retrospect, their clinical and radiographic features were found to be compatible with, but not typical for, Pycnodysotosis. We sought to identify modifier genes that might have played a role in the clinical manifestation of the disease in these patients, but our results were not informative. In conclusion, we underline the difficulties of differential diagnosis in some patients whose clinical appearance does not fit the classical malignant or benign picture and recommend that *CTSK* gene be included in the molecular diagnosis of high bone density conditions.

© 2013 The Authors. Published by Elsevier Inc. Open access under CC BY-NC-ND license.

Introduction

The osteopetroses are a group of clinically and genetically heterogeneous bone diseases sharing the hallmark of increased bone density on radiographs [1]. This pathological feature results from abnormalities in either osteoclast differentiation or function [2]. Clinical and molecular dissection of osteopetroses has identified forms with different severity and prognosis [3], even though classification of single patients into a specific subgroup is not always easy due to the rareness of these conditions and to the presence of a variety of additional clinical features. On the other hand, the possibility to obtain a precise molecular diagnosis importantly impacts on the patients' management [2,3].

E-mail address: cristina.sobacchi@humanitasresearch.it (C. Sobacchi).

Since its first application few years ago [4–6], whole exome sequencing has been exploited to identify the causative gene of many monogenic disorders, including skeletal diseases. Exome sequencing offers the great advantage that large groups of affected individuals are not required; on the contrary, the analysis can be successfully conducted in a single family, which is very useful when only atypical or extremely rare forms of a heterogeneous disease are left for diagnosis.

Here we report the results of exome sequencing in 2 siblings with an initial clinical diagnosis of intermediate osteopetrosis, which identified a mutation in the Cathepsin K (*CTSK*) gene, known to cause Pycno-dysostosis (MIM 265800). This finding prompted us to analyze the same gene in 25 patients addressed to us with a clinical diagnosis of recessive osteopetrosis with no recognized genotype, leading to the identification of mutations in *CTSK* in 4 additional patients.

The cathepsins constitute a family of lysosomal cysteine proteases responsible for several important cellular processes [7]. They are produced in an inactive form containing an N-terminal proregion, which is cleaved upon activation and required for proper protein folding and intracellular trafficking, and for inhibition of the proteolytic function until the proenzyme reaches the lysosome [8]. In particular, Cathepsin



^{*} Corresponding author at: Humanitas Clinical and Research Center, Via Manzoni 113, 20089 Rozzano, MI, Italy. Fax: + 39 0282245191.

^{8756-3282 © 2013} The Authors. Published by Elsevier Inc. Open access under CC BY-NC-ND license. http://dx.doi.org/10.1016/j.bone.2013.11.014

K is a marker of late osteoclast differentiation with an important role in the degradation of bone organic matrix [9]. In addition, studies in animal models demonstrated its involvement in autoimmune and inflammatory diseases through regulation of Toll-like receptor 9 (TLR9) signaling [10].

Our molecular results allowed redirecting the clinical diagnosis in 6 patients, in support of the possibility that exome sequencing is routinely used as a diagnostic tool in the near future, especially for disorders that share a common clinical presentation but are genetically heterogeneous.

Materials and methods

Samples

Clinical data and specimens, including blood and DNA samples, were collected from patients and their parents after informed consent. This research complies with the standards established by the Independent Ethical Committee of the Humanitas Clinical and Research Centre.

Exome analysis

Exome capture was performed using 1.5 µg of high-quality genomic DNA from each patient and the TruSeq Exome Enrichment Kit (Illumina) that provides coverage across 62 Mb of exomic sequence, including 5' UTR, 3' UTR, microRNA and other non-coding regions. The enriched library was validated by the Agilent DNA 1000 Kit and loaded on the cBot Station (Illumina) to create clonal clusters on the flow cell. Sequencing was performed at the CRS4 center (Centro di Ricerca, Sviluppo e Studi Superiori in Sardegna, Italy) on the Hiseq2000 Instrument. Reads extracted with the Illumina tools were aligned to the reference genome hg19 by using Seal 0.2.3 and stored in compressed binary files (BAM). Single nucleotide variations as well as insertions and deletions were called using the Genome Analysis Toolkit (GATK) [11]. Quality controls were performed using the QC Tool [12]. The variants thus identified were merged in a unique list, in a Variant Call Format (VCF) file, and successively annotated by ANNOtation of genetic VARiants (ANNOVAR) [13]. Finally, variants were further prioritized and filtered according to a basic workflow for exome sequencing.

Sanger sequencing

CTSK gene amplification and direct sequencing of exons and intronexon boundaries were performed as described [14]. The mutation nomenclature conforms to HGVS (www.hgvs.org/mutnomen) [15]; the reference sequence for the genomic DNA is GenBank NC_000001. 10, while for the cDNA is GenBank NM_000396.2 (the numbering starts with nucleotide + 1 for the A of the ATG-translation initiation codon).

Primer sequences and conditions for amplification and sequencing of selected genomic regions of Low density lipoprotein receptorrelated protein 4 (*LRP4*), Filamin B (*FLNB*), Cerberus 1 homolog (*CER1*) and Osteopontin (*OPTN*) genes are available upon request.

In silico analysis

The putative effect of the mutations identified in *CTSK* gene was predicted using the publicly available tools Mutation Taster (http://www.mutationtaster.org/), PolyPhen-2 (http://genetics.bwh.harvard. edu/pph2/), SIFT and Provean (http://provean.jcvi.org/genome_submit. php).

Results

Patients

Family 1 came from Kashmir (Pakistan) and comprised 2 affected siblings born from consanguineous parents (first cousins). Both patients were reported to have a "slow onset" form of osteopetrosis which was thought to be of autosomal recessive inheritance due to parental consanguinity and the absence of symptoms possibly related to the disease in their parents. The elder child (Patient 1A) had a transient anemia as an infant, but since has had normal blood counts (Hb 12 g/dl, WBC 10.1×10^9 /l, neutrophils 2.37×10^9 /l and platelets 255×10^9 /l, at 12 years). Growth retardation was reported and became more striking with the age (height <0.4th centile and weight at 0.4th centile) at 12 years. She presented with proptosis and became totally blind when she was 5 years old. At 11 years she had an episode of dysesthesia in both arms and legs and an MRI examination showed a Chiari malformation. An intra-ventricular shunt was inserted to reduce intracranial pressure. At the moment she is not receiving any therapy, attending school in reasonably good conditions.

Her younger sister (Patient 1B) was diagnosed in the first year of life due to family history, and showed mild anemia and short stature (height <3rd centile at 34 months). Diagnosis was confirmed by plain X-rays. When she was 2.5 years old, she began to display visual impairment, despite normal visual evoked potentials (VEP). Bronchiectasis was also present. At 3 years she received matched bone marrow transplantation (BMT) after conditioning according to the European Group for Bone Marrow Transplantation-European Society for Immunodeficiencies (EBMT-ESID) guidelines (www.esid.org/downloads/ OPGuidelines-2011). She reached full engraftment, even though bone improvement was evident only after 5 months; post-transplant complications were graft versus host disease (GvHD), grade 1, and transient mild veno-occlusive disease (VOD). Ophthalmological follow-up showed slightly reduced visual acuity (right -0.14 and left 0.14), full visual fields and pink optic nerves. Growth is poor at 8.5 years even though partially improved post-BMT (height from 0.3 cm below the 0.4th centile before BMT to 0.1 cm below the 0.4th centile). Hematological parameters are now within normal range.

Patient 2 was born from consanguineous Pakistani parents (first cousins). She presented with the complaint of progressive pallor for one month at 12 years of age. On examination she showed severe anemia (Hb 6.3 g/dl) and splenomegaly, raising the suspicion of hemolytic anemia; however, work up turned out to be negative. The presence of growth retardation (height <2nd centile, weight 9th centile) and complete skeletal survey led to the diagnosis of osteopetrosis (see Fig. 1a upper panel, for the most recent radiological cranial evaluation). She was initially treated with steroids and calcitriol and then received blood transfusion from the age of 15; at present (17 years old) she is on calcitriol only. She presents proptosis, malar prominence and short stature.

Patient 3 was born from consanguineous Bangladeshi parents. He was diagnosed with mild osteopetrosis at 9 months due to a generalized increase in bone density on X-ray and visual impairment requiring optic nerve decompression (at 9 years of age), while the hematological compartment was normal. He has had also recurrent mal-uniting fractures of the femur. At present he is alive and clinically stable at 19 years of age.

Patient 4 was born from Black Caribbean unrelated parents. She was accidentally diagnosed at 3 years of age, during a routine X-ray performed after swallowing a screw. She also displayed moderate anemia (Hb 10.4 g/dl) and mild visual impairment with a slight nystagmus, while on a CT scan foramen magnum narrowing and a syrinx were present. At the age of 7 she underwent a foramen magnum decompression for cerebellar tonsil ectopia and developed hydrocephalus in the post-operative period requiring placement of ventriculo-peritoneal shunt. She is alive at 10 years of age with stable hematological conditions, an

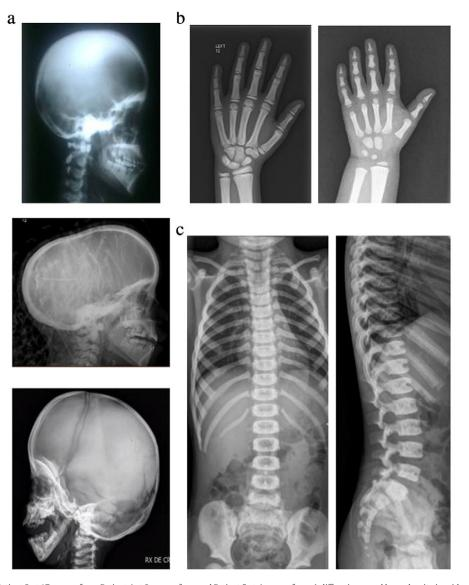

Fig. 1. Selected radiographs of Patient 2 at 17 years of age, Patient 4 at 8 years of age and Patient 5 at 4 years of age. A diffuse increased bone density is evident. Panel a: Lateral view of the skull (Patient 2 top; Patient 4 middle; Patient 5 bottom). Loss of the mandible angle is present only in Patient 5, which also presents wormian bones. The superposition on the X-ray in the middle is caused by braids (the patient being of Caribbean origin). Panel b: Hand radiographs of Patient 4 (left) and Patient 5 (right). The distal phalangeal tufts are small and this might be considered an early sign of acroosteolysis (but also a normal variant); however no overt signs of acroosteolysis are present, possibly because of their relatively young age. Only the diaphyseal constriction of metacarpals in Patient 5 is suggestive of Pycnodysostosis. Panel c: "Sandwich vertebrae" in Patient 5. The lateral view shows peripheral bone sclerosis with central hypo-densities and a wide anterior notch corresponding to the arterial canal.

important syrinx in the spinal cord, and obstructive sleep apnea requiring nocturnal continuous positive airway pressure. The available X-rays also show scaphocephaly (Fig. 1a central panel), which is rarely seen in osteopetrosis while it has been reported in Pycnodysostosis; distal phalangeal tufts are small, but no overt signs of acroosteolysis are apparent (Fig. 1b left panel).

Patient 5 was born from Pakistani, reportedly unrelated parents. Since the age of 3, he was followed due to growth retardation (height <3rd centile at 5 years of age) and anemia (Hb 8.8 g/dl). Recently, skeletal survey showed the presence of osteopetrotic radiological signs including generalized increase in bone density (Fig. 1b right panel), cranial sclerosis particularly at the skull base (Fig. 1a bottom), widening of anterior ribs and long bone metaphysis, Erlenmeyer flask deformity of distal femurs and suggested "sandwich vertebrae" (Fig. 1c). However, the loss of the mandible angle and the presence of wormian bones might have suggested a diagnosis of Pycnodysotosis (Fig. 1a bottom). He is alive at 5 years in reasonably good conditions.

In all patients laboratory findings regarding the immune compartment were within a normal range, even though no extensive characterization was done.

Molecular results

We performed exome sequencing in the 2 affected siblings of Family 1 and achieved in both patients a $69 \times$ mean coverage over the 62 Mb targeted exome, with more than 94% of targeted regions covered. The overall transition to transversion rate (Ti/Tv) was 2.50 in line with what was expected for exome sequencing. The analysis identified a total of 179143 variants which were filtered with dbSNP137 and 1000 Genome Project and according to the pattern of inheritance of the disease and to the parental consanguinity (Table 1). Among the homozygous variants, we found a mutation in exon 3 of the *CTSK* gene (g.2128C > T) which could be considered responsible for the disease in Patients 1A and 1B (Table 2); of note, the same mutation, leading to

Table 1

Number of variants/genes identified in patients 1A and 1B through exome sequencing.

Total variants	179143
Shared variants after base quality filtering	126965
Homozygous variants	16082
Non-synonymous/indel/splice site variants	3525
Novel variants (dbSNP137/1000GP queried)	165
Genes with plausible disease association	3

an amino acid substitution at codon 46 (p.Arg46Trp), was already known to cause Pycnodysostosis [16]. The nucleotide change was confirmed by Sanger sequencing in the homozygous state in the patients and in the heterozygous state in their parents (Supplementary Fig. 1, which also shows the mutations found in the other patients).

This finding prompted us to sequence the *CTSK* gene in other 25 patients sent us with a clinical diagnosis of autosomal recessive osteopetrosis (ARO) but in whom we could not identify a molecular defect in the known ARO genes [3]. Among these patients we identified 4 individuals bearing mutations in the *CTSK* gene. In particular, Patient 2 was a compound heterozygote for the nucleotide change above described and a deletion of 3 nucleotides in exon 4 (g.2343_2345del), leading to the deletion of a single residue (p.Lys89del). Her father was heterozygous for the missense mutation, while maternal DNA was not available as the patient's mother deceased several years earlier.

Patient 3 was homozygous for a transversion in exon 4 (g.2340A > C) leading to an amino acid substitution at codon 88 (p.Gln88Pro); this nucleotide change was confirmed in her parents in the heterozygous state.

Patient 4 was compound heterozygous for a nucleotide change in exon 3 (g.2131C > A), causing an amino acid substitution at codon 47 (p.Arg47Ser), and a deletion of 2 nucleotides in exon 6 (g.8746_8747del), causing a frameshift and a premature protein termination (p.Ser246CysfsX4).

Patient 5 was homozygous for the same nucleotide change found in patients 1A, 1B and 2 (g.2128C > T); his parents carried this mutation in the heterozygous state.

Apart from p.Arg46Trp, the other changes are herein described for the first time. The 3 missense mutations (p.Arg46Trp, p.Arg47Ser and p.Gln88Pro) and the single amino acid deletion (p.Lys89del) are located in the CTSK proregion, while the frameshift (p.Ser246CysfsX4) affects the mature enzyme.

As already reported for Arg46, the neighboring Arg47 is highly conserved among species and is also found in the corresponding position in human cathepsins K, S and L [16].

The missense substitutions (p.Arg46Trp, p.Arg47Ser and p.Gln88Pro) and the single amino acid deletion (p.Lys89del) were not found in more than 100 chromosomes from healthy unrelated individuals from the same geographical area, and were not present in SNP databases; therefore they are unlikely to be neutral polymorphisms. Of note, in silico analysis using several tools (Mutation Taster, PolyPhen-2, SIFT, Provean) predicted a damaging effect for all of them. In addition, exome sequencing data in the affected siblings of Family 1 detected a number of known both homozygous and heterozygous single nucleotide variants (SNV) in a set of genes already associated with bone defects or bone mineral density (Supplementary Table 1). In this list, we selected exonic non-synonymous SNVs with a minor allele frequency below 0.1 in both the Exome Sequencing Project (ESP6500) and the 1000 Genome Project; this value was chosen based on the hypothesis that variants less frequent in the general population might more importantly impact on the disease-causing allele. We speculated that the presence of one or more specific SNVs in all the patients here described could modify the classical pycnodysostotic phenotype. So, we genotyped the selected variants in all six patients, but we could not identify a shared genotype or SNV (Supplementary Table 2).

Discussion

To date, the molecular and cellular basis of a considerable number of genetic disorders is still unknown and this knowledge gap is reflected in not always satisfactory diagnostic and therapeutic strategies. However, the contribution of new, high-throughput techniques for the sequencing of the human genome has importantly speeded up the identification of the genes responsible for many diseases. In particular exome sequencing has come to the fore only few years ago, but has already widely demonstrated its power in identifying both new disease genes and new genotype-phenotype associations [17]. Our results further support the role of exome sequencing in the differential diagnosis of genetically heterogeneous diseases. The clinical presentation of 6 patients in our cohort was originally described as mild osteopetrosis, but molecular analysis failed to detect mutations in any of the genes known to cause this phenotype in humans. Exome sequencing in 2 affected siblings detected a mutation in the CTSK gene already reported in Pycnodysostosis [16], and mutations in the same gene were subsequently found in the remaining 4 affected individuals. Pycnodysostosis shares with ARO some clinical features, such as a generalized increase in bone density, frontal bossing, short stature, delayed abnormal tooth eruption and fragility fractures. Indeed, one of the 2 original descriptions of Pycnodysostosis in 1962 named it an osteopetrosis variant [18,19]. However, Pycnodysostosis is usually a progressive but relatively benign condition. It presents in the first years of life with short stature, a peculiar facial appearance with bi-temporal narrowing, and clinical and radiographic signs such as stubby hands and feet with acroosteolysis, hypoplasia of the maxilla and absence of the mandible angle, which are considered essentially pathognomonic [20,21]. Evaluation of the radiographic documentation available from 3 out of 6 patients showed in 2 of them absence of the obtuse mandible angle on a craniolateral view, and in all of them absence of obvious acroosteolysis of the hands, thus suggesting that the radiological evidence was not sufficient for an unequivocal clinical classification.

Variants in other genes involved in bone homeostasis might have impacted on the radiological presentation of these patients. Proving which variants are actually playing as modifiers of a given condition is

Та			
		~	

Molecular findings in 6	new	CTSK-dependent	patients.
-------------------------	-----	----------------	-----------

Patient	Genomic change ^a	Location in DNA	cDNA change ^b	Protein change/effect	Location in protein
1A and 1B	g.2128C > T	Exon 3	c.136C > T	p.Arg46Trp	Proregion
	g.2128C > T	Exon 3	c.136C > T	p.Arg46Trp	-
2	g.2128C > T	Exon 3	c.136C > T	p.Arg46Trp	Proregion
	g.2343_2345del	Exon 4	c.266_268del	p.Lys89del	
3	g.2340A > C	Exon 4	c.263A > C	p.Gln88Pro	Proregion
	g.2340A > C	Exon 4	c.263A > C	p.Gln88Pro	-
4	g.2131C > A	Exon 3	c.139C > A	p.Arg47 Ser	Proregion
	g.8746_8747del	Exon 6	c.737_8delCT	p.Ser246CysfsX4	Mature protein
5	g.2128C > T	Exon 3	c.136C > T	p.Arg46Trp	Proregion
	g.2128C > T	Exon 3	c.136C > T	p.Arg46Trp	

^a Accession number genomic sequence of the CTSK gene: NC_000001.10.

^b Accession number of the CTSK cDNA: NM_000396.2; the numbering used starts with nucleotide + 1 for the A of the ATG-translation initiation codon.

not a trivial issue [22]. In the present work, we restricted the analysis to coding, non-synonymous SNV with low frequency in the general population, found in genes related to bone phenotypes; however, this strategy did not identify a genotype common to all the patients, which could support the idea of an involvement in disease modulation. A more comprehensive study including also synonymous and non-coding variants, genotyping of a larger cohort of patients and functional studies might have more chances to succeed, but in our case it could not be performed due to the limited sample size.

Overall, our results show that, when the defects commonly referred to as pathognomonic of a specific skeletal disease are absent or are not evaluated correctly, the radiographic signs of increased bone density can be non-specific and insufficient to point at a specific diagnosis, as occurred in our patients. In this case, the genetic analysis becomes crucial. Indeed, several investigators who have applied whole exome sequencing in the clinical diagnostics have remarked that so-called "atypical" or incomplete cases that do not fulfill the textbook diagnostic criteria seem to be common [23,24]. In other words, atypical patients must be much more frequent than hitherto appreciated. This is a strong point in favor of a broader and unbiased approach to molecular diagnostics.

Exploiting new sequencing technologies, a "gene panel" approach can be implemented in the diagnosis of conditions that share clinical signs but have a heterogeneous molecular basis (e.g., lysosomal storage diseases with skeletal involvement or osteogenesis imperfecta and bone fragility disorders, known to be associated with more than 10 different genes) [1]. Indeed different platforms designed to enrich the target regions of genes implicated in specific bone diseases are under development as rapid and powerful diagnostic tools [25]. An alternative strategy could consist in limiting the analysis of data from whole exome sequencing to only the genes relevant to the patient phenotype; this would allow to increase the number of genes under investigation without repeating the test, in case the first selected subpanel is negative [26].

In conclusion, although a careful examination of the clinical picture and of high quality X-rays might correctly have raised the right diagnostic suspicion in some of our cases, thus avoiding the decision to use the exome approach, we would recommend that *CTSK* gene be included in the molecular diagnosis of intermediate forms of human ARO and, more in general, of high-density bone conditions, even when Sanger sequencing is used for the mutation screening.

Supplementary data to this article can be found online at http://dx. doi.org/10.1016/j.bone.2013.11.014.

Disclosure statement

The authors have nothing to disclose.

Acknowledgments

This work was partially supported by the Telethon Foundation [grant GGP12178 to C.S.]; by PRIN Project [200999KRFW-002 to P.V. and 20102M7T8X_003 to A.V.]; by Giovani Ricercatori from Ministero della Salute [grant GR-2008-1134625 to C.S.]; by Ricerca Finalizzata from Ministero della salute [RF-2009-1499,542 to A. Villa] and by PNR-CNR aging Program 2012–2014.

References

- Warman ML, Cormier-Daire V, Hall C, Krakow D, Lachman R, LeMerrer M, et al. Nosology and classification of genetic skeletal disorders: 2010 revision. Am J Med Genet A 2011;155A:943–68.
- [2] Villa A, Guerrini MM, Cassani B, Pangrazio A, Sobacchi C. Infantile malignant, autosomal recessive osteopetrosis: the rich and the poor. Calcif Tissue Int 2009;84:1–12.
- [3] Sobacchi C, Schulz A, Coxon FP, Villa A, Helfrich MH. Human osteopetrosis: genetics, treatment and new insights into osteoclast function. Nat Rev Endocrinol 2013;9:522–36.
- [4] Choi M, Scholl UI, Ji W, Liu T, Tikhonova IR, Zumbo P, et al. Genetic diagnosis by whole exome capture and massively parallel DNA sequencing. Proc Natl Acad Sci U S A 2009;106:19096–101.
- [5] Hoischen A, van Bon BW, Gilissen C, Arts P, van Lier B, Steehouwer M, et al. De novo mutations of SETBP1 cause Schinzel-Giedion syndrome. Nat Genet 2010;42:483–5.
- [6] Ng SB, Buckingham KJ, Lee C, Bigham AW, Tabor HK, Dent KM, et al. Exome sequencing identifies the cause of a Mendelian disorder. Nat Genet 2010;42:30–5.
- [7] Turk V, Turk B, Turk D. Lysosomal cysteine proteases: facts and opportunities. EMBO J 2001;20:4629–33.
- [8] Cygler M, Mort JS. Proregion structure of members of the papain superfamily. Mode of inhibition of enzymatic activity. Biochimie 1997;79:645–52.
- [9] Inui T, Ishibashi O, Inaoka T, Origane Y, Kumegawa M, Kokubo T, et al. Cathepsin K antisense oligodeoxynucleotide inhibits osteoclastic bone resorption. J Biol Chem 1997;272:8109–12.
- [10] Asagiri M, Hirai T, Kunigami T, Kamano S, Gober HJ, Okamoto K, et al. Cathepsin K-dependent toll-like receptor 9 signaling revealed in experimental arthritis. Science 2008;319:624–7.
- [11] McKenna A, Hanna M, Banks E, Sivachenko A, Cibulskis K, Kernytsky A, et al. The genome analysis toolkit: a MapReduce framework for analyzing next-generation DNA sequencing data. Genome Res 2010;20:1297–303.
- [12] Berutti R, Reinier F, Atzeni R, Angius A, Cusano R, Marcelli M, et al. QCTool: an efficient toolkit to automatically generate quality metrics of next-generation sequencing data. Nürnberg, Germany: ESHG; June 23–26, 2012 [P11.119].
- [13] Wang K, Li M, Hakonarson H. ANNOVAR: functional annotation of genetic variants from high-throughput sequencing data. Nucleic Acids Res 2010;38:e164.
- [14] Donnarumma M, Regis S, Tappino B, Rosano C, Assereto S, Corsolini F, et al. Molecular analysis and characterization of nine novel CTSK mutations in twelve patients affected by pycnodysostosis. Hum Mutat 2007;28:524–33.
- [15] den Dunnen JT, Antonarakis SE. Mutation nomenclature extensions and suggestions to describe complex mutations: a discussion. Hum Mutat 2000;15:7–12.
- [16] Schilling AF, Mülhausen C, Lehmann W, Santer R, Schinke T, Rueger JM, et al. High bone mineral density in pycnodysostotic patients with a novel mutation in the propeptide of cathepsin K. Osteoporos Int 2007;18:659–69.
- [17] Gilissen C, Hoischen A, Brunner HG, Veltman JA. Unlocking Mendelian disease using exome sequencing. Genome Biol 2011;12:228.
- [18] Andren L, Dymling JF, Hogeman KE, Wendeberg B. Osteopetrosis acro-osteolytica: a syndrome of osteopetrosis, acro-osteolysis and open sutures of the skull. Acta Chir Scand 1962;124:496–507.
- [19] Maroteaux P, Lamy M. La pycnodysostose. Presse Med 1962;70:999-1002.
- [20] Soliman AT, Ramadan MA, Sherif A, Aziz Bedair ES, Rizk MM. Pycnodysostosis: clinical, radiologic, and endocrine evaluation and linear growth after growth hormone therapy. Metabolism 2001;50:905–11.
- [21] Xue Y, Cai T, Shi S, Wang W, Zhang Y, Mao T, et al. Clinical and animal research findings in pycnodysostosis and gene mutations of cathepsin K from 1996 to 2011. Orphanet J Rare Dis 2011;6:20.
- [22] Van Hul W. Identification of genetic modifiers of monogenic (bone) diseases: new tools available, but with limitations. J Bone Miner Res 2011;26:918–9.
- [23] Rauch A, Wieczorek D, Graf E, Wieland T, Endele S, Schwarzmayr T, et al. Range of genetic mutations associated with severe non-syndromic sporadic intellectual disability: an exome sequencing study. Lancet 2012;380:1674–82.
- [24] Need AC, Shashi V, Hitomi Y, Schoch K, Shianna KV, McDonald MT, et al. Clinical application of exome sequencing in undiagnosed genetic conditions. J Med Genet 2012;49:353–61.
- [25] Sule G, Campeau PM, Zhang VW, Nagamani SC, Dawson BC, Grover M, et al. Nextgeneration sequencing for disorders of low and high bone mineral density. Osteoporos Int 2013;24:2253–9.
- [26] Rehm HL. Disease-targeted sequencing: a cornerstone in the clinic. Nat Rev Genet 2013;14:295–300.