

#### **OPEN ACCESS**

EDITED BY Ianik Plante, KBRwyle, United States

REVIEWED BY Romain Natale, Clinique Saint Jean, France Florent Vilotte, Institut Bergonié, France

\*CORRESPONDENCE Rémy Kinj ☑ remy.kinj@chuv.ch

#### SPECIALTY SECTION

This article was submitted to Radiation Oncology, a section of the journal Frontiers in Oncology

RECEIVED 26 July 2022 ACCEPTED 09 December 2022 PUBLISHED 05 January 2023

#### CITATION

Bentahila R, Kinj R, Huck C, El Houat Y, Mampuya A, Tuleasca C, Ozsahin M, Bourhis J and Schiappacasse L (2023) Re-irradiation of recurrent vertebral metastasis after two previous spinal cord irradiation: A case report. *Front. Oncol.* 12:995376. doi: 10.3389/fonc.2022.995376

#### COPYRIGHT

© 2023 Bentahila, Kinj, Huck, El Houat, Mampuya, Tuleasca, Ozsahin, Bourhis and Schiappacasse. This is an openaccess article distributed under the terms of the Creative Commons Attribution License (CC BY). The use, distribution or reproduction in other forums is permitted, provided the original author(s) and the copyright owner(s) are credited and that the original publication in this journal is cited, in accordance with accepted academic practice. No use, distribution or reproduction is permitted which does not comply with these terms

# Re-irradiation of recurrent vertebral metastasis after two previous spinal cord irradiation: A case report

Rita Bentahila<sup>1</sup>, Rémy Kinj<sup>1\*</sup>, Constance Huck<sup>1</sup>, Yasmine El Houat<sup>1</sup>, Ange Mampuya<sup>1</sup>, Constantin Tuleasca<sup>2</sup>, Mahmut Ozsahin<sup>1</sup>, Jean Bourhis<sup>1</sup> and Luis Schiappacasse<sup>1</sup>

<sup>1</sup>Department of Radiation Oncology, Lausanne University Hospital (CHUV), Lausanne, Switzerland, <sup>2</sup>Department of Neurosurgery, Lausanne University Hospital (CHUV), Lausanne, Switzerland

**Background:** Management of a recurrent vertebral metastasis in a situation of previously irradiated spinal cord is a challenging clinical dilemma.

Case presentation: We report a first case of second retreatment of a spinal metastasis initially irradiated with standard radiotherapy and stereotactic body radiation therapy (SBRT), who subsequently progressed with imaging-confirmed local tumor progression at the same level. After a third course of irradiation with SBRT, a complete response was achieved. After 8 months of follow-up, the patients remain free of local recurrence.

**Conclusion:** A third course of vertebral irradiation for a recurrent vertebral metastasis failing to two previous irradiations, in this particular case, have shown the feasibility and efficacy of the technique as a salvage treatment option. This approach could be used in a selected group of patient if an adequate dose is delivered to the target while observing critical tissue tolerance limits.

#### KEYWORDS

retreatment, spine, stereotactic radiation, vertebral metastases, radiosurgery

# Introduction

In recent years, the development of Stereotactic Body Radiotherapy (SBRT) for spinal metastases is emerging as a safe and effective ablative treatment for recurrent tumors. Modern prospective series and randomized trials have shown promising results on local control and pain relief of bone metastases (1, 2).

However, in the particular case of vertebral reirradiation, there have been concerns about spinal cord toxicity when treating recurrent metastases after conventional palliative radiotherapy or a first course of SBRT.

There are some reports about the safety and efficacy of SBRT in previously irradiated vertebral metastases (3–7), but to our knowledge, no report have been published for a patient treated several times.

In this report, we describe our experience with a single patient receiving a third irradiation for a T8 vertebral metastasis secondary to an invasive ductal carcinoma 15 years after the first conventional (2D) irradiation and 3 years after a first SBRT over the same lesion.

# Case presentation

We herein report the case of a women born in 1962 who was diagnosed with an invasive ductal carcinoma pT1b (0.9 cm) pN1a (2/17) cM0, grade 2, ER-positive and HER-2 positive in 1998. She underwent a right breast-conserving surgery and axillary lymph nodes dissection. After surgery, she received adjuvant treatment including chemotherapy, whole breast radiotherapy (including internal mammary chain (IMC) irradiation) and endocrine therapy by tamoxifen.

During the follow-up in 2006, a Fluoro-2-deoxy-D-glucose (FDG) PET-CT scan revealed an oligoprogression in the form of a regional submammary nodule and two bone metastases (T8 and left iliac wing). A biopsy confirmed the diagnosis of invasive ductal carcinoma grade 2, ER-positive and HER-2 positive.

Spine MRI showed a large lytic metastasis of the T8 vertebra with wedge compression (Bilsky grade 1a with epidural impingement) (Figure 1A) (8).

The patient received a conventional (2D) radiotherapy to the T7-T9 spine delivering a dose 30 Gy in 12 fractions of 2.5 Gy in April 2006, using a Siemens Primus linear accelerator system (Siemens, Concord CA, US). Patients planning images with dose distribution are shown in Figure 2A.

She started a systemic therapy with Leuprorelin acetate, Letrozole, and Ibandronate until January 2014.

In July 2014, evaluation with MRI and (FDG) PET-CT imaging revealed an osteolytic lesion of the anterior portion of the T8 vertebra body, in the previous treated field, suspect of local progression (Figure 1B).

A new biopsy of the T8 vertebra confirmed the recurrence of invasive ductal carcinoma. This was followed by a vertebral body cementoplasty on September 2014.

Spine surgery evaluation was not performed because, as shown by the radiotherapy scheme chosen in 2006, at that time the patient was considered a strictly palliative case, being managed as such outside from our institution.

A re-irradiation of the previously described T8 lesion using SBRT with a dose of 18 Gy in 3 fractions at isodose 80% was performed; the irradiation volume only included hypercaptation on PET-CT (Figure 2B). A CyberKnife robotic stereotactic radiotherapy system (Accuray, Sunnyvale, Concord CA, US) was used. This treatment was delivered using the Xsight spine tracking system, which co-relates imaging using bony anatomy for continuous imaging, repositioning, and tracking without fiducials, allowing a tracking of the target in real time. Doses

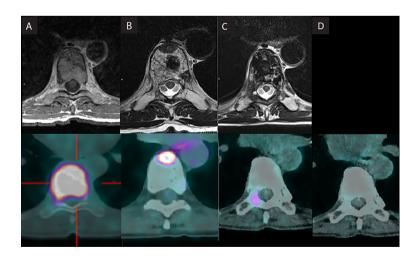

FIGURE 1

(A—C) T8 metastasis evolution after iterative irradiation. (A) 2006: First presentation: large deposit in the D8 vertebra with wedge compression (Bilsky grade 1a with epidural impingement). (B) 2014: First recurrence: osseous lysis lesion of the anterior portion of the T8 vertebra body (C). 2021: Further recurrence: right transverse pedicle of D8 vertebra (D). 2022: Recent follow-up (April 2022) showing complete response.

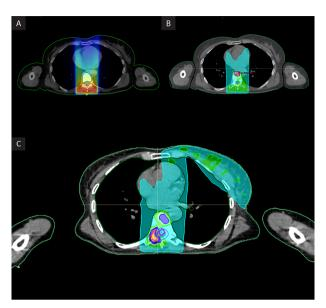

FIGURE 2
(A—C) Patient's planning image with cumulative dose distribution. (A). First course of 2D radiotherapy (30 Gy in 12 fractions) (B). First re-irradiation vertebral SBRT (18 Gy in 3 fractions) (C). Composite dose including vertebral after second SBRT (30 Gy in 5 fractions).

were calculated using Precision Treatment Planning system (Accuray, Sunnyvale, Concord CA, US).

Following SBRT, the patient resumed systemic therapy with Trastuzumab and endocrine therapy until July 2015.

From July 2015 to January 2021, evaluation with FDG PET-CT imaging revealed oligoprogressive disease with bone lesions (C1, T6 and T8 vertebra, right acetabulum, left clavicle and left iliac wing), confirmed by biopsy. These lesions were treated with several lines of systemic therapy and SBRT over all lesions (with good metabolic response) except T8.

The T8 vertebra metastasis relapsed on right transverse pedicle and was treated using radiofrequency ablation in April 2018 (with complete response) and three more times in 2021, after new recurrences, obtaining only partial responses.

In October 2021, despite iterative radiofrequency treatments follow up with (FDG) PET-CT scan showed a new local progression on the right transverse pedicle of T8 vertebra (Figure 1C).

Spine surgery team evaluated the patient, and confirmed that surgery was not an option due to the technical challenge and the important risks inherent to this procedure.

Considering the short time between local recurrences after radiofrequency ablation, and after a dosimetric evaluation considering all radiation treatments impacting T8, a new SBRT was decided.

Before the last SBRT was performed, it was explained to the patient that there was a risk of radiculitis at the D9 level, due to the impossibility of respecting the tolerance dose of this nerve root, because of the previous delivered radiation.

A dose of 30 Gy in 5 fractions at isodose 80% (maximum dose in the PTV: 37.5 Gy.) was planned for the second course of SBRT (third course of irradiation) using a CyberKnife system (Figure 2C). This scheme is based on the one used at MD Anderson Cancer Center and published by Chang et al. in 2007.

Dose limits to the critical neural tissues (CNT) was determined using Sahgal et al. re-irradiation recommendations (9), and the report of the AAPM Task Group 101 on SBRT. For the calculations considering the spinal cord we used an  $\alpha/\beta$  of 2; for the rest of OAR, an  $\alpha/\beta$  of 3. Velocity AI software (Varian Medical Systems, Inc., Palo Alto, CA, US) was used to convert the different schemes and different fractionations to the equivalent in EQD2, giving an  $\alpha/\beta$  ratio for the spinal cord of 2. We then performed a summation of all recalculated schemes in EQD2, using a rigid fusion and a ROI involving the region of the spine to be reirradiated. Then we calculated the residual safety margin (or dose limit) at the spinal cord level and other OARs, which we used to plan the treatment without exceeding the previously described constraints.

Technical characteristics of plans and dose parameters for all radiation treatments are shown in Table 1.

After calculation of a composite dose in equivalent total doses in 2-Gy fractions ( $EQD_2$ ) of all the previous described treatments (including the IMC field dose contribution) spinal cord received a maximum dose (Dmax, 0.035 cc) of 42.78 Gy.

Patient completed re-irradiation SBRT without any side effect. Following this treatment with SBRT re-irradiation, the patient resumed systemic treatment with Trastuzumab and Emtansine.

Parameters	2D-conventional radiotherapy (1rst course)*	Re-irradiation SBRT (2nd course)	Re-irradiation SBRT (3rd course)	Cumulative dose
Dose fractionation [Gy]	30 Gy in 12 fractions	18 Gy in 3 fractions	30 Gy in 5 fractions	
Technique	2D radiotherapy	SBRT	SBRT	2D + SBRT
PTV volume [cm³]	N/A	2.76	5.87	
PTV D95%	N/A	19.02 Gy	23.43 Gy	
PTV D50%	N/A	20.16 Gy	33.88 Gy	
Organs at risk (OARs) Spinal cord $D_{max} EQD_2 [Gy]$	34.7	2.89	3.94	42.78

 $Gy-Gray; cm^3-cubic \ centimetre; D_x \ cm^3-dose \ received \ by \times cm^3 \ of \ volume; D_{max}-maximum \ dose; EQD_2-equivalent \ dose \ in \ 2 \ Gy.$ 

At 8 months of follow-up after the third course of irradiation, most recent assessment with (FDG) PET-CT scan shows complete response of the T8 vertebra metastasis (Figure 1D).

No evidence of toxicity secondary to the third course of irradiation according to CTCAE v.5 scale has been observed.

## Discussion

Treating vertebral metastases in the context of a previously irradiated spinal cord is a challenging clinical dilemma. Vertebras are a complex site for SBRT due to the proximity of the spinal cord. Risk of myelopathy and potential toxicity of progressive tumors must be carefully balanced by the radiation oncologist when evaluating the feasibility of a radiotherapeutic approach.

The most common site of distant breast metastases, occurring in around 40 to 51% of metastatic patients, is bone (10). An increment in the use of new imaging technologies and (FDG) PET-CT during the follow-up might be responsible for the increased incidence in diagnosis of isolated bone metastasis.

Moreover, in a context of prolonged survival due to new systemic and focal treatments, vertebral recurrences incidence tend to increase and their management becomes more challenging.

For a second course irradiation, often with 30 Gy in 5 fractions, most retrospective studies exhibited consistent results in terms of pain relief and sustained local control (3–7).

In a cohort of 59 patients, Garg et al. conducted a study on a single re-irradiation after spinal SBRT. The 1-year radiographic local control and overall survival for all patients was 76% (4). In a retrospective study, Thibault et al. concluded that a salvage second-course vertebral SBRT is feasible and efficacious after infield failure of the first course of SBRT for spinal metastases. The median time to failure after the first course of SBRT was 11.7 months (7).

We report a first case of reirradiation of a vertebral recurrence after two previous courses of radiotherapy.

Time between the first irradiation and the second was 15 years, and 3 years between the second and third irradiation over the same lesion.

The time interval between two courses of radiation is not yet validated as a protective factor for toxicity. Therefore, the time-dependent recovery of neurological function and cumulative spinal cord dose limits remains largely hypothetical. Sahgal et al. suggests that SBRT given at least 5 months after conventional palliative radiotherapy appears to be safe, if several conditions are met (9).

At the time of last T8 progression, the patient presented a low burden volume of metastatic disease.

The recurrences were located in different parts of the T8 vertebra. Failure might be cause by insufficient extension of the radiation field beyond the visible tumor (not including pedicles and posteriors elements) or underdosed epidural space in order to limit spinal cord dose (11–13).

Dmax over the spinal cord was still not reached during two previous irradiations (conventional radiotherapy and SBRT) and distance between the targeted lesion (T8) and the spinal cord allowed us to avoid this critical organ, delivering radiation safely and respecting spinal cord constraints.

Following the previous described data, and on the basis of the published literature by Nieder et al. that described reirradiation spinal cord tolerances (14), a third course of radiation was decided.

With the support of our spinal surgery team, we have decided to accept the risk of radiculitis at the D9 level in order to avoid potential spinal cord threat due to the lack of control of this metastatic lesion. In the event of this complication, a surgical procedure would allow desensitization of this root, with only sensory consequences at the level of this dermatome for the patient.

A local complete response was achieved. After 6 months of follow-up, the patient remains without local recurrence and asymptomatic.

<sup>\*</sup>We have included the dose delivered during the IMC irradiation (Dmax 5.46 Gy, corresponding to an EQD<sub>2</sub> of 3.05 Gy).

NA, not available.

The benefits of SBRT, besides of local control, extend to the possibility of delaying the start of a new line of systemic treatment.

This case is the first case report on re-irradiating a vertebra after a conventional radiotherapy and SBRT previous courses of radiotherapy.

## Conclusion

Re-irradiation after standard irradiation and vertebral SBRT appears to be feasible with an acceptable level of toxicity, and can be considered as an efficacious salvage treatment option if delivered to a selected group of patients with an adequate dose delivered to the target while observing critical neural tissue tolerance limits.

Even if previously described retrospective series suggest the efficacy and safety of vertebral re-irradiation using SBRT, further evidence is needed before spreading the use of this technique in an extreme situation like ours.

# Data availability statement

The raw data supporting the conclusions of this article will be made available by the authors, without undue reservation.

## **Ethics statement**

Ethical review and approval was not required for the study on human participants in accordance with the local legislation and institutional requirements. The patients/participants provided their written informed consent to participate in this study. Written informed consent was obtained from the individual(s) for the publication of any potentially identifiable images or data included in this article.

## **Author contributions**

Conceptualization, RB and LS; methodology, RB and LS; validation, RK, AM, CT, MO, JB and LS; data curation, RB, CH and YH; writing—original draft preparation, RB, RK, CH, YH, and LS; writing—review and editing, RB, RK, CH, YH, AM, CT, MO, JB and LS; supervision, LS; project administration, LS. All authors contributed to the article and approved the submitted version.

## Conflict of interest

The authors declare that the research was conducted in the absence of any commercial or financial relationships that could be construed as a potential conflict of interest.

## Publisher's note

All claims expressed in this article are solely those of the authors and do not necessarily represent those of their affiliated organizations, or those of the publisher, the editors and the reviewers. Any product that may be evaluated in this article, or claim that may be made by its manufacturer, is not guaranteed or endorsed by the publisher.

## References

- 1. Tseng CL, Soliman H, Myrehaug S, Lee YK, Ruschin M, Atenafu EG, et al. Imaging-based outcomes for 24 gy in 2 daily fractions for patients with de Novo spinal metastases treated with spine stereotactic body radiation therapy (SBRT). *Int J Radiat Oncol Biol Phys* (2018) 102(3):499–507. doi: 10.1016/j.ijrobp.2018.06.047
- 2. Palma DA, Olson R, Harrow S, Gaede S, Louie AV, Haasbeek C, et al. Stereotactic ablative radiotherapy for the comprehensive treatment of oligometastatic cancers: Long-term results of the SABR-COMET phase II randomized trial. *J Clin Oncol* (2020) 38(25):2830–8. doi: 10.1200/JCO.20.00818
- 3. Chang UK, Cho WI, Kim MS, Cho CK, Lee DH, Rhee CH. Local tumor control after retreatment of spinal metastasis using stereotactic body radiotherapy; comparison with initial treatment group. *Acta Oncol* (2012) 51(5):589–95. doi: 10.3109/0284186X.2012.666637
- 4. Garg AK, Wang XS, Shiu AS, Allen P, Yang J, McAleer MF, et al. Prospective evaluation of spinal reirradiation by using stereotactic body radiation therapy: The university of Texas MD Anderson cancer center experience. *Cancer.* (2011) 117 (15):3509–16. doi: 10.1002/cncr.25918
- 5. Myrehaug S, Sahgal A, Hayashi M, Levivier M, Ma L, Martinez R, et al. Reirradiation spine stereotactic body radiation therapy for spinal metastases:

Systematic review. J Neurosurg Spine. (2017) 27(4):428–35. doi: 10.3171/2017.2.SPINE16976

- 6. Navarria P, Mancosu P, Alongi F, Pentimalli S, Tozzi A, Reggiori G, et al. Vertebral metastases reirradiation with volumetric-modulated arc radiotherapy. *Radiother Oncol* (2012) 102(3):416–20. doi: 10.1016/j.radonc.2011.11.005
- 7. Thibault I, Campbell M, Tseng CL, Atenafu EG, Letourneau D, Yu E, et al. Salvage stereotactic body radiotherapy (SBRT) following in-field failure of initial SBRT for spinal metastases. *Int J Radiat Oncol Biol Phys* (2015) 93(2):353–60. doi: 10.1016/j.ijrobp.2015.03.029
- 8. Bilsky MH, Boakye M, Collignon F, Kraus D, Boland P. Operative management of metastatic and malignant primary subaxial cervical tumors. *J Neurosurg Spine*. (2005) 2(3):256–64. doi: 10.3171/spi.2005.2.3.0256
- 9. Sahgal A, Ma L, Weinberg V, Gibbs IC, Chao S, Chang UK, et al. Reirradiation human spinal cord tolerance for stereotactic body radiotherapy. *Int J Radiat Oncol Biol Phys* (2012) 82(1):107–16. doi: 10.1016/j.ijrobp.2010.08.021
- 10. Witzel I, Oliveira-Ferrer L, Pantel K, Muller V, Wikman H. Breast cancer brain metastases: Biology and new clinical perspectives. *Breast Cancer Res* (2016) 18(1):8. doi: 10.1186/s13058-015-0665-1

- 11. Chang EL, Shiu AS, Mendel E, Mathews LA, Mahajan A, Allen PK, et al. Phase I/II study of stereotactic body radiotherapy for spinal metastasis and its pattern of failure. *J Neurosurg Spine*. (2007) 7(2):151–60. doi: 10.3171/SPI-07/08/151
- 12. Cox BW, Spratt DE, Lovelock M, Bilsky MH, Lis E, Ryu S, et al. International spine radiosurgery consortium consensus guidelines for target volume definition in spinal stereotactic radiosurgery. *Int J Radiat Oncol Biol Phys* (2012) 83(5):e597–605. doi: 10.1016/j.ijrobp.2012.03.009
- 13. Ryu S, Rock J, Rosenblum M, Kim JH. Patterns of failure after single-dose radiosurgery for spinal metastasis. J Neurosurg (2004) 101 Suppl 3:402–5. doi: 10.3171/sup.1991.75.1s.0s21
- 14. Nieder C, Grosu AL, Andratschke NH, Molls M. Proposal of human spinal cord reirradiation dose based on collection of data from 40 patients. *Int J Radiat Oncol Biol Phys* (2005) 61(3):851–5. doi: 10.1016/j.ijrobp. 2004.06.016