Epicardial Ventricular Tachycardia Ablation for Which Patients?

Laurent Roten, Frédéric Sacher, Matthew Daly, Patrizio Pascale, Yuki Komatsu, Khaled Ramoul, Daniel Scherr, Arnaud Chaumeil, Ashok Shah, Arnaud Denis, Nicolas Derval, Mélèze Hocini, Michel Haïssaguerre and Pierre Jaïs

Hôpital Cardiologique du Haut-Lévêque and the Université Victor Segalen Bordeaux II, Bordeaux, France

Abstract

With the widespread use of implantable cardioverter-defibrillators, an increasing number of patients present with ventricular tachycardia (VT). Large multicentre studies have shown that ablation of VT successfully reduces recurrent VT and this procedure is being performed by an increasing number of centres. However, for a number of reasons, many patients experience VT recurrence after ablation. One important reason for VT recurrence is the presence of an epicardial substrate involved in the VT circuit which is not affected by endocardial ablation. Epicardial access and ablation is now frequently performed either after failed endocardial VT ablation or as first-line treatment in selected patients. This review will focus on the available evidence for identifying VT of epicardial origin, and discuss in which patients an epicardial approach would be benefitial.

Keywords

Ventricular tachycardia, catheter ablation, epicardium, patient selection

Disclosure: The authors have no conflicts of interest to declare.

Received: 28 June 2012 Accepted: 22 August 2012 Citation: Arrhythmia & Electrophysiology Review, 2012;1:39-45

Correspondence: Laurent Roten, Hôpital Cardiologique du Haut-Lévêque, 33604 Bordeaux-Pessac, France. E: laurent.roten@insel.ch

With an ageing population and widespread use of implantable cardioverter-defibrillators, physicians are confronted with an increasing number of patients with symptomatic, drug-refractory ventricular tachycardia (VT). Catheter ablation is an important treatment option in the management of patients with structural heart disease and VT.¹² In many patients, VT can be successfully ablated from the endocardium of the left or right ventricle via a trans-venous, trans-septal or retrograde trans-arterial access. However, even in high-volume centres, VT ablation from the endocardium fails in over one third of patients.³⁻⁵ One important reason for this high failure rate is that VT origin may lie in the epicardium which is not affected by endocardial ablation with current techniques.¹

In 1996, Sosa first described a technique to obtain percutaneous access to the pericardial space in three patients with chagasic cardiomyopathy.⁶ Epicardial ablation has since been incorporated into VT ablation strategies by many centres⁷⁻¹⁰ with its use increasing in recent years.⁴ The addition of epicardial mapping and ablation to the VT ablation strategy in patients with failed, previous endocardial ablation, increases success rate.⁷⁻¹⁰ Epicardial access can be obtained in most patients by experienced operators. Nevertheless, epicardial mapping and ablation has its risks and the complication rate is higher than an endocardial approach.¹¹

An important question regarding epicardial VT ablation, and the topic of this review is 'in which patient should epicardial access be considered?' Timing is important as well – most operators prefer to gain epicardial access before full anticoagulation is administered. Therefore, the decision on epicardial access generally has to be made before left ventricular endocardial ablation.

Several clues can suggest whether important epicardial substrate will be present in a given patient, and these will be discussed in the following sections. Some of these clues, like the type of cardiomyopathy and 12-lead electrocardiogram (ECG) of VT, are available before a first procedure; while intra-procedural findings, like electrogram characteristics and results of endocardial mapping, may help to define the strategy of future procedures in case of failure. In some instances, epicardial access is contra-indicated or, conversely, the only available option to ablate VT; this will be discussed in the last section.

Electrocardiogram and Electrogram Characteristics Predicting Epicardial Origin of Ventricular Tachycardia

Several groups have investigated the value of the 12-lead ECG of VT or electrogram characteristics for prediction of epicardial VT origin (see *Tables 1* and *2*).

Electrocardiogram Characteristics of Ventricular Tachycardia

Berruezo et al. included patients with heart disease and VT with right bundle branch block morphology, and compared VT successfully ablated from the endocardium, with VT either successfully ablated from the epicardium or not successfully ablated from the endocardium.¹² A pseudo-delta wave \geq 34 ms, an intrinsicoid deflection time in V2 \geq 85 ms and a shortest precordial RS complex duration \geq 121 ms all suggested an epicardial origin of VT (see *Tables 1* and *2*). Later studies confirmed that these criteria are useful for distinguishing an epicardial origin for left ventricular VT, but sensitivity and specificity of the suggested cut off values were lower when applied to select areas of the left ventricle.^{13,14} Another study compared epicardial with endocardial paced beats and showed that these criteria did not apply to the right ventricle.¹⁵

ECG criteria	Abbreviation	Explanation	Cut-off
Interval criteria			
QRS duration	QRSd	Interval measured from the earliest ventricular activation to the offset of the QRS in the	No cut-off
		precordial leads.	proposed
Pseudo-delta wave	PdW	Interval measured from the earliest ventricular activation to the onset of the earliest fast	≥34 ms
		deflection in any precordial lead	
Intrinsicoid deflection time	IDT	Interval measured from the earliest ventricular activation to the peak of the R wave in lead V2	≥85 ms
Shortest RS complex	SRS	Interval measured from the earliest ventricular activation to the nadir of the first S wave	≥121 ms
		in any precordial lead	
Maximum deflection index	MDI	Interval measured from the earliest ventricular activation to the peak of the largest amplitude	≥55
		deflection in each precordial lead (taking the lead with shortest time) divided by the QRSd	
Morphology criteria (site-spe	ecific)		
Q wave in lead 1	QWL1	Q wave in lead 1 during VT	-
Q wave in inferior leads	QWIL	Q wave in inferior leads during VT	-
No Q wave in inferior leads	NQWIL	No Q wave in inferior leads during VT	-
QS in lead V2	QSV2	QS complex in lead V2 during VT	-

Table 1: Proposed Electrocardiogram Criteria and Cut-offs for Epicardial Ventricular Tachycardia Origin

Figure 1: 12-lead Electrocardiogram of a Ventricular Tachycardia Demonstrating Interval and Morphology Criteria

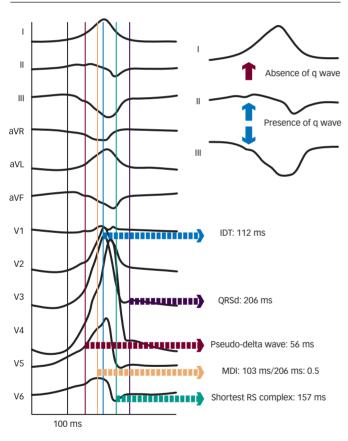

Daniels et al. reported on patients with idiopathic VT arising from the left epicardium, remote from the aortic sinus of Valsalva.⁶ Compared to the remaining patients with idiopathic VT, a maximum deflection index \geq 0.55 identified patients with VT of epicardial origin (see *Tables 1* and *2*). Bazan et al. compared ECG features of paced beats at endocardial and epicardial right ventricular sites in a mixed population with and without structural heart disease.¹⁵ They found that a stimulus arising from the anterior right ventricular epicardium presents with a Q wave or QS complex in lead I and V2, respectively, and that a stimulus arising from the inferior right

ventricular epicardium shows an initial Q wave in the inferior leads (see Table 2). In another study on 15 patients without prior myocardial infarction, the same group investigated QRS morphology during endocardial and epicardial left ventricular pace mapping and looked at QRS morphology of 19 epicardial VT.13 Site-specific morphology criteria that identified an epicardial origin were a Q wave in lead I for basal superior and apical superior sites, the absence of a Q wave in any of the inferior leads for basal superior sites, and a Q wave in inferior leads for basal inferior and apical inferior sites. Their proposed morphology criteria correctly identified epicardial origin in 84 % of VT (see Table 2). Vallès et al. tested most of the above-mentioned criteria in 14 patients with non-ischaemic cardiomyopathy, comparing endocardial and epicardial pace maps at basal superior to lateral sites in the left ventricle.¹⁴ They applied these criteria to VT mapped from the same region. Of all published criteria, the morphology criteria (presence of a Q wave in lead I and absence of Q waves in the inferior leads) were the most specific for both epicardial pace mapping and epicardial VT origin. The presence of a Q wave in lead I was also a very sensitive criterion (see Table 2). All interval criteria had modest specificity. They proposed a 4-step algorithm, including two morphology criteria and two interval criteria, with modified cut-offs. This algorithm, when applied to a validation cohort, had high specificity and sensitivity in determining epicardial versus endocardial VT origin in patients with non-ischaemic cardiomyopathy and VT from basal superior to lateral origin.14

The value of QRS duration in differentiating endocardial from epicardial origin has also been investigated in these studies. It was reported to be significantly longer in left ventricular VT of epicardial compared to endocardial origin^{12,14} and in epicardial compared to endocardial pace mapping.^{13,14} However, because of considerable overlap between groups, QRS duration was not able to differentiate epicardial from endocardial VT origin. On the other hand, QRS duration was not different in epicardial compared to endocardial idiopathic VT arising remote from the aortic sinus of Valsalva¹⁶ and in epicardial versus endocardial right ventricular pace mapping.¹⁵ The latter may be explained by the thinner right ventricular myocardium and less extensive Purkinje network in the right ventricle.

In summary, although some ECG criteria suggest an epicardial VT origin, other factors significantly influence their validity; most importantly the type of cardiomyopathy and region of VT

Table 2: Studies Investigating Electrocardiogram Criteria for Detection of Epicardial Ventricular Tachycardia Origin

Author	Patients	Region	Methods	Criteria	Criteria Performance Endo	Criteria Performance	Comments
and Year		Assessed	_	Assessed	versus Epi Pace Maps	Endo versus Epi VT	
Berruezo	CRT patients (pace	LV	Pace map	PdV; IDT;	PdV, IDT; SRS and QRSd all	QRSd epi > QRSd endo	67 % of patients
2004 ¹²	map) and patients		endo/epi; VT	SRS; QRSd	significantly longer during epi	PdW: SN 83 %; SP 95 %	had ischemic
	with VT of RBBB		endo/epi		compared to endo pace map	IDT: SN 87 %; SP 90 %	cardiomyopathy
	morphology					SRS: SN 76 %; SP 85 %	
Bazan 2006 ¹⁵	Patients undergoing endo/epi pace mapping	RV	Pace map endo/epi	QRSd; QWL1; QSV2; QWIL; PdW; IDT; SRS	QRSd, PdW, IDT and SRS not different endo vs. epi pace map Anterior RV: QWL1: SN 52 %; SP 94 % QSV2: SN 67 %; SP 61 % Inferior RV: QWIL: SN 71 %; SP 74 %	-	In RVOT and basal RV no criterion different endo vs. epi pace map; 39 % of patients had no structural heart disease
Daniels 2006 ¹⁶	Patients with idiopathic VT	LV (endo VT from RVOT as well)	VT endo/epi	QRSd; MDI	-	QRSd not different endo vs. epi VT MDI: SN 100%; SP 99 % (no prospective evaluation)	All epi VT >1 cm away from aortic sinus of Valsalva and all perivascula
Bazan 2007 ¹³	Patients undergoing endo/epi catheter mapping and ablation		Pace map endo/epi; VT epi	QRSd; PdV; IDT; SRS; QWL1; QSV2; QWIL	QRSd epi > QRSd endo PdV, IDT and SRS site specific PdW: SN 96 %; SP 29 % IDT: SN 39 %; SP 24 % SRS: SN 53 %; SP 79 % Basal superior LV: QWL1: 90 % epi and 16 % endo Apical superior LV: QWL1: 88 % epi and 26 % endo Basal inferior LV: QWIL: 81 % epi and 37 % endo Apical inferior LV: QWIL: 92 % epi and 33 % endo	PdV, IDT and SRS above cut-off in 74 %, 47 % and 53 % of epi VT, respectively Basal superior LV VT : QWL1: 9/10 VT QWIL: 0/10 VT	No patient had previous MI; 60 % o patients had NICM
Vallès 2010 ¹⁴	NICM and VT	Basal superior to lateral LV	Pace map endo/epi; VT endo/epi	QRSd; PdW; IDT; SRS; MDI; QWLI; NQWIL	QRSd epi > QRSd endo PdW: SN 73 %; SP 63 % IDT: SN 83 %; SP 70 % SRS: SN 74 %; SP 57 % MDI: SN 30 %; SP 89 % QWL1: SN 91 %; SP 96 % NQWIL: SN 99 %; SP 58 %	QRSd epi > QRSd endo PdW: SN 62 %; SP 50 % IDT: SN 69 %; SP 50 % SRS : SN 93 % ; SP 50 % MDI: SN 33 %; SP 75 % QWL1: SN 88 %; SP 88 % NQWIL: SN 94 %; SP 63 %	4-step ECG algorithm proposed for epi/endo VT origin: SN 93 % and SP 86% in a validation cohort
MI = Myocai LV = Left vei RV = Right v		Epi = 1 SN = 5 SP = 5	= Endocardial Epicardial Sensitivity Specificity = QRS duration		PdW = Pseudo-delta wave IDT = Intrinsicoid deflection time SRS = Shortest RS complex MDI = Maximum deflection index QWL1 = Q wave in lead 1	<i>QWIL = Q wave in i</i> <i>NQWIL = No Q wav</i> <i>QSV2 = QS comple;</i>	e in inferior leads

origin. These limitations have to be considered when applying the above-mentioned ECG criteria for assessment of VT origin.

Electrogram Characteristics

The first clue to an epicardial substrate is the absence of low-voltage areas or fractionated/abnormal electrograms during sinus rhythm mapping; i.e. no diseased endocardial tissue. A VT activation map that shows a pseudo-focal activation pattern with the earliest endocardial signals barely preceding QRS onset also suggests a deep sub-endocardial or epicardial substrate. Other important tools that can help determine the presence of an epicardial substrate are endocardial unipolar voltage mapping and epicardial mapping through the coronary venous system.

Two studies by the same group tested the hypothesis that endocardial unipolar voltage mapping in patients with VT might identify the extent of epicardial bipolar voltage abnormalities.^{17,18} In both studies, the

group first defined normal endocardial unipolar electrogram amplitudes in patients without structural heart disease. For the right ventricle, 95 % of endocardial unipolar signals had an amplitude >5.5 mV and defined a normal unipolar electrogram amplitude.¹⁸ For the left ventricle, the corresponding amplitude was >8.27 mV.¹⁷ Next, endocardial and epicardial bipolar voltage maps and endocardial unipolar voltage maps were generated in patients with mainly arrhythmogenic right ventricular cardiomyopathy/dysplasia (ARVC/D)¹⁸ and non-ischaemic cardiomyopathy.¹⁷

The ARVC/D patients had limited endocardial bipolar voltage abnormality, however, the area of unipolar voltage abnormality (cut-off <5.5 mV) was more extensive and correlated well with the larger area of epicardial bipolar voltage abnormality with respect to size and location.¹⁸ Importantly, in control patients with normal right ventricular endocardial unipolar voltage maps, epicardial bipolar voltage maps showed no abnormality.¹⁸

Type of Cardiomyopathy	Epicardial Substrate	Epicardial Ablation	Comments
ARVC/D	Very frequent	First line or after ineffective endocardial	Histo-pathological studies show more extensive
		ablation/arrhythmia recurrence	epicardial than endocardial scar tissue
Dilated cardiomyopathy	Frequent	After ineffective endocardial	No epicardial ablation necessary in cases with
		ablation/arrhythmia recurrence or may	bundle-brunch-reentry or focal mechanism
		be considered first line in selected patients	
Myocarditis	Probably frequent	May have a role, only scarce data	Inflammation involves mainly mid-wall and sub-epicardium
Chagasic cardiomyopathy	Very Frequent	May be attempted first line	Epicardial scar area larger than endocardial scar area
Hypertrophic	Probably frequent	May have a role, only small case series	Apical form of hypertrophic cardiomyopathy may more
cardiomyopathy			frequently have epicardial substrate
Brugada syndrome	Probably frequent	Very effective according to one single study	If frequent ventricular ectopics present endocardial
			ablation of ectopics very successful
Sarcoidosis	Probably frequent	May have a role, only small case series	Predilection of granulomas to the sub-epicardium
Ischemic cardiomyopathy	Less frequent	After ineffective endocardial	Epicardial ablation may be required more frequently in
		ablation/arrhythmia recurrence	the presence of an inferior myocardial infarction
Idiopathic VT	Rare	Mapping and ablation mostly successful	Epicardial left VT origin likely if MDI ≥0.55 and VT
		from within cardiac venous system in case	origin remote from the sinus of Valsalva
		of epicardial origin	

Table 3: Presence of Epicardial Substrate and Necessity of Epicardial Ablation According to Type of Cardiomyopathy

ARVC/D = arrhythmogenic right ventricular cardiomyopathy/dysplasia; VT = ventricular tachycardia.

In patients with non-ischaemic cardiomyopathy and normal endocardial bipolar voltage maps but epicardial bipolar voltage abnormality, confluent regions of endocardial unipolar low-voltage areas (cut-off <8.27 mV) were observed in 82 % of patients, directly corresponding with areas of epicardial bipolar low voltage (61 % overlap).¹⁷ Control patients with structurally normal hearts and no epicardial bipolar voltage abnormality had no endocardial unipolar low voltage raps can provide valuable information about the presumed extent of epicardial substrate, but so far this has only been studied in patients with ARVC/D and non-ischaemic cardiomyopathy.

The value of epicardial mapping through the coronary venous system in patients with sustained ventricular tachycardia was first described in 1998.¹⁹ Reithmann et al. reported their experience with coronary venous mapping using a micro-electrode catheter in 33 consecutive patients with structural heart disease admitted for VT ablation.²⁰ Coronary venous mapping revealed fractionated diastolic electrograms during VT in 24 % of patients. Endocardial ablation in these patients was successful in 13 % compared to 72 % of patients in whom no epicardial diastolic electrograms were mapped during VT. Epicardial ablation was successfully performed in four of seven patients with unsuccessful endocardial ablation and diastolic potentials mapped via the coronary venous system. In summary, the coronary venous system provides an easy access to the epicardium. With a micro-electrode catheter a sizeable portion of the epicardium can be mapped and provide insights into the presence of an epicardial substrate.

Epicardial Substrate According to the Type of Cardiomyopathy

The substrate responsible for VT origin varies widely among different types of cardiomyopathy. Consequently, the rate by which successful VT ablation requires epicardial mapping and ablation is highly dependent on the type of cardiomyopathy. Of all the information available prior to a first VT ablation procedure, the type of cardiomyopathy is probably the best predictor for the necessity of an epicardial approach and we will discuss this in the next section. *Table 3* summarises the available data with regard to epicardial substrate and type of cardiomyopathy.

Arrhythmogenic Right Ventricular Dysplasia

Attempts at endocardial VT ablation in patients fulfilling taskforce criteria for ARVC/D were disappointing, with high recurrence rates despite multiple procedures irrespective of acute procedural success.²¹ In a study by Verma et al., arrhythmia-free outcome was somewhat improved with a substrate-based endocardial ablation strategy, but after years half the patient experienced arrhythmia recurrence despite continuing their anti-arrhythmic drug treatment.²²

Histo-pathological studies in the hearts of ARVC/D patients showed transmural myocardial atrophy with fatty or fibro-fatty infiltration that was much more extensive on the epicardial side.²³ Accordingly, concomitant endo- and epicardial mapping in ARVC/D patients revealed a significantly larger epicardial area of electrogram abnormalities.^{24,25} Different groups have reported high rates of arrhythmia-free outcome with combined endo- and epicardial substrate ablation in ARVC/D patients.²⁴⁻²⁶ Two non-randomised, multicentre studies compared outcomes of ARVC/D patients treated with combined endo-epicardial ablation versus exclusive endocardial ablation; both found significantly higher long-term freedom from recurrent VT in the groups treated with combined ablation.^{27,28}

Because of the unique pathology of ARVC/D, epicardial scar plays a major role in VT origin; important parts of re-entry circuits may lie epicardially in this patient population.^{23,24} Therefore, if VT ablation is contemplated in ARVC/D patients, an epicardial approach may be considered during the first procedure, following ineffective endocardial ablation, or following arrhythmia recurrence after an initially successful endocardial ablation. As discussed above, the extent of the epicardial substrate in ARVC/D patients may be identified by endocardial unipolar mapping.¹⁸

Dilated Cardiomyopathy

The main mechanism of VT in patients with dilated cardiomyopathy is myocardial reentry. Bundle branch re-entry, inter-fascicular re-entry and focal automaticity are rarer mechanisms.^{29,30} While endocardial ablation of myocardial reentry has a modest success rate, it is very successful for the remaining tachycardia mechanisms.^{29,30} Scar tissue is uniformly present in cases with myocardial re-entry and mostly located next to a valve annulus.³⁰⁻³³ The scar area may be larger in the epicardium than the endocardium or limited entirely to the epicardium in some patients. Contrast-enhanced cardiac magnetic resonance imaging of patients with dilated cardiomyopathy shows mid-wall fibrosis in up to one third of cases, different to the subendocardial/transmural pattern found in ischaemic cardiomyopathy.^{34,35} The presence of mid-myocardial fibrosis has been found to be predictive of an arrhythmic event.³⁴ Intracardiac echocardiography can identify increased echogenicity in the lateral wall of the left ventricle (LV) of some patients with dilated cardiomyopathy.³⁶ This increased echogenicity was found to correspond to abnormal epicardial substrate and therefore may guide an epicardial approach. As discussed above, the extent of the epicardial substrate in patients with dilated cardiomyopathy can also be estimated with endocardial unipolar voltage mapping.¹⁷

Combined endo- and epicardial ablation in patients with dilated cardiomyopathy and VT results in high rates of arrhythmia-free outcomes.^{30,31,33} However, the patient populations in these studies are highly selected as most had failed previous endocardial VT ablation, favouring the presence of an epicardial circuit. Results, therefore, cannot be generalised to all patients with dilated cardiomyopathy and VT, although epicardial ablation should be considered in patients with failed endocardial ablation.

Myocarditis

Except for chagasic myocarditis, there are only a few case reports and one study on VT ablation in patients with myocarditis. In that study, 20 patients with active, biopsy-proven myocarditis and VT underwent endocardial VT ablation.³⁷ Epicardial ablation was performed during a second procedure in six patients because of procedural failure of endocardial ablation. Two patients (10 %) had arrhythmia recurrence during 28 months of follow-up. In patients with active myocarditis, contrast-enhanced cardiac magnetic resonance imaging showed a mid-wall and sub-epicardial distribution of inflammation, which suggests that the epicardium may be an important ablation target.^{38,39} However, VT will cease spontaneously during recovery in many patients with myocarditis, therefore the current data does not allow us to draw any conclusion about the role of epicardial ablation in this patient population. A total of five patients with chronic myocarditis referred at our institution for VT ablation required epicardial ablation. Scar area were confined to the subepicardium of the left lateral LV wall in all and inferior wall in two of them.

Chagasic Cardiomyopathy

The method of percutaneously accessing the pericardial space for epicardial VT ablation was first described in three patients with chagasic cardiomyopathy.⁶ Using combined endo- and epicardial access for VT ablation, the same group reported a high arrhythmia-free success rate.⁴⁰ It was later demonstrated that patients with chagasic cardiomyopathy and VT have a two-fold greater epi- than endocardial scar area.⁴¹ Combined epi- and endocardial substrate ablation was very successful in reducing the number of recurrent arrhythmia in this study .

Hypertrophic Cardiomyopathy

Patients with hypertrophic cardiomyopathy may have monomorphic VT. According to published case series, epicardial substrate may be present in up to 80 % of patients, and epicardial ablation can terminate VT or prevent VT recurrence in a substantial number of patients.⁴²⁻⁴⁴ In patients with apical hypertrophic cardiomyopathy epicardial ablation may be especially useful.⁴⁵

Brugada Syndrome

Triggers initiating polymorphic VT and ventricular fibrillation in Brugada syndrome patients can be ablated very successfully from the endocardium of the right ventricular outflow tract or the right ventricular Purkinje system.⁴⁶ In nine Brugada syndrome patients with recurrent ventricular fibrillation but without frequent ventricular ectopics, mapping studies found pathological substrate located over the anterior right ventricular outflow tract epicardium.⁴⁷ Extensive epicardial ablation of this substrate rendered most patients non-inducible with normalization of Brugada-type ECG patterns and very high long-term arrhythmia-free success rate.

Sarcoidosis

The first case series described results of ablation in eight patients with VT and sarcoidosis.⁴⁸ In two patients, endocardial ablation failed to abolish VT; subsequent epicardial mapping showed an extensive epicardial substrate in one patient. Of note, four out of these eight patients ultimately required heart transplantation for recurrent VT. Another case series on nine patients with cardiac sarcoidosis reported one patient who underwent successful epicardial ablation after no endocardial substrate was found.⁴⁹ Necropsy findings in patients with cardiac sarcoidosis show a predilection of granulomas to the sub-epicardium and interventricular septum.⁵⁰

Coronary Heart Disease

Large, multicentre studies on the outcome of endocardial VT ablation in patients with predominantly coronary heart disease consistently report an arrhythmia-free success rate of approximately 50 % and a significant reduction of the number of VT episodes in the remaining patients.^{35,51-53}

Due to the myocardial vascular supply, myocardial infarction causes sub-endocardial or transmural scars, a pattern that is also found on contrast-enhanced magnetic resonance imaging.³⁵ High-density electro-anatomical mapping studies in patients with ischaemic cardiomyopathy report the endocardial scar area to be significantly larger than the epicardial scar area.^{33,54} However, early surgical studies already described that VT in ischaemic cardiomyopathy may involve the sub-endocardium and is amenable to epicardial interventions.55,56 Sosa et al. were the first to show the feasibility of epicardial ablation in post-infarct patients.⁵⁷ Several studies have since reported good success rates of combined endo- and epicardial ablation in patients with ischaemic cardiomyopathy, mainly after failed endocardial VT ablation.^{7-9,33} Detailed endo- and epicardial mapping of stable VT circuits in post myocardial infarction patients revealed a putative epicardial isthmus in a minority of them.58 The prevalence of an epicardial circuit may be higher in patients with inferior or infero-lateral rather than anterior myocardial infarction.^{1,9,59} Therefore, epicardial VT ablation in patients with ischaemic cardiomyopathy should be considered after failed endocardial ablation. Because ischaemic cardiomyopathy is by far the most frequent cardiomyopathy present in patients with VT, this patient population will also be the largest in absolute numbers in whom an epicardial access is necessary for successful VT abolition.

Idiopathic Ventricular Tachycardia

Up to 14 % of outflow tract VT originate from the great cardiac vein and can be successfully ablated from within a cardiac vein or via a direct epicardial approach.^{60,61} Daniels et al. described ECG characteristics of idiopathic VT of epicardial origin, remote from the aortic sinus of Valsalva and compared them to idiopathic outflow tract VT.¹⁶ A myocardial deflection index \geq 0.55 (MDI, see *Table 1*) was 100 % sensitive and 98.7 % specific for an epicardial origin (see *Table 2*). Origin of VT was perivascular in all cases and ablation was successful in the majority, either through the coronary veins or via a direct epicardial approach. Another group described four patients with idiopathic epicardial VT originating from the crux of the heart.⁶² All patients had a MDI \geq 0.55 and ablation was successful from the coronary veins in one and via a direct epicardial approach in two. According to another study, the MDI had limited value for discriminating endocardial from epicardial VT origin in sites adjacent to the left sinus of Valsalva like the distal great cardiac vein and anterior inter-ventricular cardiac vein.⁶³ In patients with idiopathic VT a perivascular origin has to be considered and mapping and ablation from within the cardiac venous system is feasible and successful.

Other Considerations, Contraindications and Complications

In some instances, endocardial VT ablation is not possible because of left ventricular thrombus, mechanical valves in aortic and mitral positions, or severe peripheral artery disease that prohibits retrograde trans-arterial access. In such cases, epicardial ablation without simultaneous endocardial access is a possible alternative before considering surgical options.

Contraindications

In patients with prior pericarditis or cardiac surgery, pericardial adhesions that prohibit epicardial access or constrain catheter manoeuvrability can be anticipated and we prefer not to obtain percutaneous epicardial access in these patients.^{44,65} Similarly, pericardial adhesions may be present after prior epicardial ablation with subsequent pericarditis.^{64,66} Although other groups have reported that these pericardial adhesions can be dissected with the ablation catheter and a steerable sheath, we are very cautious about this as it may have devastating consequences.^{65,66} If epicardial access cannot be obtained or in case of adhesions, a direct surgical epicardial approach creating a sub-xiphoid pericardial window with surgical dissection of pericardial adhesions is our preferred alternative.⁶⁷ Pericardial agenesis is a very rare disease precluding

epicardial access. This diagnosis may be suspected from the ECG which shows right axis deviation and clockwise rotation of the QRS complexes in the precordial leads as well as from the chest x-ray which may demonstrate levo-position of the heart and elongation of the left heart border. Finally, the coagulation status and the presence of antithrombotic or anticoagulant drugs should be considered before attempting epicardial access. In the presence of systemic anticoagulation pericardial puncture should be postponed if possible.

Complications

Pericardial bleeding is the most frequent complication of pericardial puncture and can be present to some degree in up to 30 % of patients.^{1,11} Hepatic or intraabdominal bleeding may also occur after accidental puncture of the liver or a subdiaphragmatic vessel.⁶⁸ Injury to the coronary arteries or the phrenic nerve by nearby ablation are other well recognised complications of epicardial ablation.^{11,68} It is important to remember that air in the pericardial space can increase the defibrillation threshold and should be evacuated before attempting defibrillation.⁶⁹ Pericardial ablation and may manifest as major pericardial inflammatory reaction in some patients.^{11,68}

Summary

Several clues may suggest the presence of epicardial substrate involved in a VT circuit and help with the decision to gain pericardial access. The most important factor is the type of cardiomyopathy. An epicardial substrate is frequently present in cases with ARVC/D or dilated cardiomyopathy. Electrocardiogram characteristics may have a role, but it is important to recognise their limitations. Both interval and morphology ECG criteria have been assessed for selected patient populations and morphology criteria also are site-specific. Electrogram characteristics and endocardial maps can provide additional evidence for the presence of epicardial substrate and should also be considered. Finally, pericardial adhesions may be present in patients with prior cardiac surgery or pericarditis and prohibit percutaneous pericardial access.

- Aliot EM, Stevenson WG, Almendral-Garrote JM, et al. EHRA/HRS Expert consensus on catheter ablation of ventricular arrhythmias: developed in a partnership with the European Heart Rhythm Association (EHRA), a registered Branch of the European Society of Cardiology (ESC), and the Heart Rhythm Society (HRS); in collaboration with the American College of Cardiology (ACC) and the American Heart Association (AHA). *Heart Rhythm* 2009;6:886–933.
- Mallidi J, Nadkarni GN, Berger RD, et al. Meta-analysis of catheter ablation as an adjunct to medical therapy for treatment of ventricular tachycardia in patients with structural heart disease. *Heart Rhythm* 2011;8:503–10.
- Calkins H, Epstein A, Packer D, et al. Catheter ablation of ventricular tachycardia in patients with structural heart disease using cooled radiofrequency energy: results of a prospective multicenter study: Cooled RF multi center investigators group. J Am Coll Cardiol 2000;35:1905–14.
- Sacher F, Tedrow UB, Field ME, et al. Ventricular tachycardia ablation: evolution of patients and procedures over 8 years. *Circ Arthythy Electrophysiol* 2009;1:152–61.
- over 8 years. Circ Arrhythm Electrophysiol 2008;1:153–61.
 Stevenson WG, Wilber DJ, Natale A, et al. Irrigated radiofrequency catheter ablation guided by electroanatomic mapping for recurrent ventricular tachycardia after myocardial infarction: the multicenter thermocool ventricular tachycardia ablation trial. Circulation 2008;118:2723–82
- Sosa E, Scanavacca M, d'Avila A, et al. A new technique to perform epicardial mapping in the electrophysiology laboratory. J Cardiovasc Electrophysiol 1996;7:531–6.
- Brugada J, Berruezo A, Cuesta A, et al. Nonsurgical transthoracic epicardial radiofrequency ablation: an alternative in incessant ventricular tachycardia. J Am Coll Cardiol 2003;41:2036–43.
- Della Bella P, Brugada J, Zeppenfeld K, et al. Epicardial ablation for ventricular tachycardia: a European multicenter study. Circ Arrhythm Electrophysiol 2011;4:653–9.

- Schmidt B, Chun KR, Baensch D, et al. Catheter ablation for ventricular tachycardia after failed endocardial ablation: epicardial substrate or inappropriate endocardial ablation? *Heatt Rhythm* 2010.7:1746–52.
- Schweikert RA, Saliba WI, Tomassoni G, et al. Percutaneous pericardial instrumentation for endo-epicardial mapping of previously failed ablations. *Circulation* 2003;**108**:1329–35.
- Sacher F, Roberts-Thomson K, Maury P, et al. Epicardial ventricular tachycardia ablation a multicenter safety study. J Am Coll Cardiol 2010;55:2366–72.
- Berruezo A, Mont L, Nava S, et al. Electrocardiographic recognition of the epicardial origin of ventricular tachycardias. *Circulation* 2004;**100**:1840–7
- tachycardias. *Circulation* 2004; **109**:1842–7.
 13. Bazan V, Gerstenfeld EP, Garcia FC, et al. Site-specific twelve-lead ECG features to identify an epicardial origin for left ventricular tachycardia in the absence of myocardial infarction. *Heart Rhythm* 2007;**4**:1403–10.
- Valles E, Bazan V, Marchlinski FE. ECG criteria to identify epicardial ventricular tachycardia in nonischemic cardiomyopathy. *Circ Arrhythm Electrophysiol* 2010;**3**:63–71.
 Bazan V, Bala R, Garcia FC, et al. Twelve-lead ECG features
- Bazan V, Bala R, Garcia FC, et al. Twelve-lead ECG features to identify ventricular tachycardia arising from the epicardial right ventricle. *Heart Rhythm* 2006;3:1132–9.
- Daniels DV, Lu YY, Morton JB, et al. Idiopathic epicardial left ventricular tachycardia originating remote from the sinus of Valsalva: electrophysiological characteristics, catheter ablation, and identification from the 12-lead electrocardiogram. *Circulation* 2006;**113**:1659–66.
- Hutchinson MD, Gerstenfeld EP, Desjardins B, et al. Endocardial unipolar voltage mapping to detect epicardial ventricular tachycardia substrate in patients with nonischemic left ventricular cardiomyopathy. *Circ Arrhythm Electrophysiol* 2011;4:49–55.
- 18. Polin GM, Haqqani H, Tzou W, et al. Endocardial unipolar voltage mapping to identify epicardial substrate in

arrhythmogenic right ventricular cardiomyopathy/dysplasia. Heart Rhythm 2011;**8**:76–83.

- de Paola AA, Melo WD, Tavora MZ, et al. Angiographic and electrophysiological substrates for ventricular tachycardia mapping through the coronary veins. *Heart* 1998;**79**:59–63.
- Reithmann C, Fiek M, Hahnefeld A, et al. Recording of low-amplitude diastolic electrograms through the coronary veins: a guide for epicardial ventricular tachycardia ablation. *Europace* 2012 Jun;14(6):865–71.
- Dalal D, Jain R, Tandri H, et al. Long-term efficacy of catheter ablation of ventricular tachycardia in patients with arrhythmogenic right ventricular dysplasia/cardiomyopathy. J Am Coll Cardiol 2007;50:432–40.
- Verma A, Kilicaslan F, Schweikert RA, et al. Short- and longterm success of substrate-based mapping and ablation of ventricular tachycardia in arrhythmogenic right ventricular dysplasia. *Circulation* 2005;**111**:3209–16.
- Basso C, Thiene G, Corrado D, et al. Arrhythmogenic right ventricular cardiomyopathy: Dysplasia, dystrophy, or muscardiaica Circulation 4000 (2010)
- myocarditis? Circulation 1996;94:983–91.
 24. Berruezo A, Fernandez-Armenta J, Mont L, et al. Combined endocardial and epicardial catheter ablation in arrhythmogenic right ventricular dysplasia incorporating scar dechanneling technique. Circ Arrhythm Electrophysiol 2012;5:111–21.
- Garcia FC, Bazan V, Zado ES, et al. Epicardial substrate and outcome with epicardial ablation of ventricular tachycardia in arrhythmogenic right ventricular cardiomyopathy/dysplasia. *Circulation* 2009;**120**:366–75.
- Pokushalov E, Romanov A, Turov A, et al. Percutaneous epicardial ablation of ventricular tachycardia after failure of endocardial approach in the pediatric population with arrhythmogenic right ventricular dysplasia. *Heart Rhythm* 2010;7:1406–10.
- 27. Bai R, Di Biase L, Shivkumar K, et al. Ablation of ventricular

arrhythmias in arrhythmogenic right ventricular dysplasia/cardiomyopathy: arrhythmia-free survival after endo-epicardial substrate based mapping and ablation. *Circ Arrhythm Electrophysiol* 2011;**4**:478–85.

- Philips B, Madhavan S, James C, et al. Outcomes of catheter ablation of ventricular tachycardia in arrhythmogenic right ventricular dysplasia/cardiomyopathy (ARVD/C). *Circ Arrhythm Electrophysiol* 2012;5:499-505
- Delacretaz E, Stevenson WG, Ellison KE, et al. Mapping and radiofrequency catheter ablation of the three types of sustained monomorphic ventricular tachycardia in nonischemic heart disease. J Cardiovasc Electrophysiol 2000;11:11–7.
- Soejima K, Stevenson WG, Sapp JL, et al. Endocardial and epicardial radiofrequency ablation of ventricular tachycardia associated with dilated cardiomyopathy: the importance of low-voltage scars. J Am Coll Cardiol 2004;43:1834–42.
- Cano O, Hutchinson M, Lin D, et al. Electroanatomic substrate and ablation outcome for suspected epicardial ventricular tachycardia in left ventricular nonischemic cardiomyopathy. J Am Coll Cardiol 2009;54:799–808.
- Hsia HH, Callans DJ, Marchlinski FE. Characterization of endocardial electrophysiological substrate in patients with nonischemic cardiomyopathy and monomorphic ventricular tachycardia. *Circulation* 2003;**108**:704–10.
- Nakahara S, Tung R, Ramirez RJ, et al. Characterization of the arrhythmogenic substrate in ischemic and nonischemic cardiomyopathy implications for catheter ablation of hemodynamically unstable ventricular tachycardia. J Am Coll Cardiol 2010;55:2355–65.
- Assomull RG, Prasad SK, Lyne J, et al. Cardiovascular magnetic resonance, fibrosis, and prognosis in dilated cardiomyopathy. J Am Coll Cardiol 2006;48:1977–85.
- McCrohon JA, Moon JC, Prasad SK, et al. Differentiation of heart failure related to dilated cardiomyopathy and coronary artery disease using gadolinium-enhanced cardiovascular magnetic resonance. *Circulation* 2003;108:54–9.
- Bala R, Ren JF, Hutchinson MD, et al. Assessing epicardial substrate using intracardiac echocardiography during VT ablation. *Circ Arrhythm Electrophysiol* 2011;4:667–73.
- Dello Russo A, Casella M, Pieroni M, et al. Drug-refractory ventricular tachycardias following myocarditis: Endocardial and epicardial radiofrequency catheter ablation. *Circ Arrhythm Electrophysiol* 2012;5:492-8.
- De Cobelli F, Pieroni M, Esposito A, et al. Delayed gadolinium-enhanced cardiac magnetic resonance in patients with chronic myocarditis presenting with heart failure or recurrent arrhythmias. J Am Coll Cardiol 2006;47:1649–54.
- Goitein O, Matetzky S, Beinart R, et al. Acute myocarditis: noninvasive evaluation with cardiac MRI and transthoracic echocardiography. *AIR Am J Roentgenol* 2009;**192**:254–8.
 Sosa E, Scanavacca M, D'Avila A, et al. Endocardial and
- Sosa E, Scanavacca M, D'Avila A, et al. Endocardial and epicardial ablation guided by nonsurgical transthoracic epicardial mapping to treat recurrent ventricular tachycardia. J Cardiovasc Electrophysiol 1998;9:229–39.
- Henz BD, do Nascimento TA, Dietrich Cde O, et al. Simultaneous epicardial and endocardial substrate mapping and radiofrequency catheter ablation as first-line treatment

for ventricular tachycardia and frequent ICD shocks in chronic chagasic cardiomyopathy. J Interv Card Electrophysio. 2009;**26**:195–205.

- Dukkipati SR, d'Avila A, Soejima K, et al. Long-term outcomes of combined epicardial and endocardial ablation of monomorphic ventricular tachycardia related to hypertrophic cardiomyopathy. *Circ Arrhythm Electrophysiol* 2011;4:185–94.
- Santangeli P, Di Biase L, Lakkireddy D, et al. Radiofrequency catheter ablation of ventricular arrhythmias in patients with hypertrophic cardiomyopathy: safety and feasibility. *Heatt Rhythm* 2010;7:1036–42.
- 44. Ueda A, Fukamizu S, Soejima K, et al. Clinical and electrophysiological characteristics in patients with sustained monomorphic reentrant ventricular tachycardia associated with dilated-phase hypertrophic cardiomyopathy. *Europace* 2012;14(5):734-40.
- Inada K, Seiler J, Roberts-Thomson KC, et al. Substrate characterization and catheter ablation for monomorphic ventricular tachycardia in patients with apical hypertrophic cardiomyopathy. J Cardiovasc Electrophysiol 2011;22:41–8.
- Haissaguerre M, Extramiana F, Hocini M, et al. Mapping and ablation of ventricular fibrillation associated with long-QT and Brugada syndromes. *Circulation* 2003;**108**:925–8.
- and Brugada syndromes. *Circulation* 2003;108:925–8.
 47. Nademanee K, Veerakul G, Chandanamattha P, et al. Prevention of ventricular fibrillation episodes in Brugada syndrome by catheter ablation over the anterior right ventricular outflow tract epicardium. *Circulation* 2011;123:1270–9.
- Koplan BA, Soejima K, Baughman K, et al. Refractory ventricular tachycardia secondary to cardiac sarcoid: electrophysiologic characteristics, mapping, and ablation, *Heatt Rhythm* 2006;3:924–9.
- Jefic D, Joel B, Good E, et al. Role of radiofrequency catheter ablation of ventricular tachycardia in cardiac sarcoidosis: report from a multicenter registry. *Heart Rhythm* 2009;6:189–95.
- Tavora F, Cresswell N, Li L, et al. Comparison of necropsy findings in patients with sarcoidosis dying suddenly from cardiac sarcoidosis versus dying suddenly from other causes. Am J Cardiol 2009;104:571–7.
- Kuck KH, Schaumann A, Eckardt L, et al. Catheter ablation of stable ventricular tachycardia before defibrillator implantation in patients with coronary heart disease (VTACH): a multicentre randomised controlled trial. *Lancet* 2010;**375**:31–40.
- Reddy VY, Reynolds MR, Neuzil P, et al. Prophylactic catheter ablation for the prevention of defibrillator therapy. N Engl J Med 2007;357:2657–65.
- Tanner H, Hindricks G, Volkmer M, et al. Catheter ablation of recurrent scar-related ventricular tachycardia using electroanatomical mapping and irrigated ablation technology: results of the prospective multicenter Euro-VT-study. J Cardiovasc Electrophysiol 2010;21:47–53.
- Cesario DA, Vaseghi M, Boyle NG, et al. Value of highdensity endocardial and epicardial mapping for catheter ablation of hemodynamically unstable ventricular tachycardia. *Heart Rhythm* 2006;**3**:1–10.
- 55. Kaltenbrunner W, Cardinal R, Dubuc M, et al. Epicardial and

endocardial mapping of ventricular tachycardia in patients with myocardial infarction. Is the origin of the tachycardia always subendocardially localized? *Circulation* 1991;**84**:1058–71.

- Littmann L, Svenson RH, Gallagher JJ, et al. Functional role of the epicardium in postinfarction ventricular tachycardia. Observations derived from computerized epicardial activation mapping, entrainment, and epicardial laser photoablation. *Circulation* 1991;83:1577–91
- photoablation. *Circulation* 1991;83:1577–91.
 Sosa E, Scanavacca M, d'Avila A, et al. Nonsurgical transthoracic epicardial catheter ablation to treat recurrent ventricular tachycardia occurring late after myocardial infarction. *J Am Coll Cardiol* 2000;35:1442–9.
- Verma A, Marrouche NF, Schweikert RA, et al. Relationship between successful ablation sites and the scar border zone defined by substrate mapping for ventricular tachycardia post-myocardial infarction. J Cardiovasc Electrophysiol 2005;16:465–71.
- Santangeli P, Di Biase L, Burkhardt JD, et al. Lesion recovery, epicardial substrate, or new circuit? Exploring the dark side of recurrent ventricular tachycardia after endocardial ablation. *Heart Rhythm* 2011;8:1523–4.
- Baman TS, Ilg KJ, Gupta SK, et al. Mapping and ablation of epicardial idiopathic ventricular arrhythmias from within the coronary venous system. *Circ Arrhythm Electrophysiol* 2010;3:274–9.
- Obel OA, d'Avila A, Neuzil P, et al. Ablation of left ventricular epicardial outflow tract tachycardia from the distal great cardiac vein. J Am Coll Cardiol 2006;48:1813–7.
- Doppalapudi H, Yamada T, Ramaswamy K, et al. Idiopathic focal epicardial ventricular tachycardia originating from the crux of the heart. *Heart Rhythm* 2009;6:44–50.
- crux of the heart. *Heart Rhythm* 2009;6:44–50.
 Yamada T, McElderry HT, Okada T, et al. Idiopathic left ventricular arrhythmias originating adjacent to the left aortic sinus of valsalva: electrophysiological rationale for the surface electrocardiogram. *J Cardiovasc Electrophysiol* 2010;21:170–6.
- Roberts-Thomson KC, Seiler J, Steven D, et al. Percutaneous access of the epicardial space for mapping ventricular and supraventricular arrhythmias in patients with and without prior cardiac surgery. J Cardiovasc Electrophysiol 2010;21:406–11.
- Sosa E, Scanavacca M, D'Avila A, et al. Nonsurgical transthoracic epicardial approach in patients with ventricular tachycardia and previous cardiac surgery. *J Interv Card Electrophysiol* 2004;10:281-8.
- 56. Tschabrunn CM, Haqqani HM, Zado ES, et al. Repeat percutaneous epicardial mapping and ablation of ventricular tachycardia: safety and outcome. J Cardiovasc Electrophysiol 2012; 23(7):744-9
- Electrophysiol 2012; 23(7):744-9
 67. Soejima K, Couper G, Cooper JM, et al. Subxiphoid surgical approach for epicardial catheter-based mapping and ablation in patients with prior cardiac surgery or difficult pericardial access. *Circulation* 2004;110:1197–201.
 68. Sosa E, Scanavacca M. Epicardial mapping and ablation
- Sosa E, Scanavacca M. Epicardial mapping and ablation techniques to control ventricular tachycardia. J Cardiovasc Electrophysiol 2005;16:449–52.
- Yamada T, McElderry HT, Platonov M, et al. Aspirated air in the pericardial space during epicardial catheterization may elevate the defibrillation threshold. Int J Cardiol 2009;135:e34–5.