## Serveur Académique Lausannois SERVAL serval.unil.ch

## Publisher's version PDF

## **Faculty of Biology and Medicine Publication**

Title: Images in clinical medicine. Spontaneous duodenal hematoma

during oral anticoagulation.

Authors: Hösli P, Schapira M

Journal: The New England journal of medicine

**Year**: 2000 Aug 17

Volume: 343

Issue: 7

**Pages**: 474

**DOI:** 10.1056/NEJM200008173430705

"From [Publication Title, Author(s), Title of Article, Volume No., Page No. Copyright © (notice year) Massachusetts Medical Society. Reprinted with permission.







## Images in Clinical Medicine

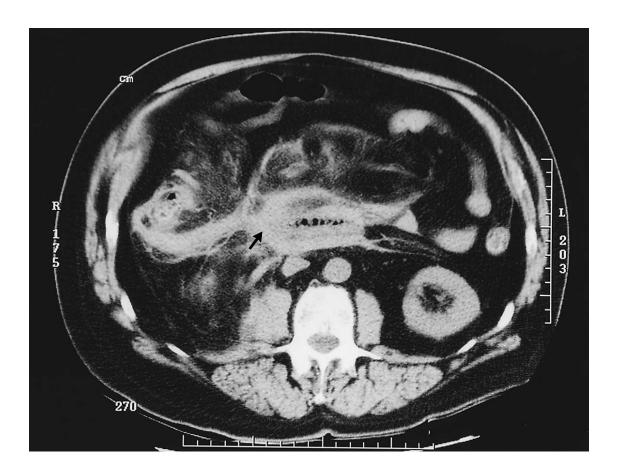

Spontaneous Duodenal Hematoma during Oral Anticoagulation

A 62-year-old man presented with abdominal pain and nausea. On examination, his abdomen was distended and diffusely tender. He had been receiving oral anticoagulants for more than two years after an extensive inferoposterolateral myocardial infarction complicated by persistent cardiac dysfunction. On admission, the international normalized ratio was more than 8. A computed tomographic scan of the abdomen showed thickening of the duodenal wall (arrow), corresponding to the presence of an intramural hematoma. The hematoma extended to the right in the retroperitoneal space surrounding the ascending colon. Anticoagulant therapy was discontinued, and its actions were reversed by the transfusion of 4000 U of vitamin K-dependent coagulation factors (factor IX complex, Swiss Red Cross). The patient's condition improved rapidly.

PIERRE HÖSLI, M.D.
MARC SCHAPIRA, M.D.
Centre Hospitalier Universitaire Vaudois
CH-1011 Lausanne, Switzerland

©2000, Massachusetts Medical Society.