



OPEN ACCESS

CASE REPORT

Contained rupture of a mycotic infrarenal aortic aneurysm infected with *Campylobacter fetus*

Maria Dimitrief,¹ Floryn Cherbanyk,¹ Sébastien Déglise,² Edgardo Pezzetta¹

¹Department of General Surgery, Hôpital Riviera-Chablais, Montreux, VD, Switzerland

²Department of Vascular Surgery, Centre Hospitalier Universitaire Vaudois, Lausanne, VD, Switzerland

Correspondence to

Dr Floryn Cherbanyk, floryn.cherban@yahoo.fr

Accepted 27 September 2016

SUMMARY

Mycotic abdominal aortic aneurysms (MAAAs) are rare entities accounting for 0.65–2% of aortic aneurysms. *Campylobacter fetus* has a tropism for vascular tissue and is a rare cause of mycotic aneurysm. We present a 73-year-old male patient with contained rupture of a MAAA caused by *C. fetus*, successfully treated with endovascular aortic repair (EVAR) and antibiotics, which is not previously described for this aetiology. Although open surgery is the gold standard, EVAR is nowadays feasible and potentially represents a durable option, especially in frail patients.

BACKGROUND

The natural history of a mycotic abdominal aortic aneurysm (MAAA) is that of a rapid progression to rupture and usually death.^{1 2} *Campylobacter fetus* is an actual infective agent for MAAA, especially in elderly or debilitated patients.^{3 4} We report here the first case efficiently treated by endovascular aortic repair (EVAR) and antibiotic therapy. In frail patients, EVAR could be a suitable alternative, allowing immediate less invasive treatment. Even if it is generally considered a bridge therapy, it could also sometimes represent a more durable treatment option with total remission of the infection.

CASE PRESENTATION

A 73-year-old male patient presented to our emergency department after 4 days of fever, chills and pain in the lower abdomen irradiating to the back. He also reported having diarrhoea for 3 days. Medical history was relevant for ischaemic and hypertensive heart disease. Seven days previously he had a coronarography. He had a temperature of 37.8°C, normal blood pressure and heart rate and abdominal pain without signs of peritonitis. No pulsatile abdominal mass was palpable.

INVESTIGATIONS

Blood tests showed an elevated white cell count of 15.5 G/L (normal value: 4–10 G/L), an elevated C reactive protein of 315 mg/L (normal value <5 mg/L) and a haemoglobin value of 105 g/L (normal value: 120–180 g/L). An abdominal CT scan showed a partially thrombosed infrarenal atherosclerotic aortic aneurysm of 38 mm with periaortitis (figure 1). A CT scan performed the next day because of worsening abdominal pain showed a contained rupture (figure 2A, B). Blood cultures were positive for *C. fetus*.

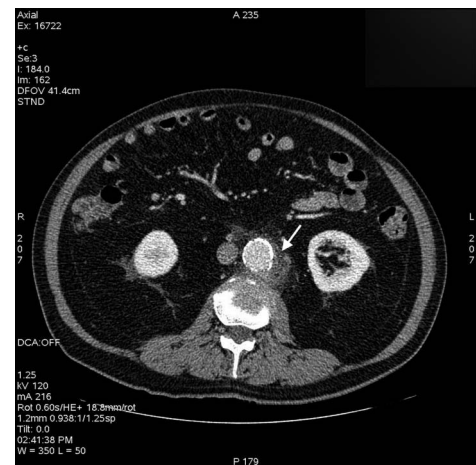

Figure 1 Abdominal CT scan showing an infrarenal atherosclerotic aortic aneurysm of 38 mm with periaortitis.

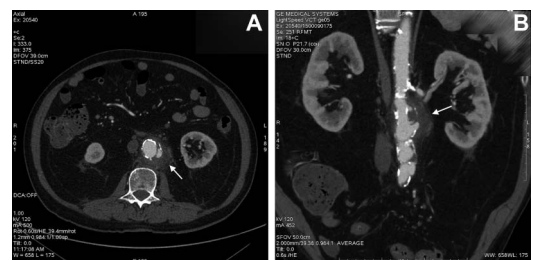

Figure 2 (A and B) CT scan performed the second day because of acute abdominal pain showing signs of contained rupture.

DIFFERENTIAL DIAGNOSIS

Contained rupture of a MAAA following infectious aortitis was the main diagnostic hypothesis. The hypothesis of a postcoronarography aneurysmal infection was invalidated by the blood cultures showing *C. fetus*, no cutaneous germs and by the absence of previous aneurysmal disease.

TREATMENT

Intravenous empiric antibiotic treatment with amoxicillin–clavulanate was initiated immediately after the first abdominal CT scan, and the patient was admitted to the intensive care unit. He was operated 24 hours later after clinical deterioration and a CT scan showing a contained rupture of the aneurysm. He was considered unfit for open surgery because of severe ischaemic heart disease. A ‘bridge therapy’ with EVAR was therefore planned. He underwent a percutaneous endovascular aneurysmal



CrossMark

To cite: Dimitrief M, Cherbanyk F, Déglise S, et al. *BMJ Case Rep* Published online: [please include Day Month Year] doi:10.1136/bcr-2016-215582

Table 1 A summary of mycotic abdominal aneurysms caused by *Campylobacter fetus*

Author	Year	Antibiotic therapy	Operation	Outcome
Dolev <i>et al</i> ⁶	1971	–	Replaced-Dacron graft	Died few hours after operation
File <i>et al</i> ⁷	1979	–	–	Died before operation
Taylor <i>et al</i> ⁸	1979	–	–	Died before operation
Anolik <i>et al</i> ⁹	1983	Long term	Aneurysm excision, AXBF	Alive, 45 months
Marty <i>et al</i> ¹⁰	1983	7 months	Replaced-Dacron graft	Alive, 2 years
Blabey <i>et al</i> ¹¹	1983	7 weeks	Aneurysm excision, AXBF	Alive, 18 months
Righter Woods ¹²	1985	1 week	Replaced-Dacron graft	Alive, 3 years
Perry ¹³	1985	8 weeks	Replaced-Dacron graft	Alive, 6 months
Rutherford <i>et al</i> ¹⁴	1989	5 months	Dacron graft	Alive, 2 years
Jacobs <i>et al</i> ¹⁵	1989	–	Aneurysm excision, AXBF	Died after 7 days
Kato <i>et al</i> ¹⁶	1990	2 weeks	Aneurysm excision, AXBF	Alive, 36 months
Allerberger <i>et al</i> ¹⁷	1991	–	–	Died, before operation
Grollier <i>et al</i> ¹⁸	1993	–	Replaced-Dacron graft	ND
Mii <i>et al</i> ¹⁹	1998	3 months	Replaced-Dacron graft	Alive, 1 year
Tran <i>et al</i> ²⁰	2007	Life long	Replaced-Polyester graft	Alive, 9 months
Coehennec <i>et al</i> ²¹	2008	Long term	Replaced-Dacron graft	Alive, 6 months
Coehennec <i>et al</i> ²¹	2008	Long term	Dacron graft	Alive, 5 months
Coehennec <i>et al</i> ²¹	2008	Long term	EVAR	Died, after 2 weeks
Coehennec <i>et al</i> ²¹	2008	Long term	Replaced-Allograft	Alive, 18 months
Brossier <i>et al</i> ²²	2010	–	Replaced-Dacron graft	Alive, 34 months
Brossier <i>et al</i> ²²	2010	–	Replaced- Silver graft	Alive, 28 months
Brossier <i>et al</i> ²²	–	–	Replaced-Dacron graft	Alive, 5 months
Brossier <i>et al</i> ²²	2010	–	EVAR	Died, after 15 days
Brossier <i>et al</i> ²²	2010	–	Replaced-Allograft	Alive, 38 months
Maeda <i>et al</i> ¹	2011	–	Replaced-Polyester graft	Alive
Maeda <i>et al</i> ¹	2011	–	Replaced-Polyester graft	Alive
Noda <i>et al</i> ²³	2011	More than 4 weeks	Replaced-Dacron graft	Alive, 1 year
Hagiya <i>et al</i> ²⁴	2013	Long term	Replaced-Polyester J graft	Alive, 1 year
Present case	2015	6 weeks	EVAR (Endurant II stent graft)	Alive, 1 year

AXBF, axillobifemoral bypass operation; EVAR, endovascular aortic repair.

exclusion with endograft (Endurant II ETLW 16×16 C 93 and ETLW 16×16 C 82) under local anaesthesia. After blood cultures were found to be positive for *C. fetus*, the initial antibiotic therapy was replaced by an intravenous treatment with imipenem–cilastatin for 3 weeks followed by oral ciprofloxacin for 3 weeks.

OUTCOME AND FOLLOW-UP

Our patient had a favourable postoperative outcome. An abdominal CT scan on postoperative day 3 showed exclusion of the aneurysm by the endoprosthesis. A small type II endoleak required no specific treatment. The patient was discharged 9 days after surgery and followed up regularly. At 12 months, the clinical evolution was favourable. The clinical examination and CT scan showed no endoleak or signs of infection, so it was decided not to convert to open surgery.

DISCUSSION

The entity of mycotic aneurysm was first described by William Osler in 1885.² The term is, however, misleading since the majority of mycotic aneurysms are due to bacterial infection and are not fungal in nature. Since the classical triad of fever, abdominal pain and pulsatile abdominal mass is not always present, the diagnosis of a mycotic aneurysm can be very challenging and requires a high degree of suspicion.^{3–4} The most commonly cultured organisms include *Staphylococcus* (30%), *Streptococcus* (10%) and *Salmonella* (10%).^{1–4} Other

microorganisms such as *Brucella* can be responsible for aortitis.⁵ *C. fetus* is a very rare cause of mycotic aneurysm especially in the elderly with other underlying pathologies.³ In our case, the patient was an elderly ex-smoker with ischaemic heart disease and a recent history of gastroenteritis. He was not known for having an abdominal aortic aneurysm. During hospitalisation, he had no gastrointestinal symptoms and stool cultures that could have shown that he was an asymptomatic germ carrier were unfortunately not performed. The fact that the blood cultures were positive for *C. fetus* indicates that the patient had in all probability first suffered from bacteraemia with *C. fetus*, which led to an aortitis that itself degenerated into a mycotic aneurysm. Regarding the treatment of MAAA, antibiotic therapy is essential but is inadequate if given alone.^{3–6–9} The appropriate dose, duration and regimen of antibiotic therapy have not yet been established. Some authors report that a period of 4–8 weeks of antibiotic treatment is sufficient, whereas others insist on lifelong antibiotic therapy.^{1–3} There is no widely accepted consensus on this point, and the indications must therefore be determined case by case. Surgical intervention for MAAA remains challenging. Extra-anatomic bypass has been replaced⁹ by in situ graft replacement surgery as the gold standard treatment.^{4–10} EVAR has been introduced as an alternative allowing minimally invasive intervention with prompt aneurysmal exclusion and immediate control of bleeding. It is particularly useful in the case of severely ill or elderly patients. Until recently, EVAR was considered to be a temporary treatment

prior to definitive open repair and was therefore called a 'bridge to open surgery'.² However, a recent study comparing the results of EVAR with those of conventional surgery for treatment of MAAA showed that EVAR appears to be equivalent to surgery.⁴ Additionally, the European multicentre collaboration trial, the largest ever on mycotic aortic aneurysm, studied the durability of EVAR by assessing late infection-related complications and long-term survival. The study concludes that EVAR can be a durable treatment option for most patients. Open repair shows short-term mortality rates of 20–40% and significant short-term and long-term morbidities related to the operation with a 5-year survival of 35%.² According to the same study, EVAR has a good short-term outcome with 91% survival at 30 days and 55% at 5 years. However, the implantation of prosthetic material in an infected site remains a major problem. The study shows 19% of fatal infection-related complications, mostly occurring during the first postoperative year for EVAR, versus only 7–10% for open surgery. Non-Salmonella-positive blood cultures seem to be the main factor associated with serious late infectious complications.² Long-term antibiotic treatment and strict follow-up are required in order to minimise late infections that are often fatal. Our patient was successfully treated with EVAR and 6 weeks of antibiotics. At 1 year, he showed no signs of infectious complications. To the best of our knowledge, this is the 29th case of MAAA infected with *C. fetus* to be reported in the English literature and the first case to be successfully treated with EVAR (table 1).^{1 6–24}

Learning points

- ▶ Mycotic aneurysms are rare, regardless of aetiology, and should be suspected when symptoms and patient characteristics make it an actual differential diagnosis. In such circumstances, a CT scan and blood cultures are mandatory.
- ▶ Ideal duration of antibiotic treatment has not yet been established. In our case, 6 weeks seem to have been sufficient; however, follow-up is probably too short for final conclusions.
- ▶ This case supports the use of EVAR in patients with mycotic aneurysms with *Campylobacter fetus*, even though earlier attempts of EVAR in similar cases failed.

Acknowledgements Dr Dominique Hennion is a radiologist in the Department of Radiology of Hôpital Cantonal de Fribourg for the CT reconstructions.

Contributors MD and FC were responsible for database search and writing of the article. SD performed the surgery. SD and EP were responsible for correction of the article and supervision.

Competing interests None declared.

Patient consent Obtained.

Provenance and peer review Not commissioned; externally peer reviewed.

Open Access This is an Open Access article distributed in accordance with the Creative Commons Attribution Non Commercial (CC BY-NC 4.0) license, which permits others to distribute, remix, adapt, build upon this work non-commercially, and license their derivative works on different terms, provided the original work is properly cited and the use is non-commercial. See: <http://creativecommons.org/licenses/by-nc/4.0/>

REFERENCES

- 1 Maeda H, Umezawa H, Goshima M, *et al*. Primary infected abdominal aortic aneurysm: surgical procedures, early mortality rates, and a survey of the prevalence of infectious organisms over a 30-year period. *Surg Today* 2011;41:346–51.
- 2 Sörelius K, Mani K, Björck M, *et al*. Endovascular treatment of mycotic aortic aneurysms: a European multicenter study. *Circulation* 2014;130:2136–42.
- 3 Gazaigne L, Legrand P, Renaud B, *et al*. *Campylobacter fetus* bloodstream infection: risk factors and clinical features. *Eur J Clin Microbiol Infect Dis* 2008;27:185–9.
- 4 Kan CD, Lee HL, Luo CY, *et al*. The efficacy of aortic stent grafts in the management of mycotic abdominal aortic aneurysm-institute case management with systemic literature comparison. *Ann Vasc Surg* 2010;24:433–40.
- 5 Casio A, De Caridi G, Lentini S, *et al*. Involvement of the aorta in brucellosis: the forgotten, life-threatening complication. A systematic review. *Vector Borne Zoonotic Dis* 2012;12:827–40.
- 6 Dolev E, Altmann G, Padeh B. *Vibrio fetus* septicemia. A case report. *Isr J Med Sci* 1971;7:1188–91.
- 7 File TM Jr, Barnishan J, Fass RJ. *Campylobacter fetus* sepsis with mycotic aortic aneurysm. *Arch Pathol Lab Med* 1979;103:143–5.
- 8 Taylor PR, Weinstein WM, Bryner JH. *Campylobacter fetus* infection in human subjects: association with raw milk. *Am J Med* 1979;66:779–83.
- 9 Anolik JR, Mildvan D, Winter JW, *et al*. Mycotic aortic aneurysm. A complication of *Campylobacter fetus* septicemia. *Arch Intern Med* 1983;143:609–10.
- 10 Marty AT, Webb TA, Stubbs KG, *et al*. Inflammatory abdominal aortic aneurysm infected by *Campylobacter fetus*. *JAMA* 1983;249:1190–2.
- 11 Blabey RG Jr, Parry MF, Bull SM, *et al*. Mycotic aneurysm of the abdominal aorta: successful management of *Campylobacter fetus* aortitis. *Conn Med* 1983;47:129–30.
- 12 Righter J, Woods JM. *Campylobacter* and endovascular lesions. *Can J Surg* 1985;28:451–2.
- 13 Perry MO. Infected aortic aneurysms. *J Vasc Surg* 1985;2:597–9.
- 14 Rutherford EJ, Eakins JW, Maxwell JG, *et al*. Abdominal aortic aneurysm infected with *Campylobacter fetus* subspecies. *J Vasc Surg* 1989;10:193–7.
- 15 Jacobs J, Van Lierde J, Nevelsteen A, *et al*. *Campylobacter fetus* subspecies fetus infection of an abdominal aneurysm. *Acta Clin Belg* 1989;44:123–8.
- 16 Kato R, Ohta T, Kazui H, *et al*. *Campylobacter fetus* infection of abdominal aortic aneurysm. *J Cardiovasc Surg (Torino)* 1990;31:756–9.
- 17 Allerberger F, Kasten MJ, Anhalt JP. *Campylobacter fetus* subspecies fetus infection. *Klin Wochenschr* 1991;69:813–16.
- 18 Grollier G, Burucoa C, Ricco JB, *et al*. Isolation and immunogenicity of *Campylobacter fetus* subsp. fetus from an abdominal aortic aneurysm. *Eur J Clin Microbiol Infect Dis* 1993;12:847–9.
- 19 Mii S, Tanaka K, Furugaki K, *et al*. Infected abdominal aortic aneurysm caused by *Campylobacter fetus* subspecies fetus: report of a case. *Surg Today* 1998;28:661–4.
- 20 Tran JK, de Virgilio C. Management of an abdominal aortic aneurysm infected with *Campylobacter fetus*: a case report. *Ann Vasc Surg* 2007;21:137–42.
- 21 Cochenec F, Gazaigne L, Lesprit P, *et al*. Aortoiliac aneurysms infected by *Campylobacter fetus*. *J Vasc Surg* 2008;48:815–20.
- 22 Brossier J, Lesprit P, Marzelle J, *et al*. New bacteriological patterns in primary infected aorto-iliac aneurysms: a single-centre experience. *Eur J Vasc Endovasc Surg* 2010;40:582–8.
- 23 Noda Y, Sawada K, Yoshida SH, *et al*. Mycotic abdominal aneurysm caused by *Campylobacter fetus*: a case report for surgical management. *Ann Vasc Dis* 2011;4:56–9.
- 24 Hagiya H, Matsumoto M, Furukawa H, *et al*. Mycotic abdominal aortic aneurysm caused by *Campylobacter fetus*: a case report and literature review. *Ann Vasc Surg* 2014;28:1933.e7–14.

Copyright 2016 BMJ Publishing Group. All rights reserved. For permission to reuse any of this content visit <http://group.bmj.com/group/rights-licensing/permissions>.
BMJ Case Report Fellows may re-use this article for personal use and teaching without any further permission.

Become a Fellow of BMJ Case Reports today and you can:

- ▶ Submit as many cases as you like
- ▶ Enjoy fast sympathetic peer review and rapid publication of accepted articles
- ▶ Access all the published articles
- ▶ Re-use any of the published material for personal use and teaching without further permission

For information on Institutional Fellowships contact consortiasales@bmjgroup.com

Visit casereports.bmj.com for more articles like this and to become a Fellow