

Integrity of the fornix-hippocampus circuit and relationship with peripheral oxidative stress markers in early phase psychosis



Philipp S. Baumann ^ae, Alessandra Griffa^c, Carina Ferrari^ae, Luis Alameda^ae, Michel Cuenod^a, Jean-Philippe Thiran^{c d}, Kim Q. Do^ae, Patric Hagmann^{c d}, Philippe Conus ^ae a Service of General Psychiatry and Center for Psychiatric Neuroscience, Department of Psychiatry, Lausanne University Hospital (CHUV), Lausanne, Switzerland b Laboratory of Functional and Metabolic Imaging (LIFMET), Ecole Polytechnique Fédérale de Lausanne (EPFL), Lausanne, Switzerland c Signal Processing Laboratory (LTS5), Ecole Polytechnique Fédérale de Lausanne (EPFL), Lausanne, Switzerland d Department of Radiology, Lausanne University Hospital (CHUV) and University of Lausanne, Switzerland e National Center of Competence in Research (NCCR) "SYNAPSY - The Synaptic Bases of Mental Diseases"

INTRODUCTION

- Hippocampal atrophy is well described in chronic schizophrenia and is closely associated with loss of integrity in the fornix. Whether this relationship is already present in the earlier stages of the disease is unknown.
- Further, in an animal model of schizophrenia with glutathione deficit (GCLM-KO mouse), the fornix (See poster 619 by A. Corcoba) and hippocampus are
 very vulnerable to oxidative stress.
- The purposes of the current study were: i) confirm the presence of white matter alterations in the fornix in the beginning of the disease, ii) assess hippocampus integrity with volumetry and diffusion MRI, iii) study the correlation between fornix metrics and hippocampus metrics, iv) study the

relationship between loss of integrity in the fornix-hippocampus circuit and peripheral oxidative stress markers

METHOD

Sample descriptionPatients in the early phase of psychosis, having met psychosis
threshold (CAARMS criteria) (27) were recruited from the TIPP
Program (Treatment and Early Intervention in Psychosis Program,
University Hospital, Lausanne, Switzerland)• Diffusion
used to
and age
• General

	Early psychosis patients N=38 Mean +/- SD	Control subjects N=38 Mean +/- SD	T-test* or chi-square**
Age, years	25.1 ±5.8	25.1± 5.7	p=0.997*
Gender, M/F	23/15	27/11	p=0.333**
Handedness R/L/A	32/4/2	31/6/1	p=0.688**
Duration of illness, days	760.7 ± 648.3 (112- 2615)		

 Diffusion Spectrum Imaging (DSI) and T1 weighted high resolution MRI were used to assess fornix and hippocampus in 38 EP patients as well as 38 gender and age-matched controls.

Imaging method

- Generalized Fractional Anisotropy (gFA), Apparent Diffusion Coefficient (ADC) and structure volume were used to measure fornix and hippocampal integrity.
- Pearson correlation was used to assess the relationship of gFA in the fornix and hippocampal volume with redox profile.

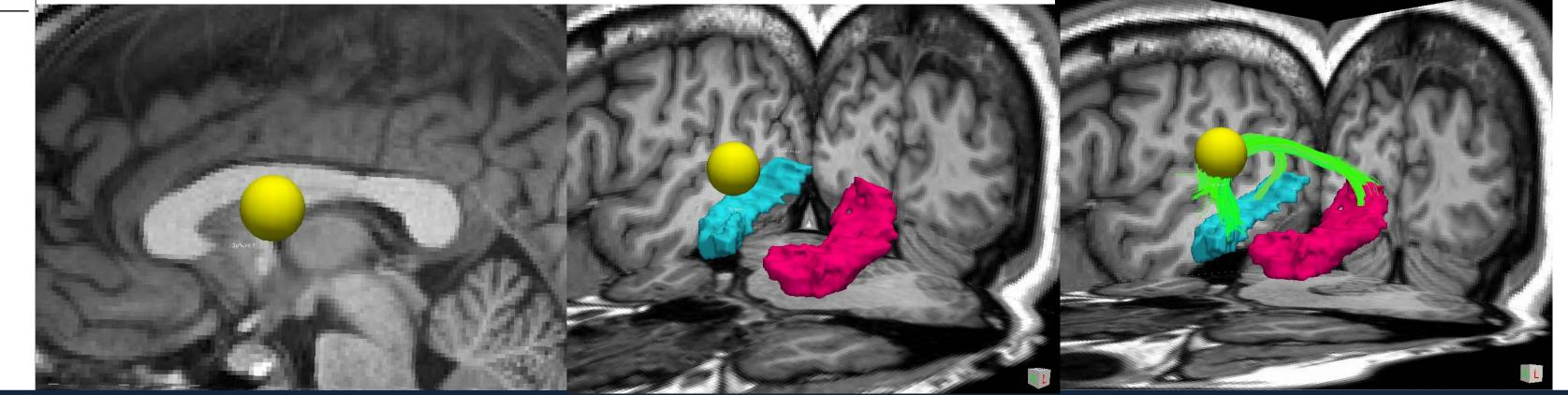

Medication dose,

mg

RESULTS

Differences between patients and controls							
left + right	Mean controls (n=38)	SD	Mean patients (n=38)	SD	p valu		
Hippocampus volume (mm ³)	8583.0	901.0	7810.4	750.2	0.000*		
corrected hippocampus volume (mm ³)	8583.0	642.1	8135.2	661.3	0.004*		
ADC hippocampus	0.001	0.000066	0.001	0.000077	0.001*		
gFA hippocampus	0.080	0.0052	0.077	0.0072	0.065		
volume fornix (mm ³)	3.54	0.58	3.11	0.84	0.012*		
gFA fornix	0.152	0.022	0.138	0.020	0.005*		
ADC fornix	0.0017	0.00025	0.00190	0.00026	0.012*		

Correlation of total hippocampal volume with redox profile

11000		11000			1
	r=0.417		0	r=0.114	 Controls
	p=0.009	A Patients	0.0	0 n=0 E 21	

Correlation between hippocampus volume and fornix gFA

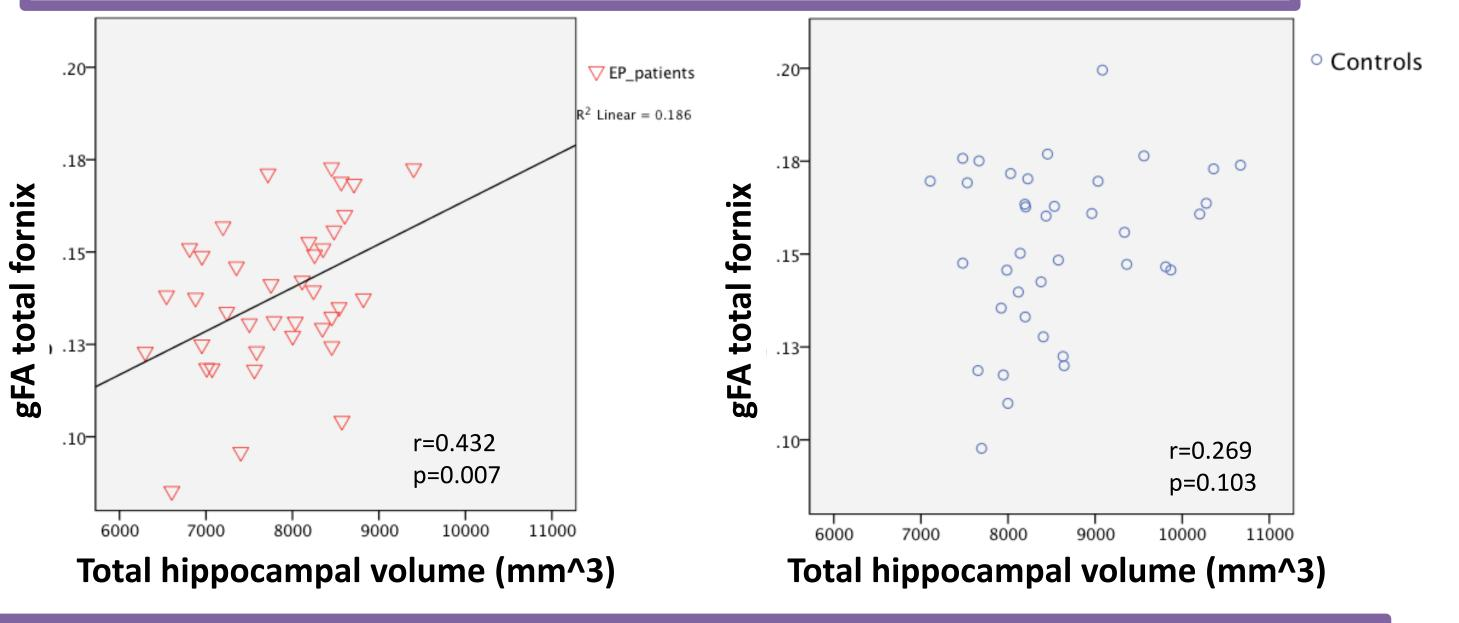

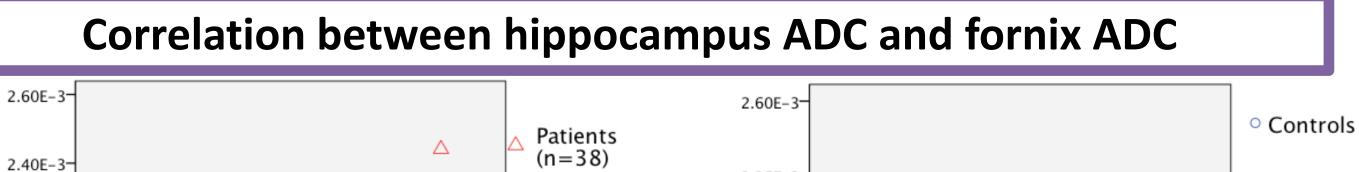

² Linear = 0.409

2.35E-3-



DISCUSSION AND CONCLUSION

- Abnormalities in the fornix and hippocampus are already present in the early stages of psychosis and are closely related to each other.
- In EP but not in controls, lower hippocampal volume (but not fornix integrity) was associated with redox profile dysregulation, which adds to the existing
 literature implicating redox dysregulation in schizophrenia and may pave the way for the search for clinical useful peripheral biomarkers.

ACKNOWLEDGMENT

We thank all patients and controls for their participation. This work was supported by the Department of Psychiatry of CHUV, the Department of Radiology of CHUV-UNIL, CIBM and SYNAPSY financed by the Swiss National Science Foundation (n° 51AU40_125759). PH is supported by Leenaards Foundation. AG is supported by SNF grant (project n° 320030-130090/1).