UNIVERSITE DE LAUSANNE-FACULTE DE BIOLOGIE ET DE MEDECINE

Département de Médecine Service de Neurologie

ACUTE APHASIA AFTER RIGHT HEMISPHERE STROKE

THESE

préparée sous la direction du Professeur Julien Bogousslavsky jusqu'en avril 2006, puis du Professeur associé Philippe Maeder avec la collaboration des Docteurs Jean-Marie Annoni,

Antonio Carota et Eleonora Fornari

et présentée à la Faculté de Biologie et de Médecine de l'Université de Lausanne pour l'obtention du grade de

DOCTEUR EN MEDECINE

Par

WC 340.5

Géraldine MAILLARD DEWARRAT

BMTE 3534

Médecin diplômée de la Conféderation Suisse Originaire de Siviriez (FR)

Lausanne

Bibliothèque Universitaire de Médecine / BiUM CHUV-BH08 - Bugnon 46 CH-1011 Lausanne

R006355519

INIL | Université de Lausanne Faculté de biologie et de médecine

Ecole Doctorale Doctorat en médecine

Imprimatur

Vu le rapport présenté par le jury d'examen, composé de

Directeur de thèse

Monsieur le Professeur associé Philippe Maeder

Co-Directeur de thèse

Expert

Directrice de l'Ecole

Madame le Professeur Stephanie Clarke

doctorale

la Commission MD de l'Ecole doctorale autorise l'impression de la thèse de

Madame Géraldine Maillard Dewarrat

intitulée

Acute aphasia after right hemisphere stroke

Lausanne, le 7 juillet 2009

pour Le Doyen de la Faculté de Biologie et de Médecine

Madame le Professeur Stephanie Clarke Directrice de l'Ecole doctorale

(Allego

Acute aphasia after right hemisphere stroke

Rapport de synthèse

Des aphasies secondaires à un accident vasculaire ischémique cérébral (AVC) hémisphérique droit sont rarement rencontrées chez des patients droitiers ou gauchers avec une représentation du langage dans l'hémisphère droit. Chez les droitiers, on parle d'aphasie croisée. Plusieurs études sur le sujet ont suggéré des corrélations anatomocliniques plus variables.

Dans notre étude, nous avons inclus rétrospectivement, à partir d'une base de données de patients avec un AVC, seize patients (droitiers, gauchers et ambidextres) souffrant d'une aphasie suite à un premier et unique AVC ischémique hémisphérique droit. Un groupe contrôle est composé de vingt-cinq patients successifs avec une aphasie suite à un AVC ischémique hémisphérique gauche.

Pour chaque patient, nous avons analysé quatre modalités de langage, à savoir la fluence spontanée, la dénomination, la répétition et la compréhension et leur éventuelle atteinte à deux moments distincts : 1) à l'admission (phase hyperaiguë) et 2) entre le 3° et le 14° jour (phase aiguë). Le volume et la localisation de la lésion mesurés, soit sur un CT-scanner soit sur une imagerie par résonance magnétique cérébrale, ont été analysés à l'aide de l'échelle stéréotaxique de Talairach. Des statistiques non paramétriques ont été utilisées pour comparer les patients atteints et non atteints.

La compréhension et la répétition étaient moins souvent atteintes, seulement en phase hyperaiguë, après une aphasie suite à un AVC hémisphérique droit (resp. 56% et 50%) plutôt que gauche (resp. 84 % et 80%, p= 0.05 et 0.04). Parmi les aphasies suite à un AVC ischémique hémisphérique droit, moins de gauchers et d'ambidextres que de droitiers avaient des troubles de la compréhension lors de la seconde évaluation (p=0.013). La taille moyenne de la zone infarcie était semblable entre les aphasies droites et gauches, avec moins de lésions postérieures (caudale à la commissure postérieure) lors des aphasies droites. Les troubles de la répétition et de la compréhension étaient plus souvent associés à des lésions antérieures lors d'aphasie droite. (Fischer's exact test, p>0.05).

Malgré la petite taille de notre cohorte de patients, ces résultats suggèrent une augmentation des corrélations anatomocliniques atypiques lors d'une représentation du langage dans l'hémisphère droit, surtout chez les patients non droitiers.

ORIGINAL COMMUNICATION

Acute aphasia after right hemisphere stroke

Géraldine Maillard Dewarrat · Jean-Marie Annoni · Eleonora Fornari · Antonio Carota · Julien Bogousslavsky · Philippe Maeder

Received: 17 August 2008/Revised: 1 February 2009/Accepted: 26 February 2009/Published online: 12 April 2009 © Springer-Verlag 2009

Abstract Right hemispheric stroke aphasia (RHSA) rarely occurs in right- or left-handed patients with their language representation in right hemisphere (RH). For right-handers, the term crossed aphasia is used. Single cases, multiple cases reports, and reviews suggest more variable anatomo-clinical correlations. We included retrospectively from our stroke data bank 16 patients (right- and left-handed, and ambidextrous) with aphasia after a single first-ever ischemic RH stroke. A control group was composed of 25 successive patients with left hemispheric stroke and aphasia (LHSA). For each patient, we analyzed four modalities of language (spontaneous fluency, naming, repetition, and comprehension) and recorded eventual impairment: (1) on admission (hyperacute) and (2) between day 3 and 14 (acute). Lesion volume and location as measured on computed tomography (CT) and magnetic resonance imaging (MRI) were transformed into Talairach stereotaxic space. Nonparametric statistics were used to compare impaired/nonimpaired patients. Comprehension and repetition were less frequently impaired after RHSA (respectively, 56% and 50%) than after LHSA (respectively, 84% and 80%, P = 0.05 and 0.04) only at hyperacute phase.

Among RHSA, fewer left-handers/ambidextrous than right-handers had comprehension disorders at second evaluation (P=0.013). Mean infarct size was similar in RHSA and LHSA with less posterior RHSA lesions (caudal to the posterior commissure). Comprehension and repetition impairments were more often associated with anterior lesions in RHSA (Fisher's exact test, P<0.05). Despite the small size of the cohort, our findings suggest increased atypical anatomo-functional correlations of RH language representation, particularly in non-right-handed patients.

Keywords Aphasia · Cerebrovascular disease · MRI

Introduction

In the stroke literature, the prevalence of crossed aphasia in right-handed patients with neither family history of lefthandedness nor previous history of brain disease is 0.4–3.5% of all aphasic syndromes [1, 5, 10, 13]. The lesion distribution and the recovery pattern have been reported to be similar those of uncrossed language disorders [8, 13]. However, atypical aphasia anatomo-functional correlations (i.e., aphasic syndrome which does not fit with the specific ischemia site, for example, conduction aphasia in extrainsular strokes) have been found to be more common in right hemispheric stroke aphasia (RHSA) (35% after right hemisphere (RH) lesions [2] versus 13% after LH lesions [3]). Both oral and written modes of language comprehension are described as seldom impaired after RHSA, and written language as more affected than oral speech [12]. However, crossed aphasia does not account for all RH lesion inducing language disturbances. The study of left-handed and ambidextrous patients, in whom both the LH and RH are supposed

G. M. Dewarrat (⋈) · J.-M. Annoni · A. Carota Department of Neurology, Centre Hospitalier Universitaire Vaudois (CHUV) and University of Lausanne, Rue du Bugnon, 46, 1011 Lausanne, Switzerland e-mail: geraldine.maillard-dewarrat@chuv.ch

E. Fornari · P. Maeder
Department of Radiology, Centre Hospitalier Universitaire
Vaudois (CHUV) and University of Lausanne,
Lausanne, Switzerland

J. Bogousslavsky Genolier Swiss Medical Network, Clinique Valmont-Genolier, Glion-sur-Montreux, Switzerland

to be involved in language, takes into account the impact of handedness on language organization in such patients [14, 17]. It is also important to differentiate the hyperacute/acute from more chronic phases, since damage to a functional network often produces reorganizations [6, 25, 26]. The aim of our study was to retrospectively collect aphasiological, handedness, and anatomical characteristics of an unselected group of RHSA patients [16], during hyperacute (i.e., on admission) and acute (first 2 weeks after stroke) phases compared with a control group of LHSA patients [25]. We could characterize RHSA eventual atypical clinical and radiological features, even when ambidextrous/left-handed (non-right-handed) patients were considered.

Methods

Patient inclusion

We based our study on a cohort of patients from the Lausanne Stroke Registry (LSR) and the Geneva Neurological Wards Data Banks from January 1990 to December 2002. We looked at the clinical and radiological data reported in the charts of all patients with language impairment after RHS. Among these patients, we selected the patients with the following inclusion criteria:

- 1. A single, first-ever ischemic RH stroke with a single lesion on a brain CT or MRI performed during the first 2 weeks after the event.
- Aphasia attested by a neurologist in the emergency ward. Our criteria to retain aphasia were: presence of a significant anomia (difficulty in naming simple objects such as watch, pen, glasses, button) confirmed by clinical evaluation of naming, plus one of the following observations: (1) presence of paraphasic errors in naming or repetition, (2) comprehension impairment, (3) transformation in reading (paralexia) or (4) in writing (paragraphia), and (5) absence of confusional state. In order for the patients to be included, aphasiological data present in the medical chart had to contain a semiquantitative or qualitative description of language behavior in a few basic tasks (spontaneous language fluency, comprehension, repetition, naming), as well as a description of eventual paraphasia, paralexia, and paragraphia.
- 3. The presence, in the medical chart, of satisfactory description of two language evaluations: the first on admission in the emergency ward and the second more extensive between the 3rd and 14th days, performed by a speech therapist.

The same inclusion criteria were applied to a cohort of consecutive patients with LHSA enrolled in the LSR in

2002. Of an initial cohort of 25 RHSA and 36 LHSA, 9 RHSA patients and 11 LHSA patients were excluded for one of the following reasons: (1) complete recovery in the first 24 h after stroke (TIA) (2 RHSA/4 LHSA); (2) previous cognitive impairment, drowsiness, somnolence or treatment with psychotropic drugs (3 RHSA/3 LHSA), (3) epilepsy and medical complications (4 RHSA/4 LHSA). Other causes of language expressive disorders such as inattention or anxiety had to be excluded. We classified handedness (right-handed, ambidextrous, or left-handed) with the help of a semistructured interview relying on common tasks [preferred hand for writing, drawing, throwing, striking match, opening box (lid) and handling scissors, toothbrush, knife, spoon, broom (upper hand)] [24].

Evaluation of aphasia

Both evaluations were conducted by two authors (J.-M.A. and G.M.D.) from the clinical charts.

For the first evaluation, in the 48 h post stroke onset (hyperacute phase), the emergency ward clinical records were extracted from the charts. Language picture was estimated clinically from the quantitative and qualitative information on language behavior in the few mentioned basic tasks (spontaneous language fluency, comprehension, repetition, and naming).

For the second assessment, during the acute phase (days 3–14, mean 8 ± 2.5 days), we collected, from the same patients, the data of the complete language examination done by a speech therapist, using tests belonging to standardized batteries such as the French version of the Boston Diagnostic Aphasia Examination (BDAE) [21] and/or the modified version of the Protocole Montréal-Toulouse d'examen de l'aphasie [23].

To facilitate hyperacute and acute comparison of language impairment, in a heterogeneous population, and to perform an anatomo-clinical association, we applied a simple two-level aphasia score (normal = 0, clinically impaired or outside normal values = 1) to the data recorded during the hyperacute and acute phases concerning the four following modalities: fluency of spontaneous discourse, naming, repetition, and comprehension.

Moreover, we collected the results of neurological and neuropsychological examinations performed during the acute phase.

Imaging techniques and anatomical evaluation

The imaging study was based on either CT or MRI. Eleven patients in the RH group and all patients [25] in the LH group underwent transverse 5-mm thick fast spin-echo T2-weighted MRI (TR, 3,800 ms; TE, 90 ms; NEX, 2; FOV, 173×230 ; matrix, 190×256 ; 30% gap) performed

between the 2nd and the 10th day. Five patients in the RH lesion group had only a brain CT done during the first 3 days. This was performed with 5–10 mm slices in the orbitomeatal plane, from the foramen magnum to the vertex with contrast injection. The precise anatomical evaluation was obtained by using the normalized coordinate system of Talairach and Tournoux [27]. MR T2 or CT volumes were resliced, visually inspected in a 3D view, and rendered into the Talairach stereotaxic space using dedicated software (Brain Voyager 2000, V 4.9.6.0, Brain Innovation BV, Maastricht, The Netherlands). Two of the authors (P.M. and G.M.D.) analyzed each lesion separately, and then found agreement on the implicated Talairach grid cuboids.

We individually associated aphasic impairments in comprehension, repetition, and spontaneous language fluency with the implicated Talairach cuboids. For each of these language modalities, we selected cuboids in which a lesion was present in at least 50% of the impaired patients, so we could confront (χ^2 on contingency tables) injured brain areas with specific language impairment.

Statistics

The two main statistical analyses were carried out on raw data with SPSS version 10 for Windows software. Due to the small sample, we used nonparametric tests for the statistical assessment. The first analysis tested the influence of left versus right hemisphere on severity of impairment for each modality of language at two different times (hyperacute and acute phases). This comprised a group comparison test between RH and LH lesions, respectively, during the hyperacute and acute phases, with the mean of χ^2 test. Second, we performed a correlation analysis using contingency tables. For each Talairach cuboid and for each language modality, we constructed a 2×2 contingency table to determine whether the status of the cuboid (i.e., normal/injured) was associated with impairment (i.e., present/not present). Pearson χ^2 and Fisher's exact tests were used on the raw data to determine whether the location of the lesions could affect impairment, depending on the modality of language and the hemisphere. For all these tests, and due to the small number of patients, a P value of 0.05 was considered to be significant.

Results

Demographic and neurological data

Sixteen RHSA patients [13 men (i.e., 82%); 7 right-handers, 3 ambidextrous, 6 left-handers] with mean age 61.7 ± 13.5 years (range 44–87 years) were included, and 25 LHSA patients [14 men (i.e., 56%)] with mean age

Table 1 Demographic and clinical features of patients with RHSA and LHSA

Characteristics	RH n = 16	LH n = 25	р
Age, mean ± SD, years	61.7 ± 13.5	63.9 ± 11.5	0.57
Age for fluent aphasia, years	61.8 ± 9.9	66.1 ± 13.4	0.49
Age for nonfluent aphasia, years	61.6 ± 13	62.8 ± 13.8	0.8
Sex ratio, men, %	82 (n = 13)	56 (n = 14)	0.09
Handedness, %			
Right-handed	44 $(n = 7)$	100	0.001
Left-handed	37 (n = 6)	0	0.001
Ambidextrous	19 $(n = 3)$	0	0.001
Neurological features			
SMH, %	44 (n = 7)	44(n=11)	0.98
MH, %	56 (n = 9)	28 (n = 7)	0.07
Hemianopsia, %	38 (n = 6)	56 (n = 14)	0.24
Spatial neglect, %	44 (n = 7)	16 (n = 4)	0.05
Anosognosia, %	13 (n = 2)	20 (n = 5)	0.5

RH right hemisphere, LH left hemisphere, SMH sensorimotor hemisyndrome, MH motor hemisyndrome

 63.9 ± 11.5 years (range 38–89 years) were included in the control group (Table 1).

Mean age and gender did not significantly differ between the two groups, while handedness was not similarly distributed. The LHSA group included only right-handed patients, whereas the RHSA group included left-handers (n = 6; 37%) and ambidextrous (n = 3; 19%).

Spatial neglect was significantly more present after RHSA (44%), see Table 1, while motor/sensory deficits, hemianopsia, and anosognosia did not differ.

Language in the hyperacute and acute phases

Distribution of language disorder in the hyperacute and acute phases is presented in Table 2.

We compared also the language behavior between rightand non-right-handers after RHSA. There was no difference between both subgroups in the hyperacute phase for all modalities of language.

In RHSA, non-right-handers had a better outcome in comprehension, with only 11% (1 patient) still having comprehension impairment at the second evaluation, compared with 42% of right-handers ($\chi^2 = 6.11$, P = 0.013). We did not find the same significant difference for repetition ($\chi^2 = 0.42$, P = 0.3), for spontaneous language fluency ($\chi = 1.17$, P = 0.28) or for naming ($\chi = 0.78$, P = 0.4).

Imaging findings

Lesion load as measured by the mean numbers of implicated Talairach cuboids did not differ between groups



Table 2 Language disorder in the hyperacute and acute phases

Language modality	RH $(n = 16)$	LH $(n = 25)$	χ²	P
Hyperacute phase				****
Comprehension, %, (n)	56 (n = 9)	84 (n = 21)	3.8	0.05
Repetition, % (n)	50 (n = 8)	$80 \ (n=20)$	4.1	0.04
Spontaneous language fluency, % (n)	56 (n = 9)	68 (n = 17)	0.58	0.44
Naming, % (n)	$100 \ (n = 16)$	$100 \ (n=25)$	0	1
Acute phase				
Comprehension, % (n)	25 (n = 4)	48 (n = 12)	2.2	0.14
Repetition, % (n)	38 (n = 6)	64 (n = 16)	2.8	0.09
Spontaneous language fluency, % (n)	56 (n = 9)	52 (n = 13)	0.3	0.6
Naming, % (n)	81 (n = 13)	88 (n = 22)	0.4	0.55

Table 3 Imaging features

the posterior commissure

Anterior frontal to the anterior commissure, posterior caudal to

Talairach location	RH	LH	χ²	P
Mean number of impaired Talairach boxes	21.56 ± 18	20.4 ± 14		
Anterior box, %	39	33	3.44	0.06
Posterior box, %	32	39	4.54	0.03
Rolandic box, %	29	28	0.09	0.76

(Table 3). In the RHSA group, fewer posterior cuboids (caudal to the posterior commissure) were related to aphasia than in the LHSA group.

Lesions inducing nonfluent aphasia were distributed symmetrically in both hemispheres. We found more anterior lesions inducing a disorder of comprehension and repetition after RHSA than after LHSA (Fisher's exact test, P < 0.05) (Fig. 1).

Observation of individual data showed that some lesions inducing comprehension disorders involved the inferior frontal gyrus after RHSA, whereas after LHSA we did not find lesions in this anterior location, but rather in the more posterior temporal gyrus. Lesions in the inferior frontal gyrus were associated with impairment of repetition only after RHSA, while the inferior parietal lobule was associated with repetition disorder exclusively after LHSA. Nonfluent aphasias were associated in both groups with lesions in the basal ganglia, insula, and inferior frontal gyrus, but with temporal lesions only in the RHSA group (see Table 4 for a precise anatomical description).

Discussion

The main findings of this study are the following: (1) comprehension and also repetition were less frequently impaired after RHSA than LHSA in the hyperacute phase only, (2) in RHSA, comprehension had recovered more frequently at the second evaluation in the non-right-handed patients, (3) there were nine (56%) non-right-handed

patients in the RHSA group and none in the LHSA group, (4) RHSA was associated with less posterior lesions, and (5) in RHSA, comprehension impairment was more often associated with anterior lesion.

Concerning aphasia difference between RHSA and LHSA, comprehension and also repetition on admission (hyperacute phase) were less frequently impaired in RHSA than in LHSA. These differences disappeared during the 2 weeks' follow-up. Relative preservation of comprehension had been already suggested in crossed aphasia literature [12, 20]. We explained this finding, observed in our group only in the hyperacute phase, due to the presence of left-handed and ambidextrous patients.

Concerning repetition, two studies in LHSA [15, 28] had shown that improvement in repetition was more variable than in other language functions. Moreover, repetition is one of the most "localized" language modality: analyses of language impairment after stroke had demonstrated that repetition disorders were intimately linked with lesions of the left insula [18]. In our study, we found a difference for repetition between right and left hemispheres only in the hyperacute phase, which was consistent with other data suggesting early plasticity mechanism [4].

Since manual dominance was known to be a factor for atypical language dominance, we compared language performance of right-handers and non-right-handers in RHSA. Comprehension was preserved after the 3rd day only in the non-right-handed group. This finding suggested that, in the case of RHSA, comprehension was less lateralized in the right hemisphere if patients were left-handed

Imaging correlation

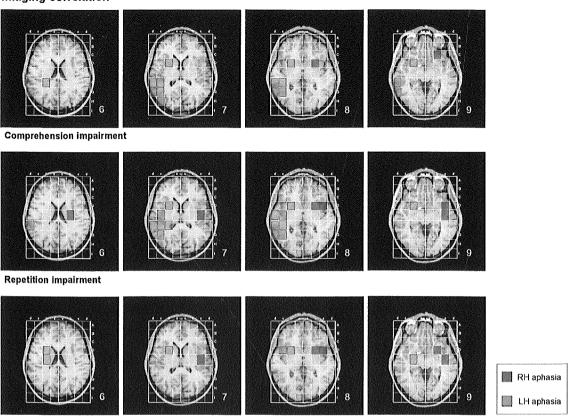

Fig. 1 Anatomo-clinical associations for three language modalities (repetition, comprehension, and spontaneous language fluency). Each colored box represents infarct locations significantly present (Fisher's

exact test) in at least 50% of patients for each group (see "Methods" for details)

Table 4 Brain structures relevant to language modalities

Fluency impairment

Impaired language modality Comprehension	Relevant structure			
	RH	LH		
	Putamen, claustrum, insula	Putamen, claustrum, insula, superior lateral fascicle		
	Frontal lobe: inferior gyrus	Temporal lobe: superior, middle, inferior, transverse gyrus		
		Parietal lobe: inferior lobulus		
Spontaneous language fluency	Putamen, claustrum, insula	Putamen, claustrum, insula, caudatus nucleus, superior lateral fascicle, globus pallidus		
	Frontal lobe: inferior gyrus	Frontal lobe: inferior gyrus		
	Temporal lobe: superior and middle gyrus			
Repetition	Putamen, claustrum, insula, caudatus nucleus, superior lateral fascicle	Putamen, claustrum, insula, superior lateral fascicle, caudatus nucleus		
	Frontal lobe: inferior frontal gyrus			
	Temporal lobe: superior and middle gyrus	Temporal lobe: superior, middle, transverse gyrus		
		Parietal lobe: inferior lobulus		

or ambidextrous. The absence of left-handed patients with LHSA prevented us from performing the same analysis in this group. However, a lower frequency of comprehension impairment among left-handed aphasic patients, regardless

of the side of the lesion—as already reported in an earlier study [9]—confirmed that comprehension and phonological processes in left-handers might be less severe than in right-handed patients.



In the recent literature, the proportion of fluent versus nonfluent RHSA varies. Most of the studies showed that two-thirds of crossed aphasic patients were nonfluent, as after LHSA [5, 19]. However, the ratio found in our study contrasted with two recent reviews on crossed aphasia [20] and uncrossed aphasia [7], where the authors found only 50% of nonfluent aphasia. In our study the slightly higher ratio for both groups, with 56% nonfluent RHSA and 68% nonfluent LHSA, could be due to the early evaluation of aphasia, since patients might be more fluent in the post-acute phase.

As expected, the percentage of left-handed and ambidextrous patients (56%) was significantly greater in RHSA than in LHSA (0%). This confirmed data from functional transcranial Doppler experiments, which showed in healthy subjects a flow increase in the corresponding area during a cognitive task. In such experiments, incidence of RH language dominance increased linearly with the degree of left-handedness, from 4% in strongly right-handed to 27% in strongly left-handed people [17]. In another study using repetitive transcranial magnetic stimulation to induce speech arrest in 50 healthy volunteers, 57% of ambidextrous people had bilateral language representation [16].

The motor and sensory motor dysfunctions present in all patients with RHSA versus only 72% of LHSA patients could suggest more extensive lesions inducing RHSA. However, imaging analysis showed that this was due to a more anterior location of lesion in RHSA. Spatial neglect, unlike anosognosia, was more related to RH than to LH lesion, suggesting that atypical language localization and space representation did not necessarily coexist [20].

Although we postulated previously that lesion inducing aphasia would be greater with RH than LH stroke, the imaging findings demonstrated that the size of lesions was similar after RHSA and LHSA with a comparable scale of aphasia. Topographic analysis of the lesions showed that the proportion of posterior lesions (caudal to the posterior commissure) was smaller after RHSA than after LHSA. When we compared the distribution of lesions inducing impairments of spontaneous language fluency, repetition or comprehension, we demonstrated that lesion–behavior relationship could be atypical after crossed aphasia. Indeed, we found that few right temporal lesions induced fluency disorder, in accordance with previous studies [1, 5, 10, 13]. In the same way, some right inferior frontal gyrus lesions induced comprehension and repetition impairment.

Our study is original because of an identical systematic evaluation in all patients and the presence of both patients with pure crossed aphasia and patients with atypical manual laterality. However, due to the rarity of aphasia after RHS in the general population, we performed a retrospective study with some limitations. The delay before the second assessment was not exactly the same for each

patient but varied between 3 and 14 days in both groups. CT and MRI were also performed at different moments during the first 2 weeks after the stroke. Classically, brain–behavior association after stroke has been studied in more subacute-chronic phases (3 weeks–3 months), when the lesion is stabilized and compensation is thought still to be minimal [3, 22]. However, recent research suggests that the acute-stage evaluation can be of interest to capture a more specific brain–behavior relationship and to avoid misleading results caused by early brain plasticity [11]. For this reason, we associated first-day clinical data with imaging data from the following 2 weeks. This same interval for RHSA and LHSA anatomo-clinical associations allowed us to do a reliable comparison.

Moreover the consecutive group of LHSA did not include non-right-handed patients, which prevented us from comparing and interpreting the role of handedness in this population.

The aim of this study was to compare two groups with the most specific inclusion and exclusion criteria and the same quality of neurological and neuropsychological evaluations, which limited the size of the cohort due to the rarity of RHSA.

A multicentric prospective study, conducted during many years, including patients assessed exactly at the same time (clinical and imaging), with a control cohort of LHSA patients matched to the RHSA patients in terms of size and site of lesion, would be interesting to confirm the differences found in our study in aphasic language profile between the two groups.

Conclusion

Aphasics after RHSA, especially patients with atypical dominance, were less impaired in repetition and comprehension during the acute phase, suggesting probably a less-lateralized language area in this population.

RHSA lesions had the same average size according to the specific language disorder as LHSA lesions. However, in RHSA, we found lesions in the frontal gyrus in patients with comprehension and repetition impairment, and temporal lesions in patients with fluency impairment, suggesting atypical language organization after RHSA, particularly in non-right-handed patients in whom language is represented in the right hemisphere.

References

 Alexander MP, Annett M (1996) Crossed aphasia and related anomalies of cerebral organization: case reports and a genetic hypothesis. Brain Lang 55(2):213-239



- Alexander MP, Fischette MR, Fischer RS (1989) Crossed aphasias can be mirror image or anomalous. Case reports, review and hypothesis. Brain 112:953–973
- Basso A, Lecours AR, Moraschini S, Vanier M (1985) Anatomoclinical correlations of the aphasias as defined through computerized tomography: exception. Brain Lang 26:201–229
- Bütefisch CM, Kleiser R, Seitz RJ (2006) Post-lesional cerebral reorganisation: evidence from functional neuroimaging and transcranial magnetic stimulation. J Physiol Paris 99(4-6):437-454
- Carr MS, Jacobson T, Boller F (1981) Crossed aphasia: analysis of four cases. Brain Lang 14:190–202
- Croquelois A, Wintermark M, Reichhart M, Meuli R, Bogousslavsky J (2003) Aphasia in hyperacute stroke: language follows brain penumbra dynamics. Ann Neurol 54:321–329
- Godefroy O, Dubois C, Debachy B, Leclerc M, Kreisler A (2002)
 Lille stroke program. Vascular aphasias: main characteristics of patients hospitalized in acute stroke units. Stroke 33:702–705
- Habib M, Joanette Y, Ali-Cherif A, Poncet M (1983) Crossed aphasia in dextrals: a case report with special reference to site of lesion. Neuropsychologia 21(4):413–418
- Hecaen H, Ajuriaguerra J (1963) Les gauchers. Prévalence manuelle et dominance cérébrale. Presses Universitaires de France, Paris
- Hécaen H, Mazars G, Ramier AM, Goldblum MC, Mérienne L (1971) L'aphasie croisée chez un sujet bilingue (vietnamienfrançais). Rev Neurol 124;319–323
- Hillis AE, Newhart M, Heidler J, Barker PB, Herskovits EH, Degaonkar M (2005) Anatomy of spatial attention: insights from perfusion imaging and hemispatial neglect in acute stroke. J Neurosci 23:3161–3167
- Joanette Y (1989) Aphasia in left-handers and crossed aphasia.
 In: Boller F, Grafman J (eds) Handbook of neuropsychology, vol
 Elsevier, Amsterdam, pp 173–183
- Joanette Y, Puel M, Nespoulous JL, Rascol A, Lecours AR (1982) Aphasie croisée chez les droitiers. Rev Neurol 138:575– 586
- Jörgens S, Kleiser R, Indefrey P, Seitz RJ (2007) Handedness and functional MRI-activation patterns in sentence processing. Neuroreport 18(13):1339–1343

- 15. Kenin M, Swisher LP (1972) A study of pattern of recovery in aphasia. Cortex 8(1):56-68
- Khedr EM, Hamed E, Said A, Basahi J (2002) Handedness and language cerebral lateralization. Eur J Appl Physiol 87:469–473
- Knecht S, Drager B, Deppe M, Bobe L, Lohmann H, Flöel A, Ringelstein EB, Henningsen H (2000) Handedness and hemispheric language dominance in healthy humans. Brain 123:2512– 2518
- Kreisler A, Godefroy O, Delmaire C, Debachy B, Leclercq M, Pruvo JP, Leys D (2000) The anatomy of aphasia revisited. Neurology 54(5):1117–1123
- Marien P, Engelborghs S, Vignolo LA, De Deyn PP (2001) The many faces of crossed aphasia in dextrals: report of nine cases and review of the literature. Eur J Neurol 8:643–658
- Marien P, Paghera B, De Deyn PP, Vignolo LA (2004) Adult crossed aphasia in dextrals revisited. Cortex 40:41–74
- Mazaux JM, Orgogozo JM (1982) Echelle d'évaluation de l'aphasie adaptée du Boston diagnostic aphasia examination. EAP Editions Psychotechniques, Paris
- Mazzocchi F, Vignolo LA (1979) Localisation of lesions in aphasia: clinical-CT scan correlations in stroke patients. Cortex 15:627-654
- 23. Nespoulous JL, Lecours AR, Lafond D, Joanette Y, Lemay A, Puel M, Cot F, Rascol A (1992) Protocole Montréal-Toulouse d'examen linguistique de l'aphasie, MT 86, Module standard initial. Ortho Editions, Montréal
- 24. Oldfiedl RC (1971) The assessment and analysis of handedness: the Edinburgh inventory. Neuropsychologia 9:97–113
- Pedersen PM, Vinter K, Olsen TS (2004) Aphasia after stroke: type, severity and prognosis. The Copenhagen aphasia study. Cerebrovasc Dis 17:35–43
- Stone SP, Wilson B, Wroot A, Halligan PW, Lange LS, Marshall JC, Greenwood RJ (1991) The assessment of visuo-spatial neglect after acute stroke. J Neurol Neurosurg Psychiatry 54:345– 350
- 27. Talairach J, Tournoux P (1988) Co-planar stereotaxic atlas of the human brain. Thieme, New York
- Vignolo LA (1964) Evolution of aphasia and language rehabilitation: a retrospective exploratory study. Cortex 1:344–361